
SHOW N' TELL 2026
THE LESSONS I'VE LEARNED
CYRUS J MANSOURI, DDS
DEPARTMENT OF PERIODONTICS
LSU SCHOOL OF DENTISTRY
C Y R U S J M A N S O U R I, D D S
C Y R U S J M A N S O U R I, D D S


VILLAGE OF
WHEELING
1894





TABLE OF CONTENTS

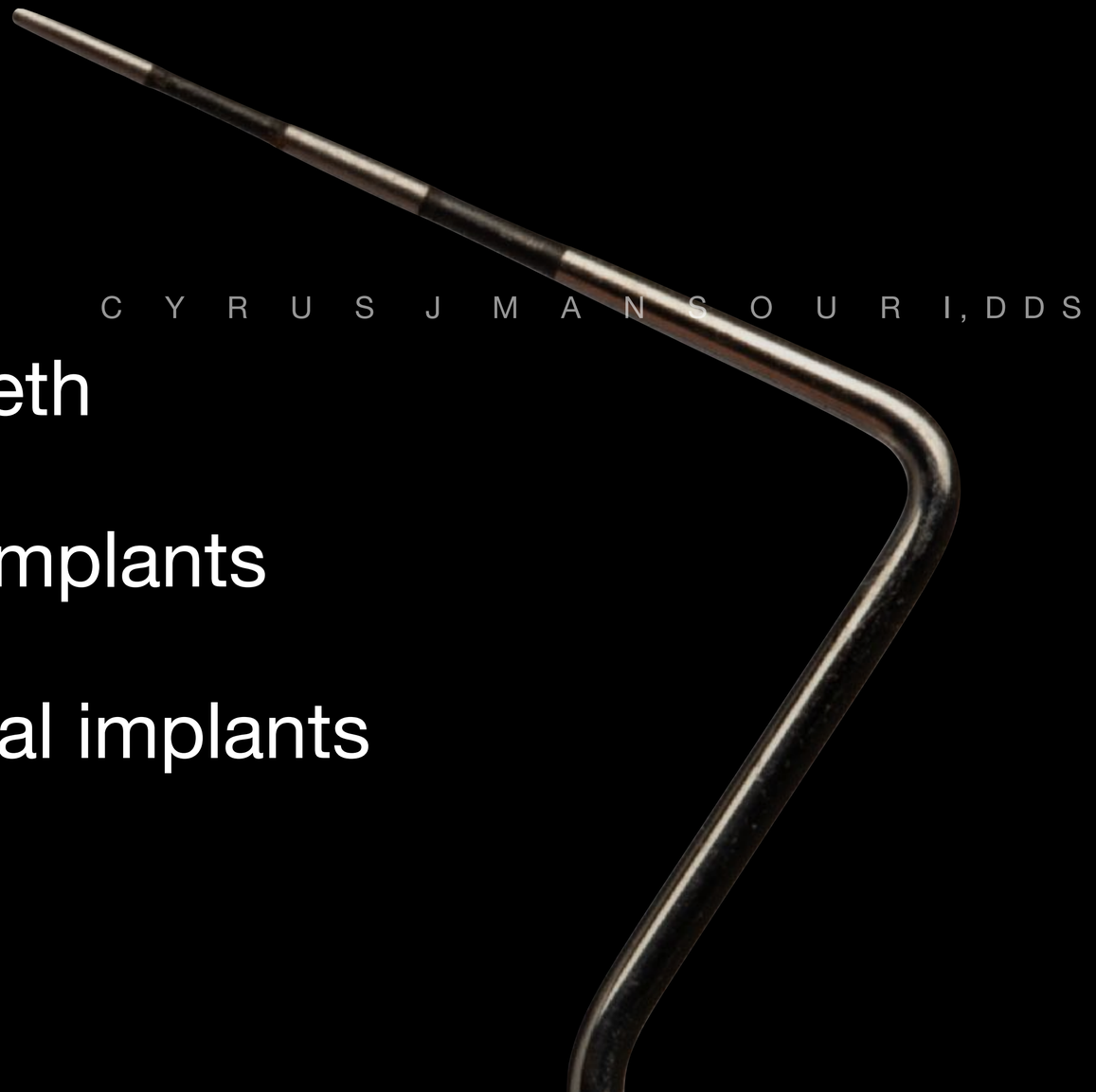
Saving teeth

Stabilizing tissues around teeth

Replacing teeth with dental implants

Building tissues around dental implants

Saving dental implants



CYRUS JMANSOURI, DDS

When NOT to do surgery

06/04/2024

.





07/22/2024


C Y R U S J M A N S O U R I, D D S
C Y R U S J M A N S O U R I, D D S


C Y R U S J M A N S O U R I, D D S

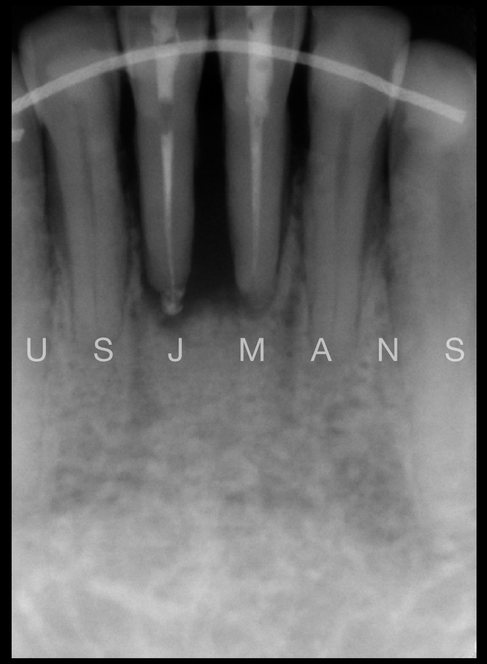
06/04/2024

07/22/20

08/22/2025

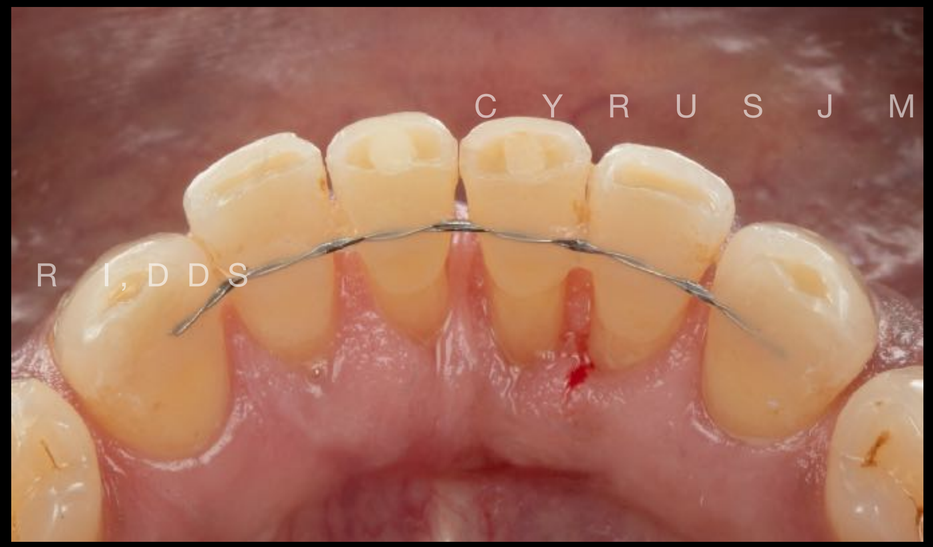






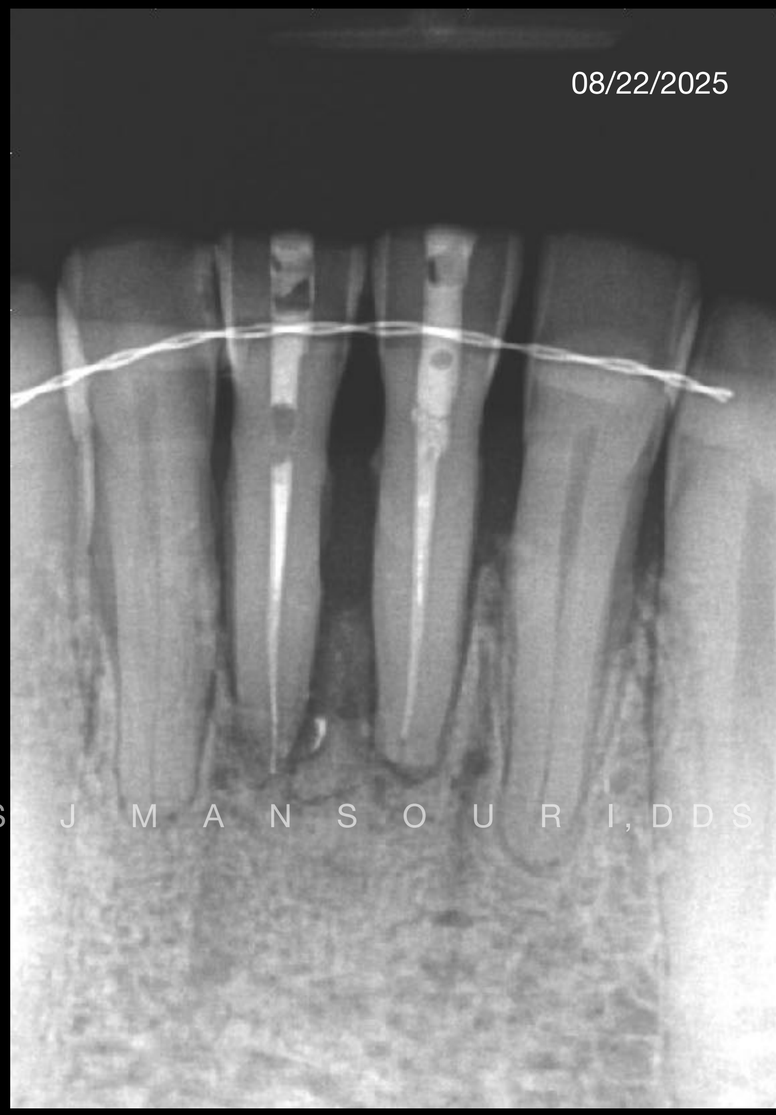









C Y R U S J M A N S O U R I, D D S

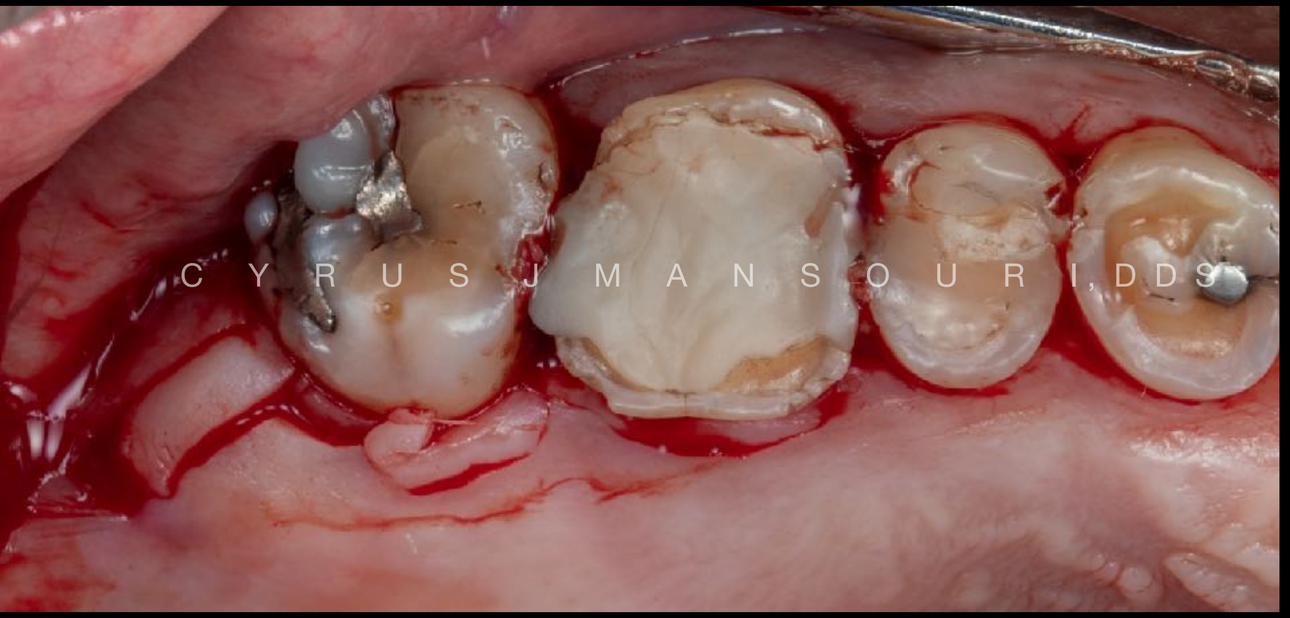

08/22/2025
C Y R U S J M A N S O U R I, D D S

PERIODONTAL SURGERY





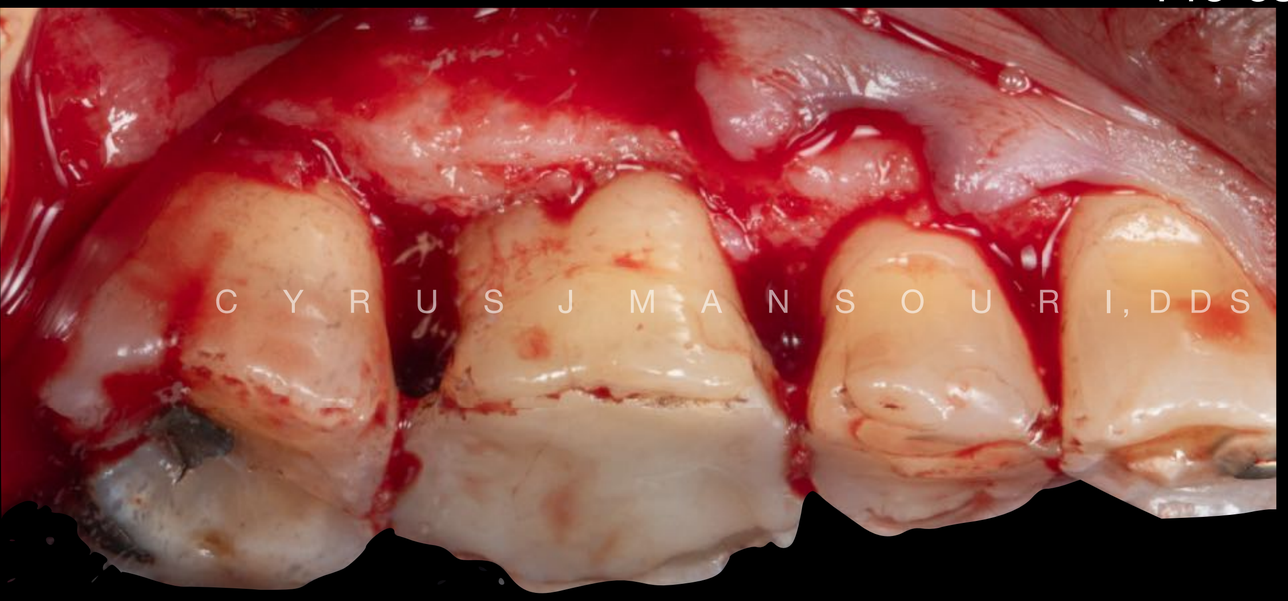


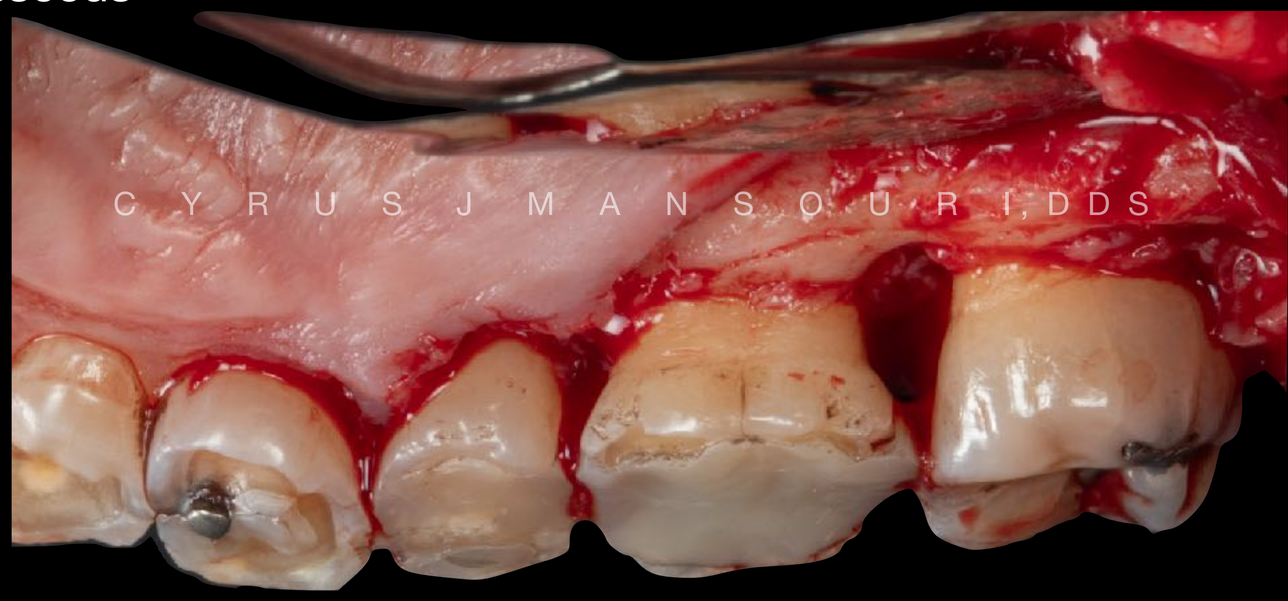




OSSEOUS SURGERY

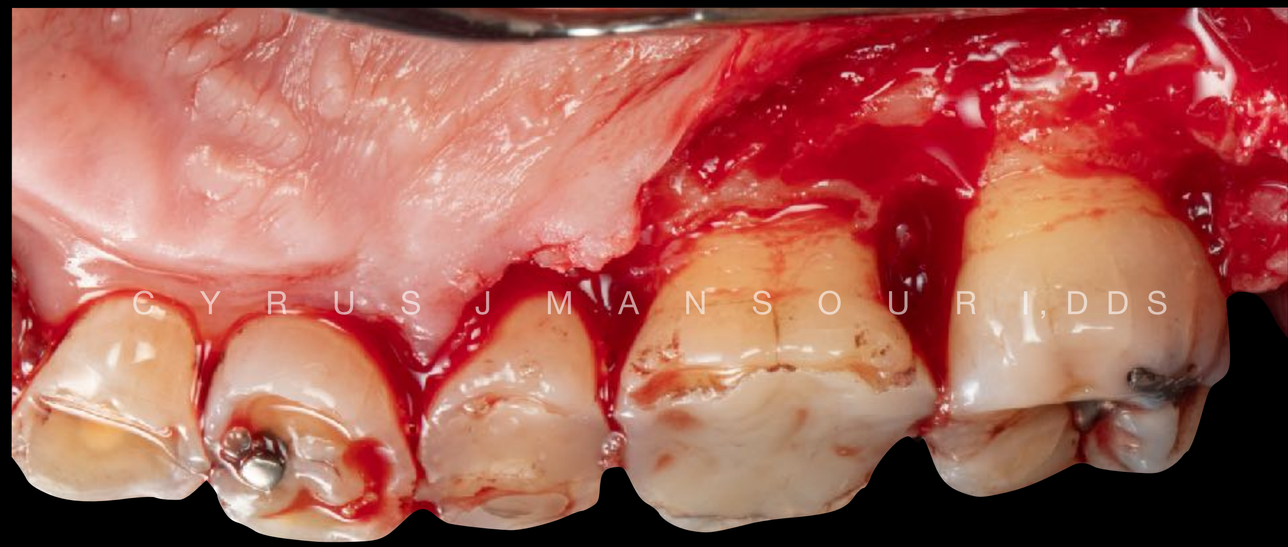
Pre-osseous





Post-osseous





BEFORE





AFTER





PERIODONTAL REGENERATION





PD: 10 mm

BOP

NON-SURGICAL THERAPY



MICRO-MINI



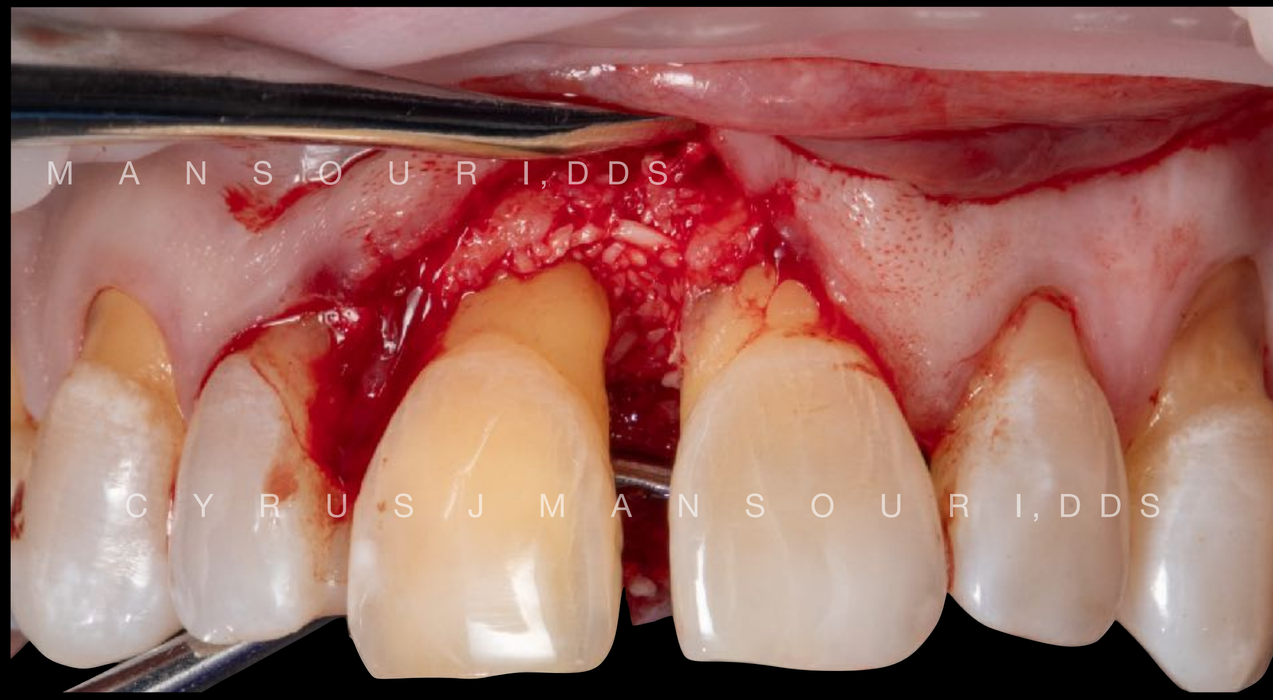
CYRUS J MANSOURI, DDS

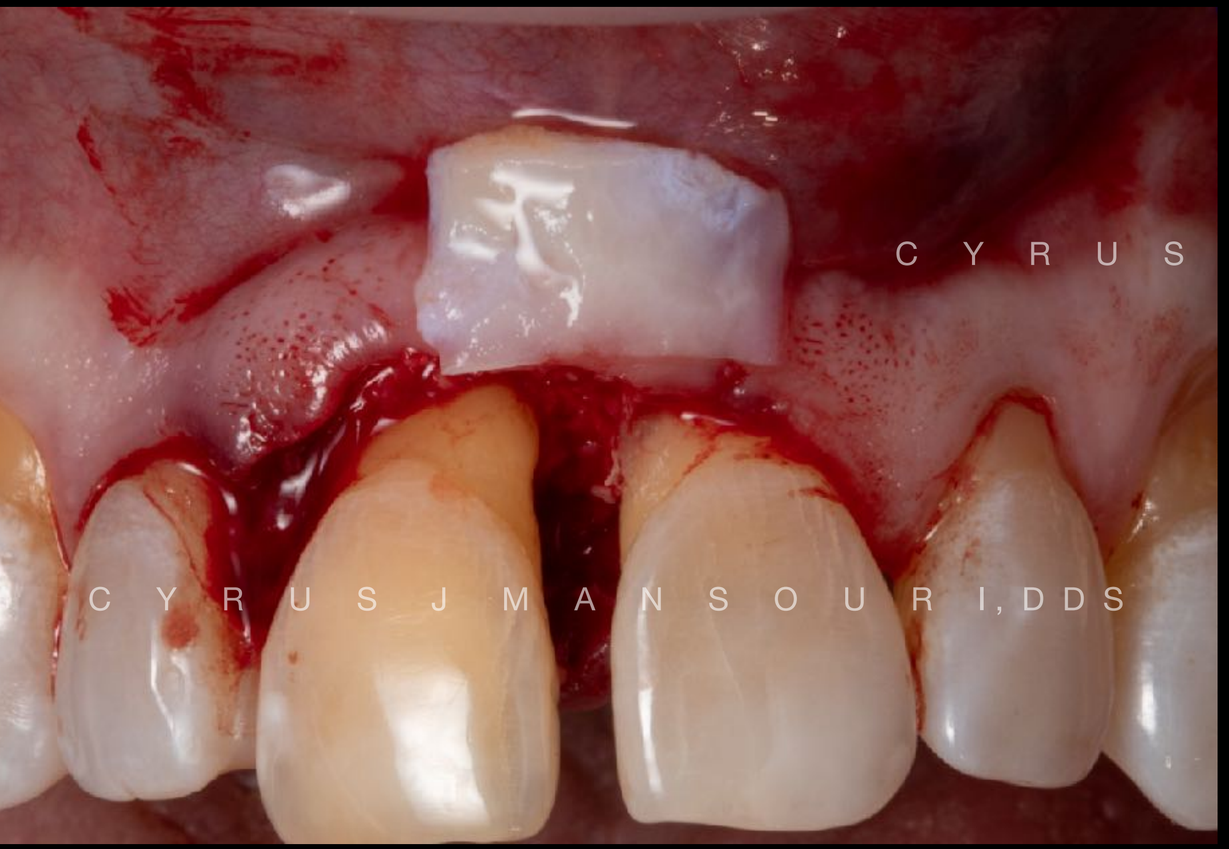

C Y R U S J M A N S O U R I, D D S

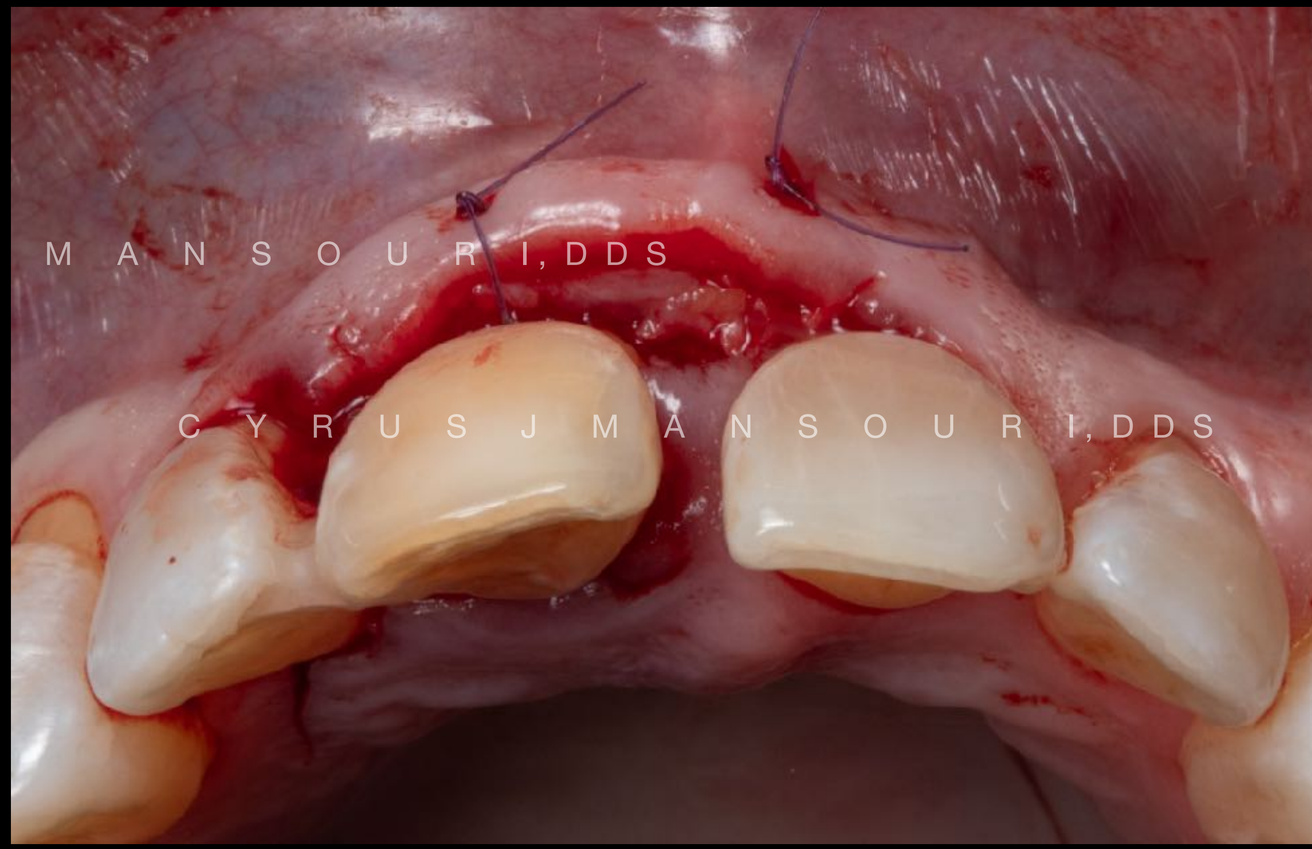

C Y R U S J M A N S O U R I, D D S

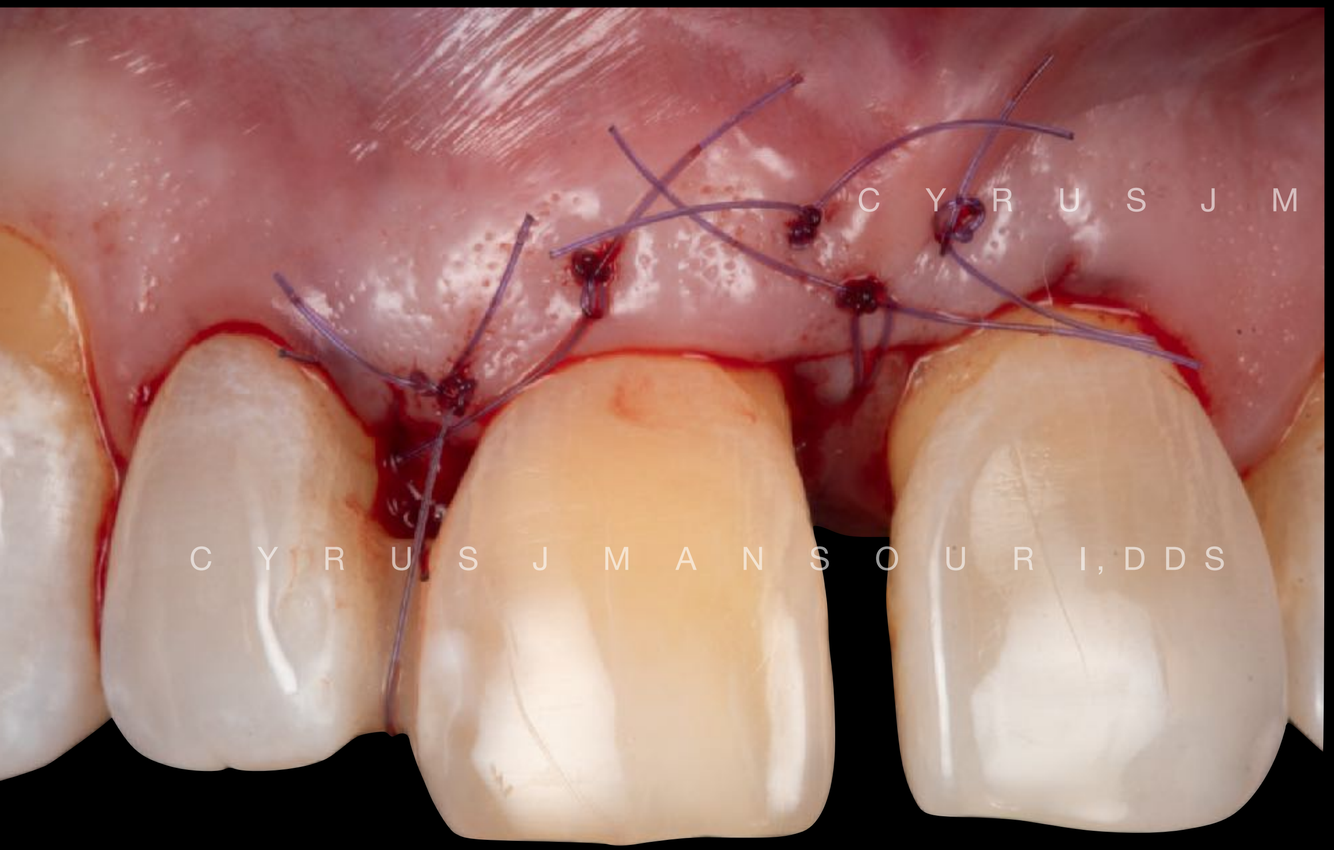

C Y R U S J M A N S O U R I, D D S
C Y R U S J M A N S O U R I, D D S

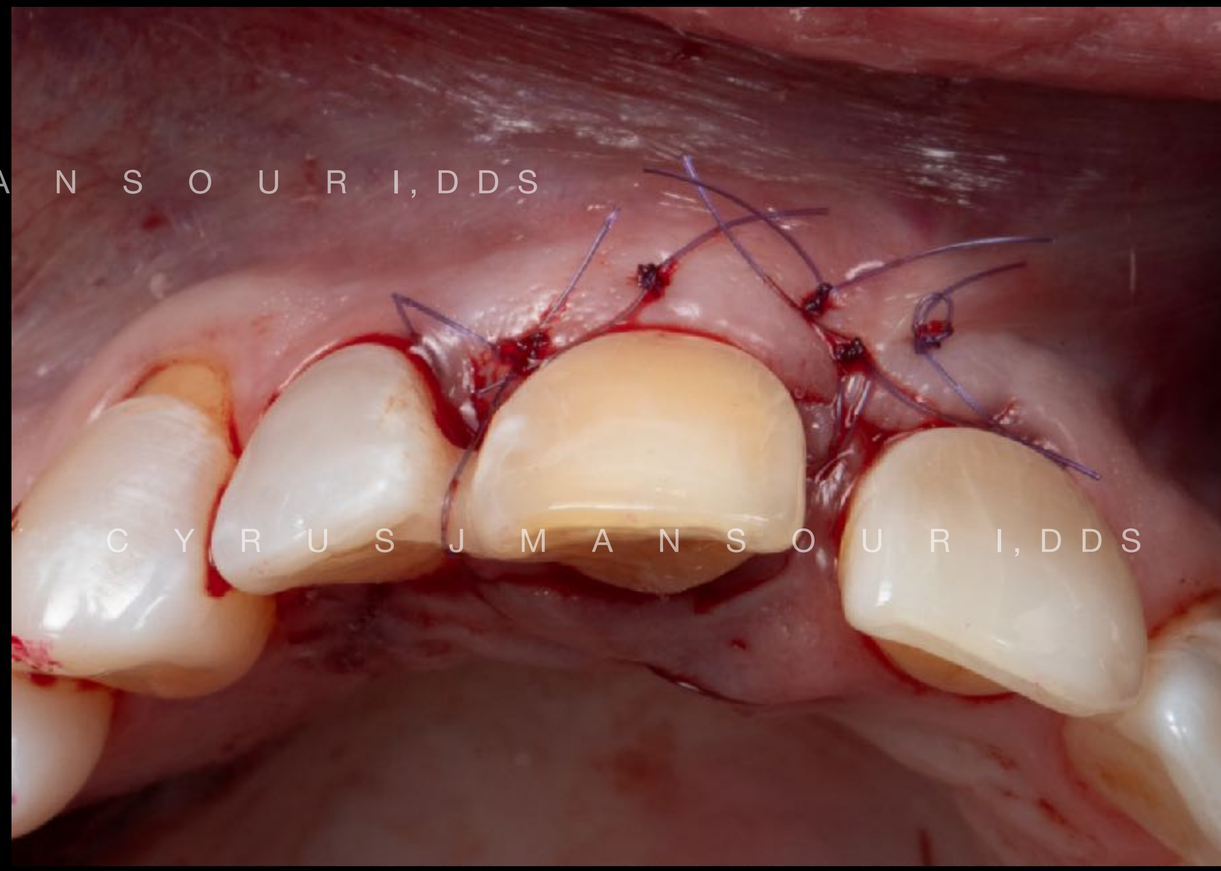

C Y R U S J M A N S O U R I, D D S


C Y R U S J M A N S O U R I, D D S
C Y R U S J M A N S O U R I, D D S


C Y R U S J M A N S O U R I, D D S
C Y R U S J M A N S O U R I, D D S


C Y R U S J M A N S O U R I, D D S
C Y R U S J M A N S O U R I, D D S


C Y R U S J M A N S O U R I, D D S


C Y R U S J M A N S O U R I, D D S

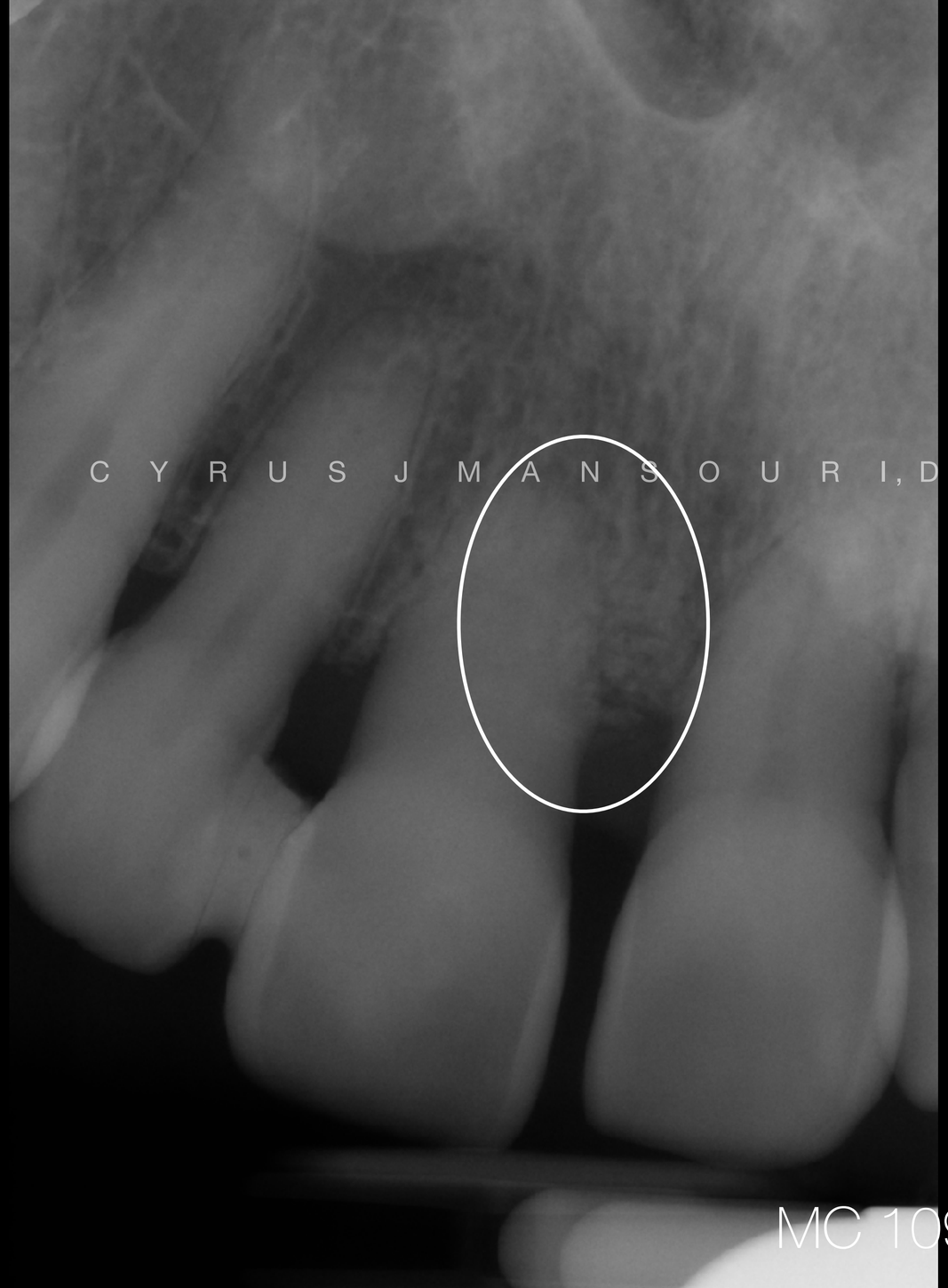


BEFORE

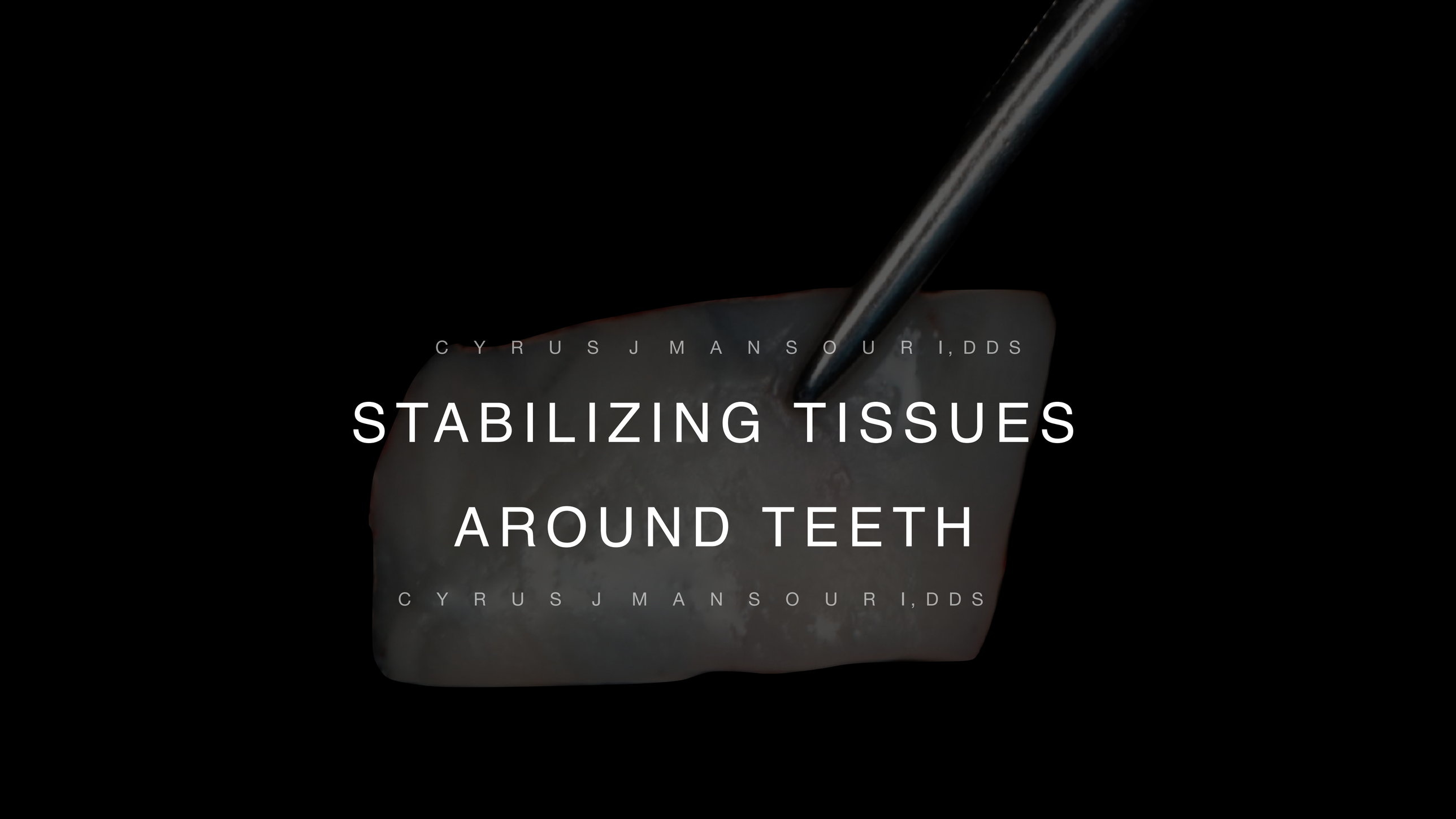


AFTER





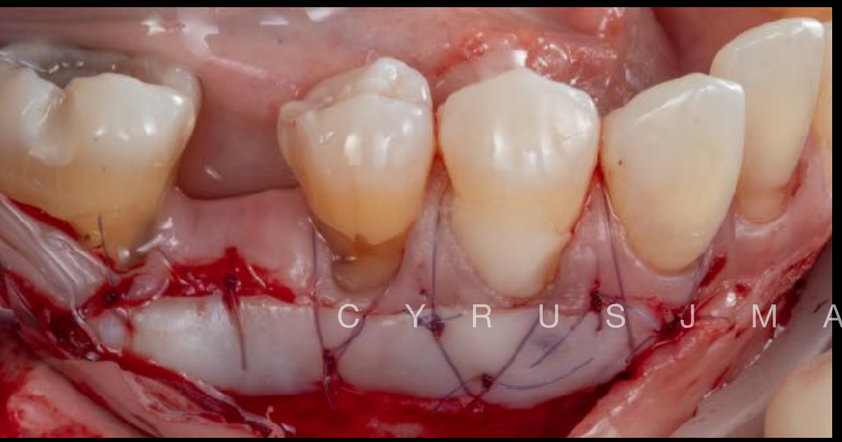
MC 109445



C Y R U S J M A N S O U R I, D D S

AUGMENTING SOFT TISSUE AROUND TEETH

FREE GINGIVAL GRAFT





CORONALLY ADVANCED FLAP

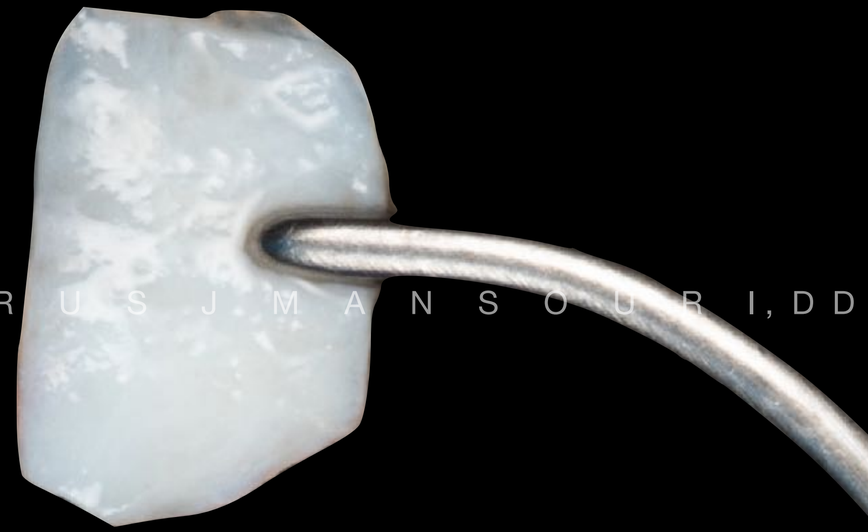
TUNNEL




C Y R U S J M A N S O U R I, D D S
C Y R U S J M A N S O U R I, D D S


C Y R U S J M A N S O U R I, D D S

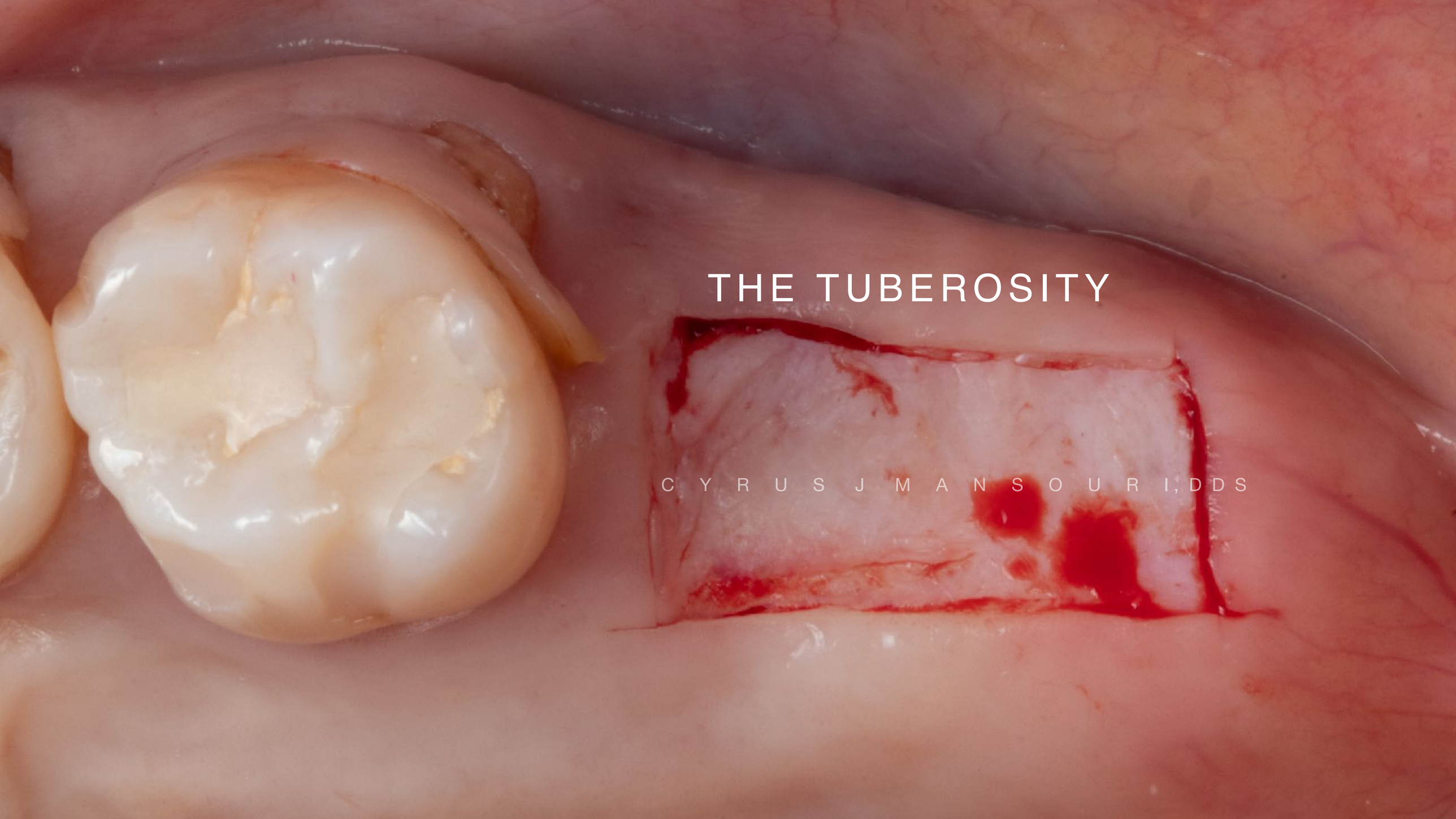

C Y R U S J M A N S O U R I, D D S


C Y R U S J M A N S O U R I, D D

PALATAL HARVESTING TECHNIQUES






THE TUBEROSITY
CYRUS J MANSOURI, DDS


C Y R U S J M A N S O U R I, D D S







FREE GINGIVAL GRAFT

Functional tissue

Creeping attachment

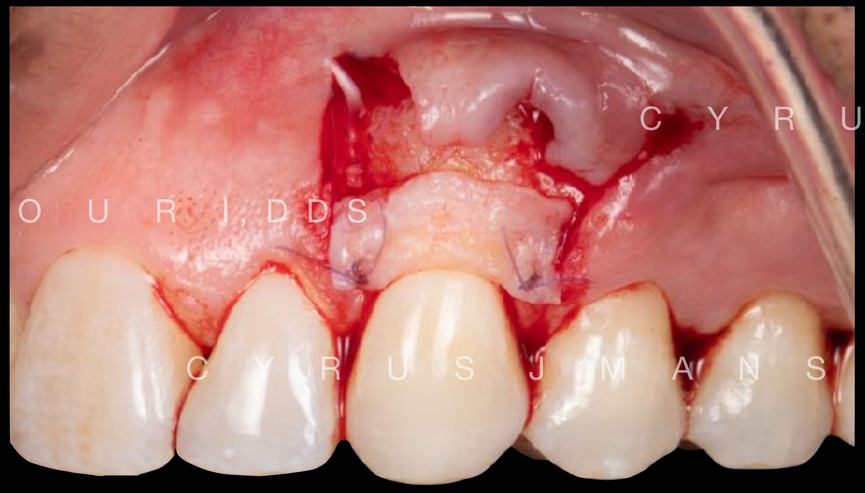
THE CORONALLY ADVANCED FLAP

24-months











BEFORE



CYRUS J MANSOURI, DDS



CYRUS J MANSOURI, DDS

AFTER



CYRUS J MANSOURI, DDS



CYRUS J MANSOURI, DDS



CYRUS J MANSOURI, DDS



CYRUS J MANSOURI, DDS


C Y R U S J M A N S O U R I, D D S


C Y R U S J M A N S O U R I, D D S

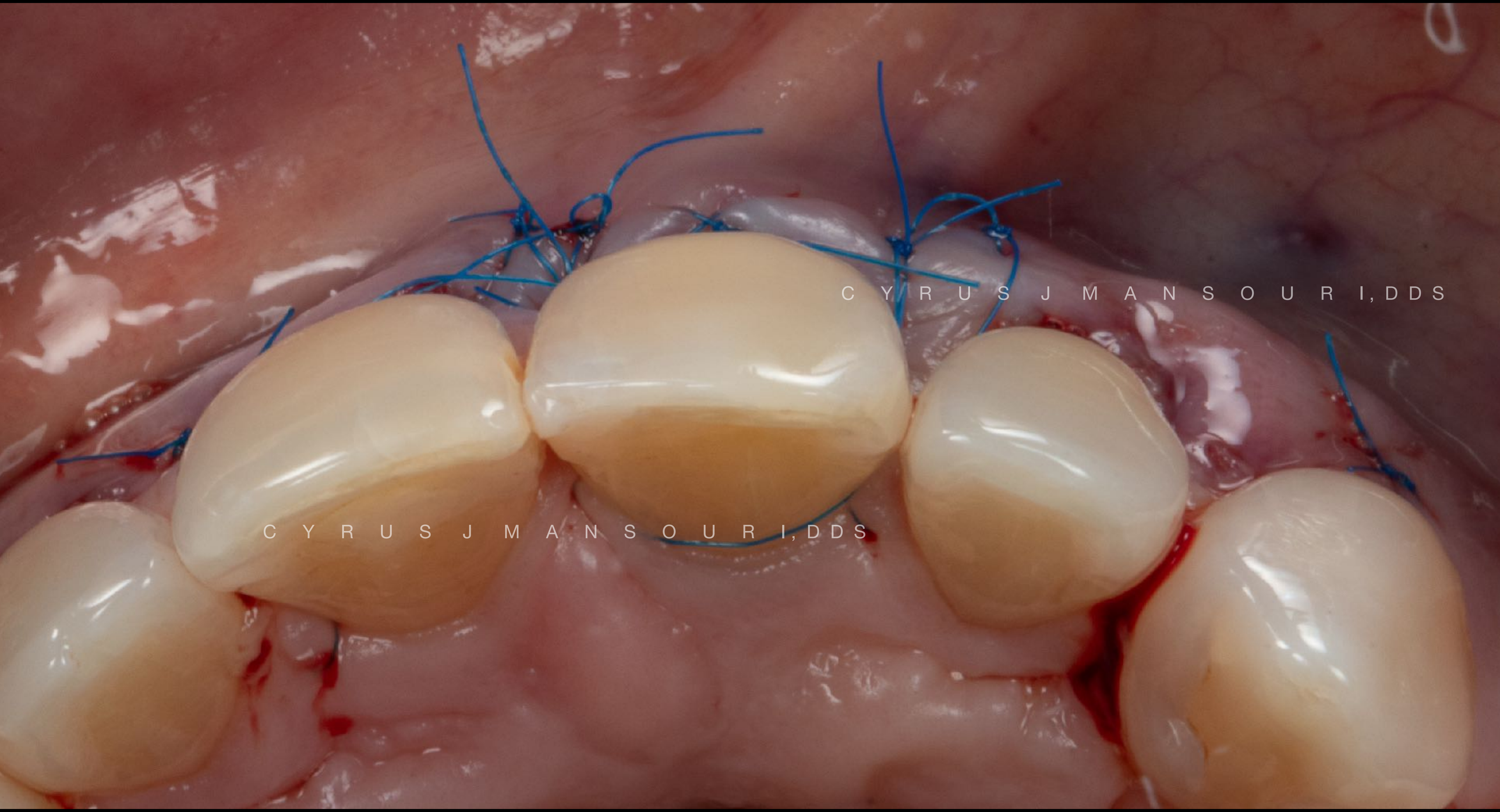

C Y R U S J M A N S O U R I, D D S


C Y R U S J M A N S O U R I, D D S


CYRUS J MANSOURI, DDS
CYRUS J MANSOURI, DDS


C Y R U S J M A N S O U R I, D D S
C Y R U S J M A N S O U R I, D D S


C Y R U S J M A N S O U R I, D D S
C Y R U S J M A N S O U R I, D D S


C Y R U S J M A N S O U R I, D D S
C Y R U S J M A N S O U R I, D D S



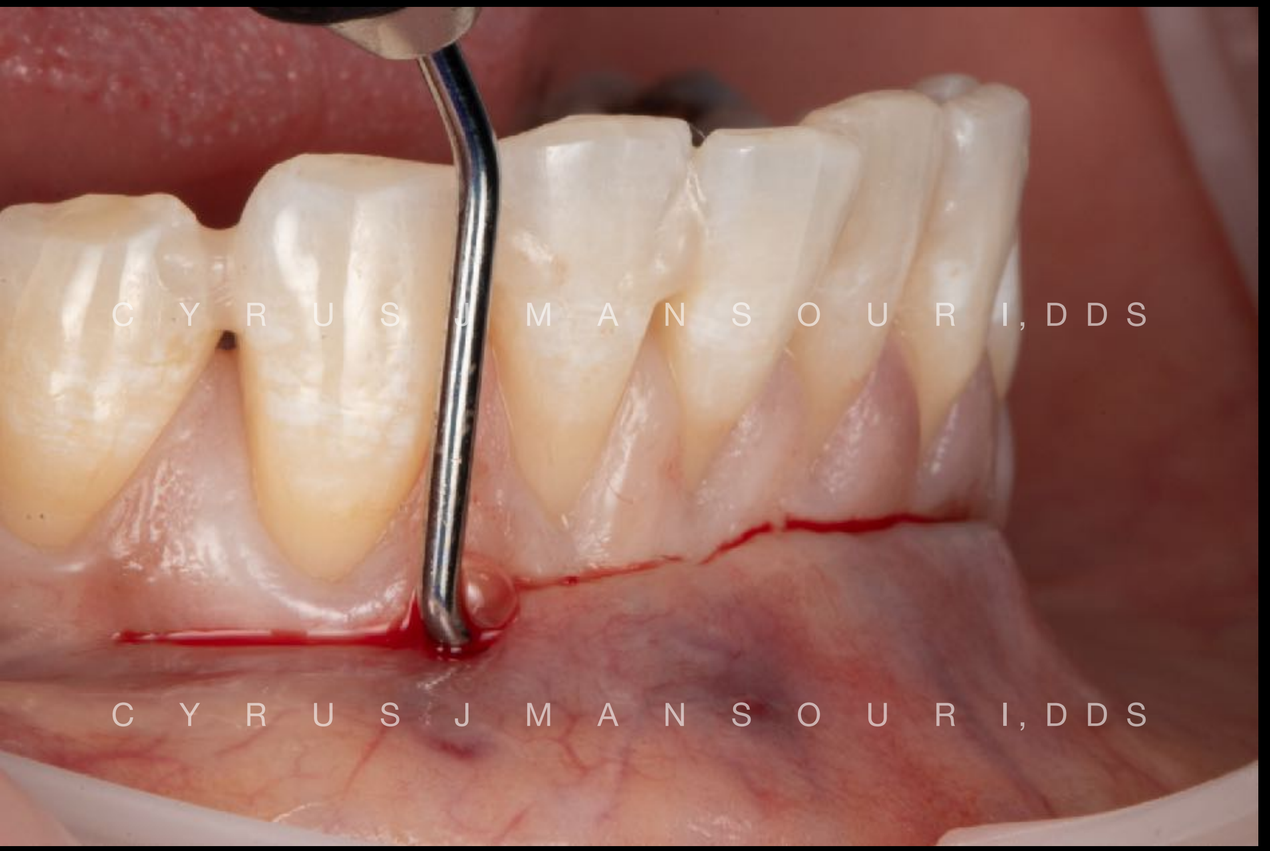


24-months


C Y R U S J M A N S O U R I, D D S
C Y R U S J M A N S O U R I, D D S

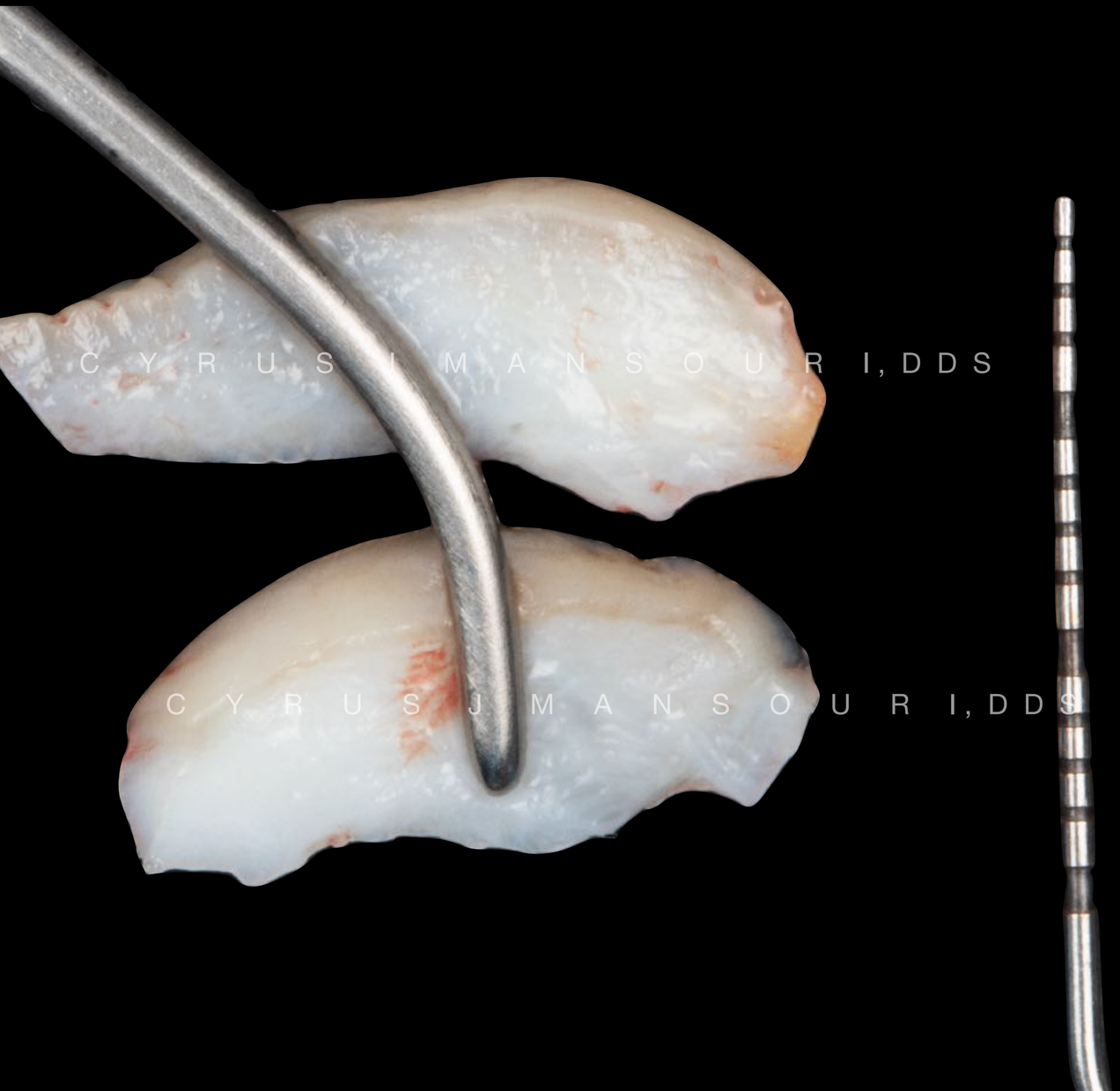

C Y R U S J M A N S O U R I, D D S
C Y R U S J M A N S O U R I, D D S


C Y R U S J M A N S O U R I, D D S
C Y R U S J M A N S O U R I, D D S


C Y R U S J M A N S O U R I, D D S
C Y R U S J M A N S O U R I, D D S

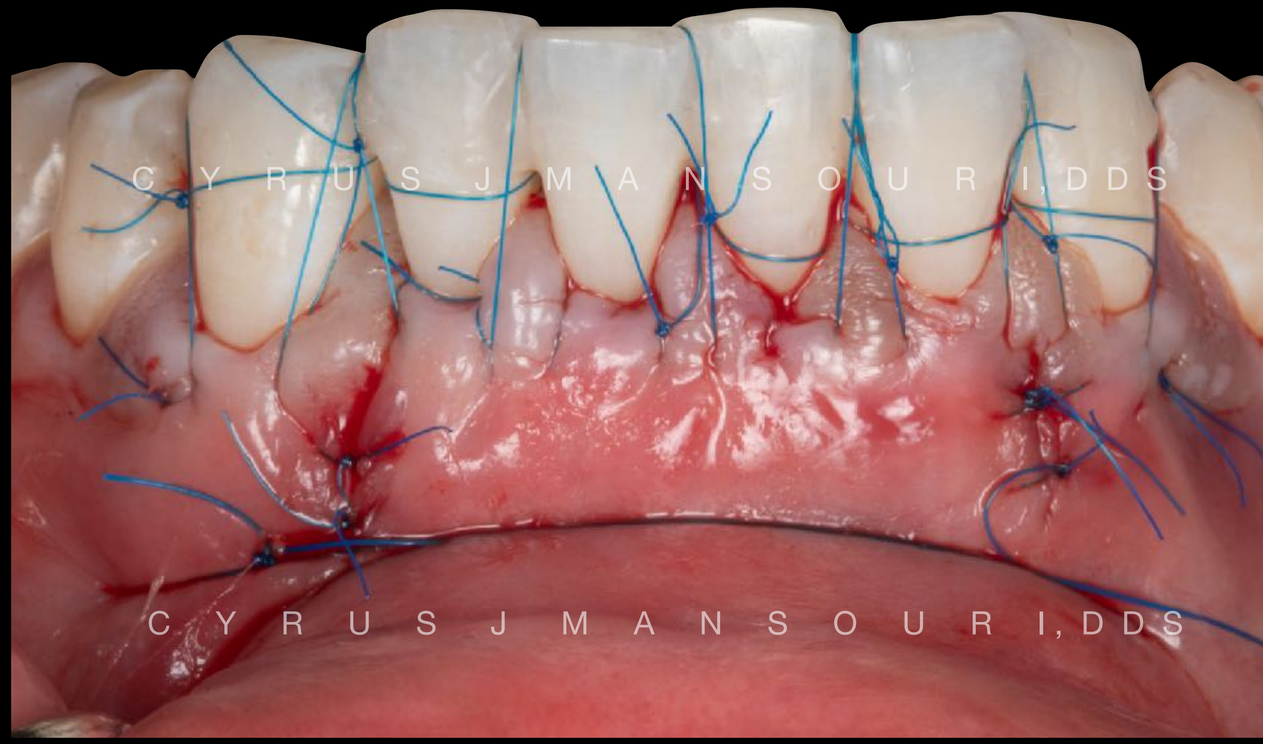

C Y R U S J M A N S O U R I, D D S
C Y R U S J M A N S O U R I, D D S


C Y R U S J M A N S O U R I, D D S
C Y R U S J M A N S O U R I, D D S
C Y R U S J M A N S O U R I, D D S
C Y R U S J M A N S O U R I, D D S


C Y R U S J M A N S O U R I, D D S
C Y R U S J M A N S O U R I, D D S


C Y R U S J M A N S O U R I, D D S
C Y R U S J M A N S O U R I, D D S


C Y R U S J M A N S O U R I, D D S
C Y R U S J M A N S O U R I, D D S


C Y R U S J M A N S O U R I, D D S
C Y R U S J M A N S O U R I, D D S


C Y R U S J M A N S O U R I, D D S
C Y R U S J M A N S O U R I, D D S


C Y R U S J M A N S O U R I, D D S
C Y R U S J M A N S O U R I, D D S


C Y R U S J M A N S O U R I, D D S
C Y R U S J M A N S O U R I, D D S


C Y R U S J M A N S O U R I, D D S
C Y R U S J M A N S O U R I, D D S


C Y R U S J M A N S O U R I, D D S
C Y R U S J M A N S O U R I, D D S

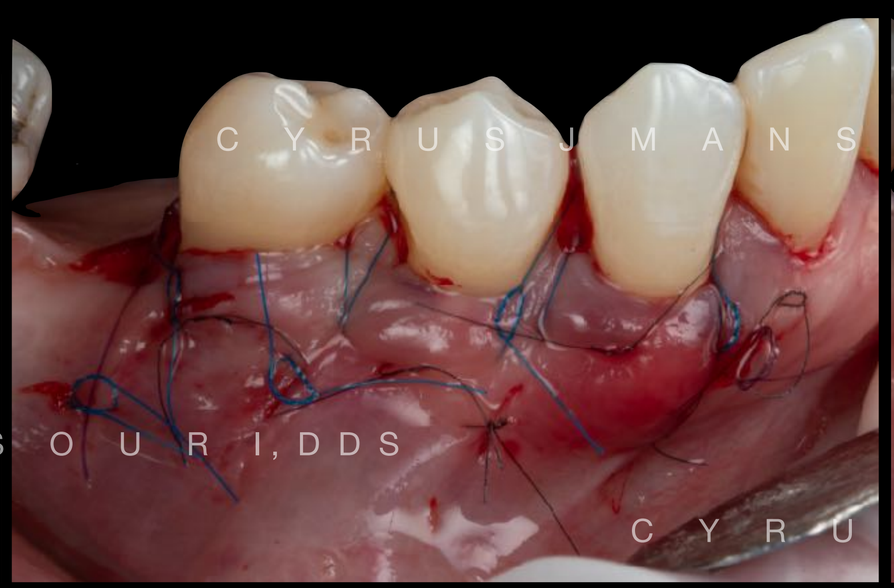

C Y R U S J M A N S O U R I, D D S
C Y R U S J M A N S O U R I, D D S


C Y R U S J M A N S O U R I, D D S
C Y R U S J M A N S O U R I, D D S


C Y R U S J M A N S O U R I, D D S
C Y R U S J M A N S O U R I, D D S


C Y R U S J M A N S O U R I, D D S
C Y R U S J M A N S O U R I, D D S









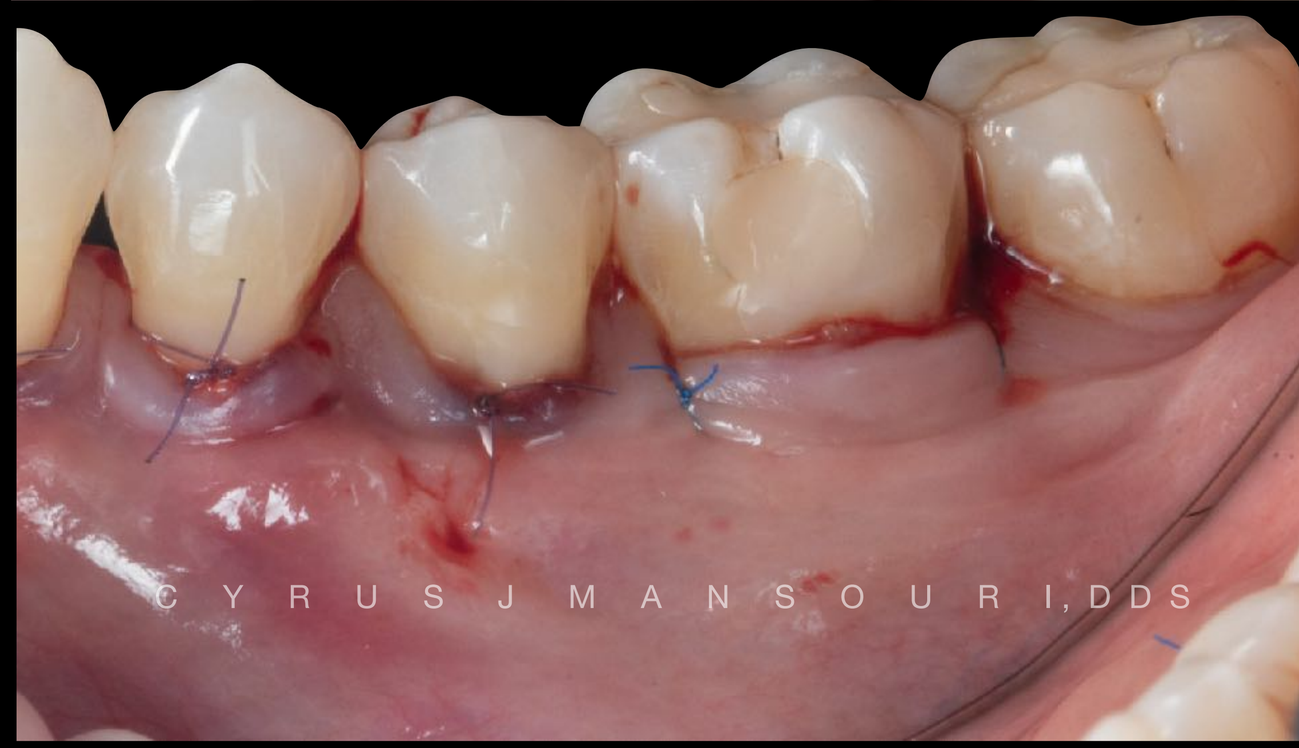


MICROSURGICAL APPROACHES


C Y R U S J M A N S O U R I, D D S


C Y R U S J M A N S O U R I, D D S


C Y R U S J M A N S O U R I, D D S


C Y R U S J M A N S O U R I, D D S


C Y R U S J M A N S O U R I, D D S

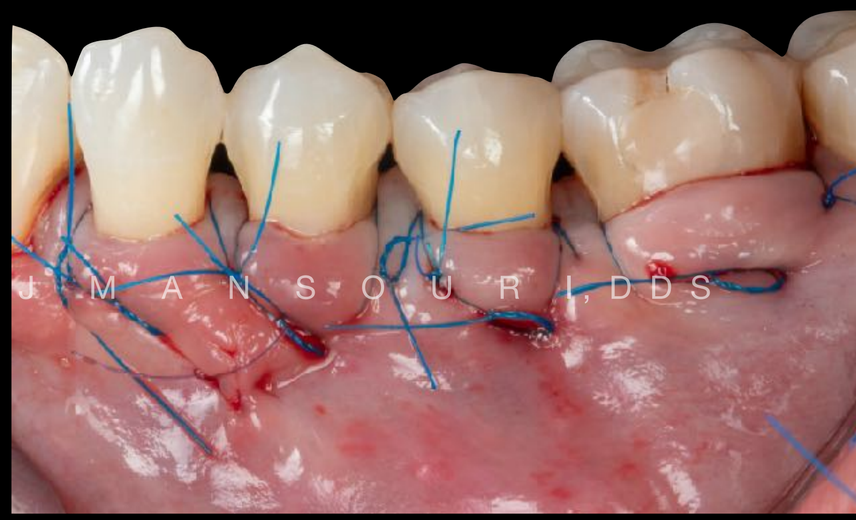

C Y R U S J M A N S O U R I, D D S


C Y R U S J M A N S O U R I, D D S

6-months


C Y R U S J M A N S O U R I, D D S


C Y R U S J M A N S O U R I, D D S


C Y R U S J M A N S O U R I, D D S


C Y R U S J M A N S O U R I, D D S

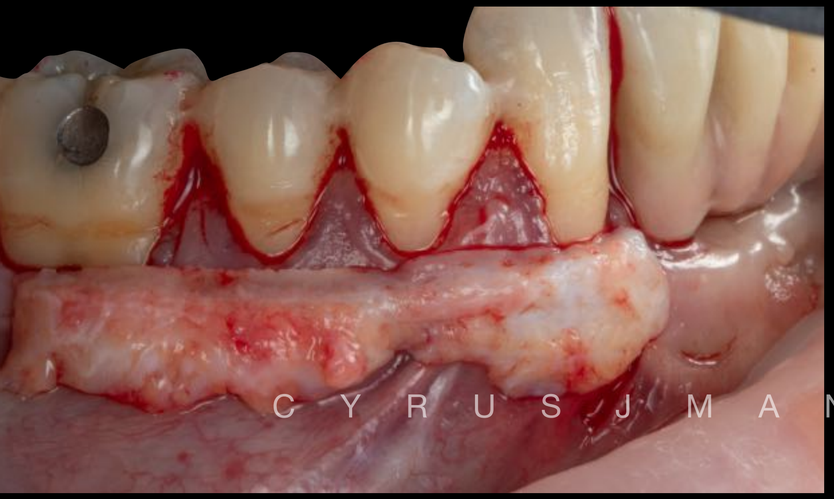

C Y R U S J M A N S O U R I, D D S
C Y R U S J M A N S O U R I, D D S


CYRUS J MANSOURI, DDS
CYRUS J MANSOURI, DDS


CYRUS J MANSOURI, DDS
CYRUS J MANSOURI, DDS









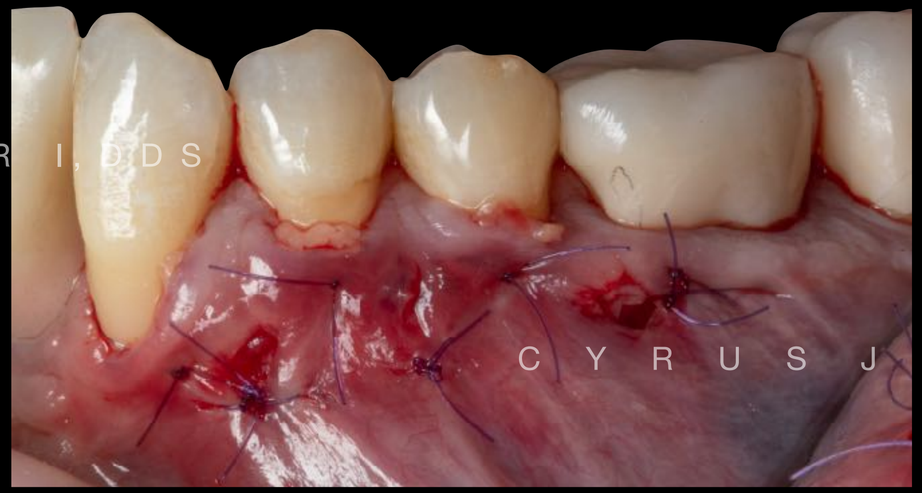


SOFT TISSUE GRAFTING - PATIENT JD











TUNNELING + BOWTIE SUTURES - PATIENT JD

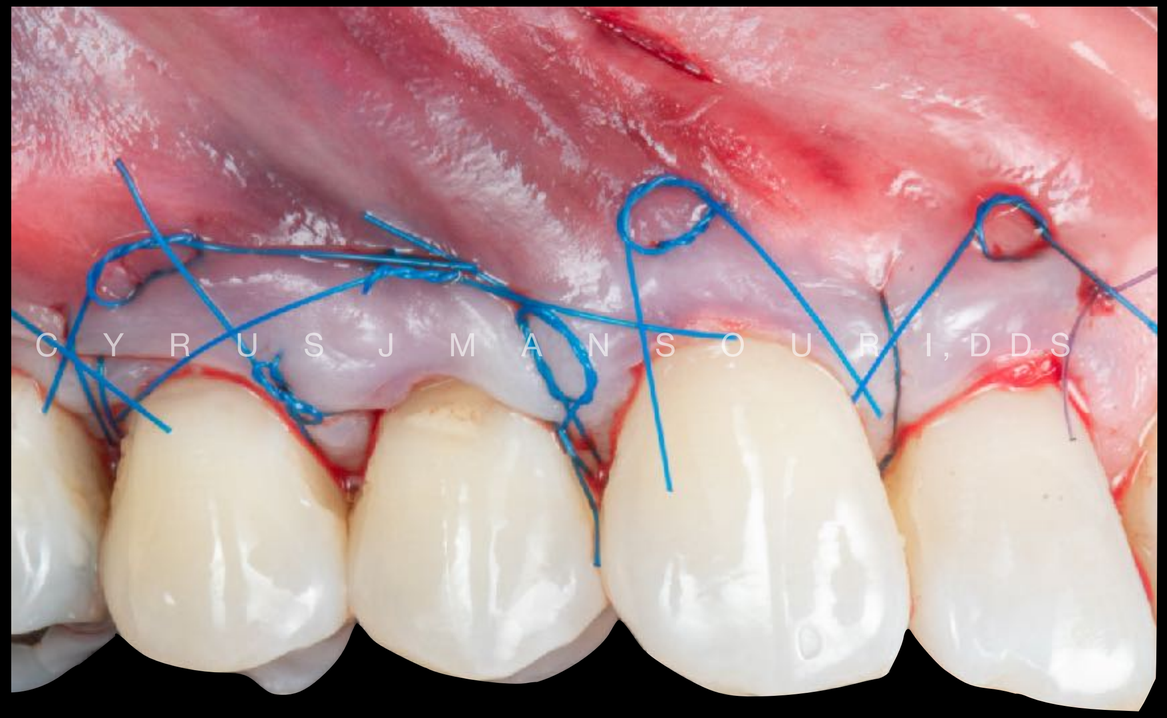


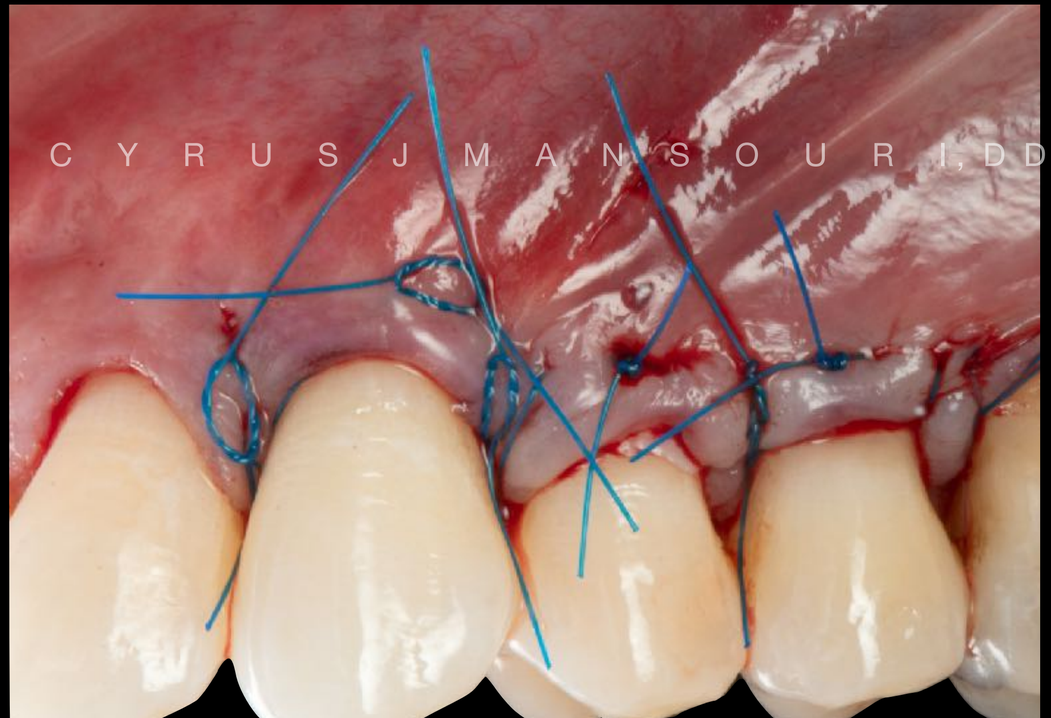


TUNNELING - PATIENT JD

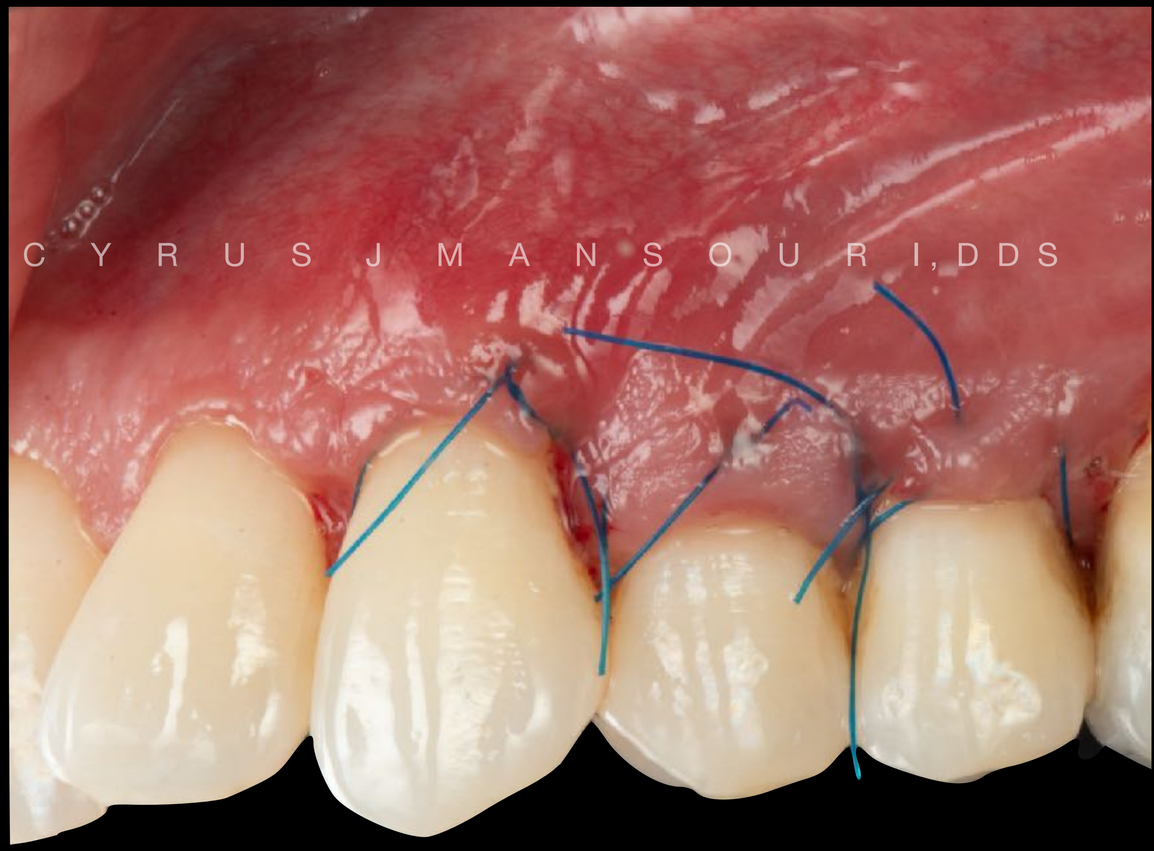

C Y R U S J M A N S O U R I, D D S


C Y R U S J M A N S O U R I, D D S


C Y R U S J M A N S O U R I, D D S


C Y R U S J M A N S O U R I, D D S

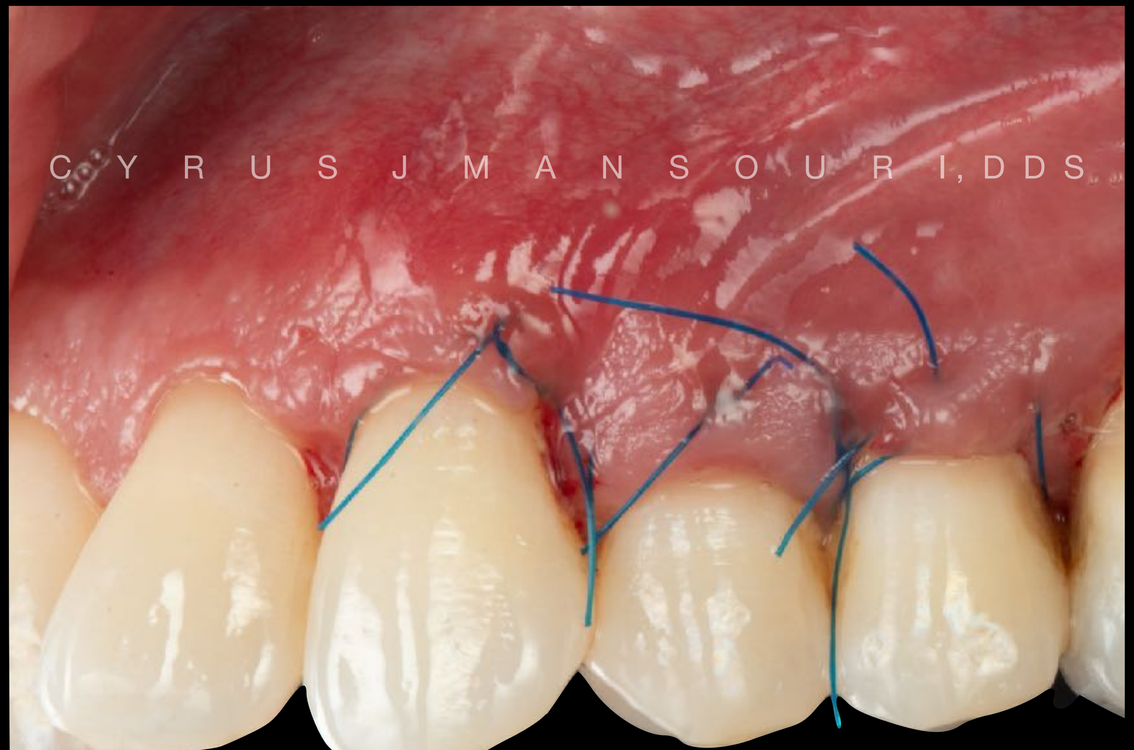

C Y R U S J M A N S O U R I, D D S


C Y R U S J M A N S O U R I, D D S


CYRUS J MANSOURI, DDS

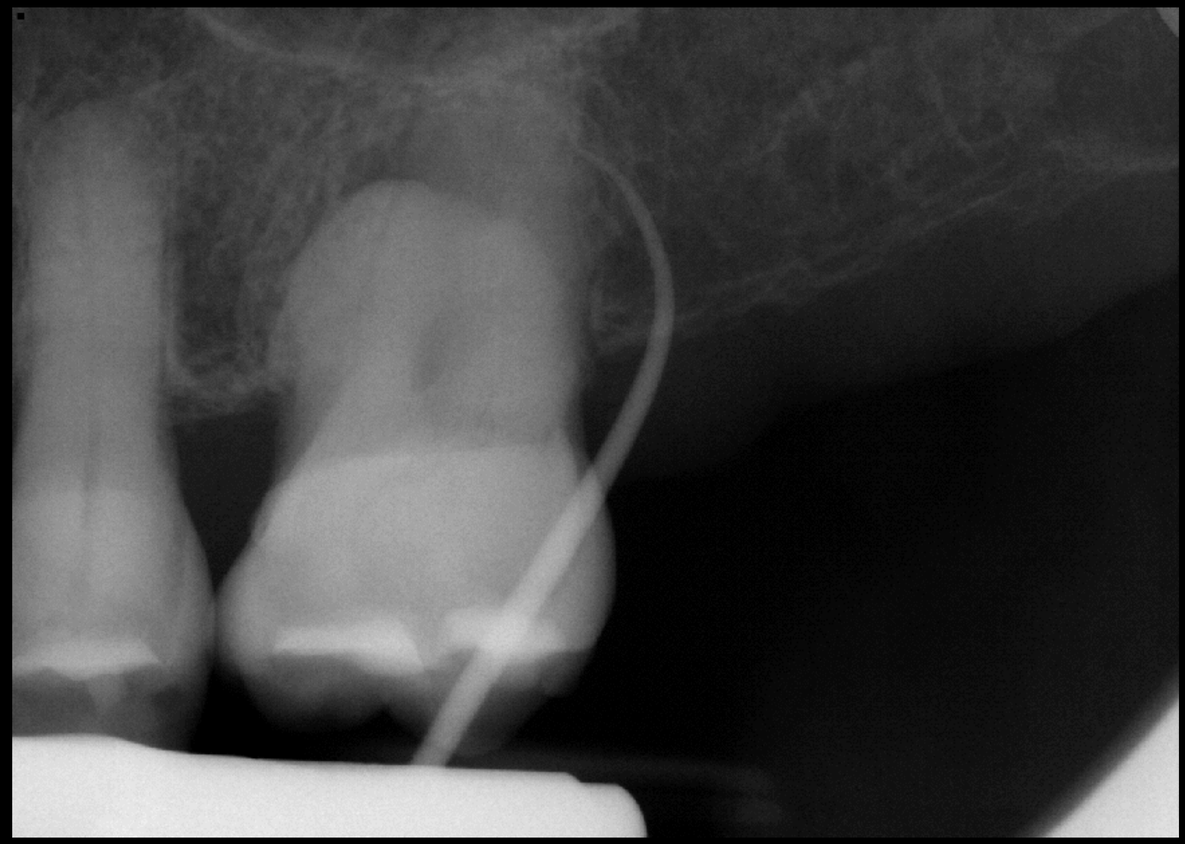

CYRUS J MANSOURI, DDS


CYRUS J MANSOURI, DDS

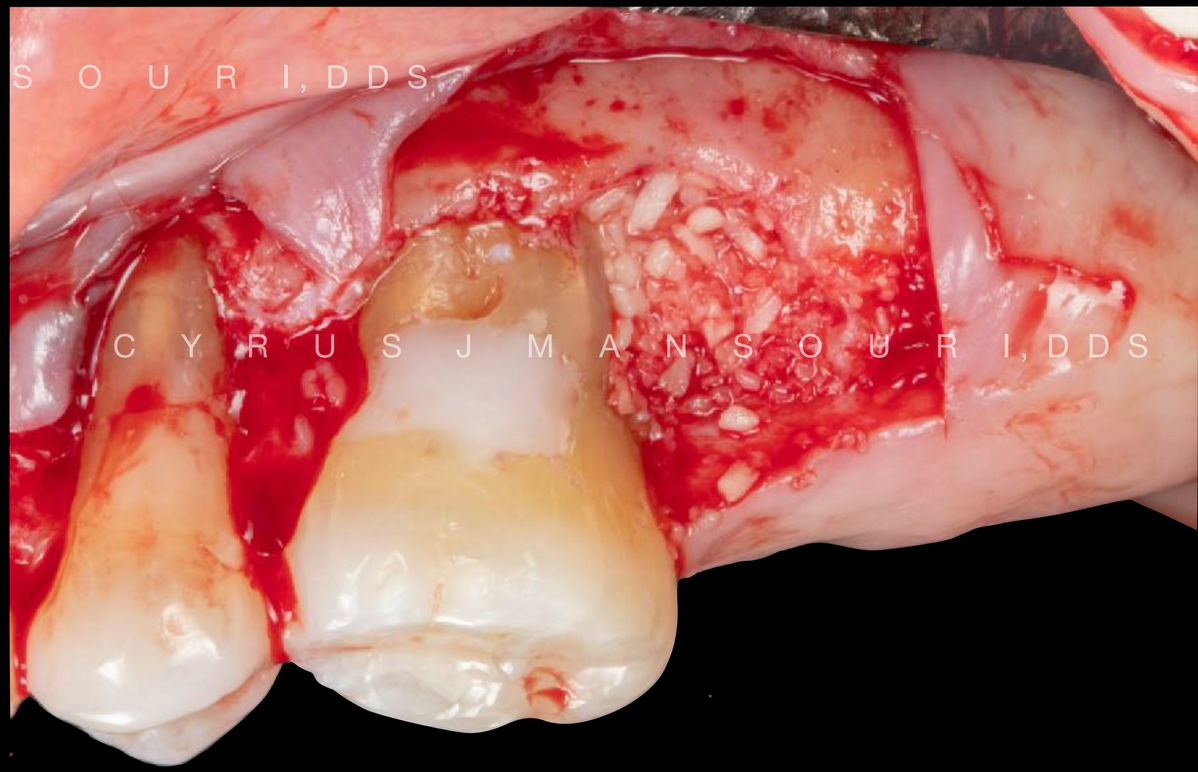

CYRUS J MANSOURI, DDS


C Y R U S J M A N S O U R I, D D S
C Y R U S J M A N S O U R I, D D S


C Y R U S J M A N S O U R I, D D S
C Y R U S J M A N S O U R I, D D S




C Y R U S J M A N S O U R I, D D S
C Y R U S J M A N S O U R I, D D S


C Y R U S J M A N S O U R I, D D S
C Y R U S J M A N S O U R I, D D S


C Y R U S J M A N S O U R I, D D S

C Y R U S J M A N S O U R I, D D S


C Y R U S J M A N S O U R I, D D S
C Y R U S J M A N S O U R I, D D S





PUTTING SKILLS TOGETHER



C Y R U S J M A N S O U R I, D D S

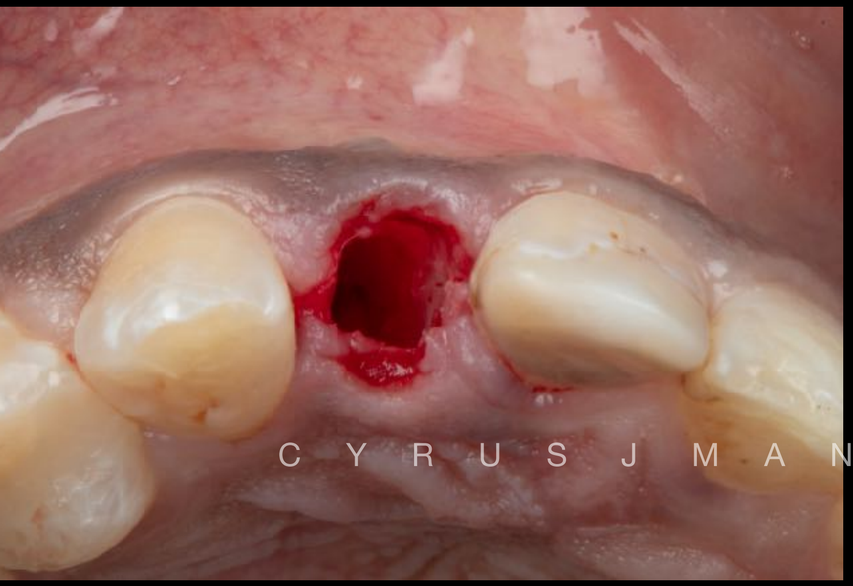
DENTAL IMPLANT SURGERY

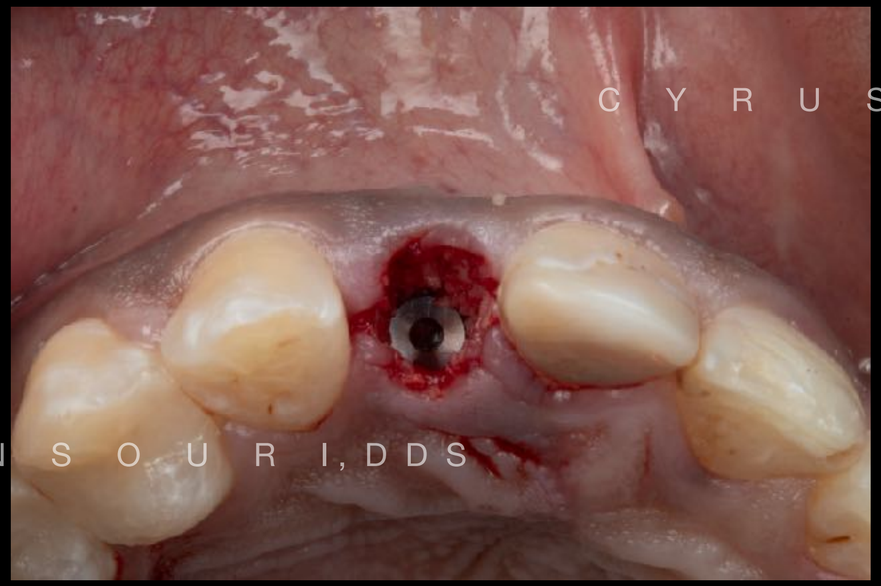

CYRUS J MANSOURI, DDS

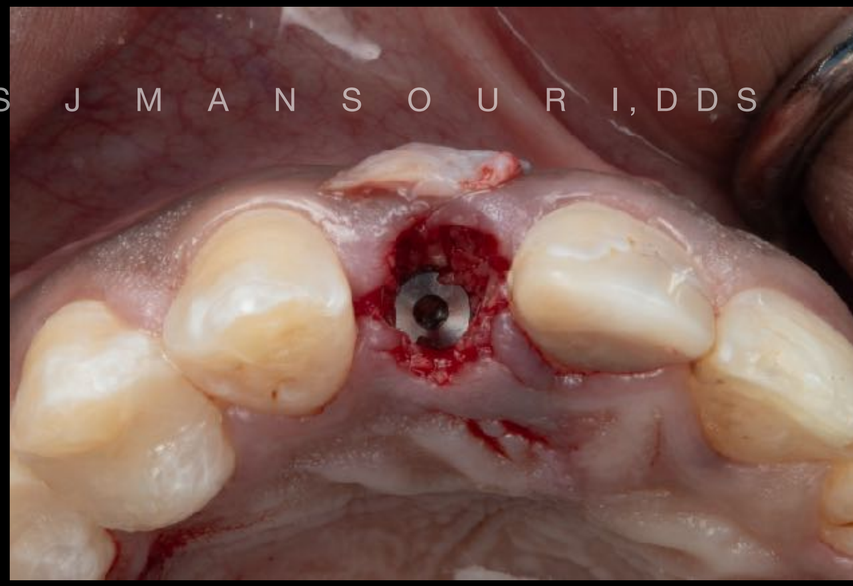




IMMEDIATE IMPLANT + PROVISIONAL





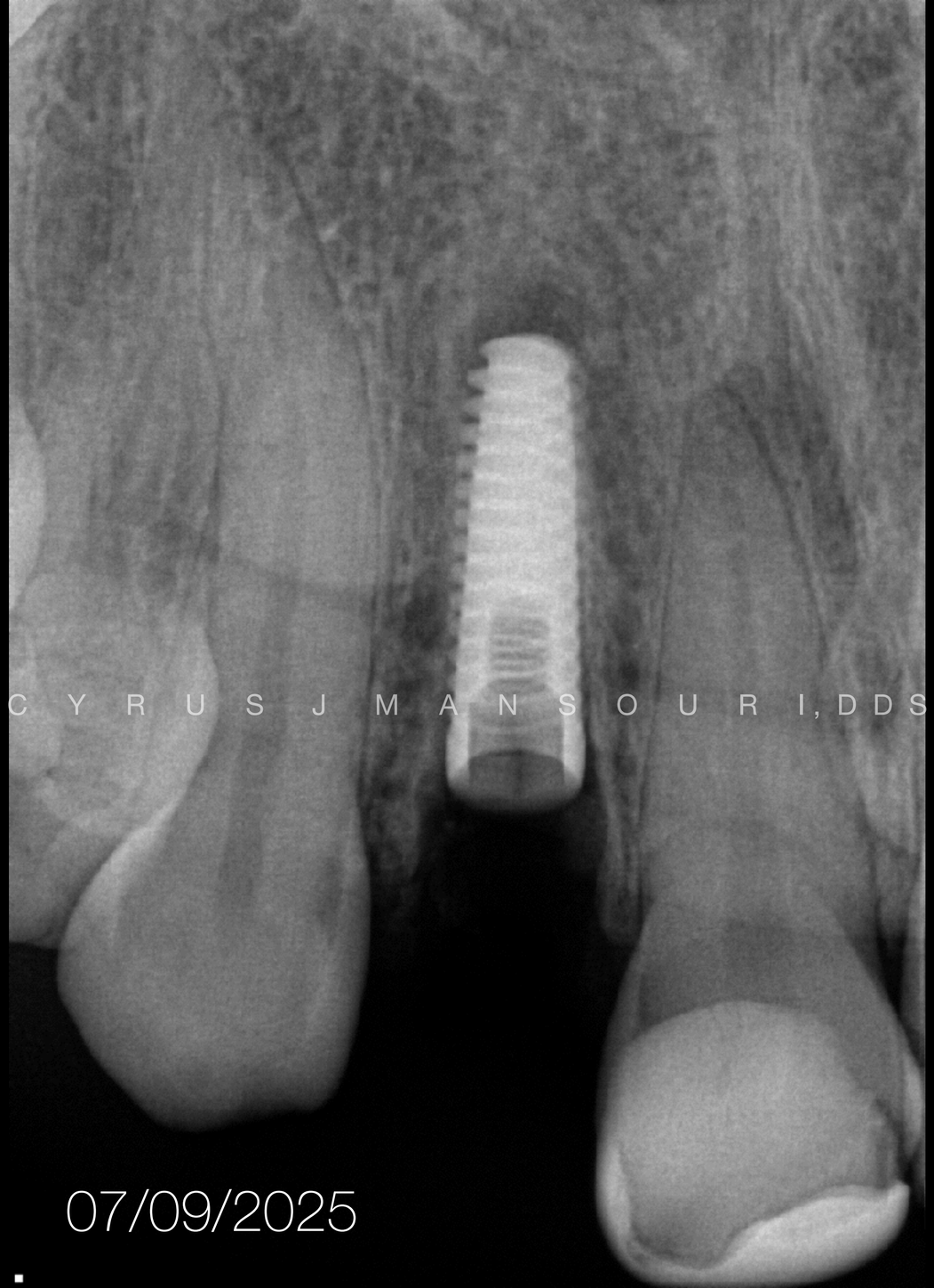


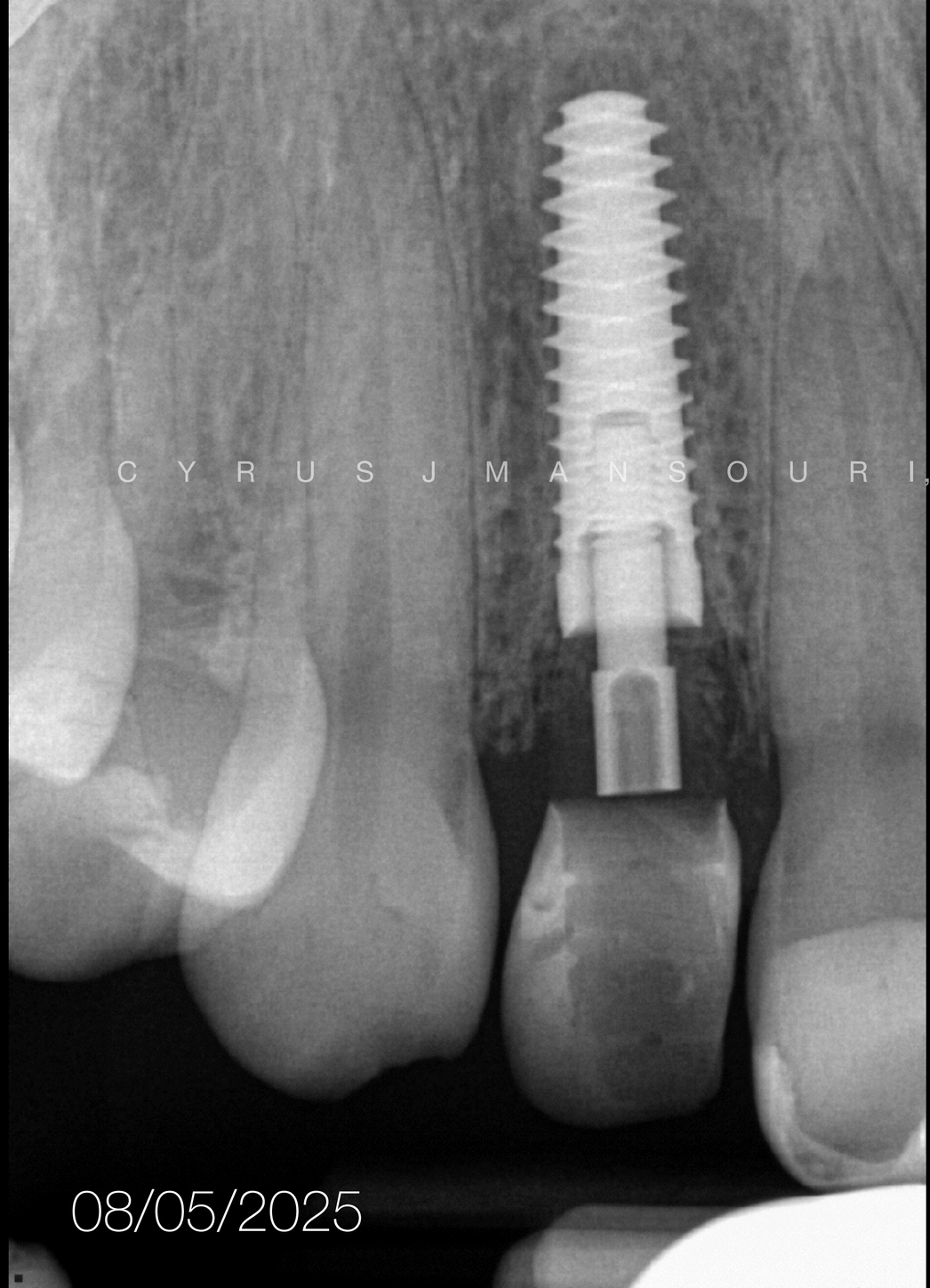
IMMEDIATE IMPLANT + PROVISIONAL





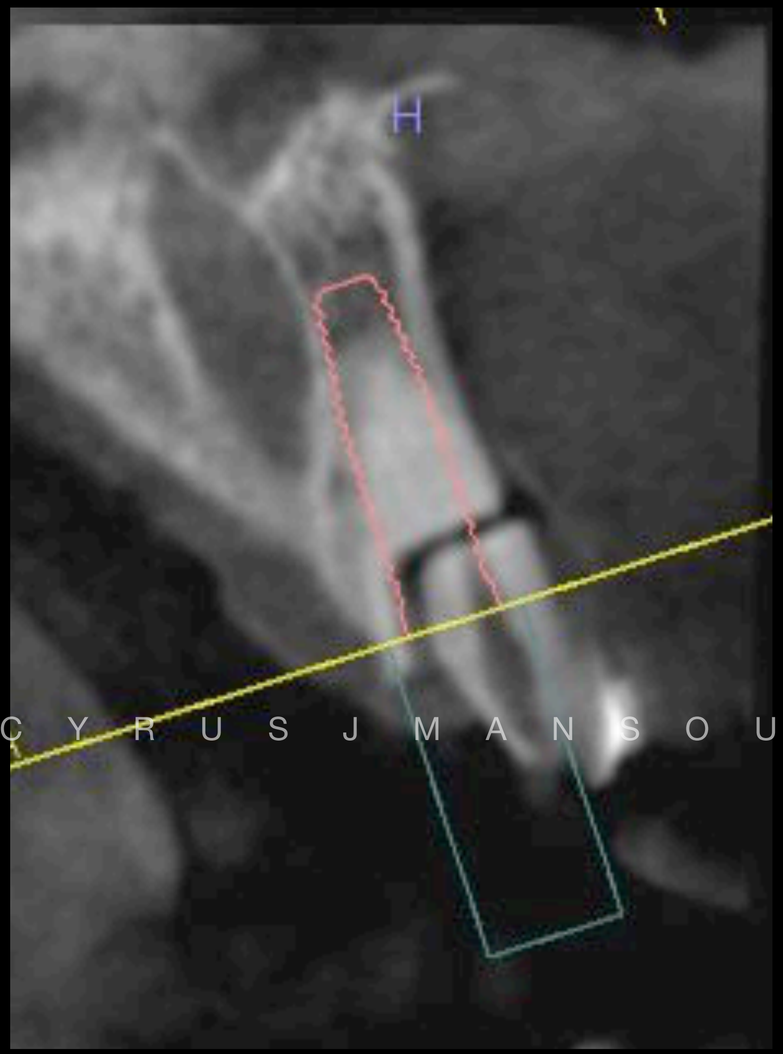
IMMEDIATE IMPLANT + PROVISIONAL


C Y R U S J M A N S O U R I, D D S
07/09/2025

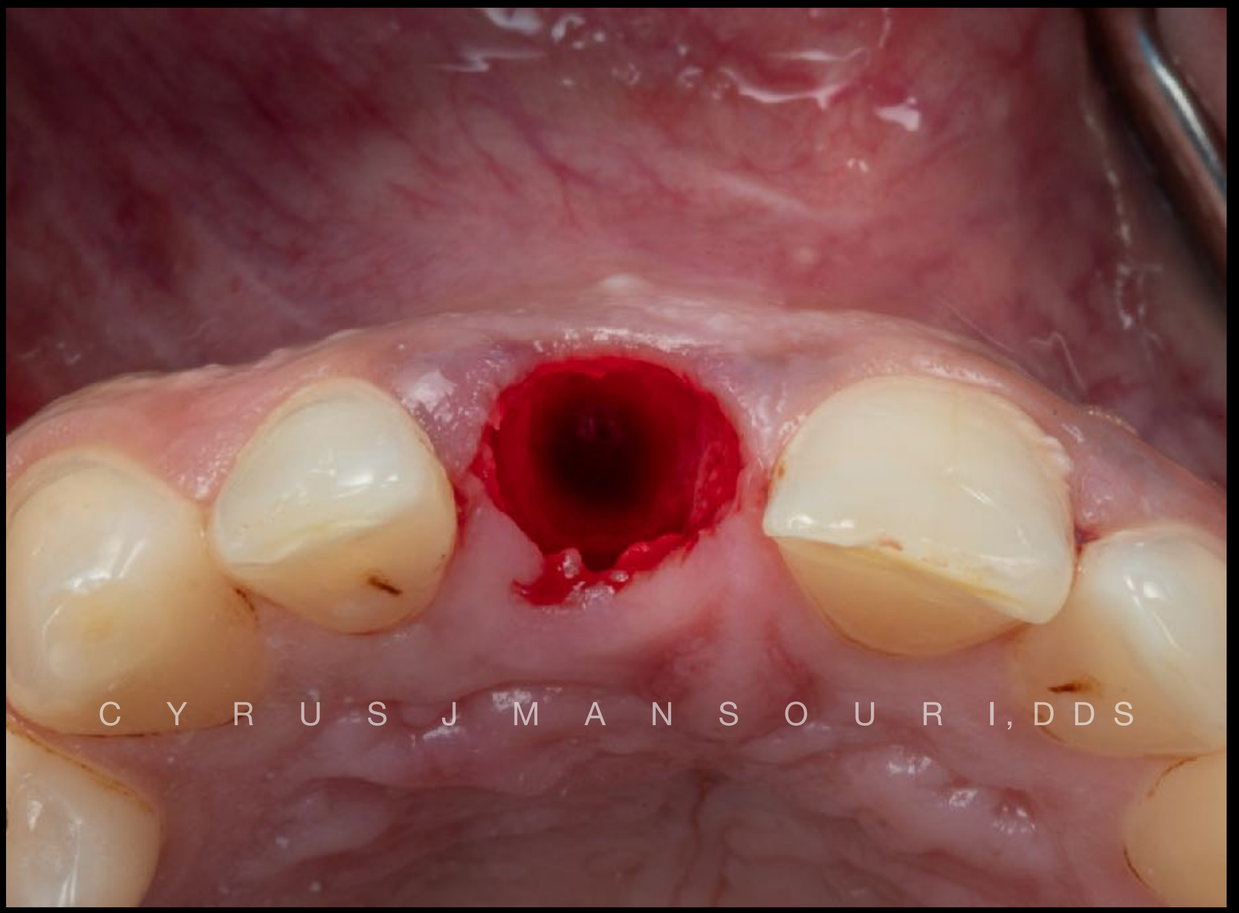

C Y R U S J M A N S O U R I, D D S
08/05/2025

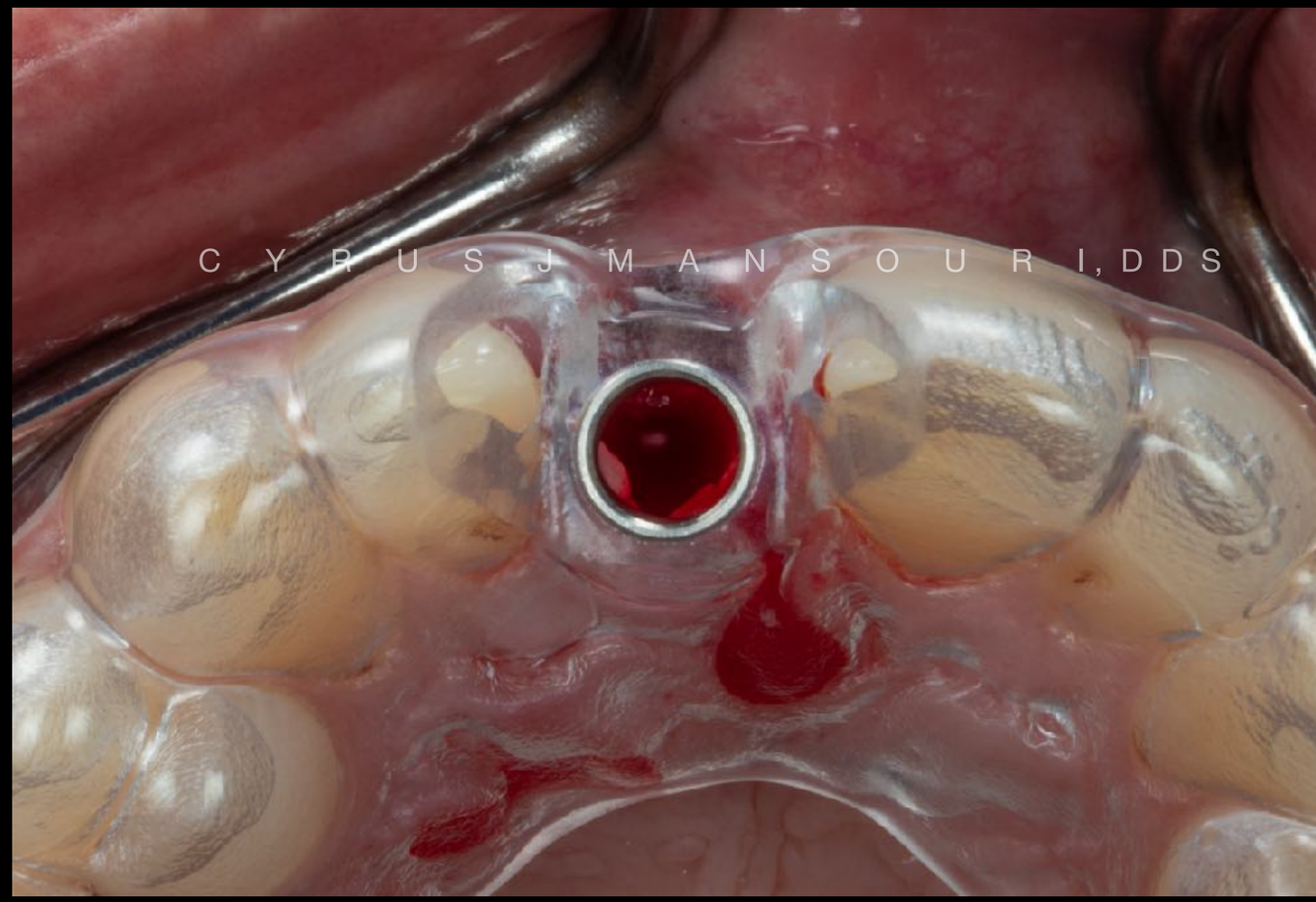

C Y R U S J M A N S O U R I, D D S

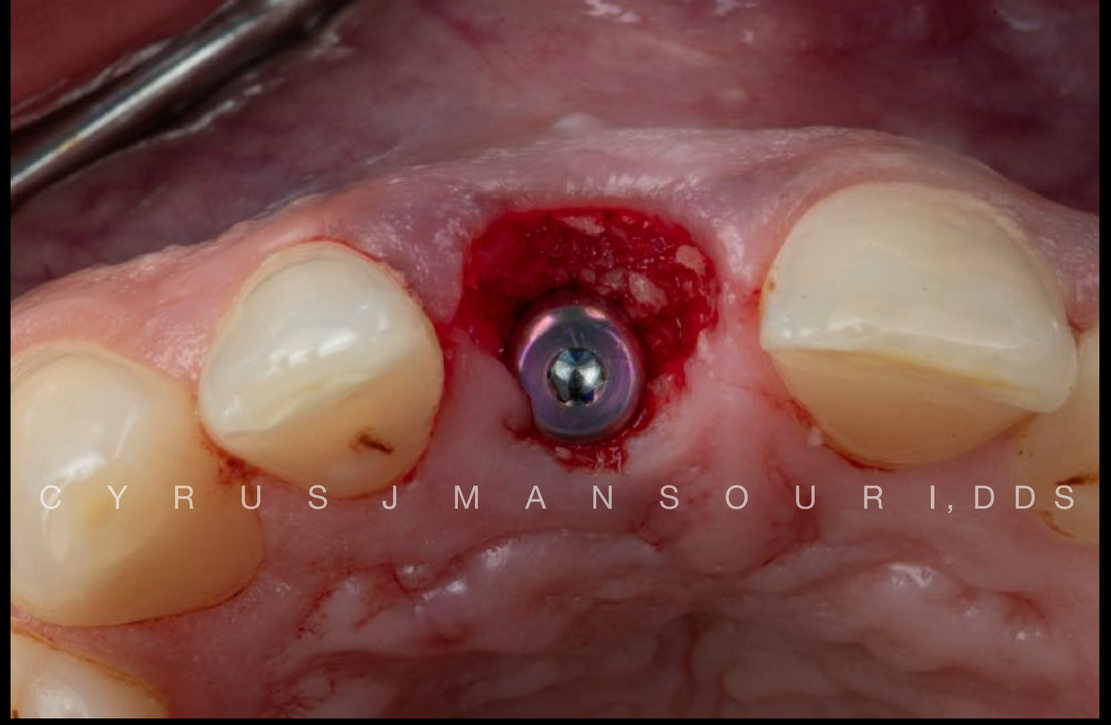

C Y R U S J M A N S O U R I, D D S

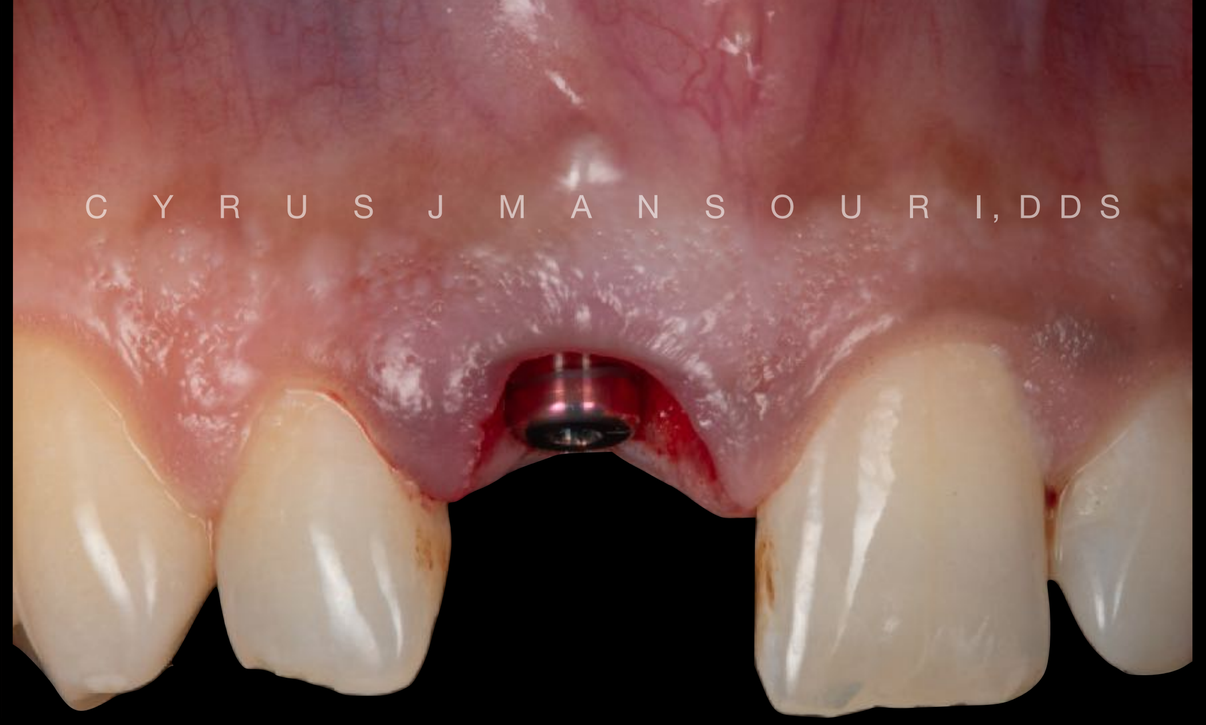

H
C Y R U S J M A N S O U R I, D D S

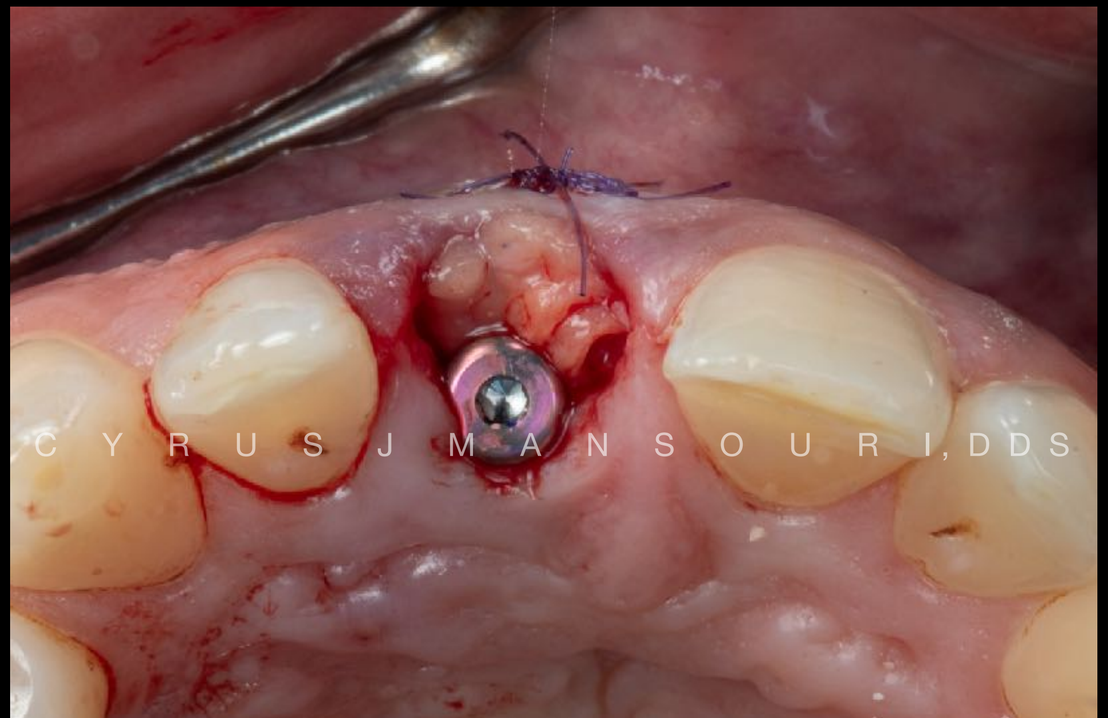

C Y R U S J M A N S O U R I, D D S

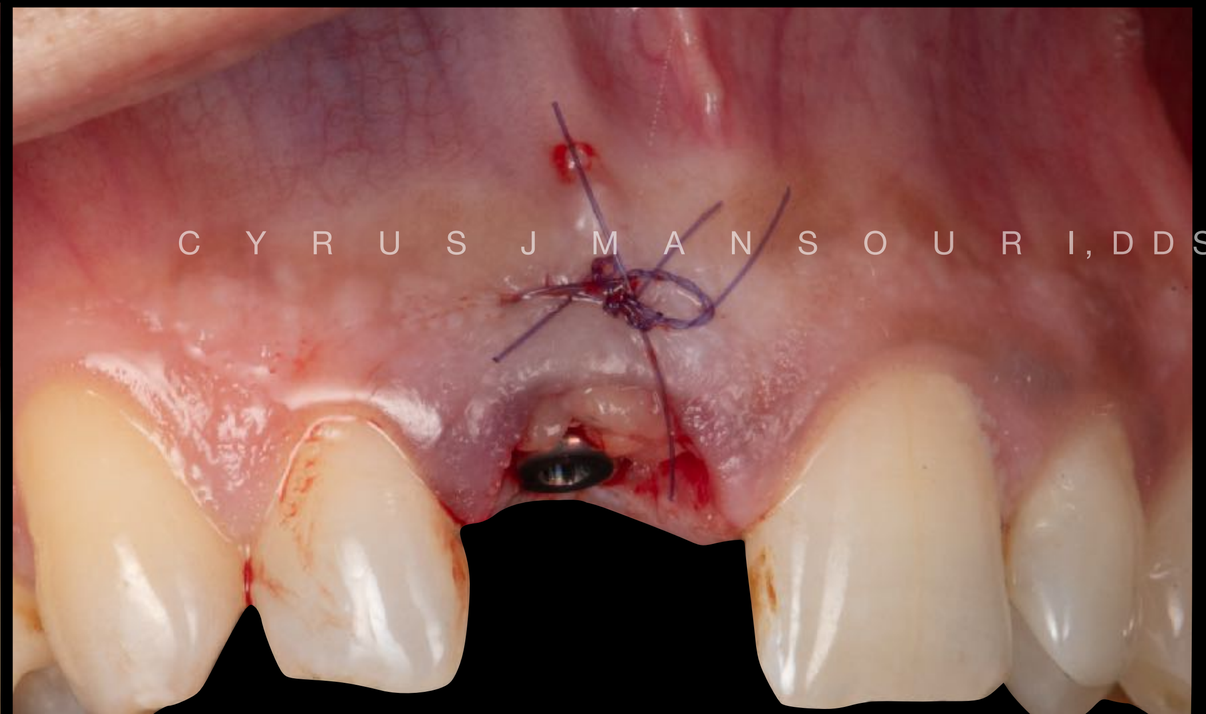

CYRUSJMANSOURI,DDS


CYRUSJMANSOURI,DDS


C Y R U S J M A N S O U R I, D D S


C Y R U S J M A N S O U R I, D D S


C Y R U S J M A N S O U R I, D D S


C Y R U S J M A N S O U R I, D D S


C Y R U S J M A N S O U R I, D D S
C Y R U S J M A N S O U R I, D D S


C Y R U S J M A N S O U R I, D D S
C Y R U S J M A N S O U R I, D D S


C Y R U S J M A N S O U R I, D D S


C Y R U S J M A N S O U R I, D D S


C Y R U S J M A N S O U R I, D D S
C Y R U S J M A N S O U R I, D D S

EMERGENCE PROFILE



C Y R U S J M A N S O U R I, D D S



C Y R U S J M A N S O U R I, D D S


C Y R U S J M A N S O U R I, D D S


C Y R U S J M A N S O U R I, D D S


C Y R U S J M A N S O U R I, D D S

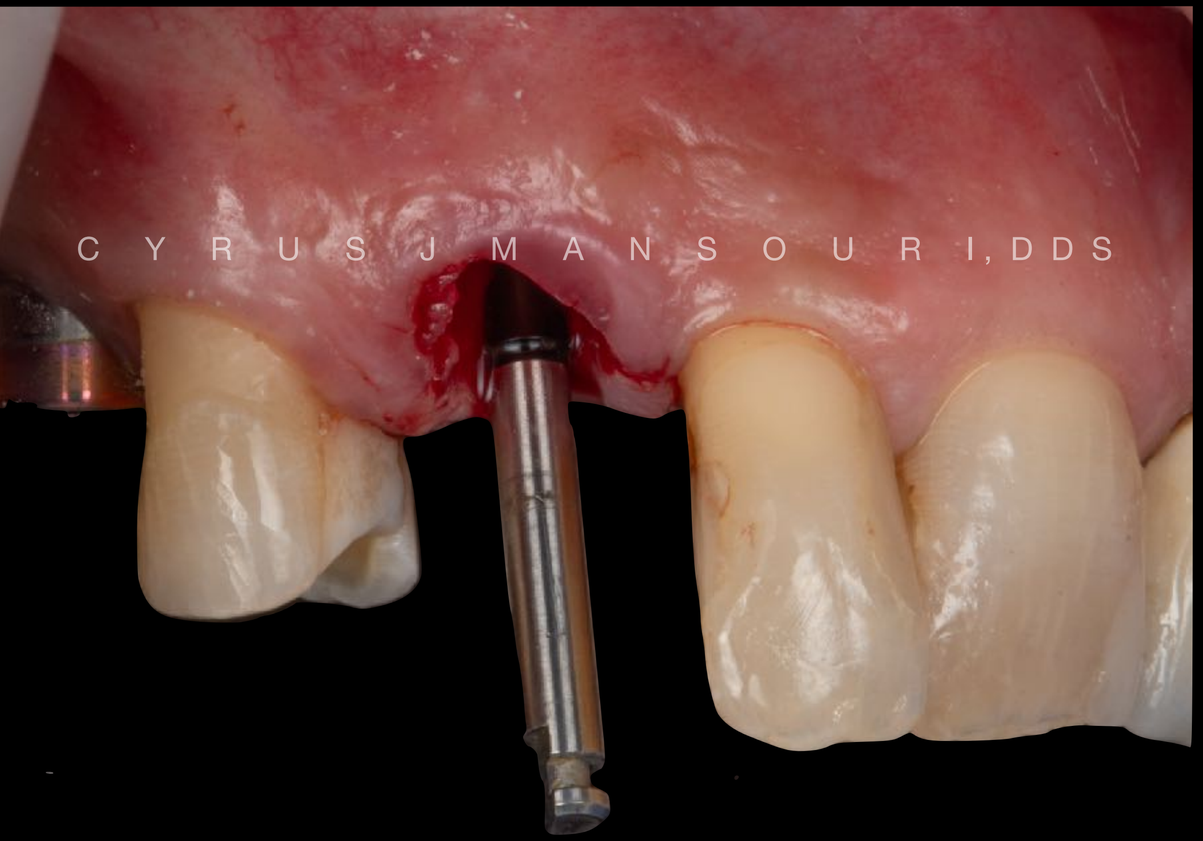

C Y R U S J M A N S O U R I, D D S

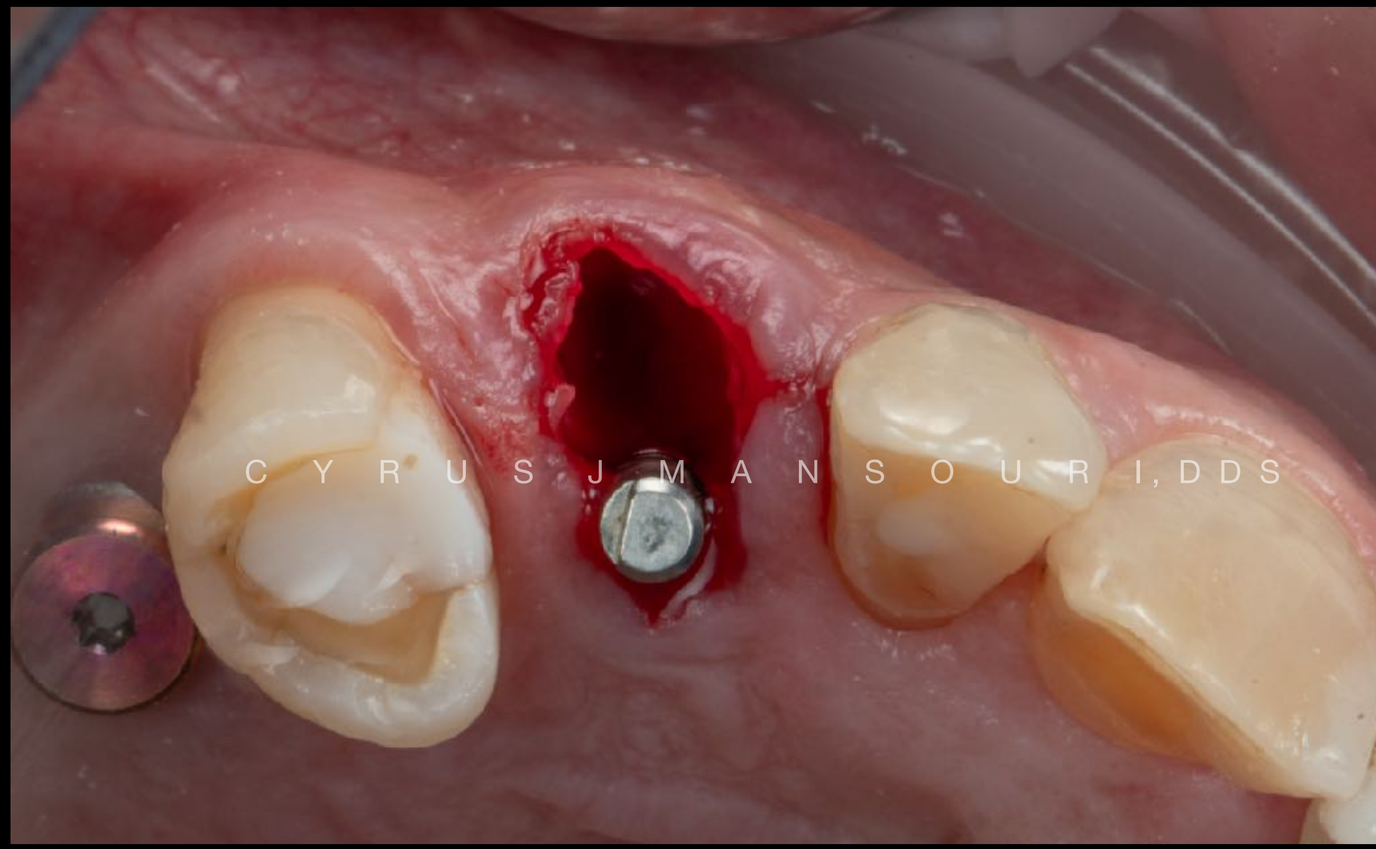

C Y R U S J M A N S O U R I, D D S


C Y R U S J M A N S O U R I, D D S

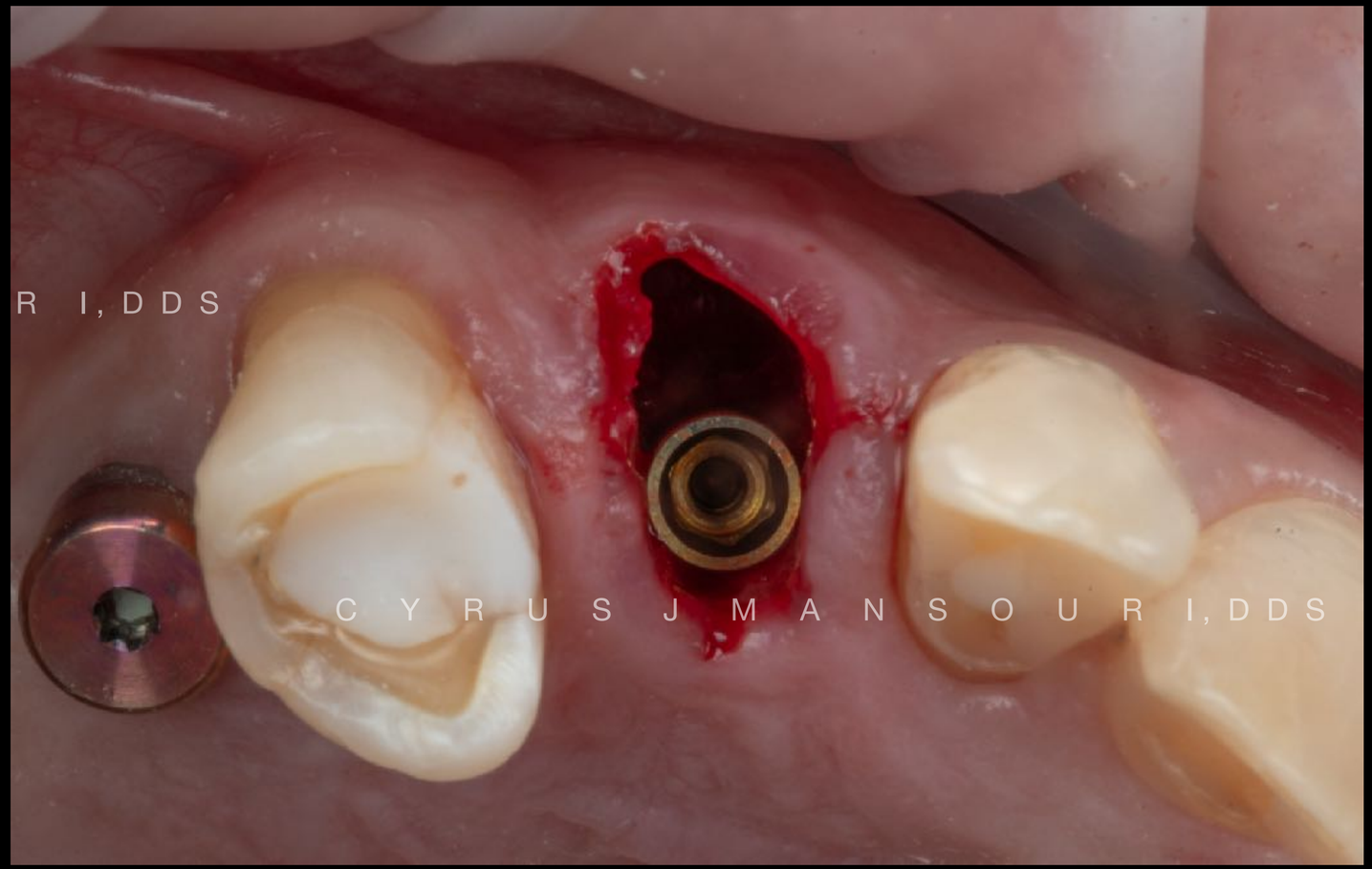

C Y R U S J M A N S O U R I, D D S


C Y R U S J M A N S O U R I, D D S

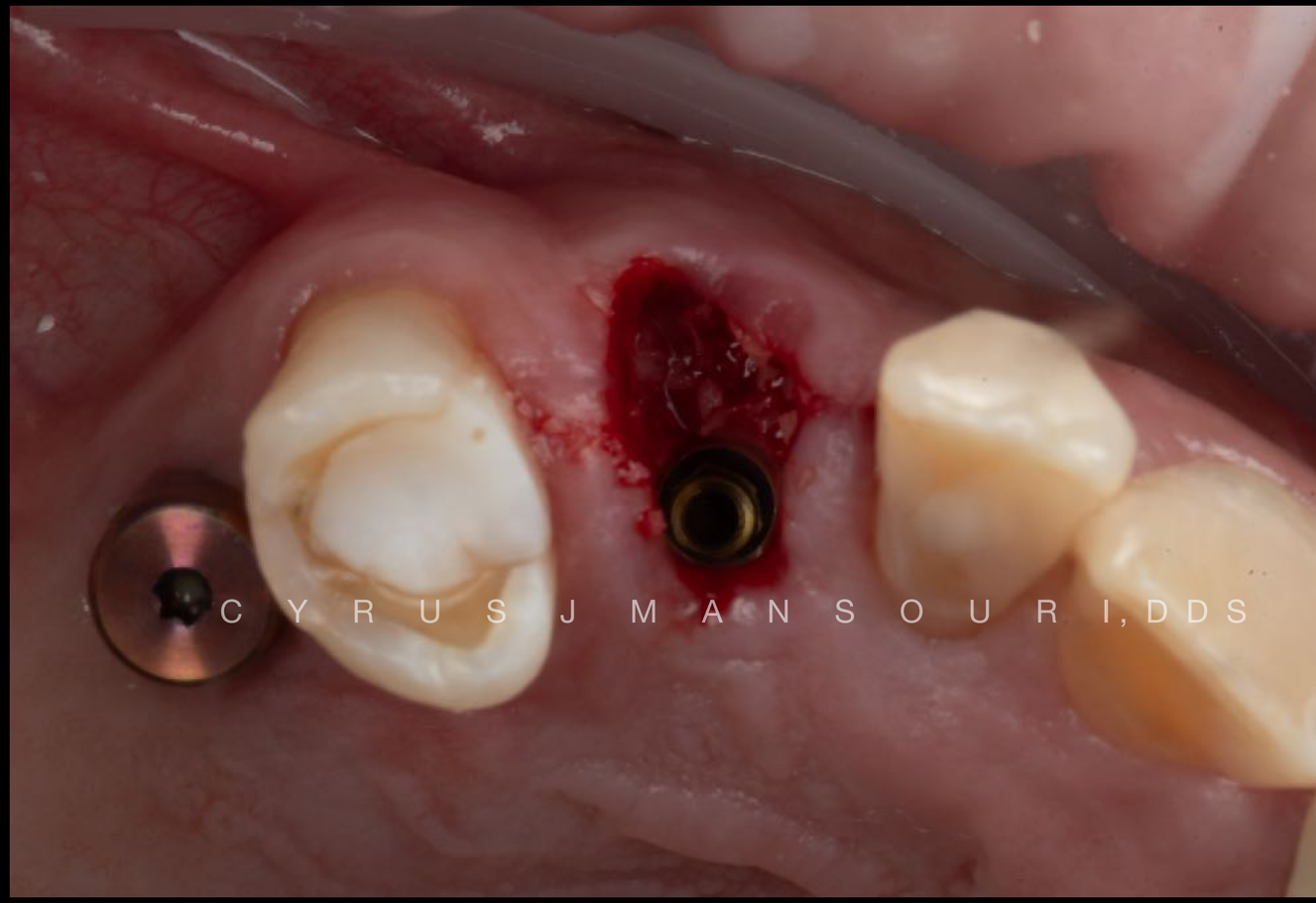

C Y R U S J M A N S O U R I, D D S


C Y R U S J M A N S O U R I, D D S

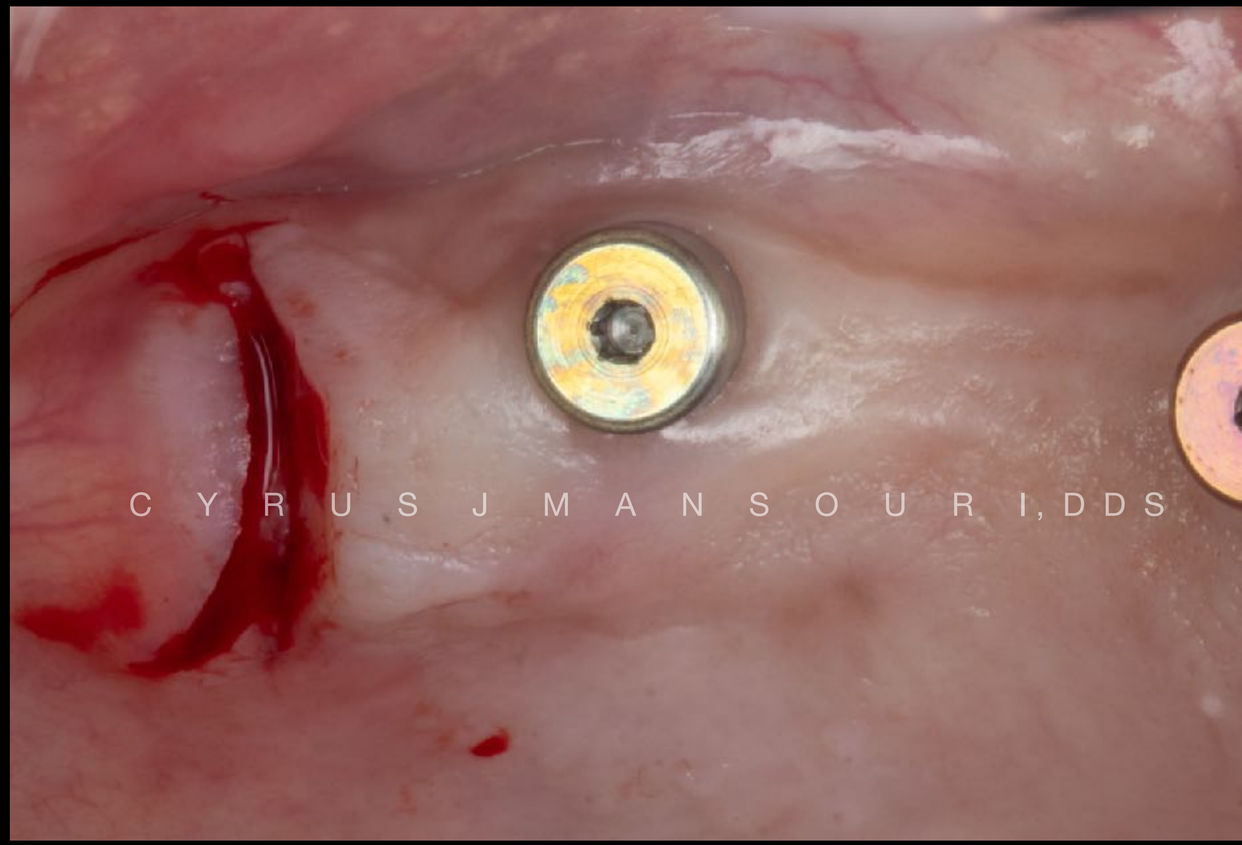

C Y R U S J M A N S O U R I, D D S


C Y R U S J M A N S O U R I, D D S


C Y R U S J M A N S O U R I, D D S


C Y R U S J M A N S O U R I, D D S


C Y R U S J M A N S O U R I, D D S


C Y R U S J M A N S O U R I, D D S

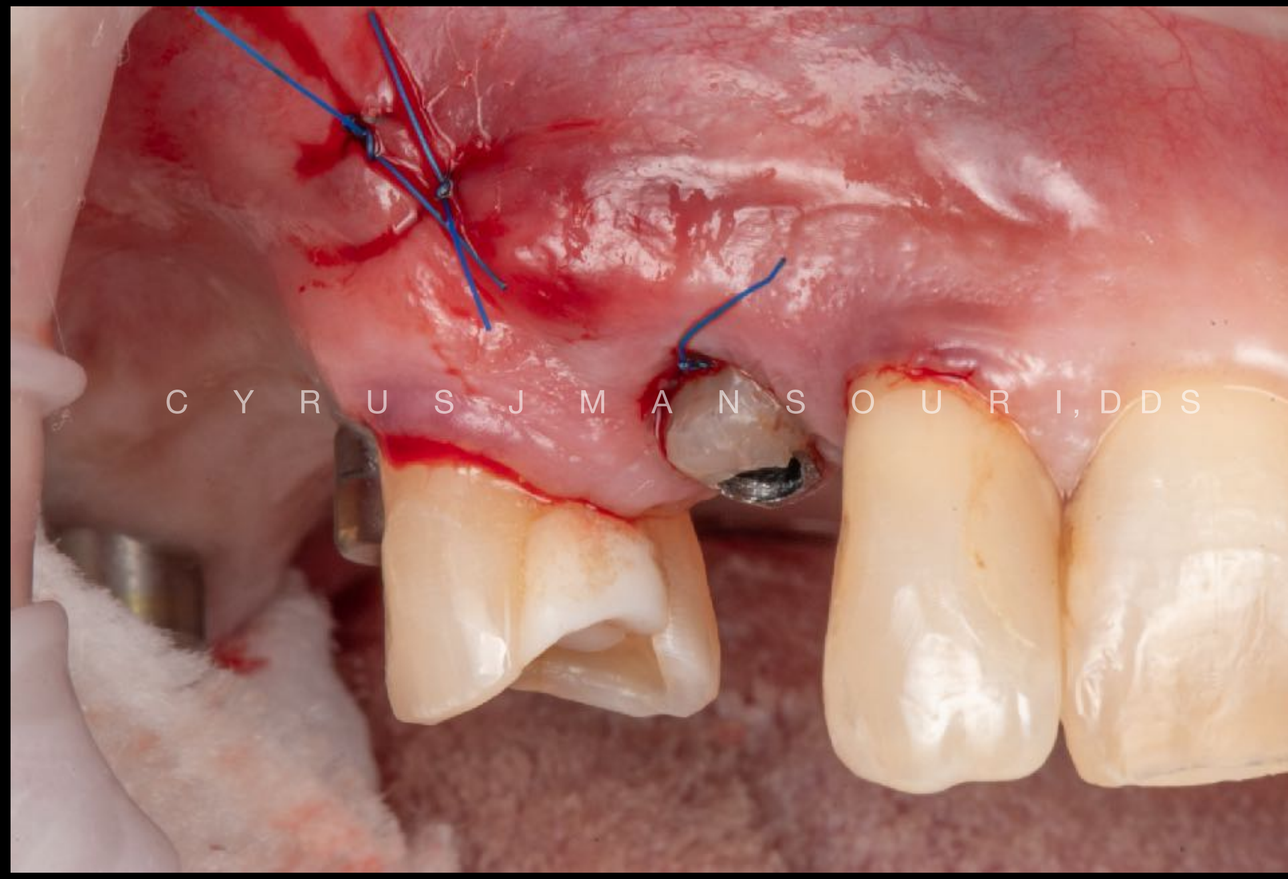

C Y R U S J M A N S O U R I, D D S


C Y R U S J M A N S O U R I, D D S


C Y R U S J M A N S O U R I, D D S

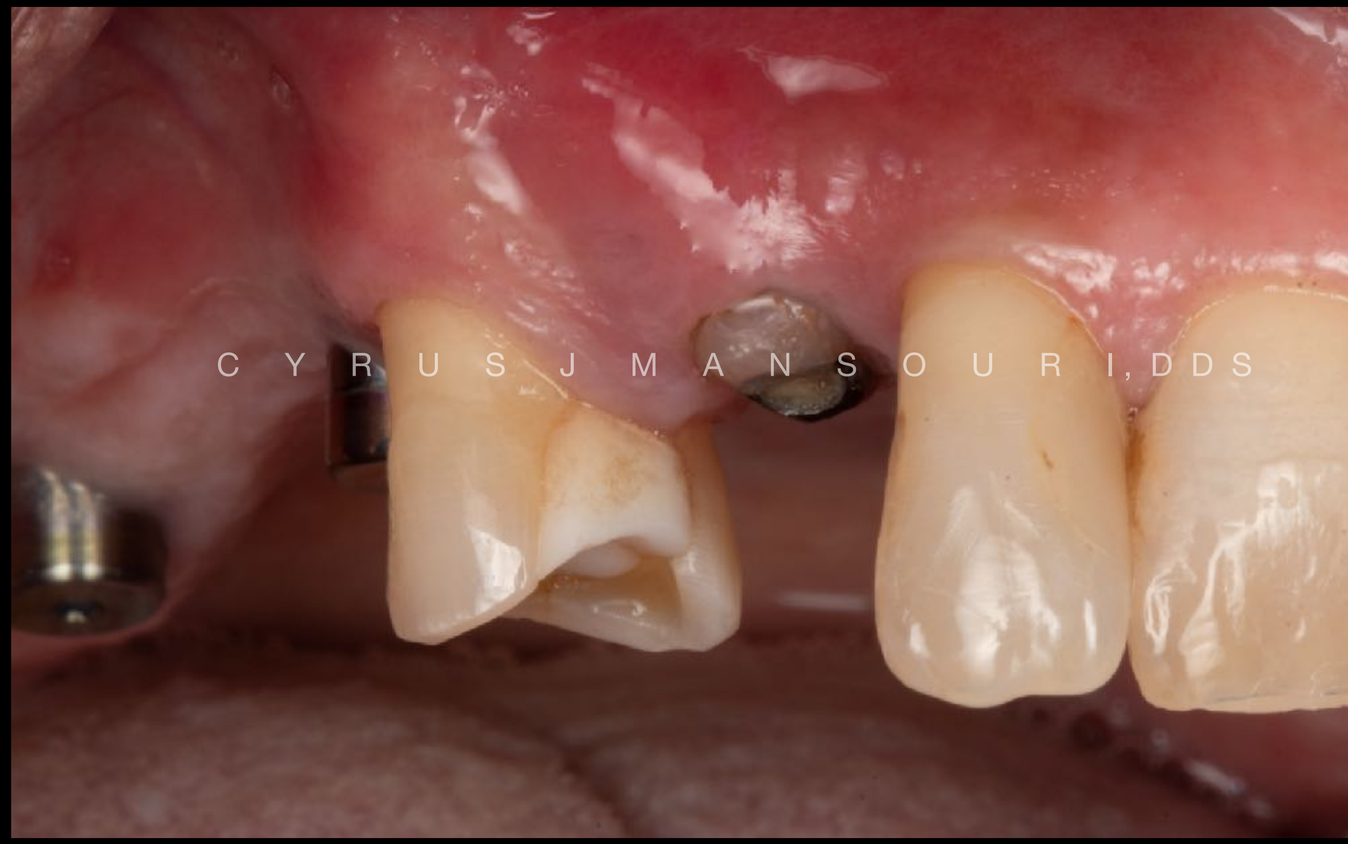

C Y R U S J M A N S O U R I, D D S


C Y R U S J M A N S O U R I, D D S


C Y R U S J M A N S O U R I, D D S



BEFORE



AFTER



BEFORE

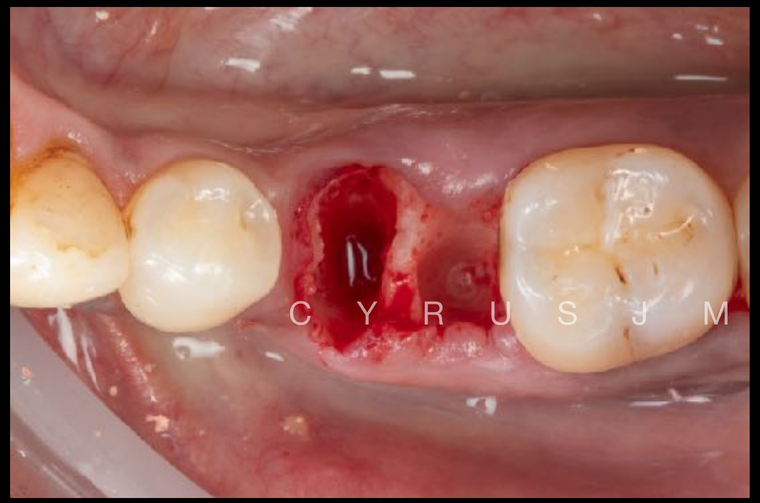


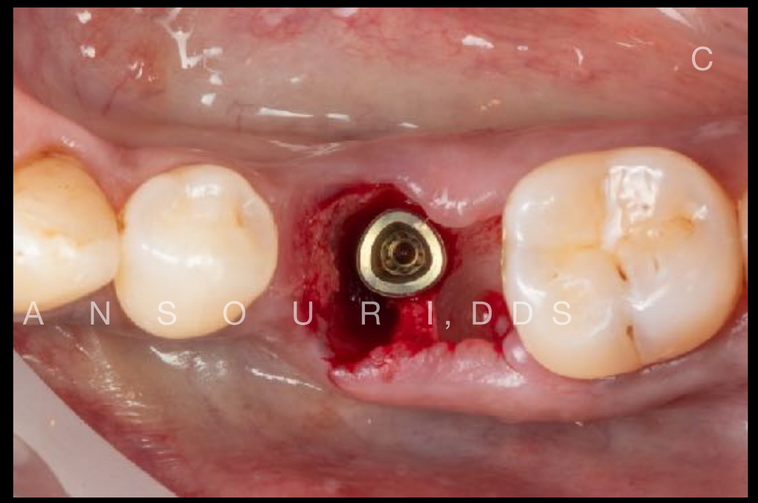
AFTER

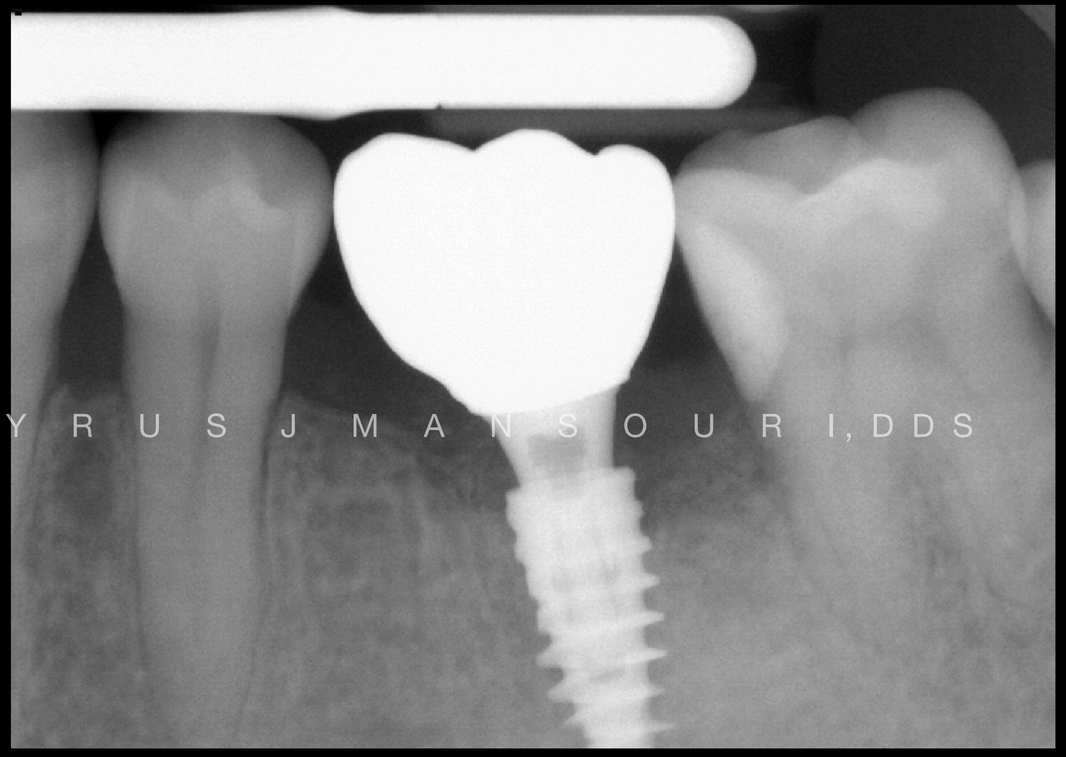

C Y R U S J M A N S O U R I, D D S

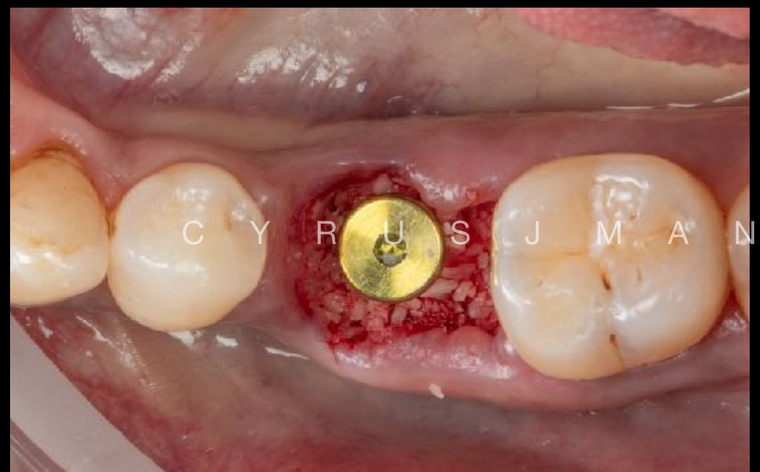

C Y R U S J M A N S O U R I, D D S

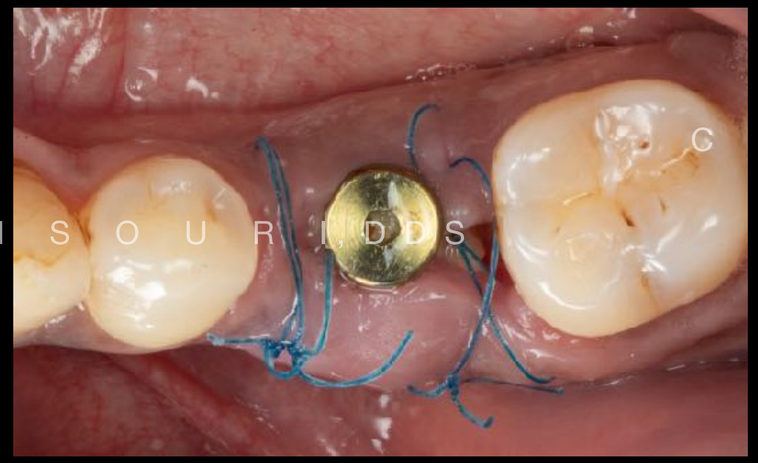

C Y R U S J M A N S O U R I, D D S


C Y R U S J M A N S O U R I, D D S

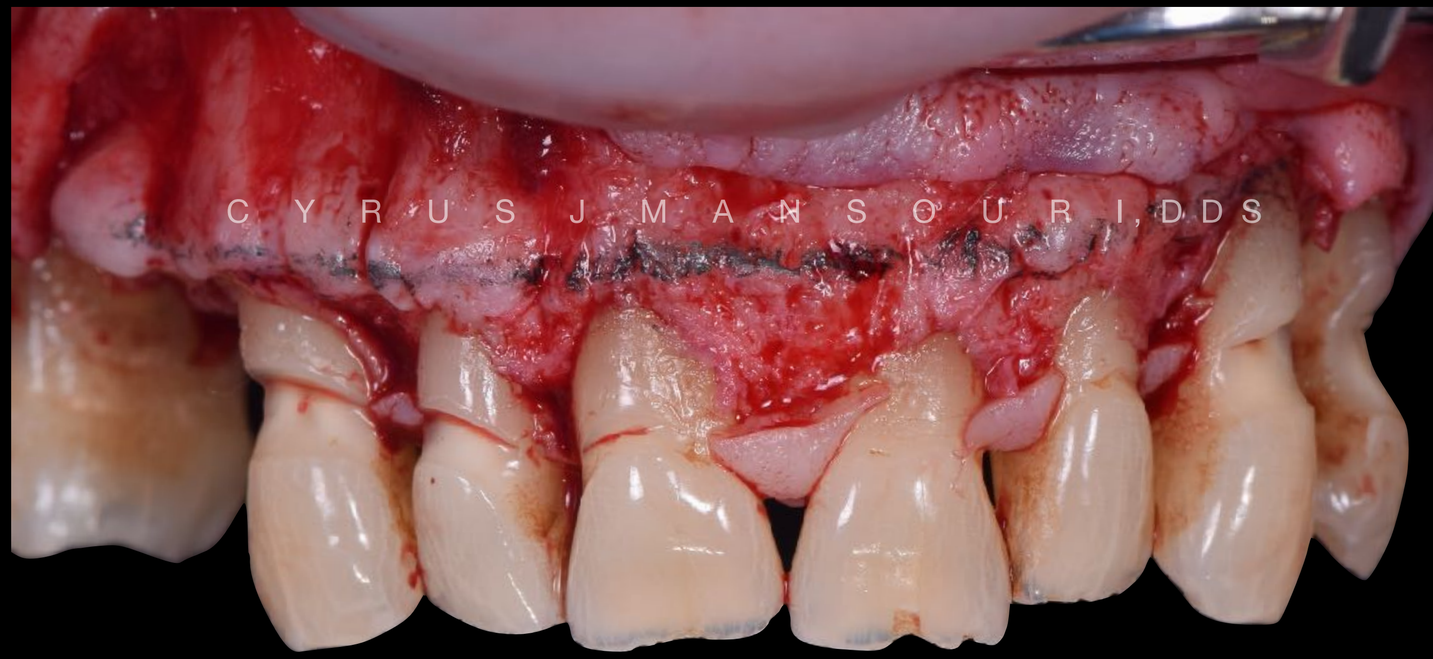

C Y R U S J M A N S O U R I, D D S


C Y R U S J M A N S O U R I, D D S


C Y R U S J M A N S O U R I, D D S

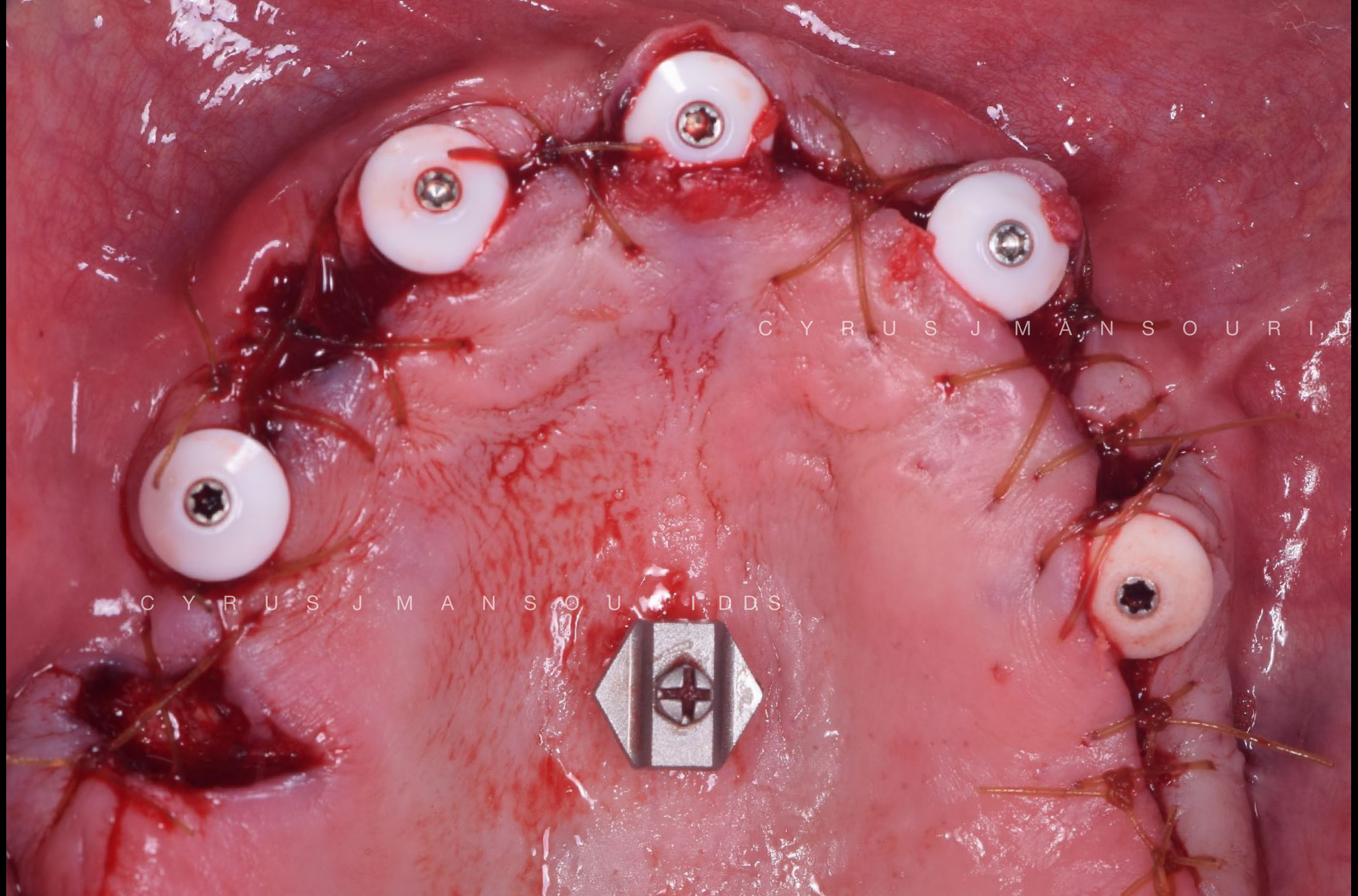

C Y R U S J M A N S O U R I, D D S





MAXILLARY HYBRID

- FREEHANDED SURGERY


C Y R U S J M A N S O U R I, D D S
C Y R U S J M A N S O U R I, D D S

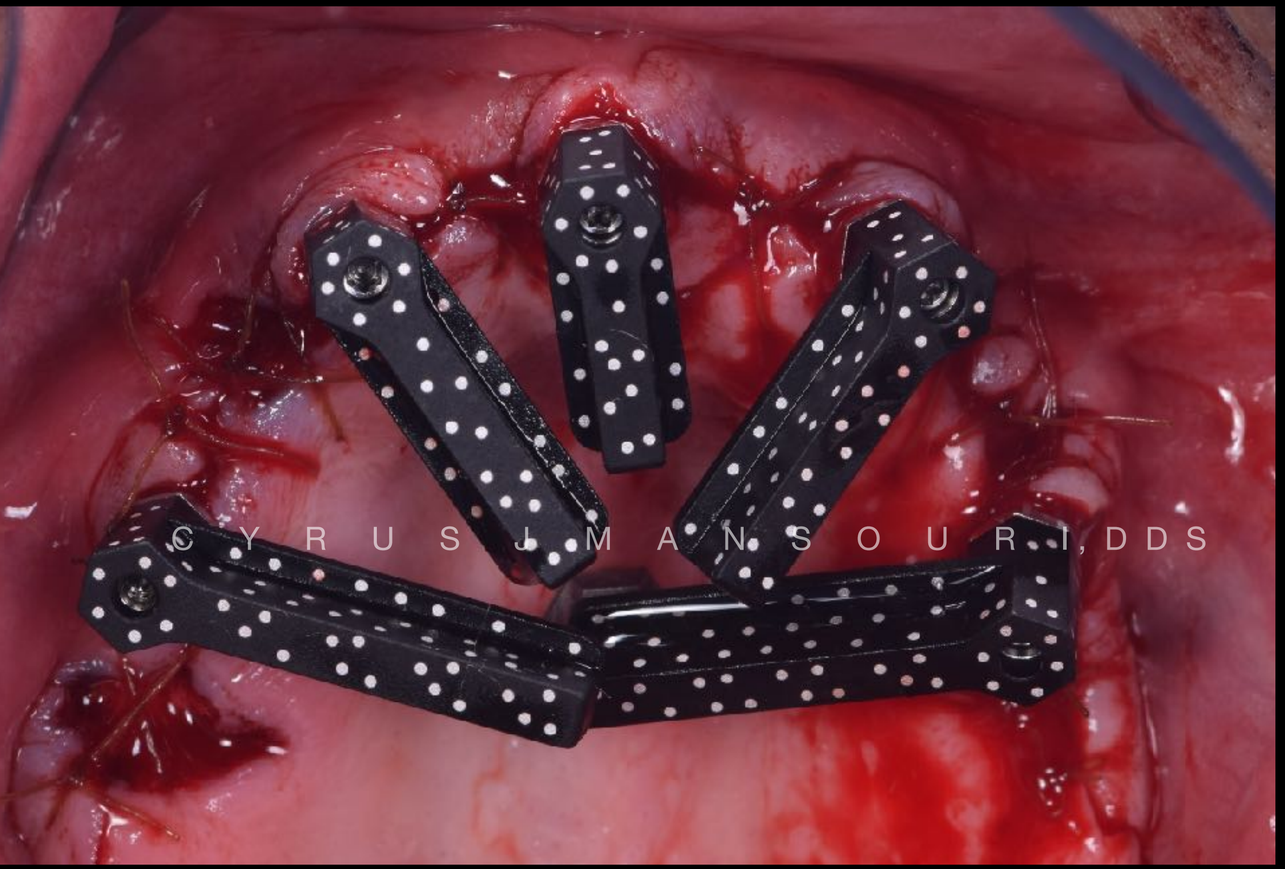
C Y R U S J M A N S O U R I, D D S

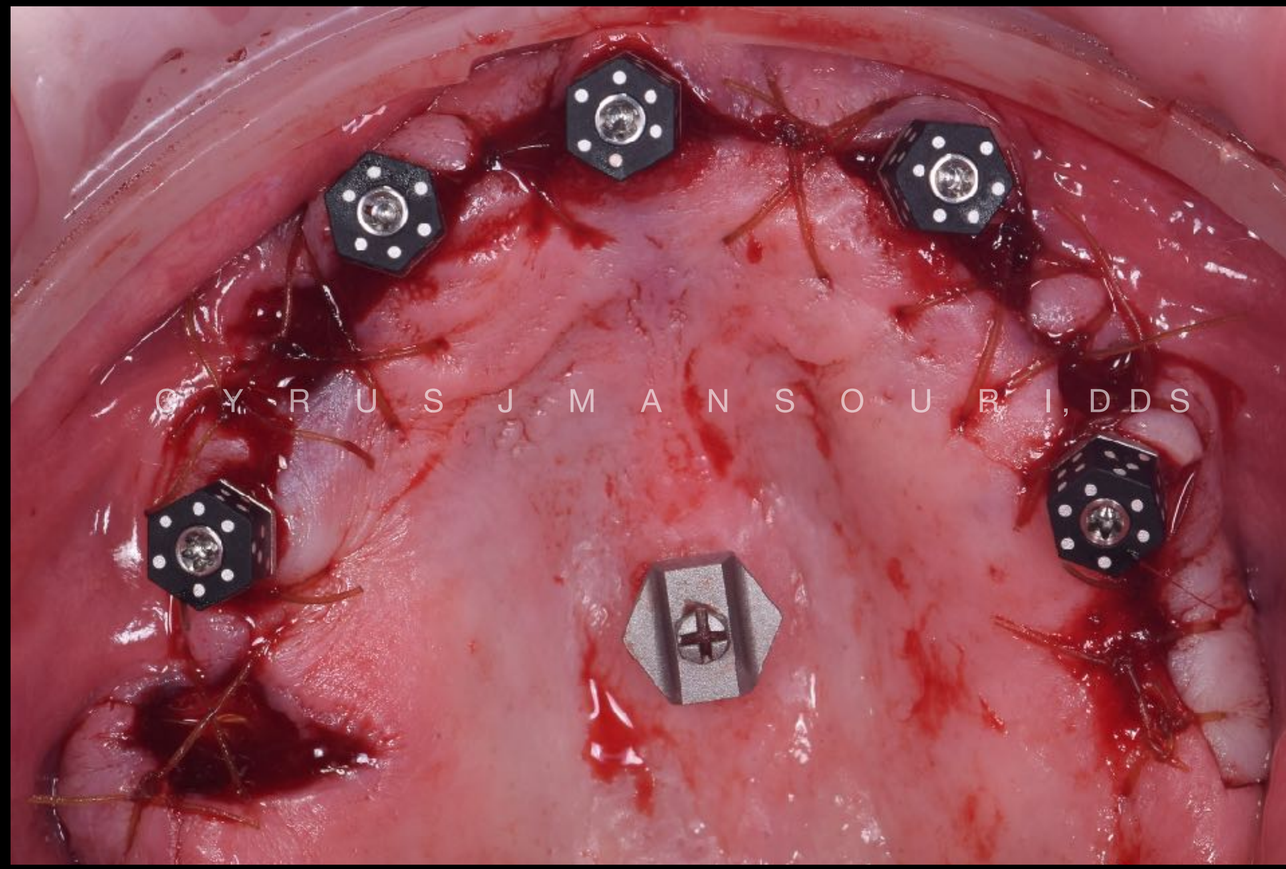


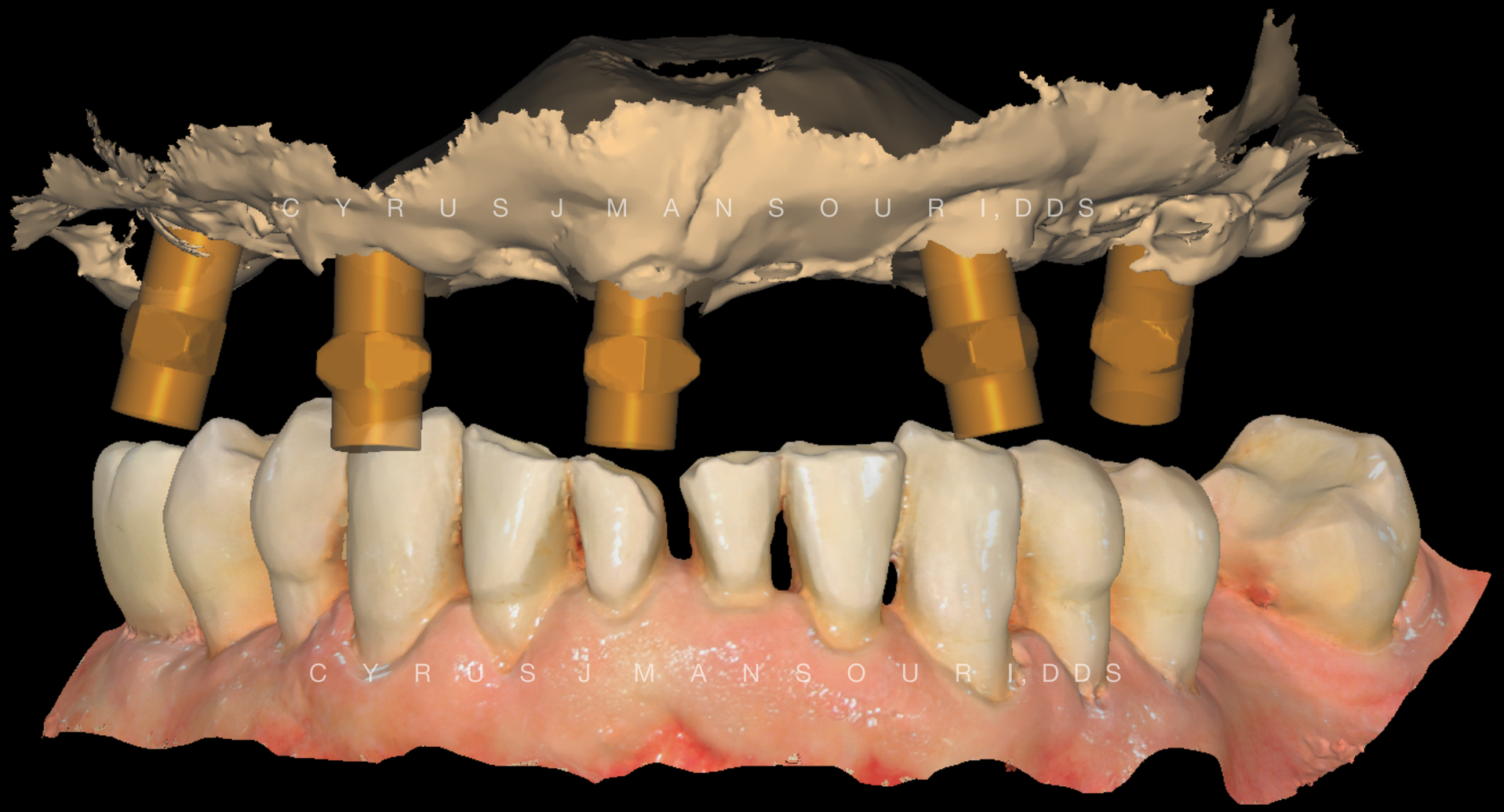
C Y R U S J M A N S O U R I, D D S

MAXILLARY HYBRID

- FREEHANDED SURGERY


© Y R U S J M A N S O U R I, D D S


© Y R U S J M A N S O U R I, D D S


C Y R U S J M A N S O U R I, D D S
C Y R U S J M A N S O U R I, D D S

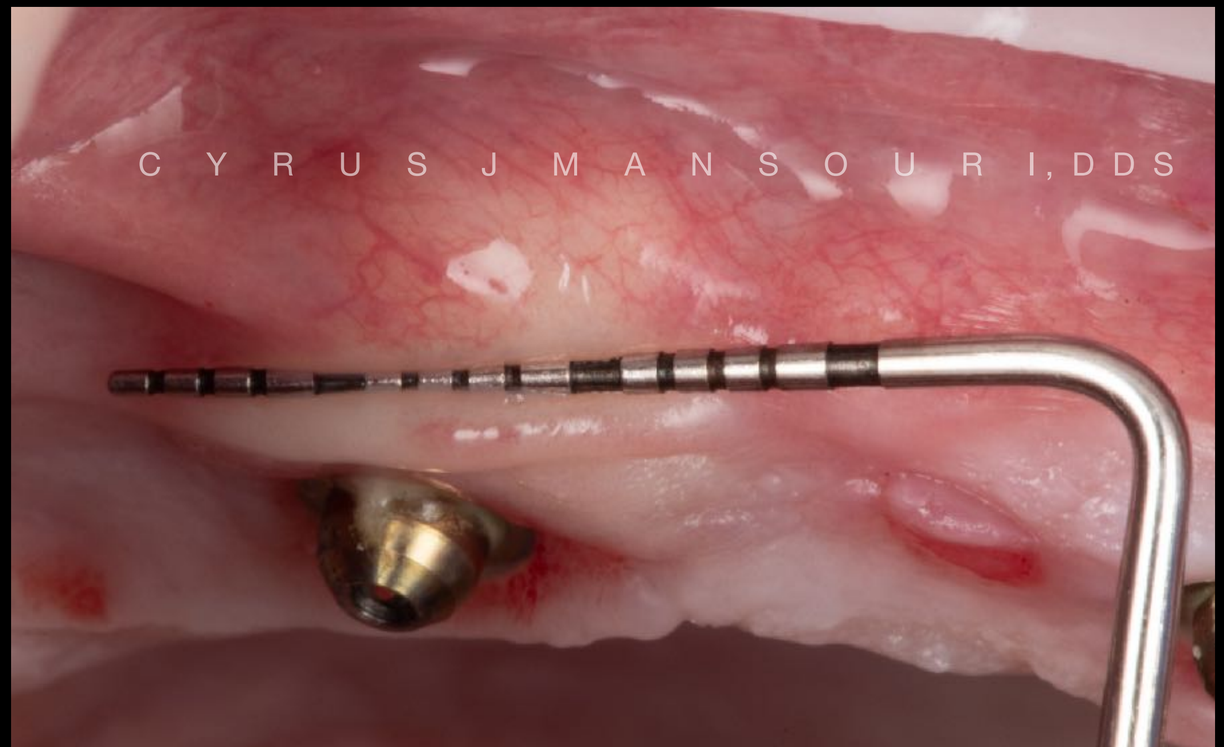

C Y R U S J M A N S O U R I, D D S
C Y R U S J M A N S O U R I, D D S


C Y R U S J. M A N S O U R I, D D S

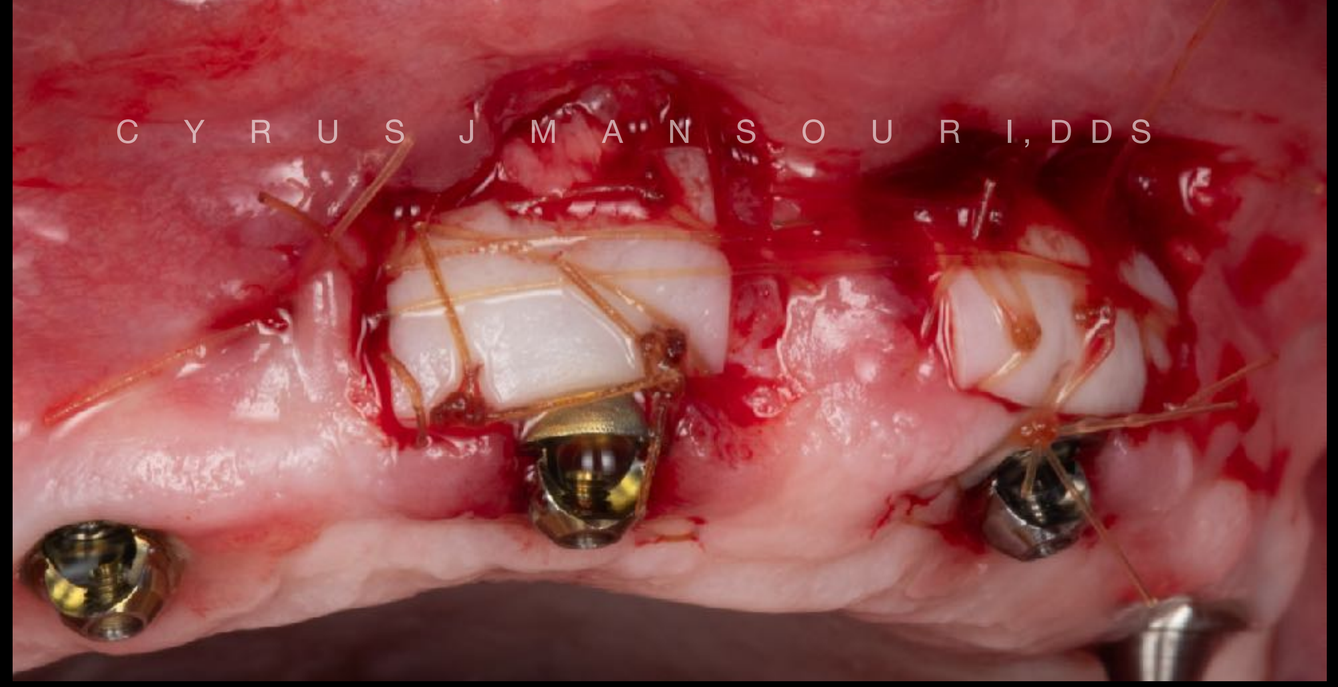


LONG-TERM FOLLOW-UP

FUNCTIONAL TISSUES

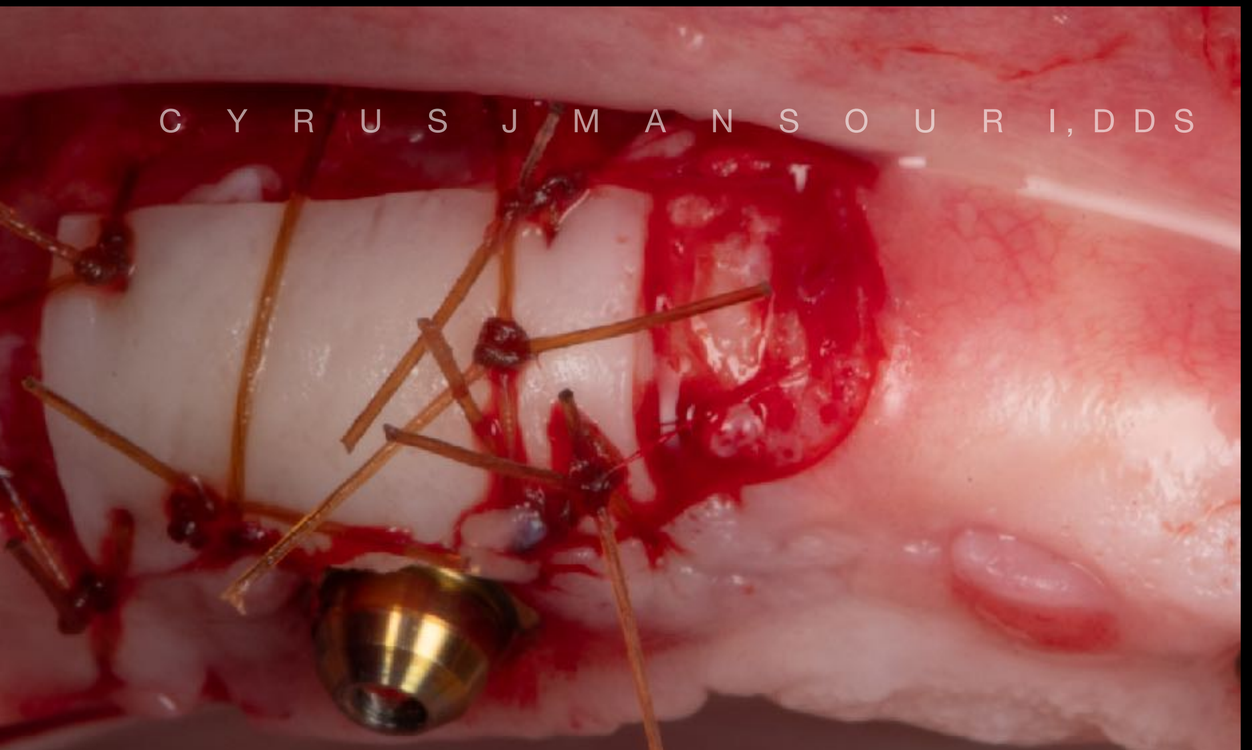


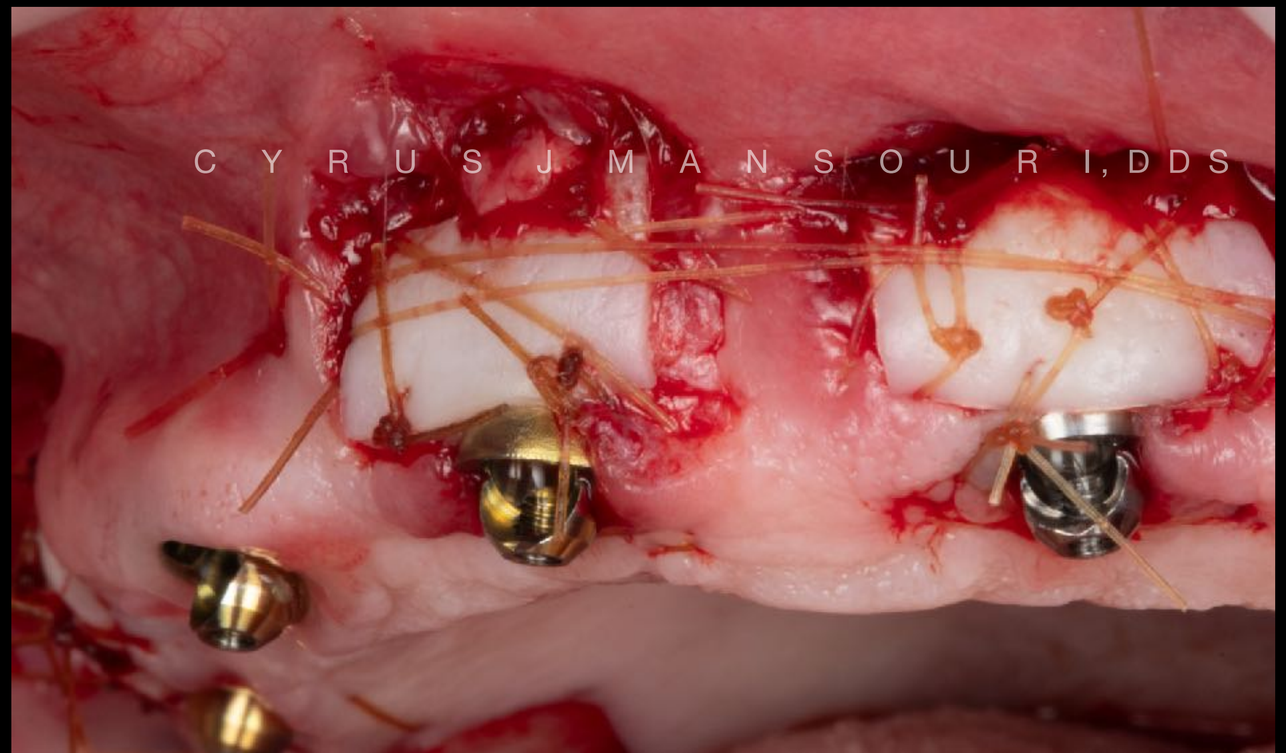




LONG-TERM FOLLOW-UP

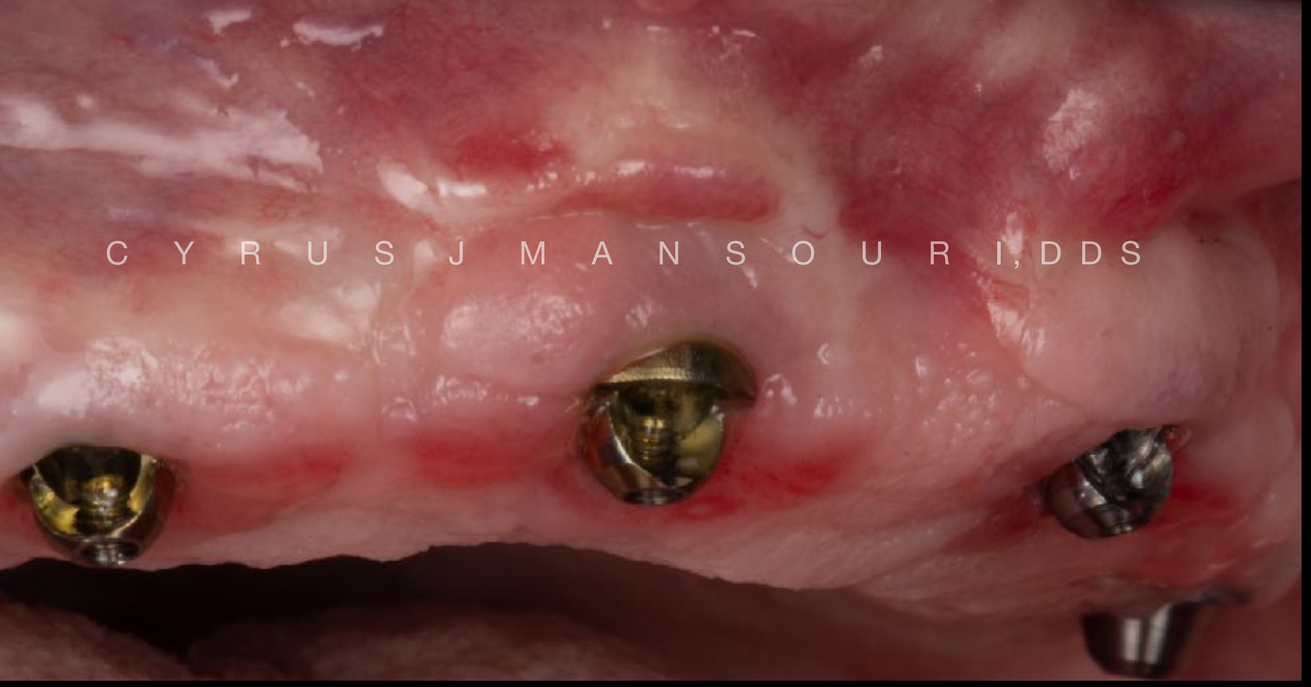
FUNCTIONAL TISSUES

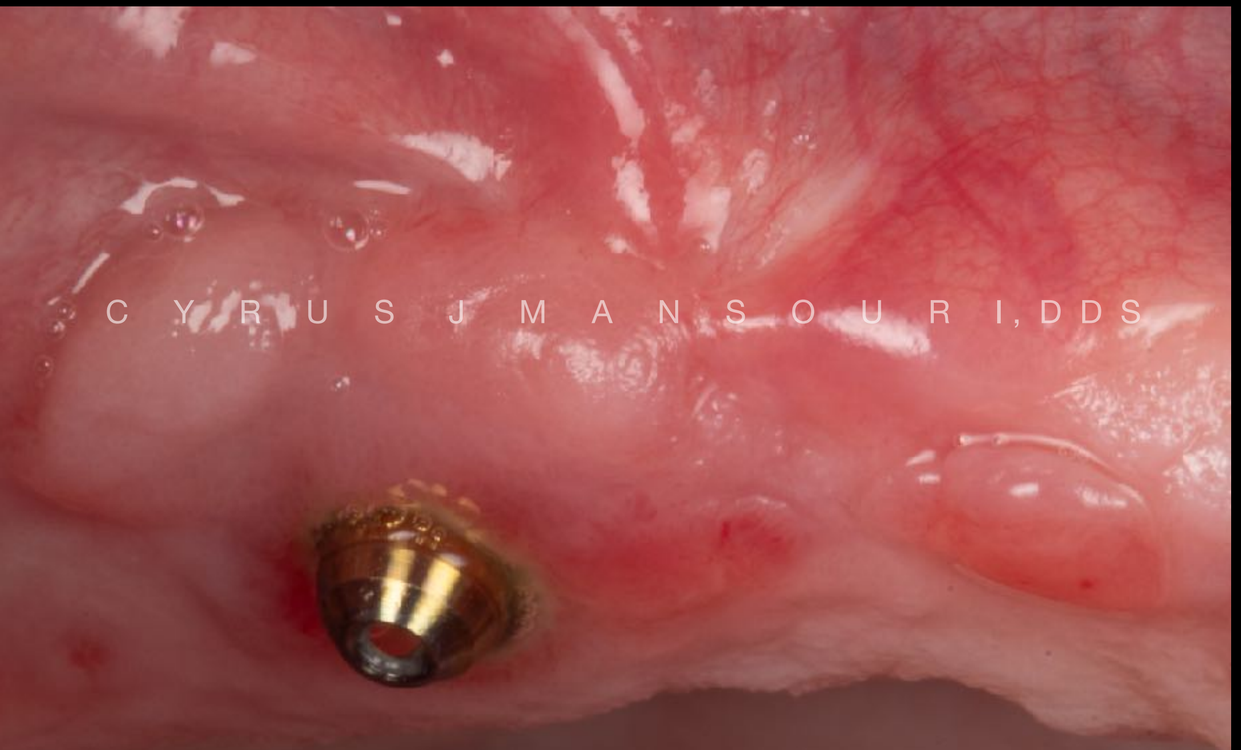




LONG-TERM FOLLOW-UP

FUNCTIONAL TISSUES









MANDIBULAR HYBRID - FREEHANDED SURGERY

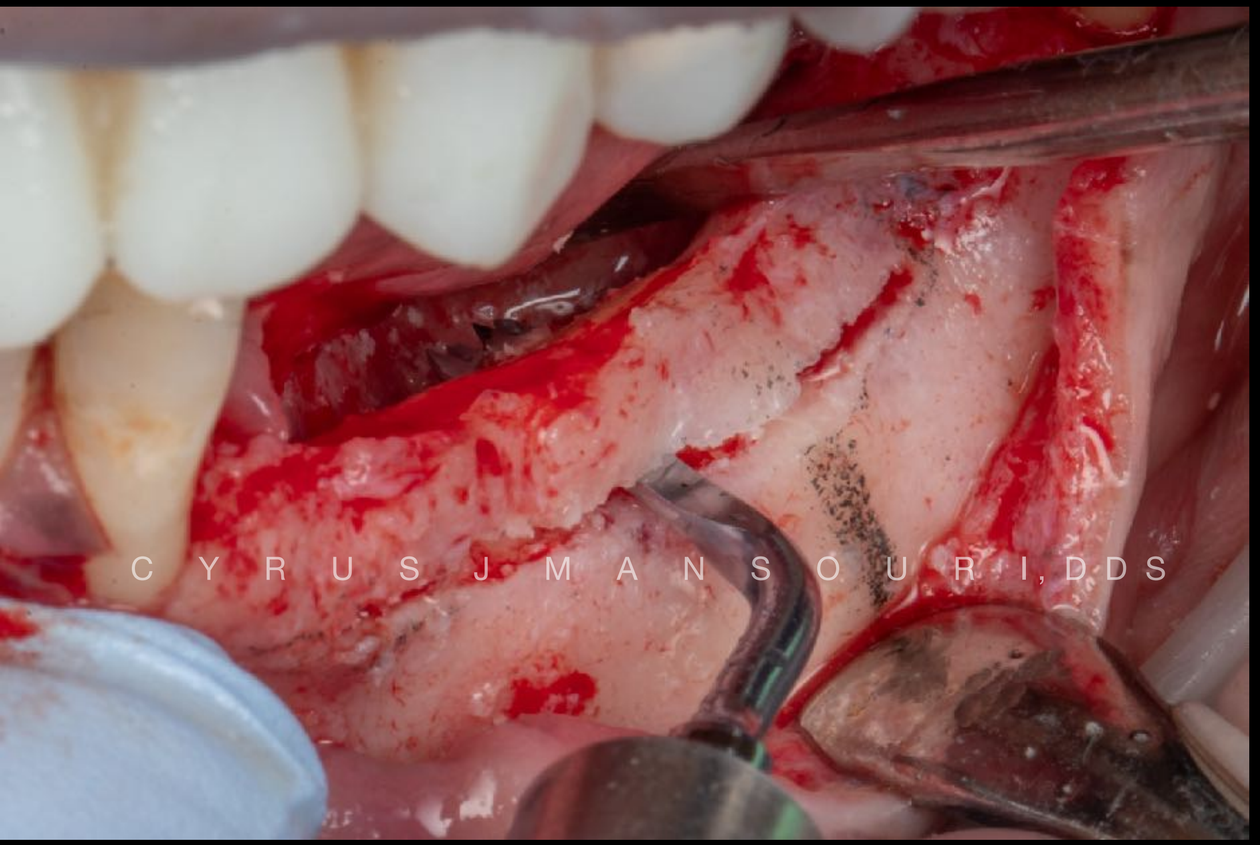


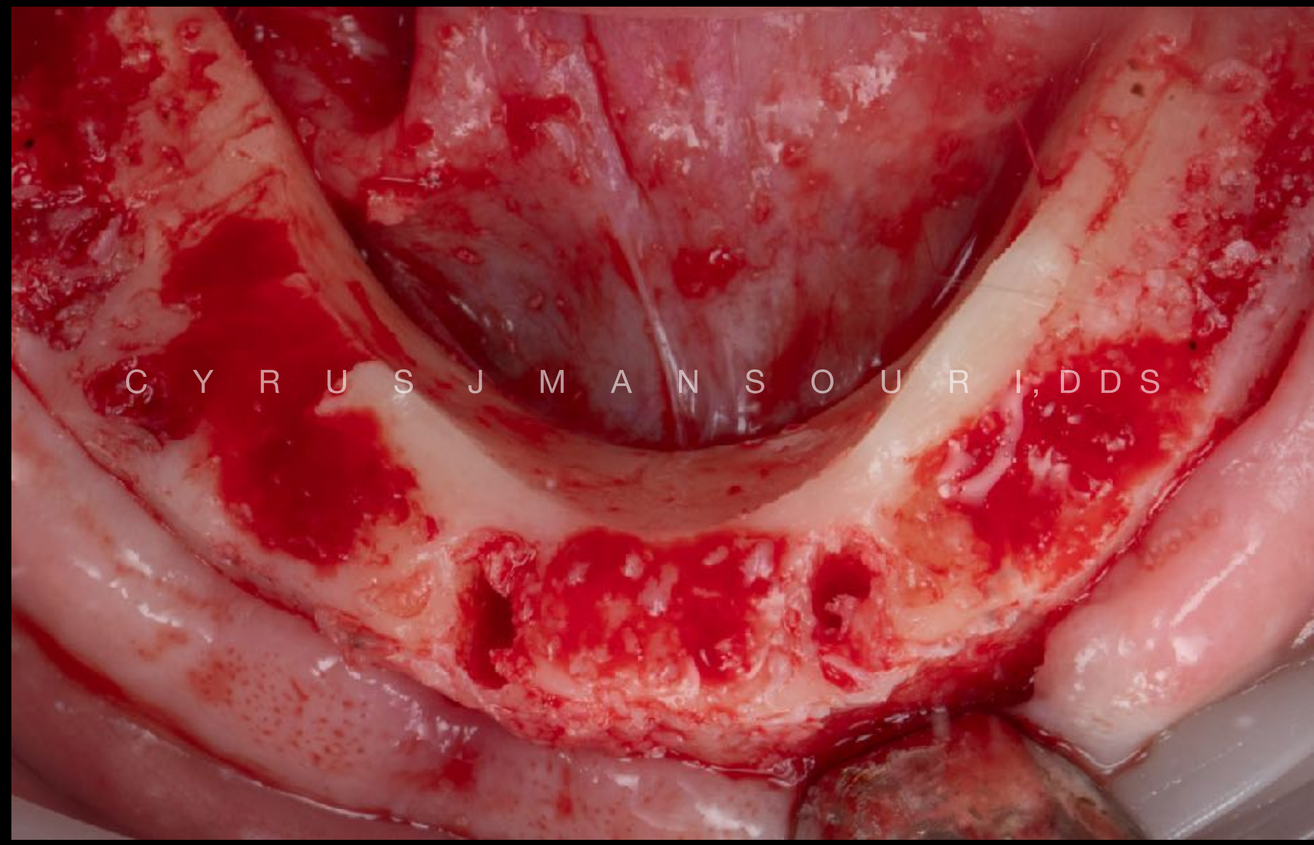


MANDIBULAR HYBRID - FREEHANDED SURGERY



MANDIBULAR HYBRID - FREEHANDED SURGERY





MANDIBULAR HYBRID - FREEHANDED SURGERY



MANDIBULAR HYBRID - FREEHANDED SURGERY





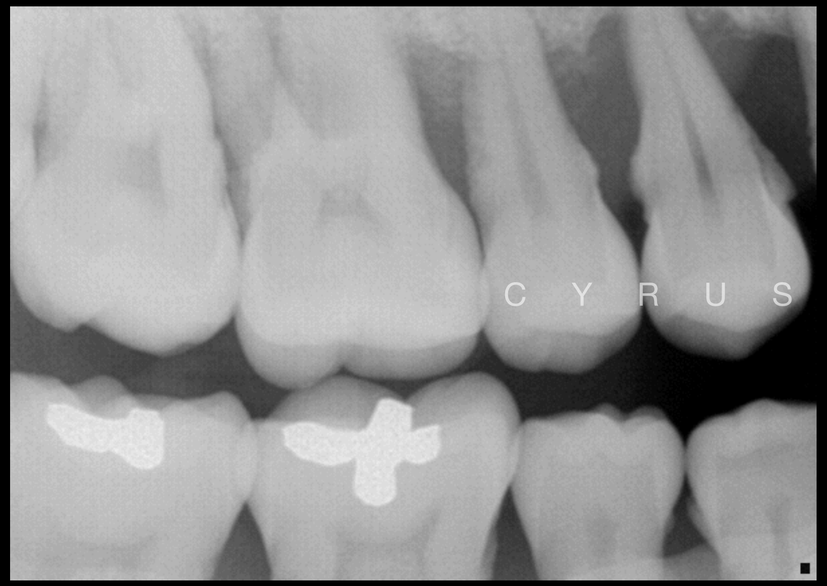
MANDIBULAR HYBRID - FREEHANDED SURGERY

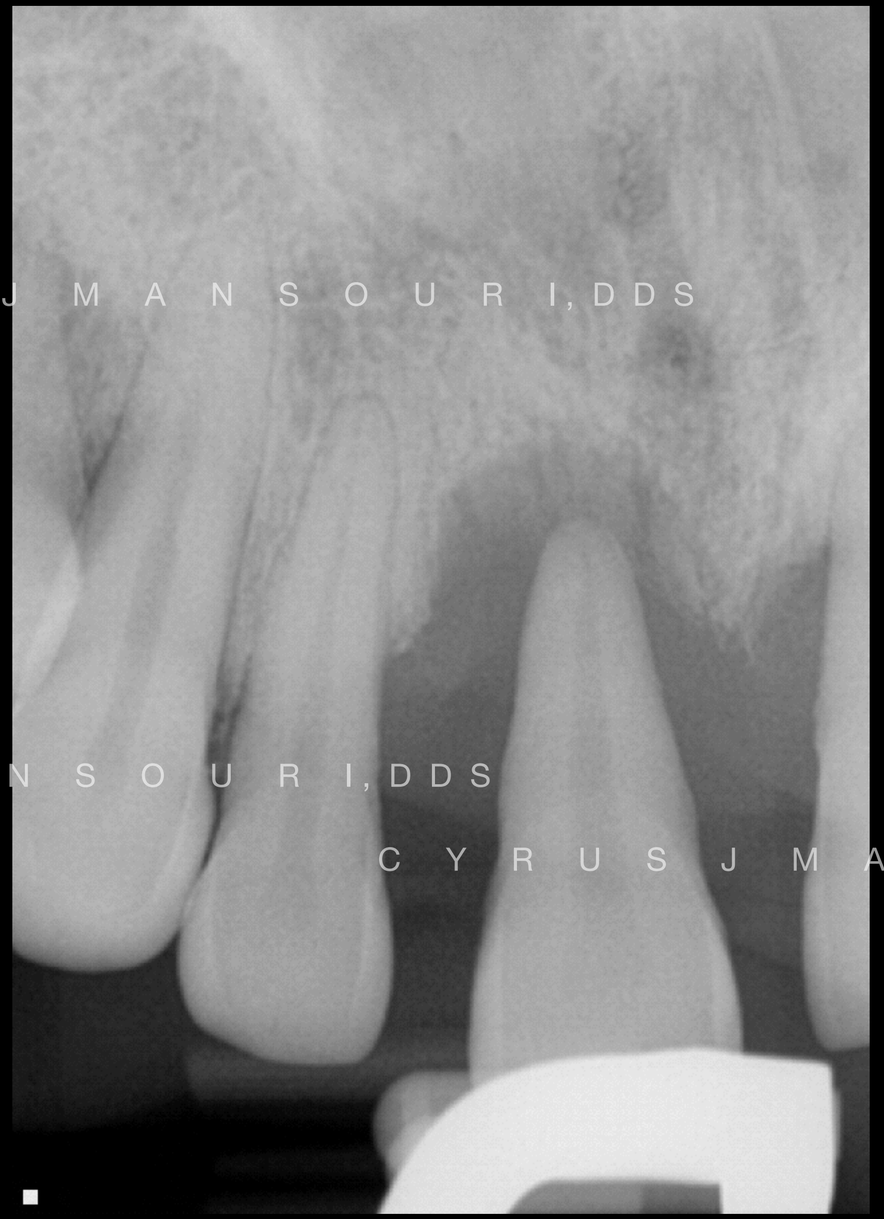


MANDIBULAR HYBRID - FREEHANDED SURGERY



MANDIBULAR HYBRID - FREEHANDED SURGERY



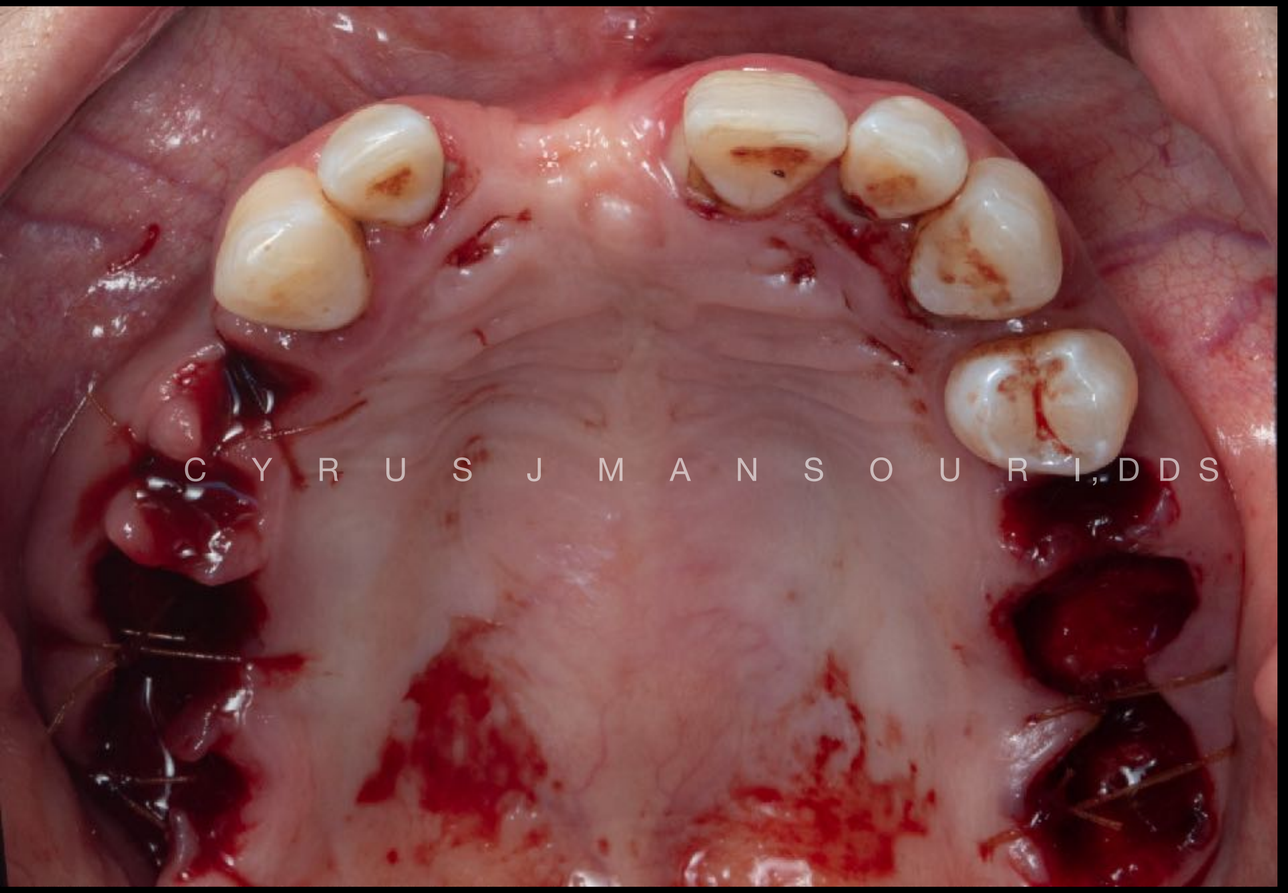


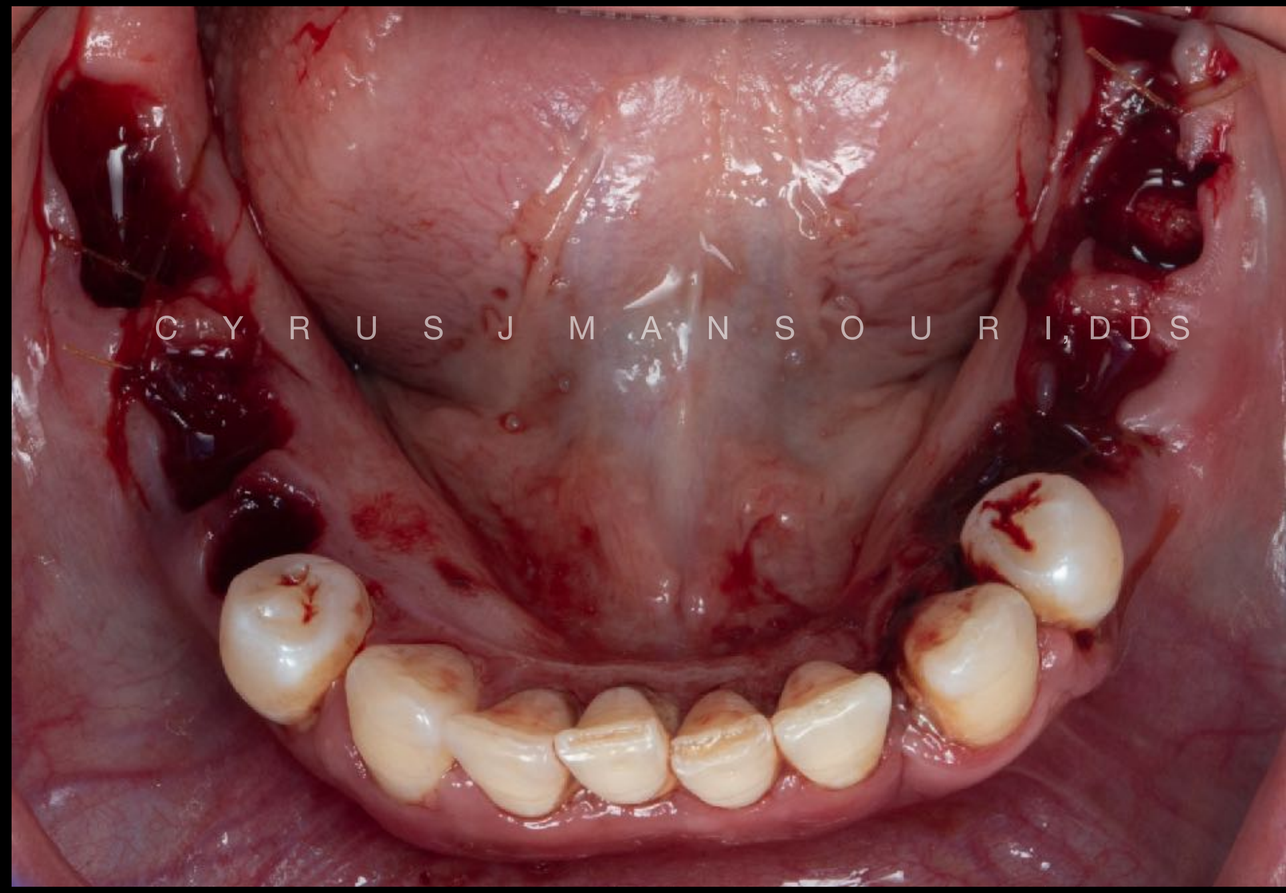




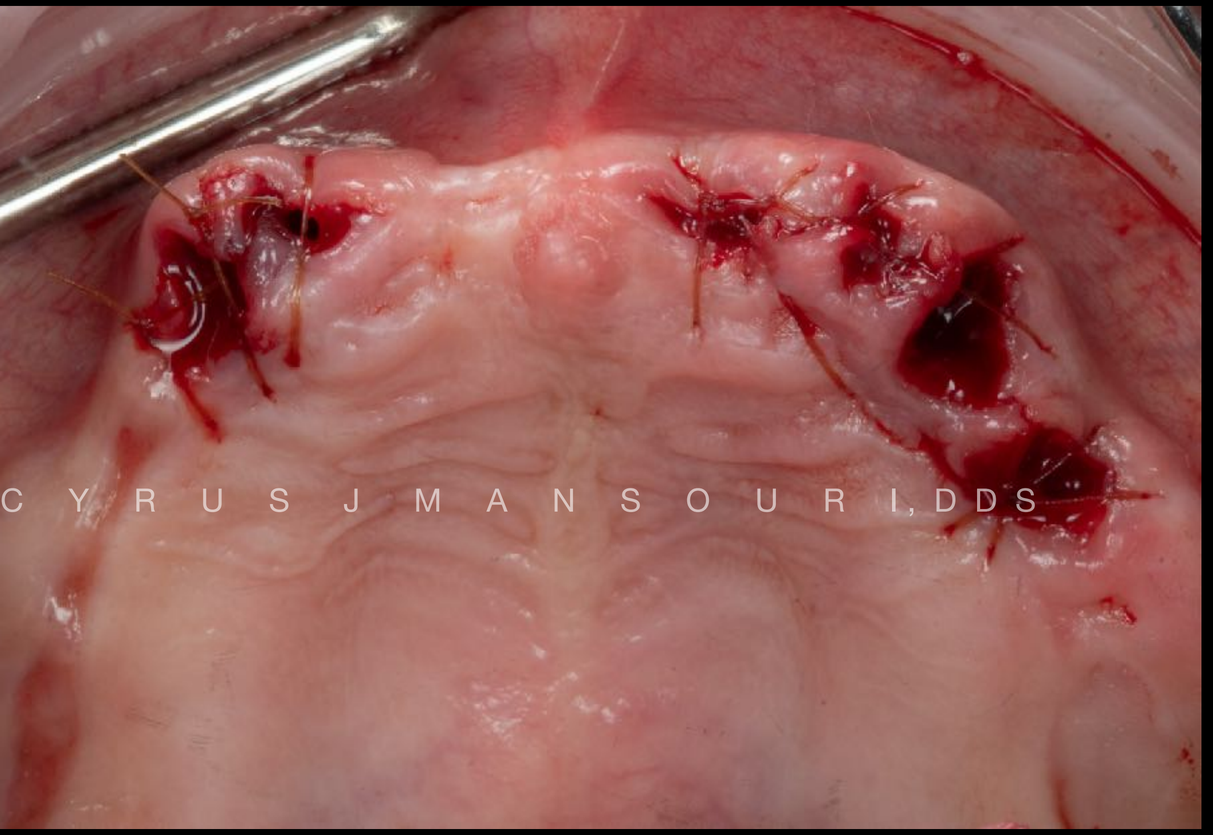


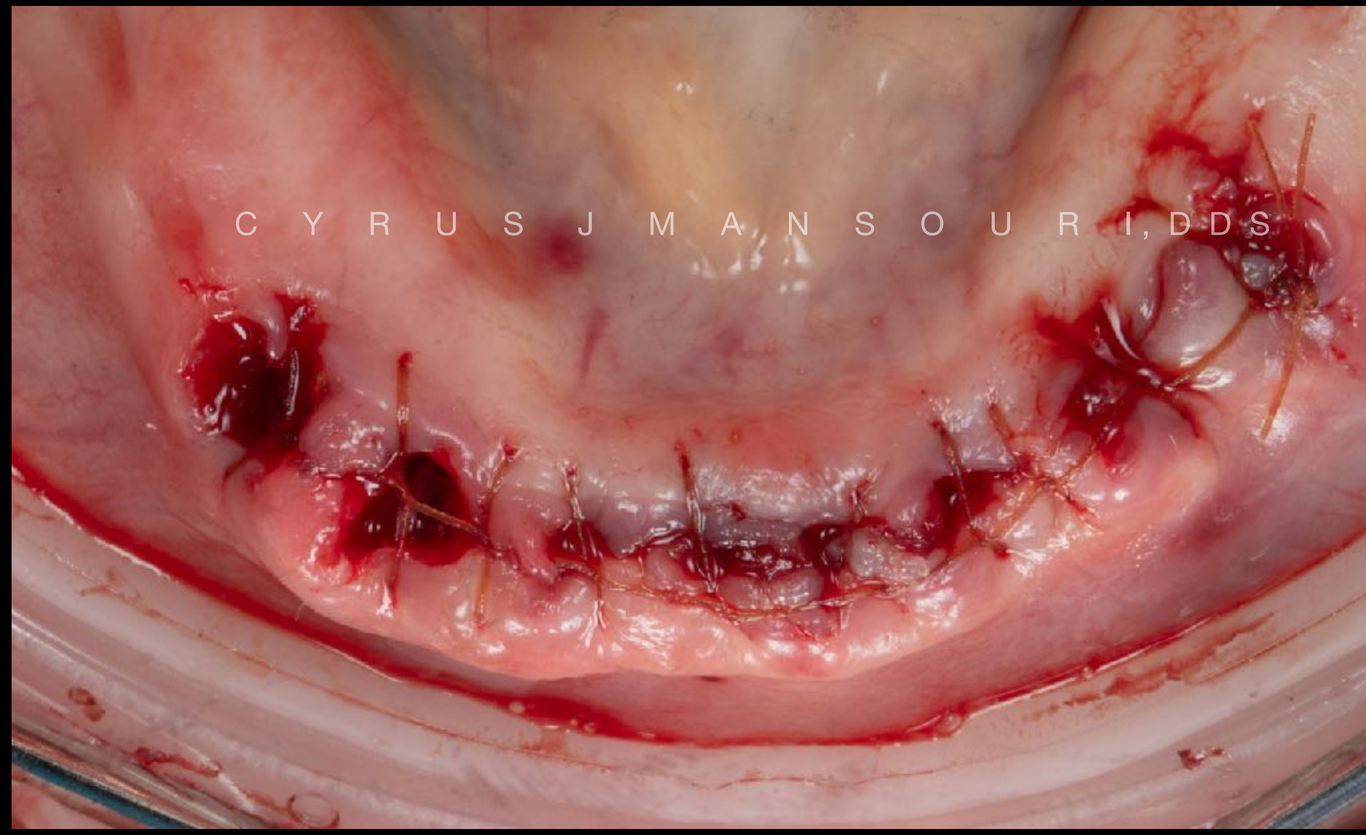
MANDIBULAR HYBRID - FREEHANDED SURGERY





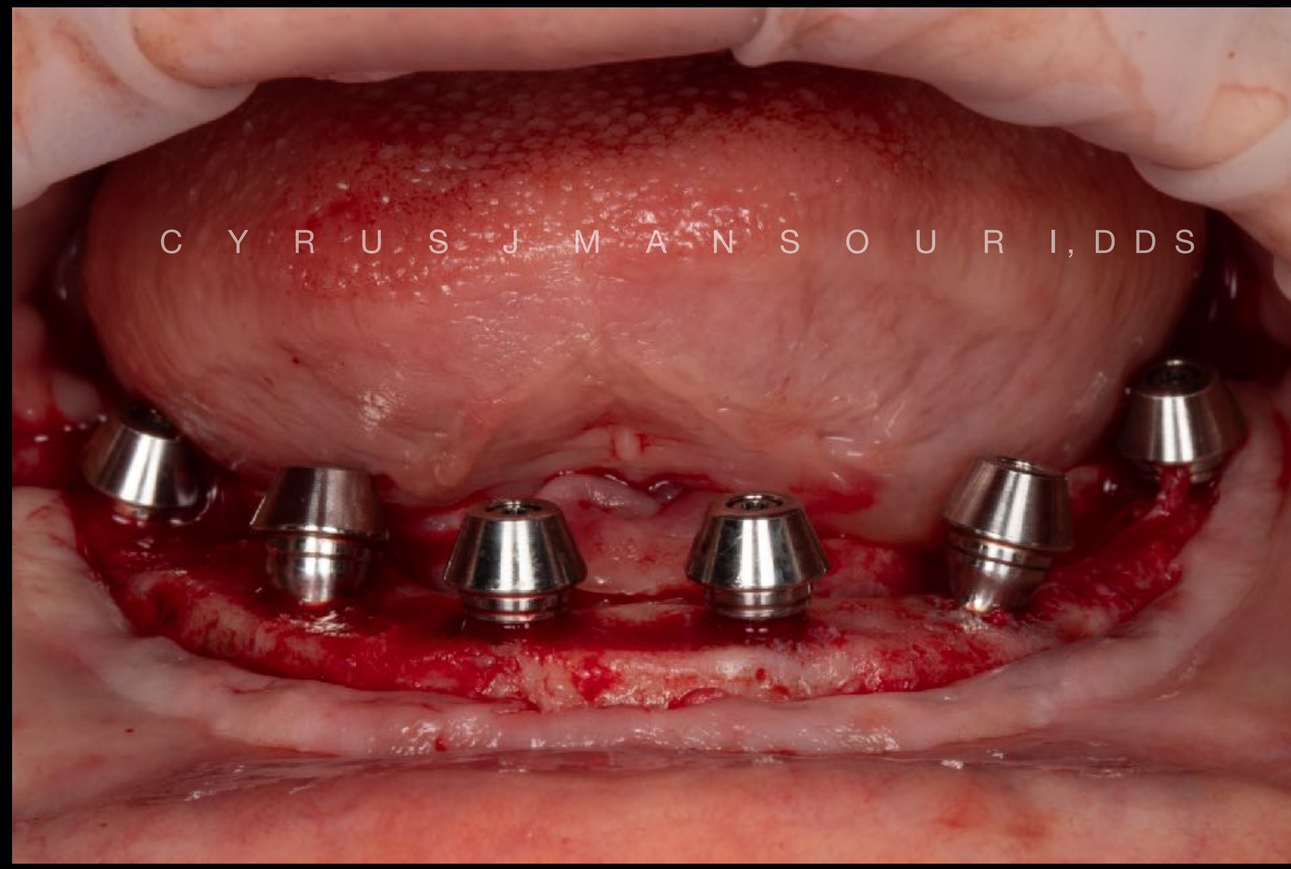
MANDIBULAR HYBRID - FREEHANDED SURGERY





MANDIBULAR HYBRID - FREEHANDED SURGERY





MANDIBULAR HYBRID - FREEHANDED SURGERY





MANDIBULAR HYBRID - FREEHANDED SURGERY

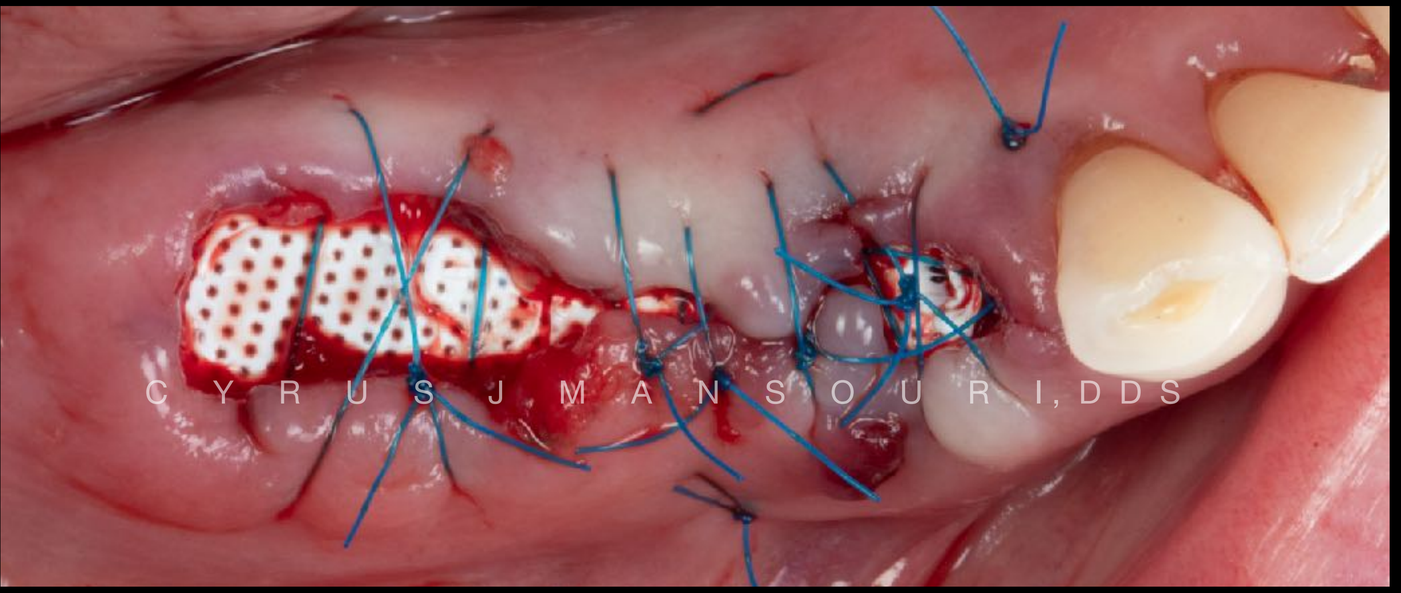

C Y R U S J M A N S O U R I, D D S
C Y R U S J M A N S O U R I, D D S
MANDIBULAR HYBRID - FREEHANDED SURGERY

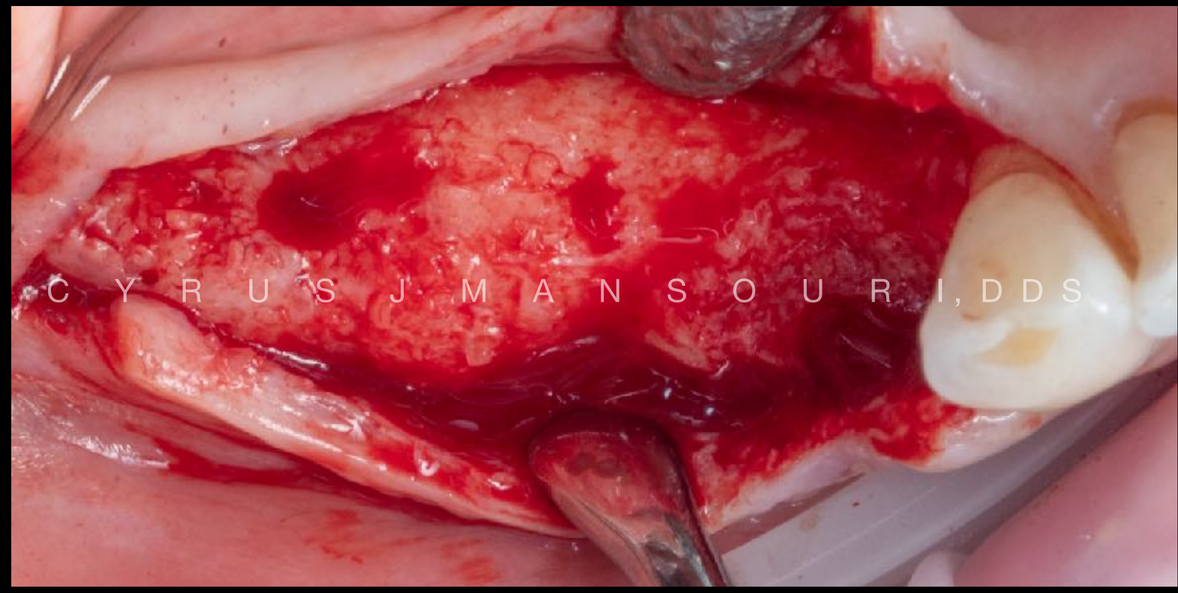
BUILDING PERI-IMPLANT TISSUES

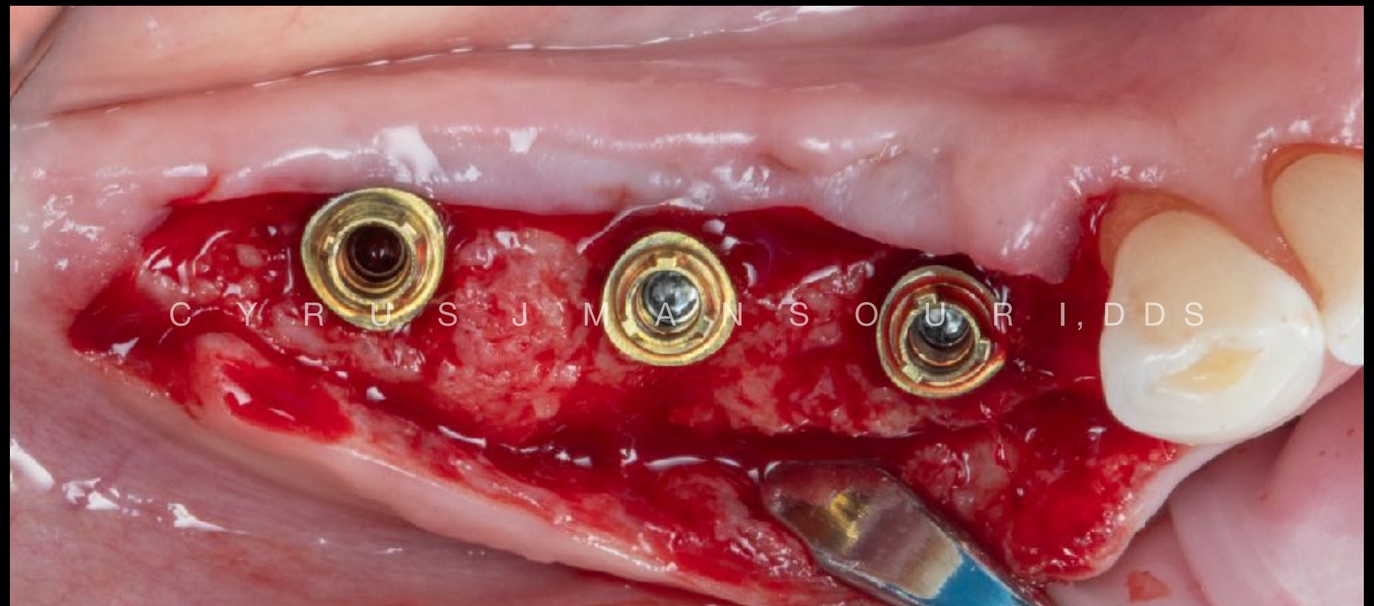
C Y R U S J M A N S O U R I, D D S

C Y R U S J M A N S O U R I, D D S

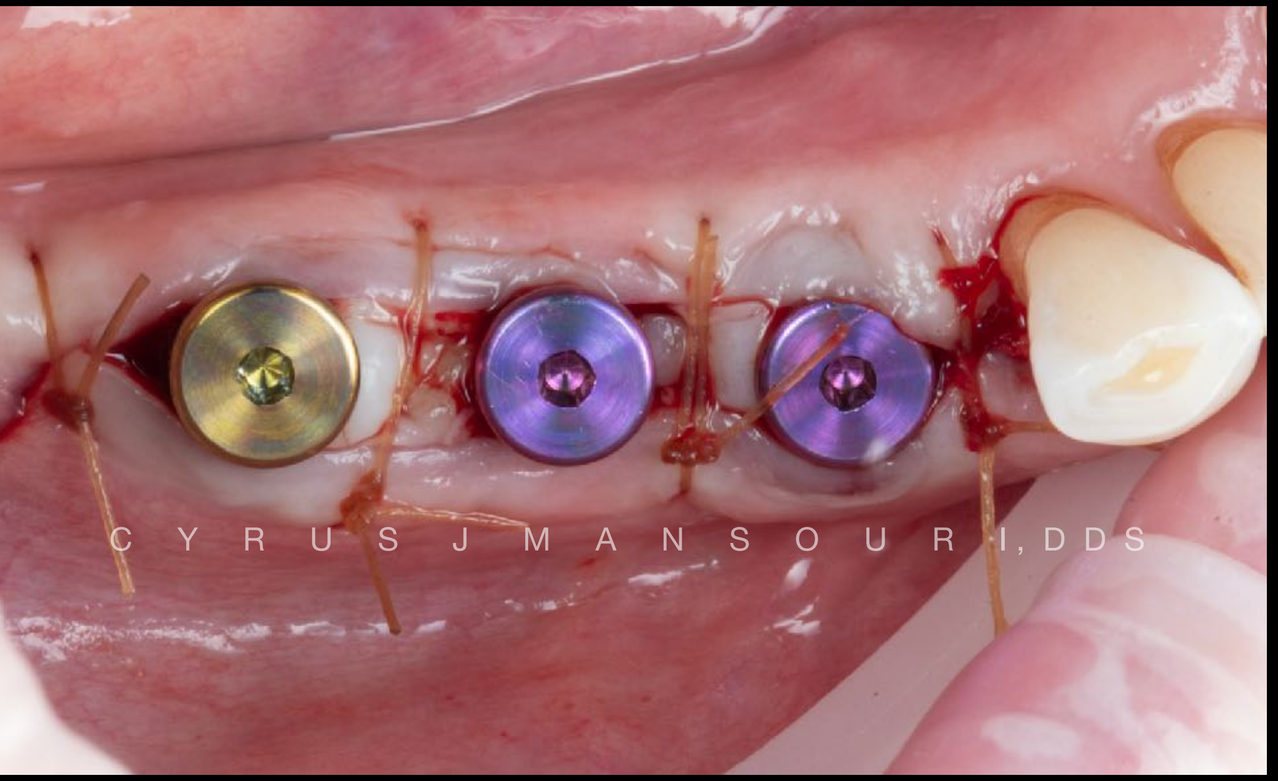
IMPORTANCE OF TISSUE MANAGEMENT

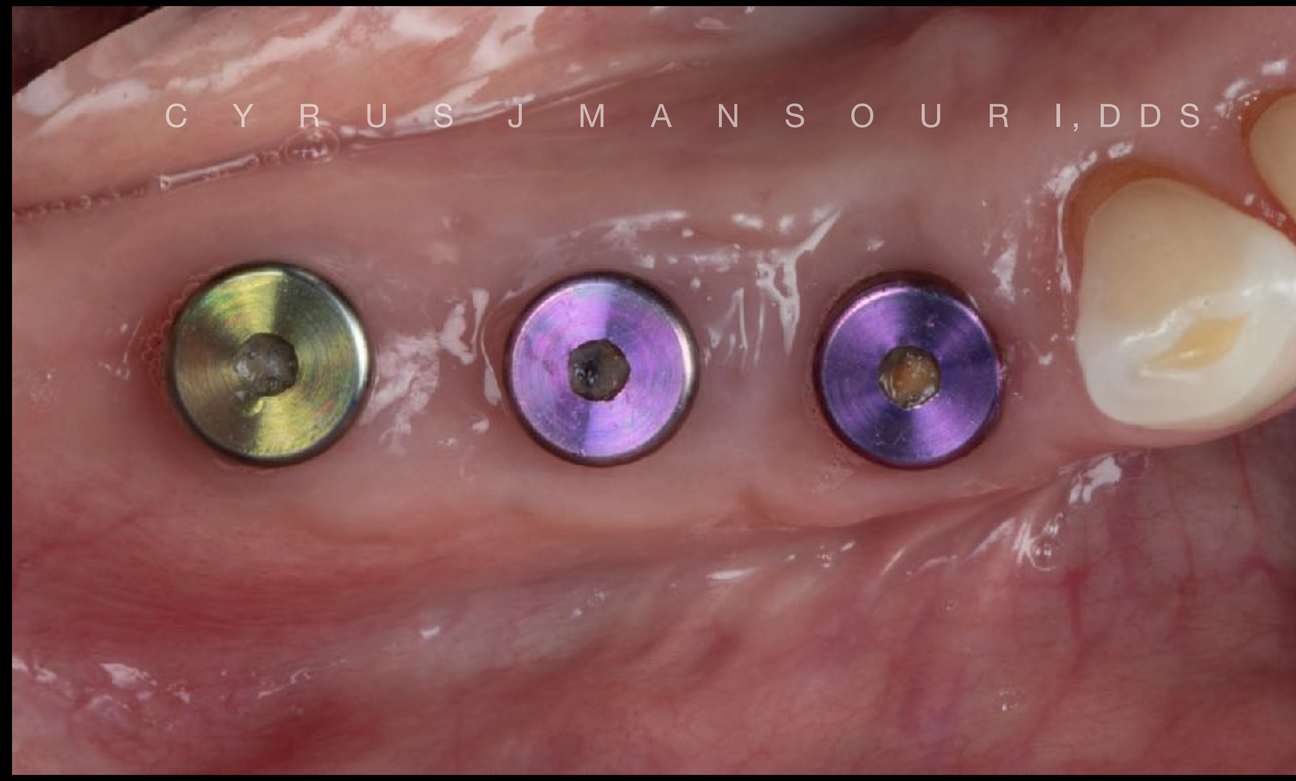






IMPORTANCE OF TISSUE MANAGEMENT






C Y R U S J M A N S O U R I, D D S

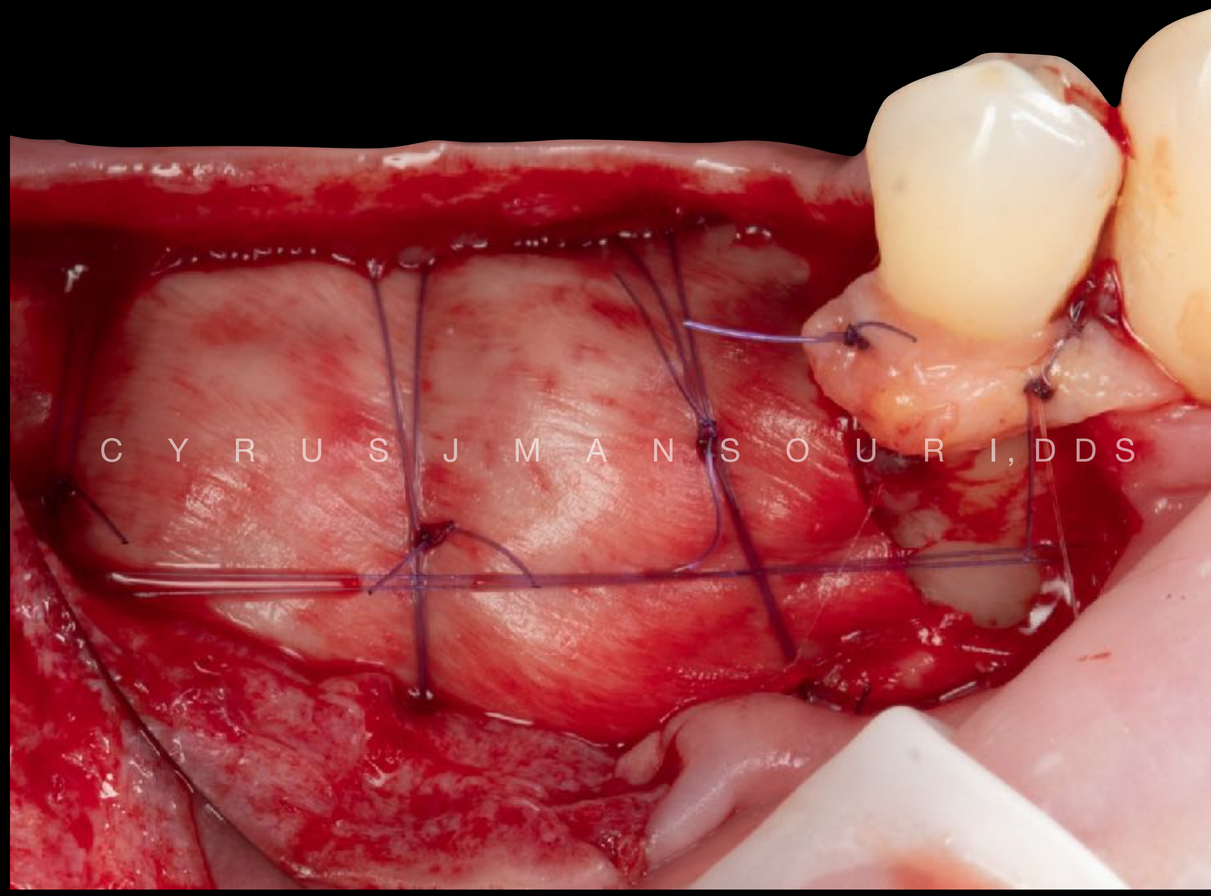

C Y R U S J M A N S O U R I, D D S

MANAGING HORIZONTAL RIDGE DEFECTS

GUIDED BONE REGENERATION



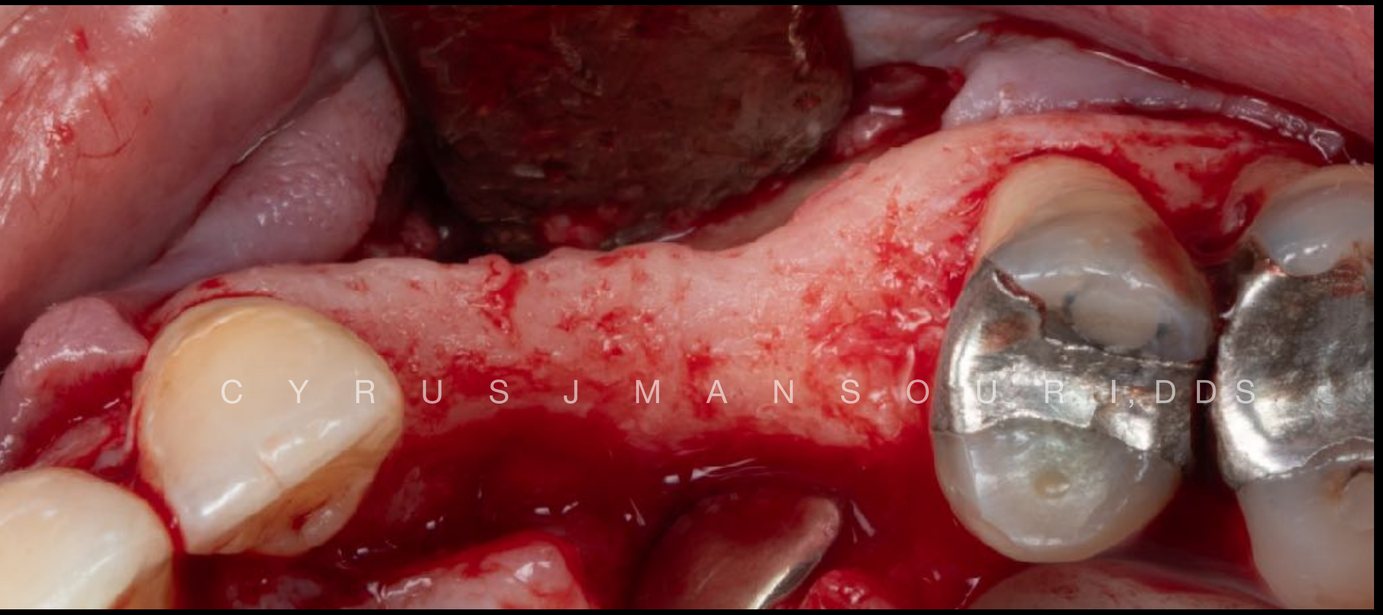
TACKS

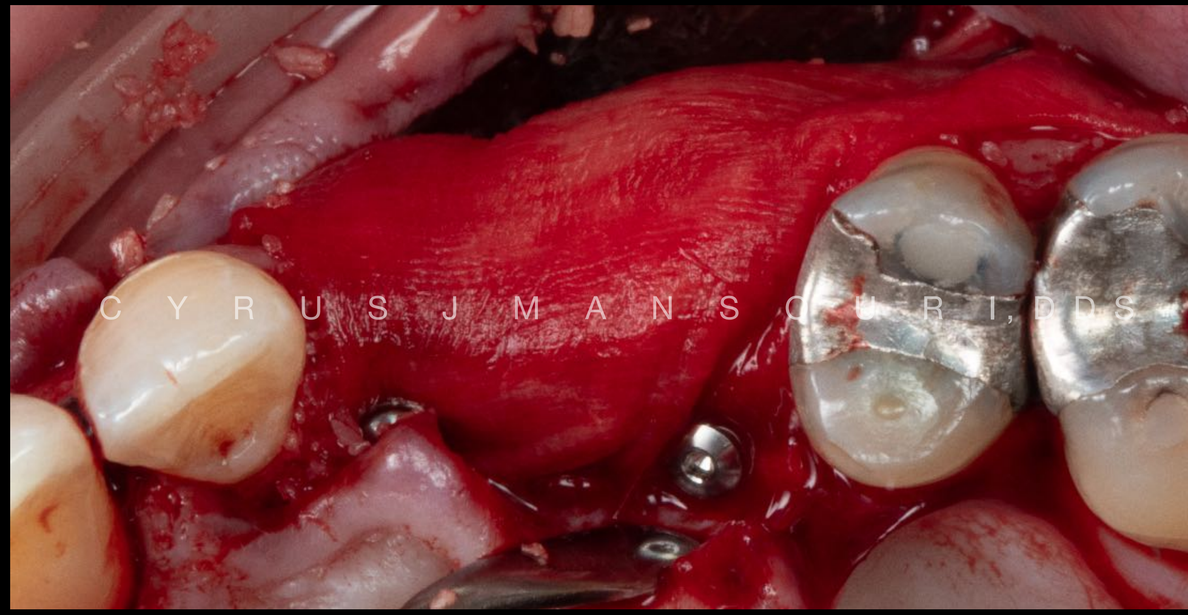


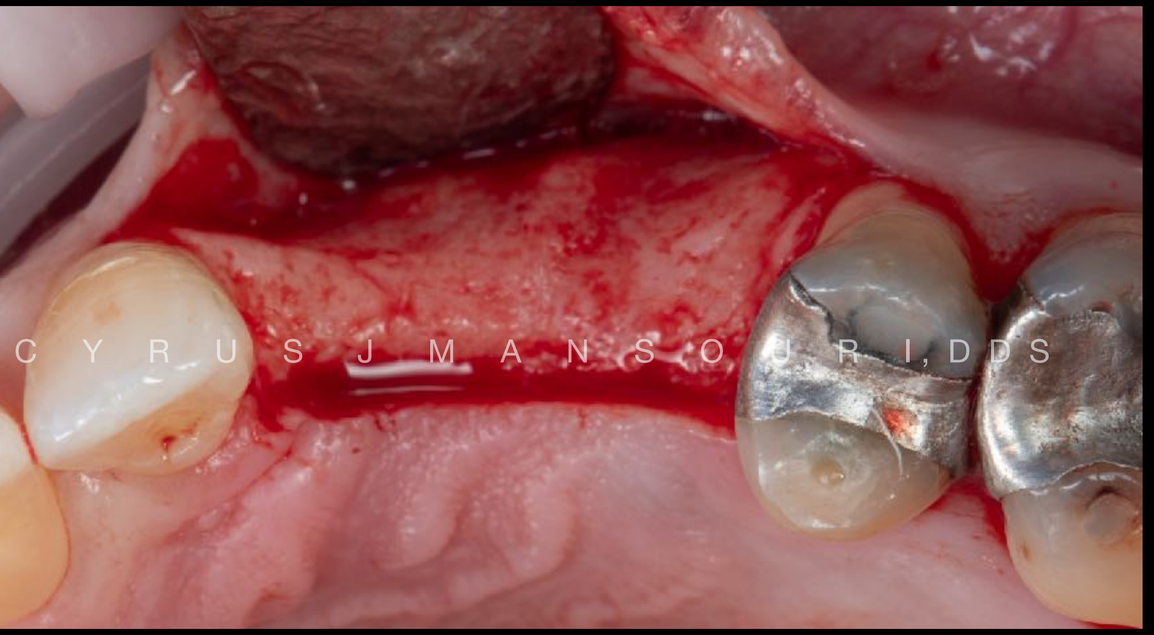
PERIOSTEAL SUTURES

GUIDED BONE REGENERATION

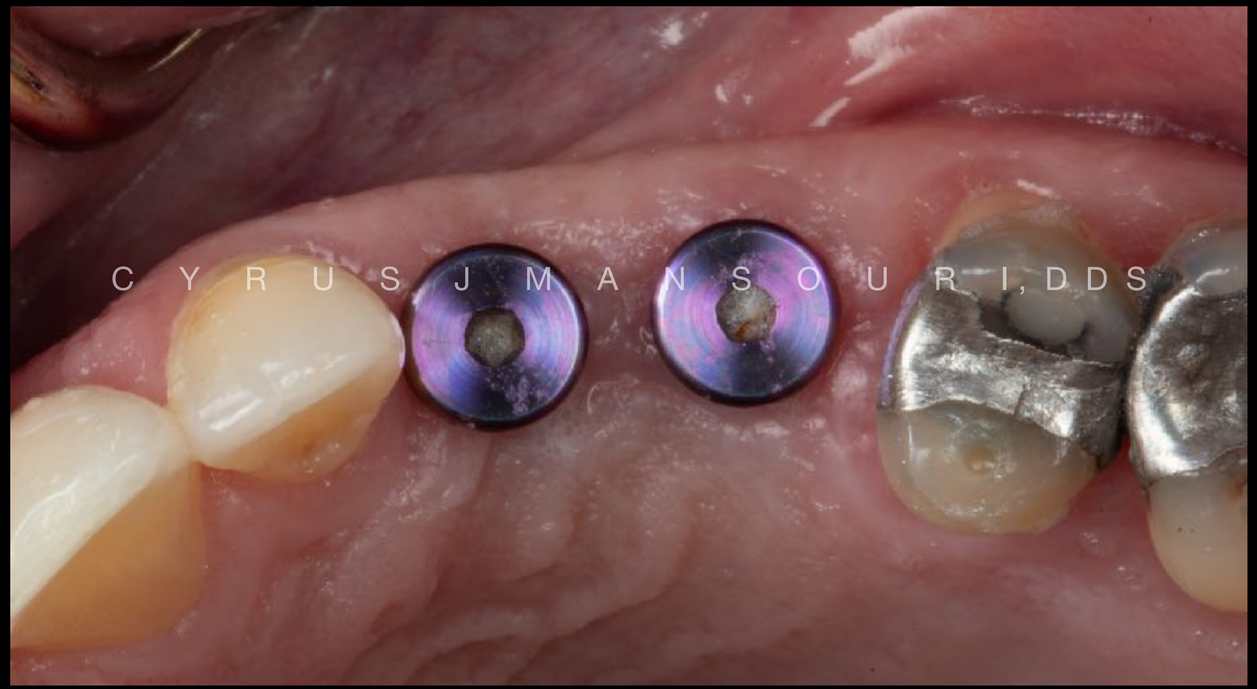
TACKS



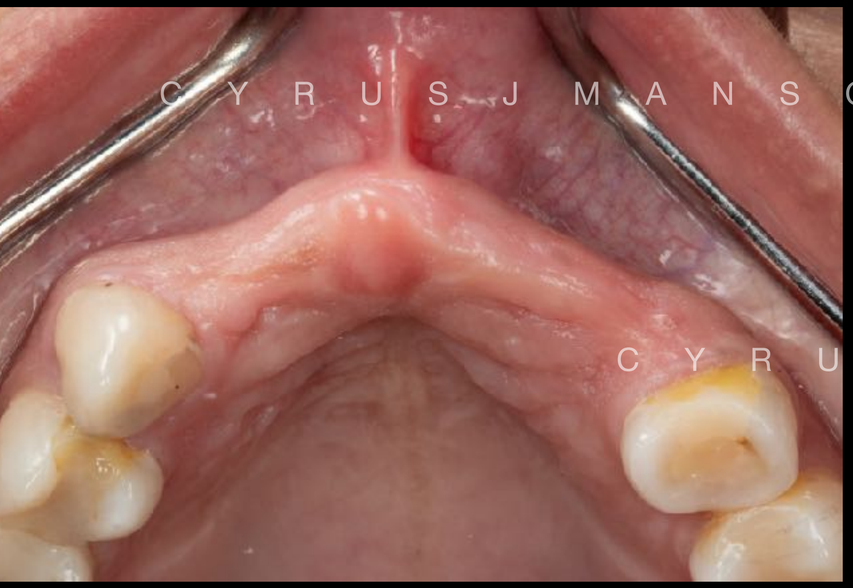


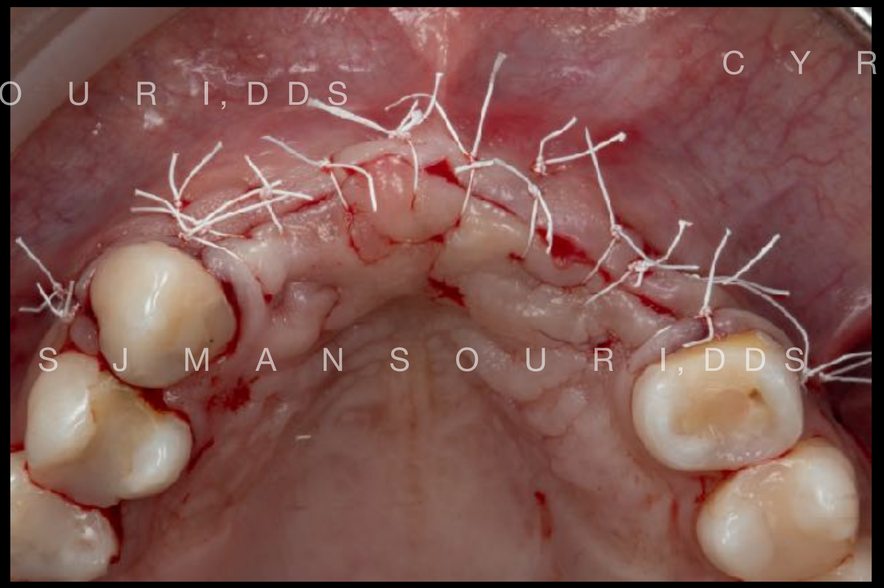

C Y R U S J M A N S O U R I, D D S


C Y R U S J M A N S O U R I, D D S

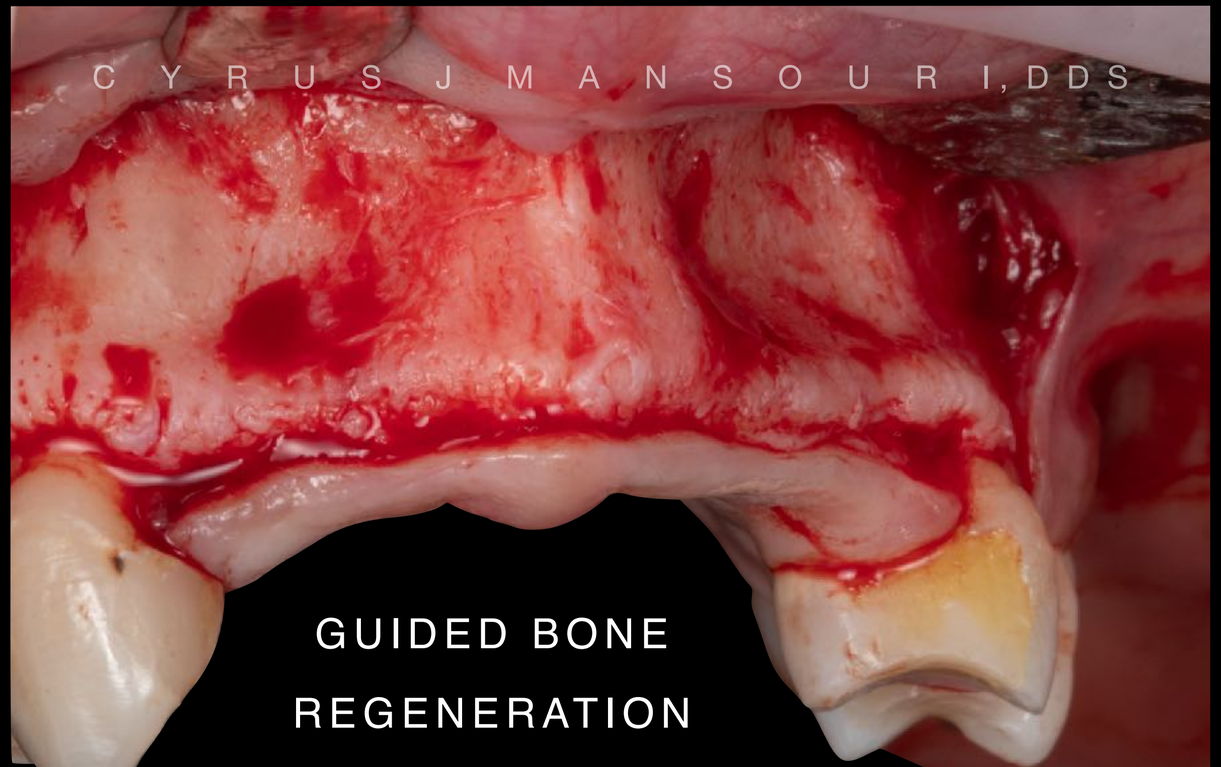

C Y R U S J M A N S O U R I, D D S

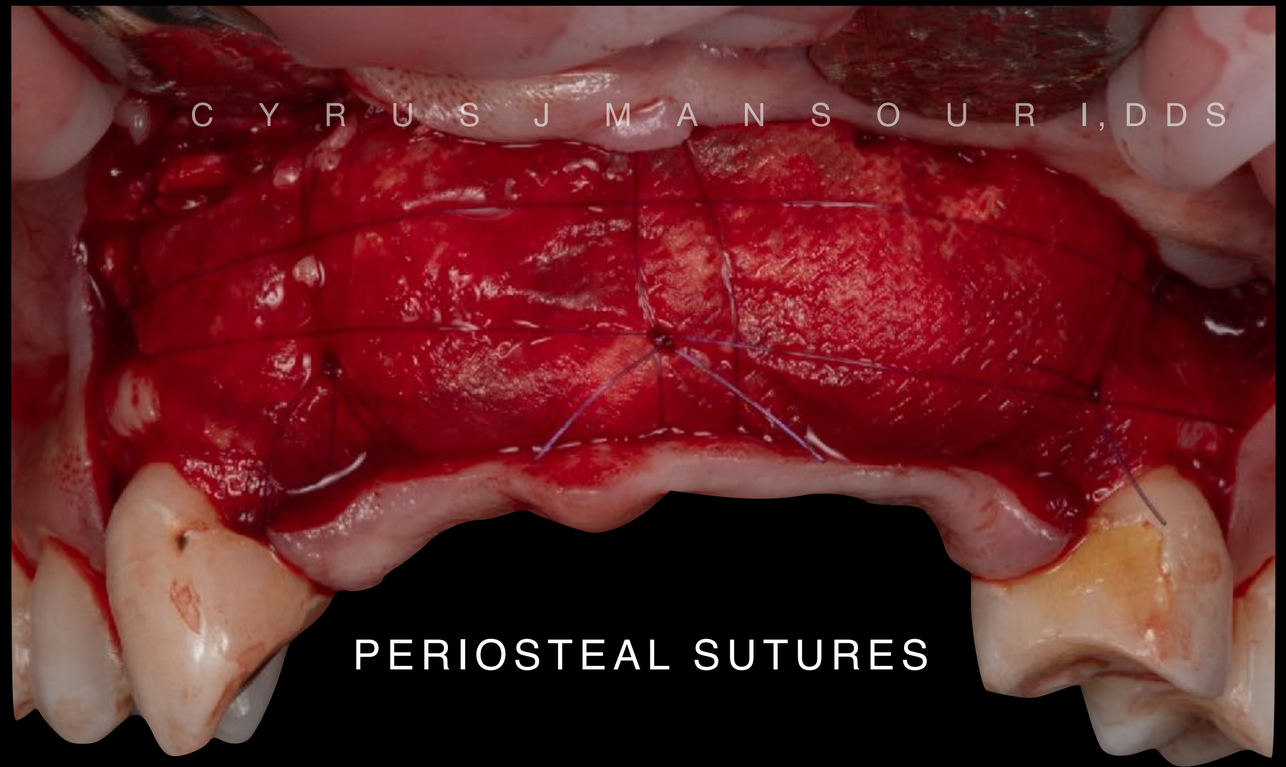

C Y R U S J M A N S O U R I, D D S
C Y R U S J M A N S O U R I, D D S
C Y R U S J M A N S O U R

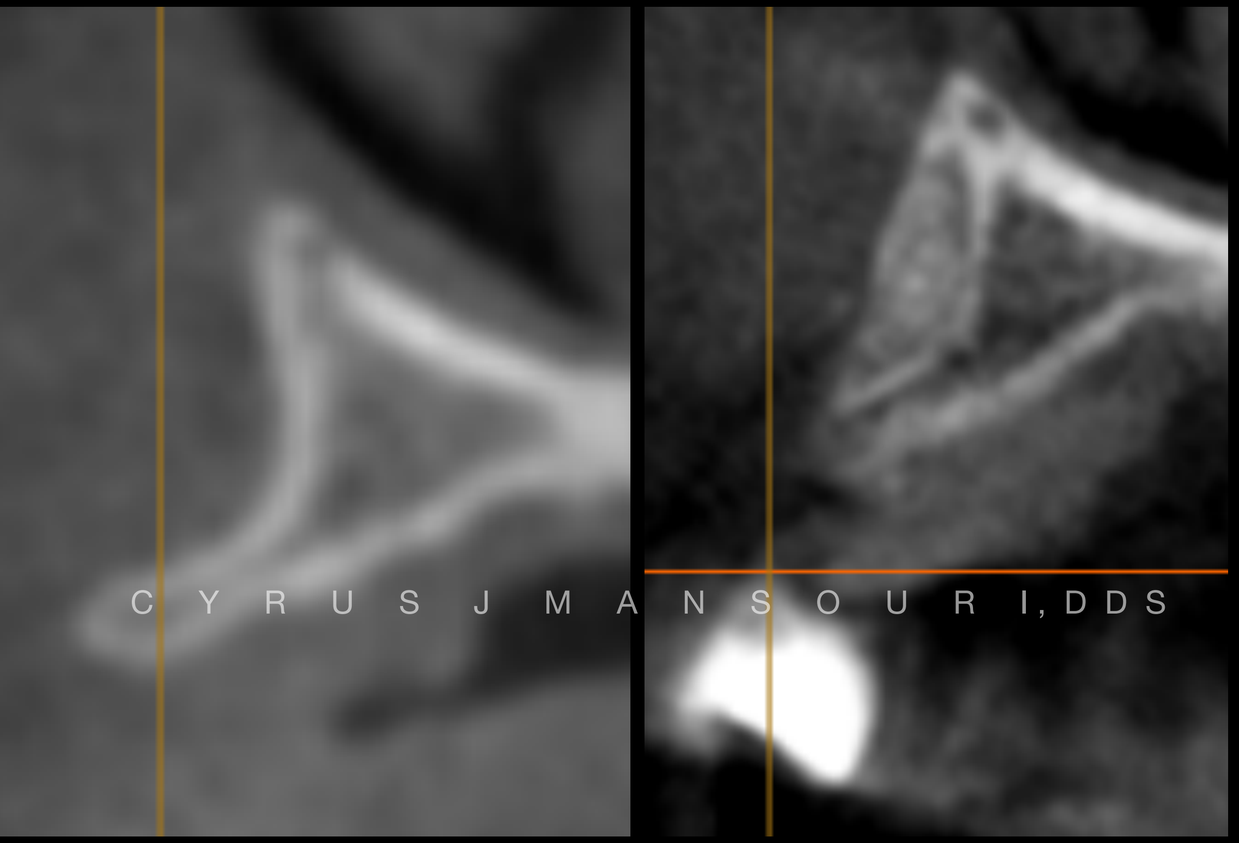

CYRUS J MANSOURI, DDS


CYRUS J MANSOURI, DDS
CYRUS J MANSOURI, DDS


CYRUS J MANSOURI, DD


CYRUS J MANSOURI, DDS
GUIDED BONE
REGENERATION


CYRUS J MANSOURI, DDS
PERIOSTEAL SUTURES



BEFORE

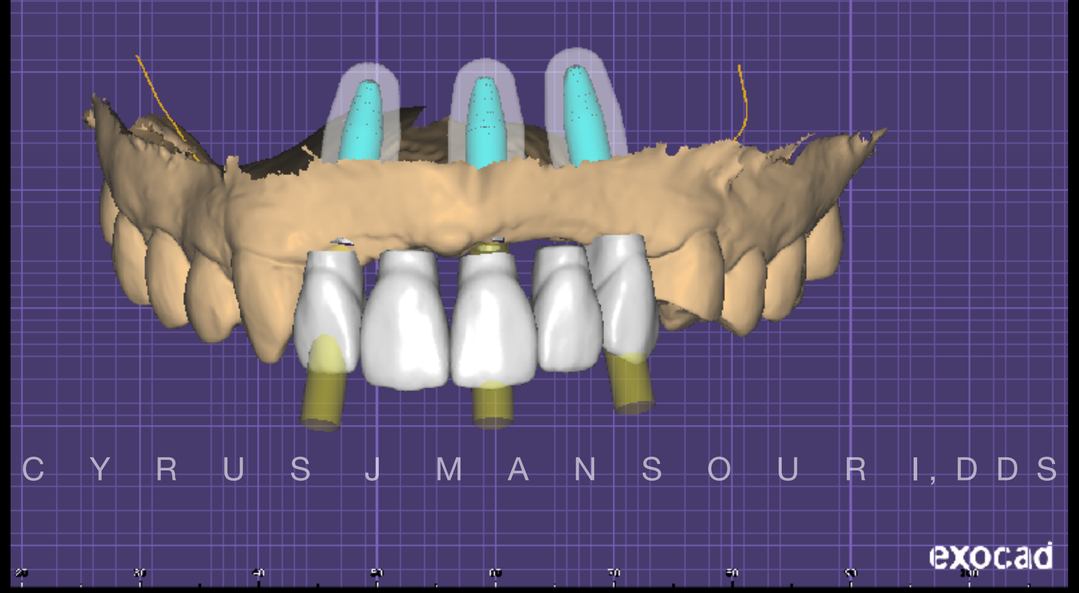
AFTER

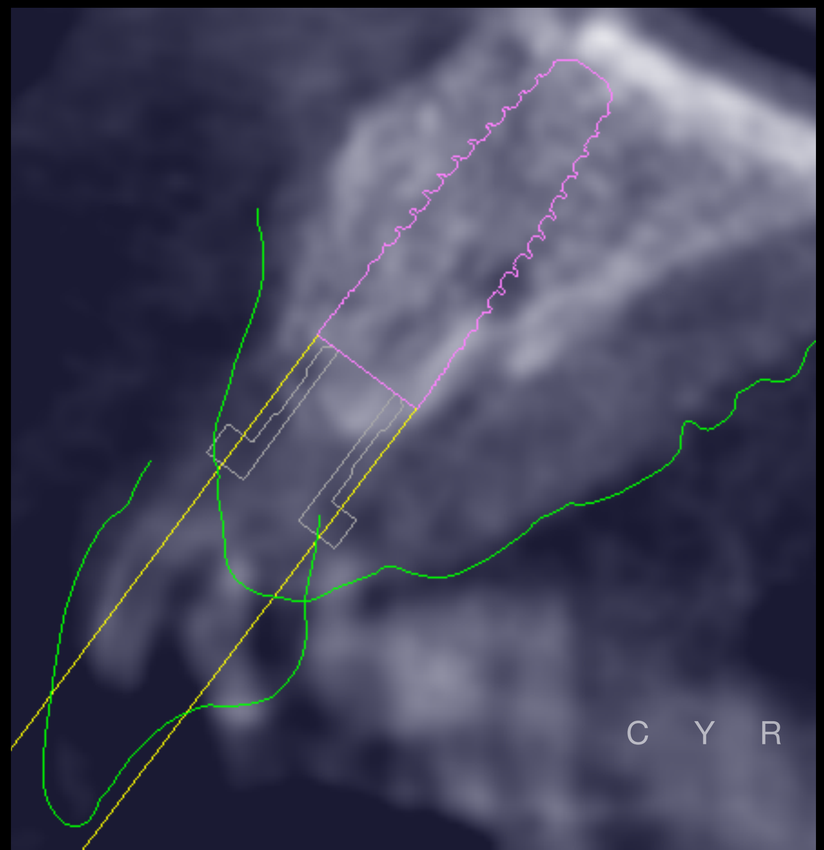


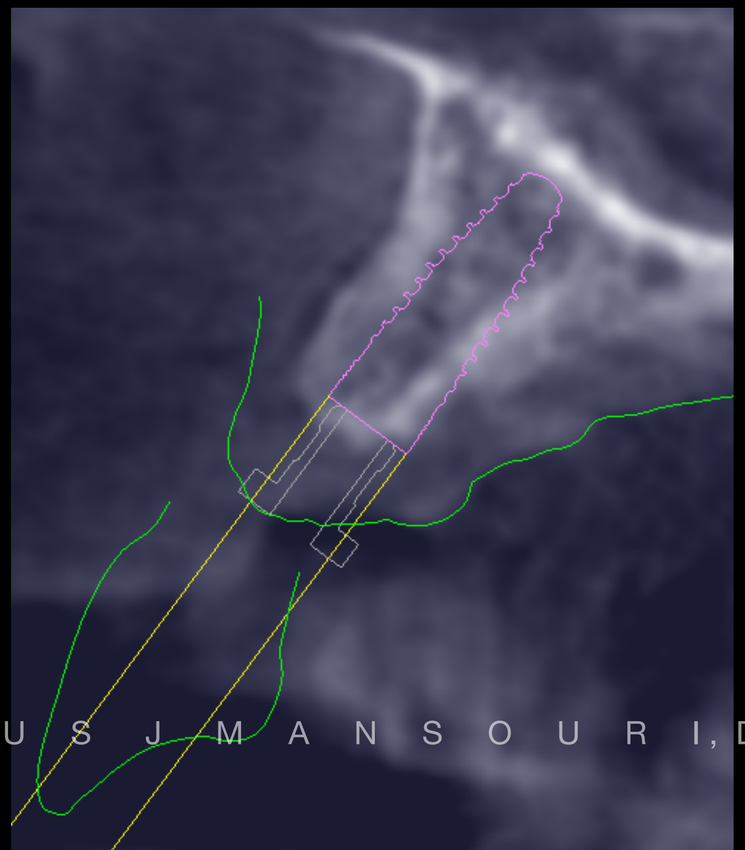
BEFORE



AFTER

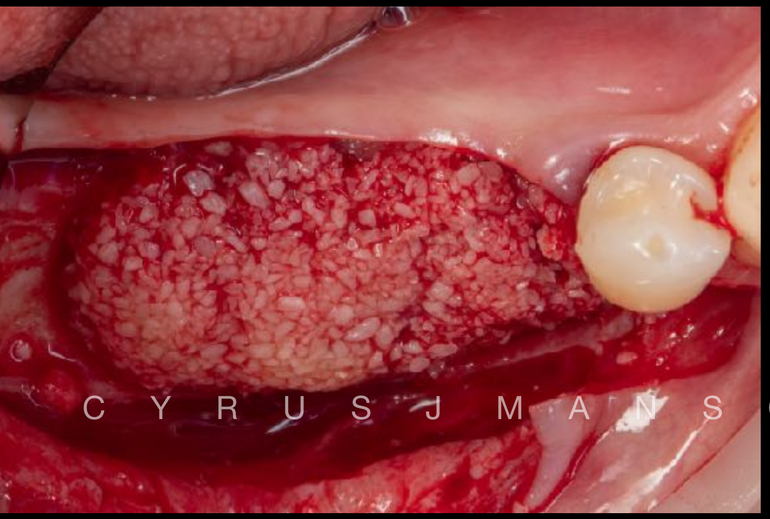

C Y R U S J M A N S O U R I, D D S
exocad

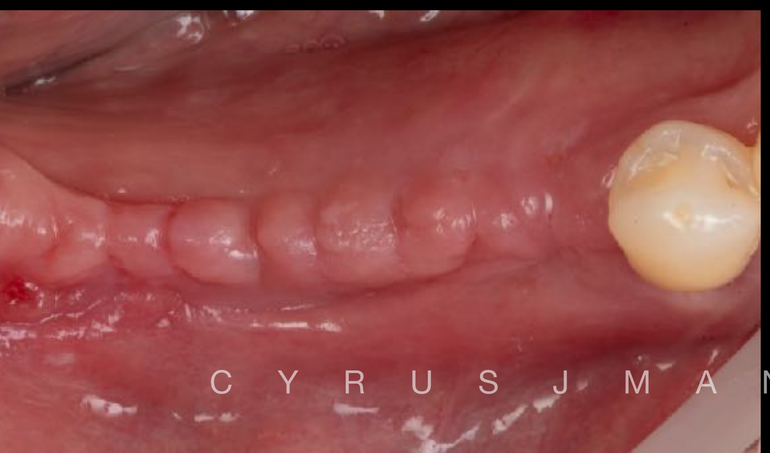

C Y R U S J M A N S O U R I, D D S

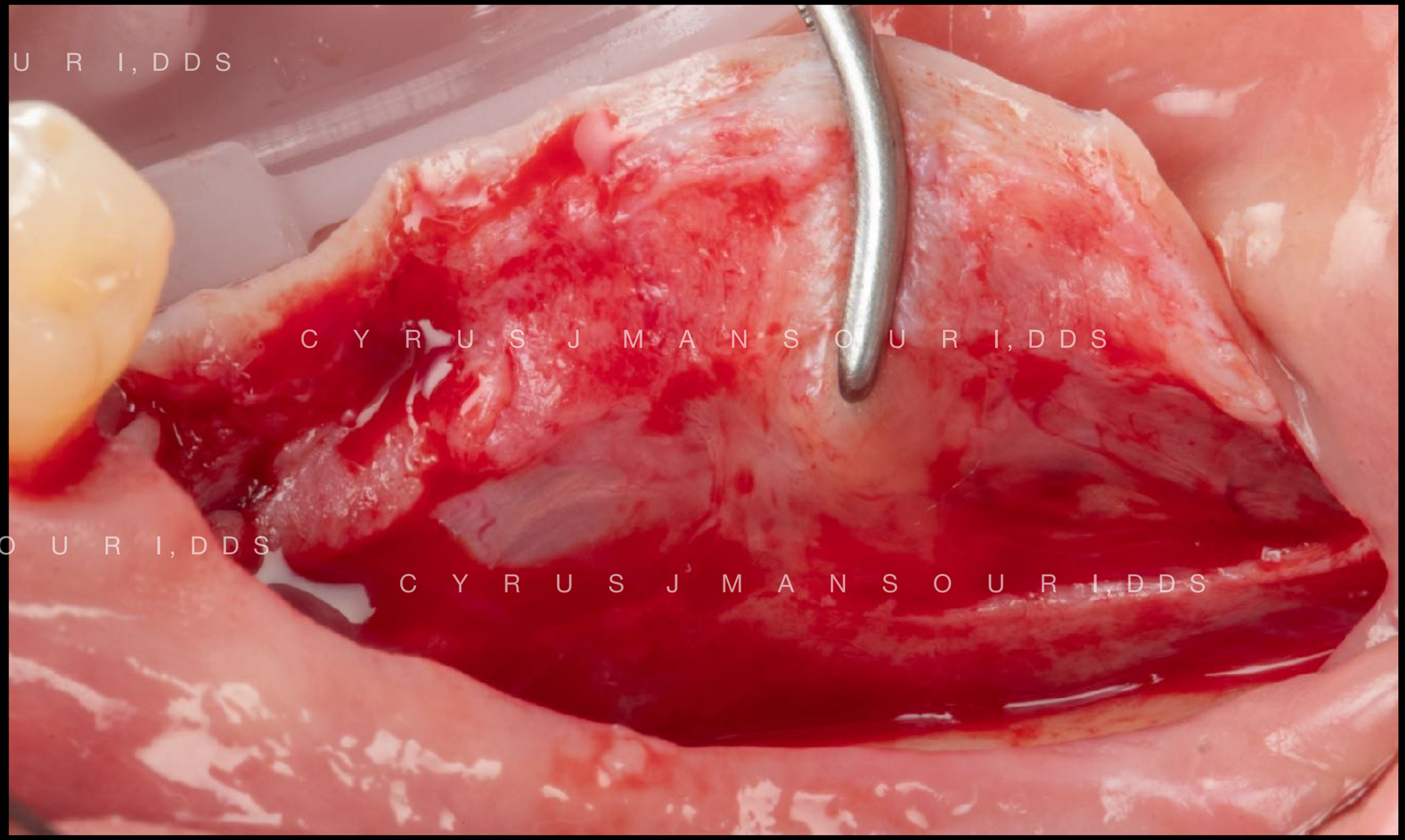




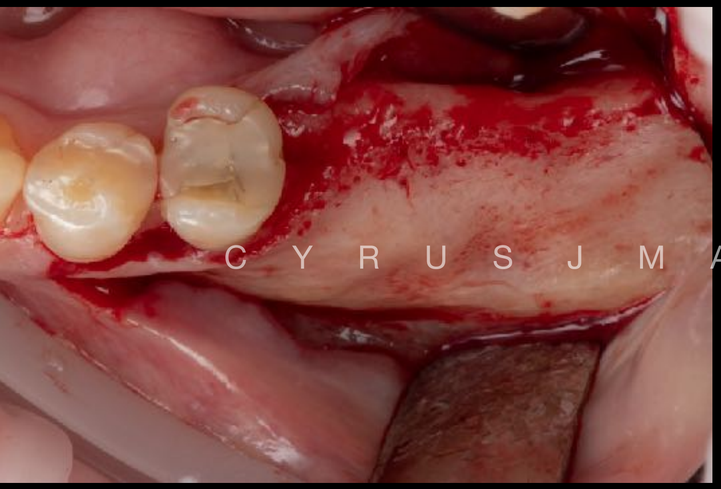


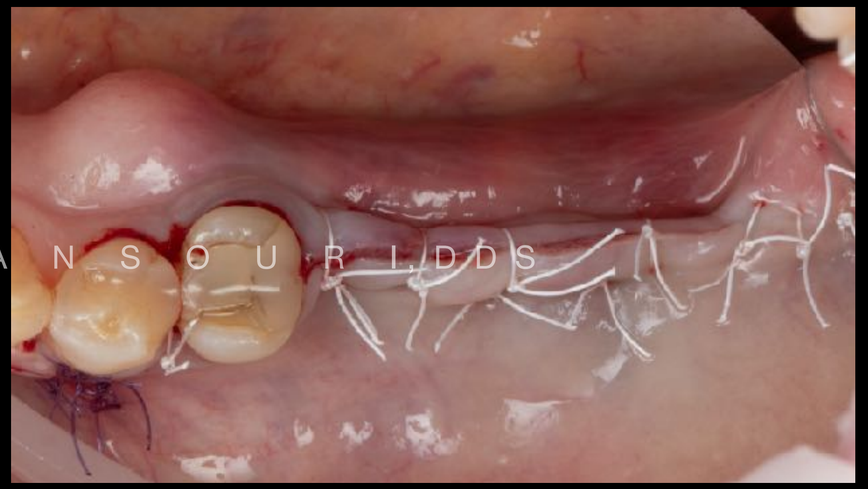




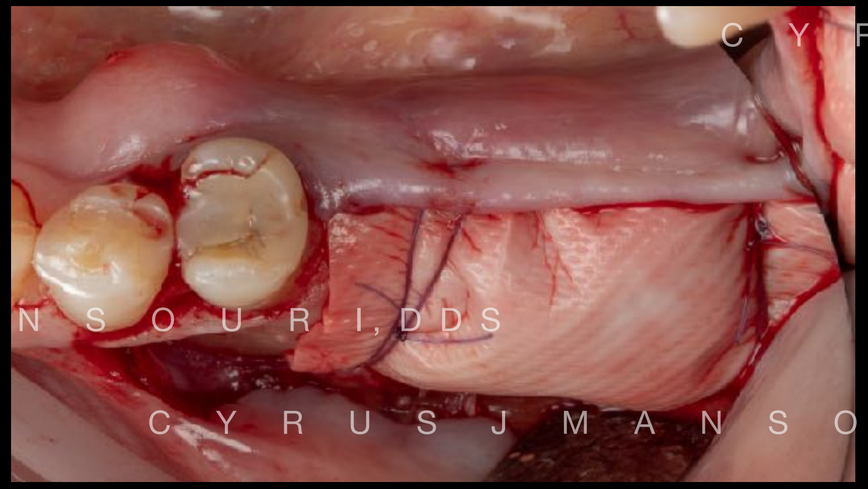


PERIOSTEAL RELEASE



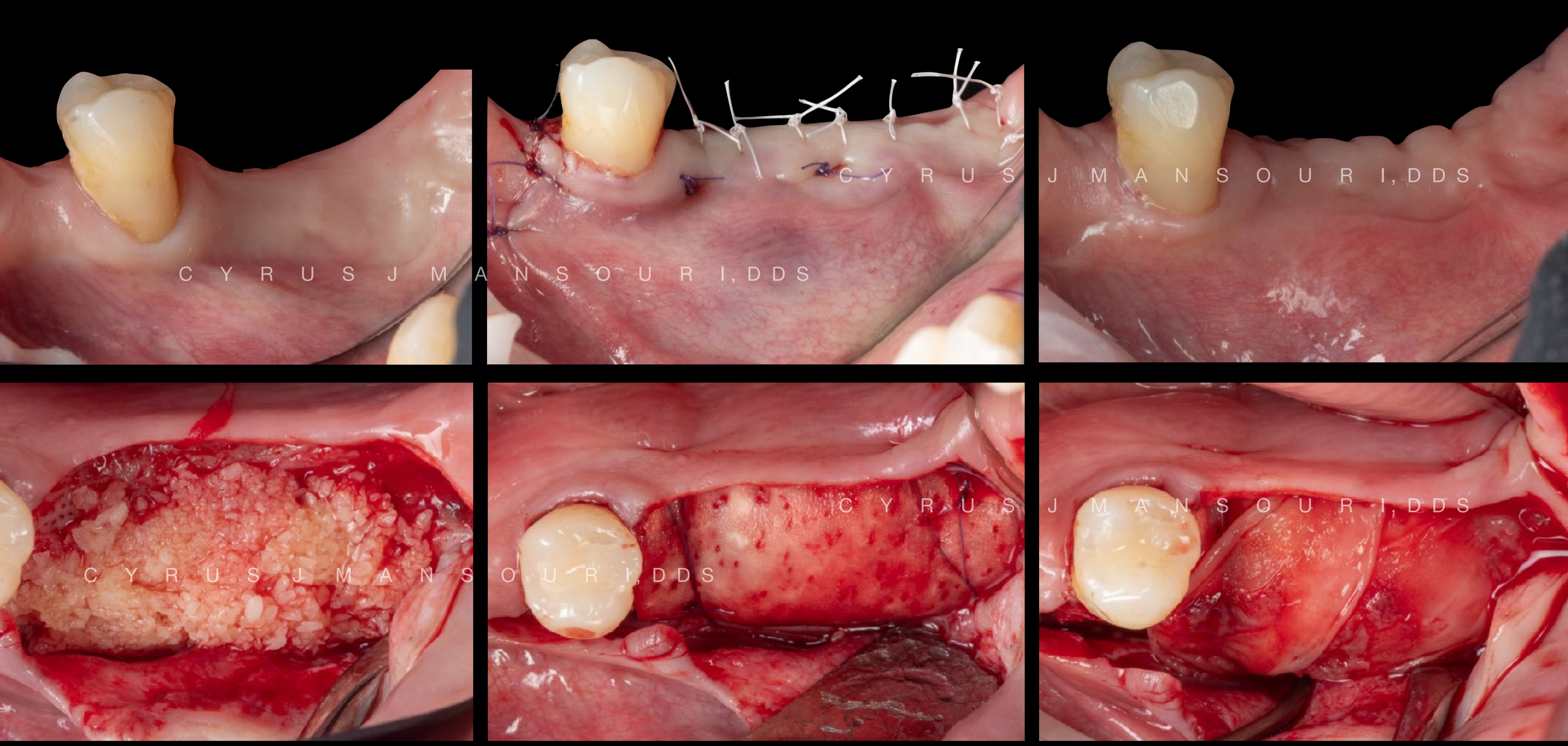




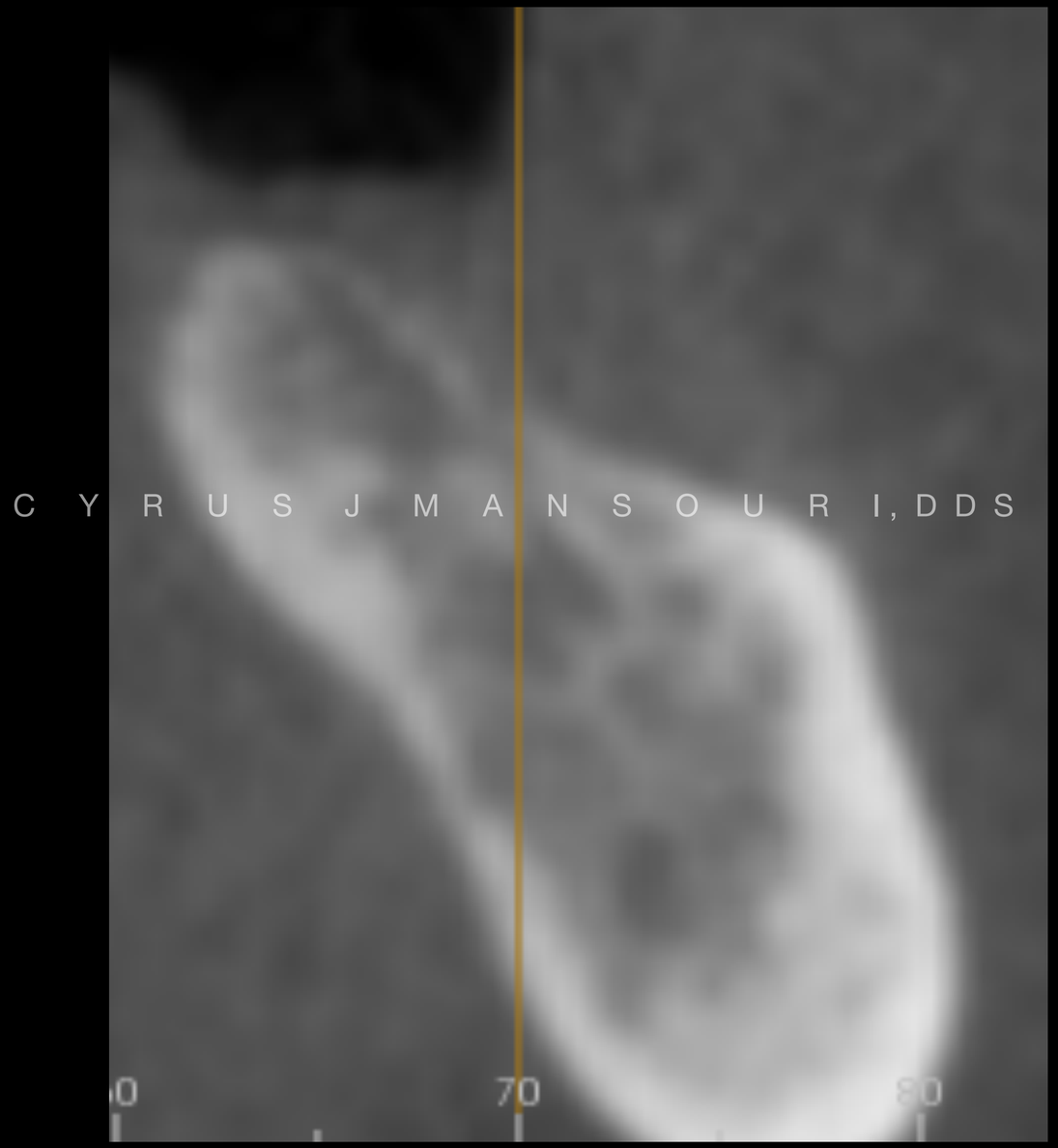




TISSUE EVERSION

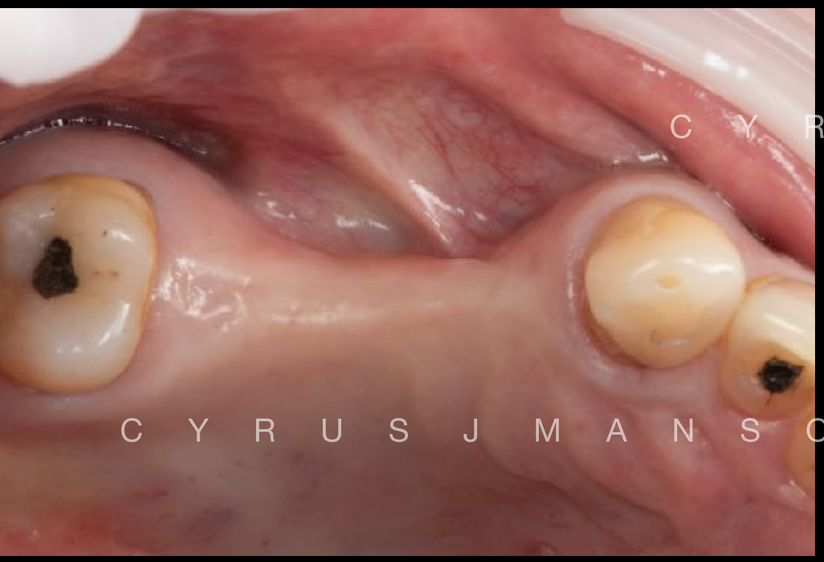


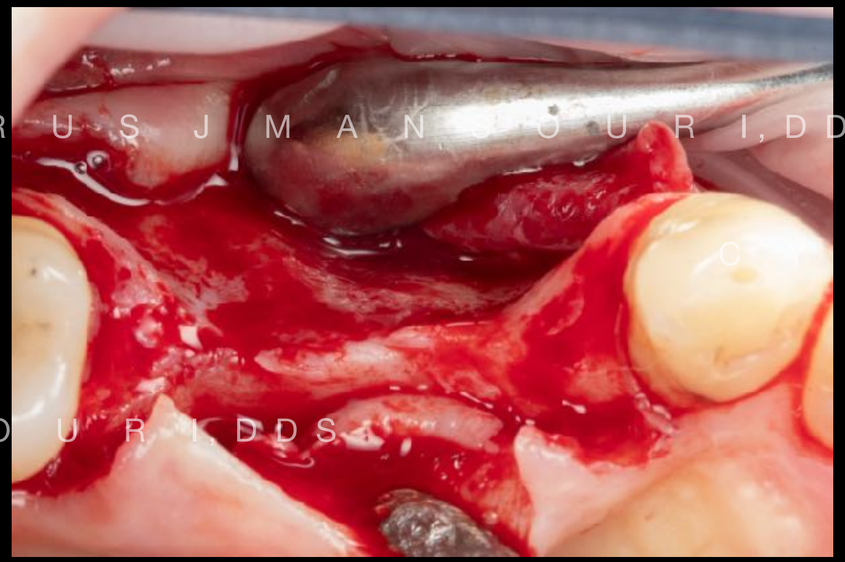
GUIDED BONE REGENERATION - PATIENT DC



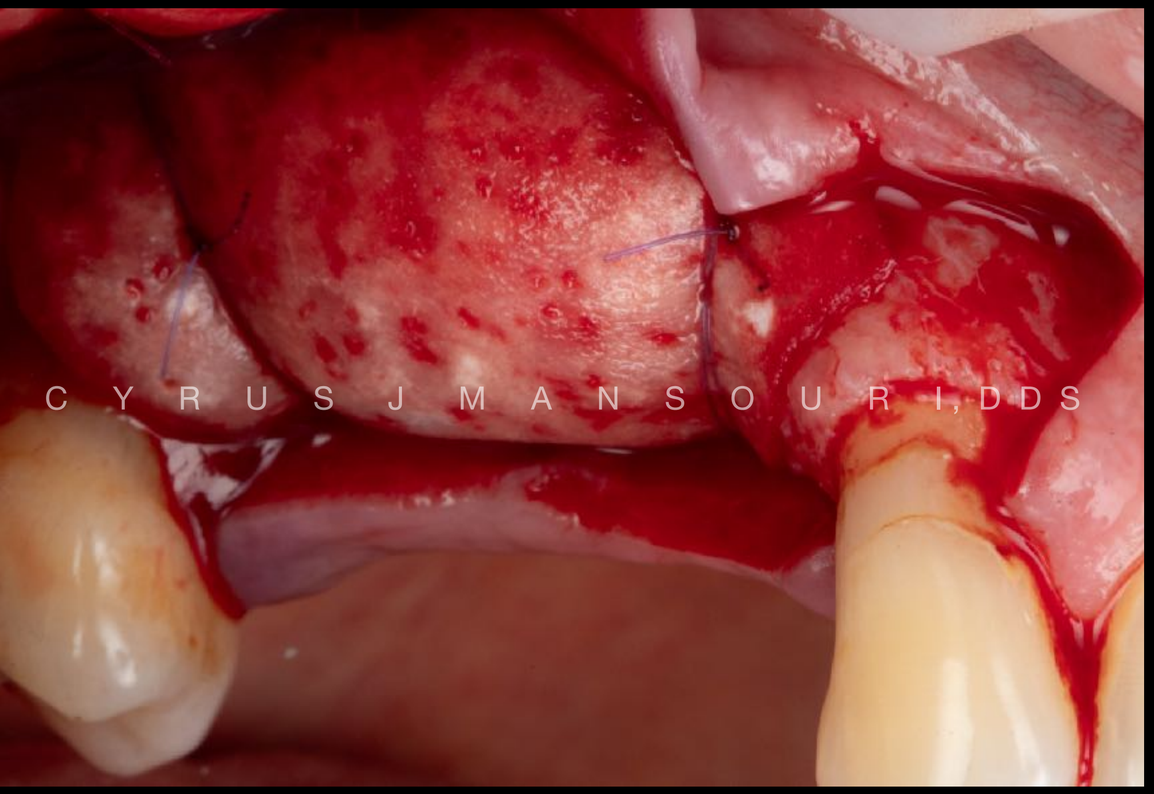


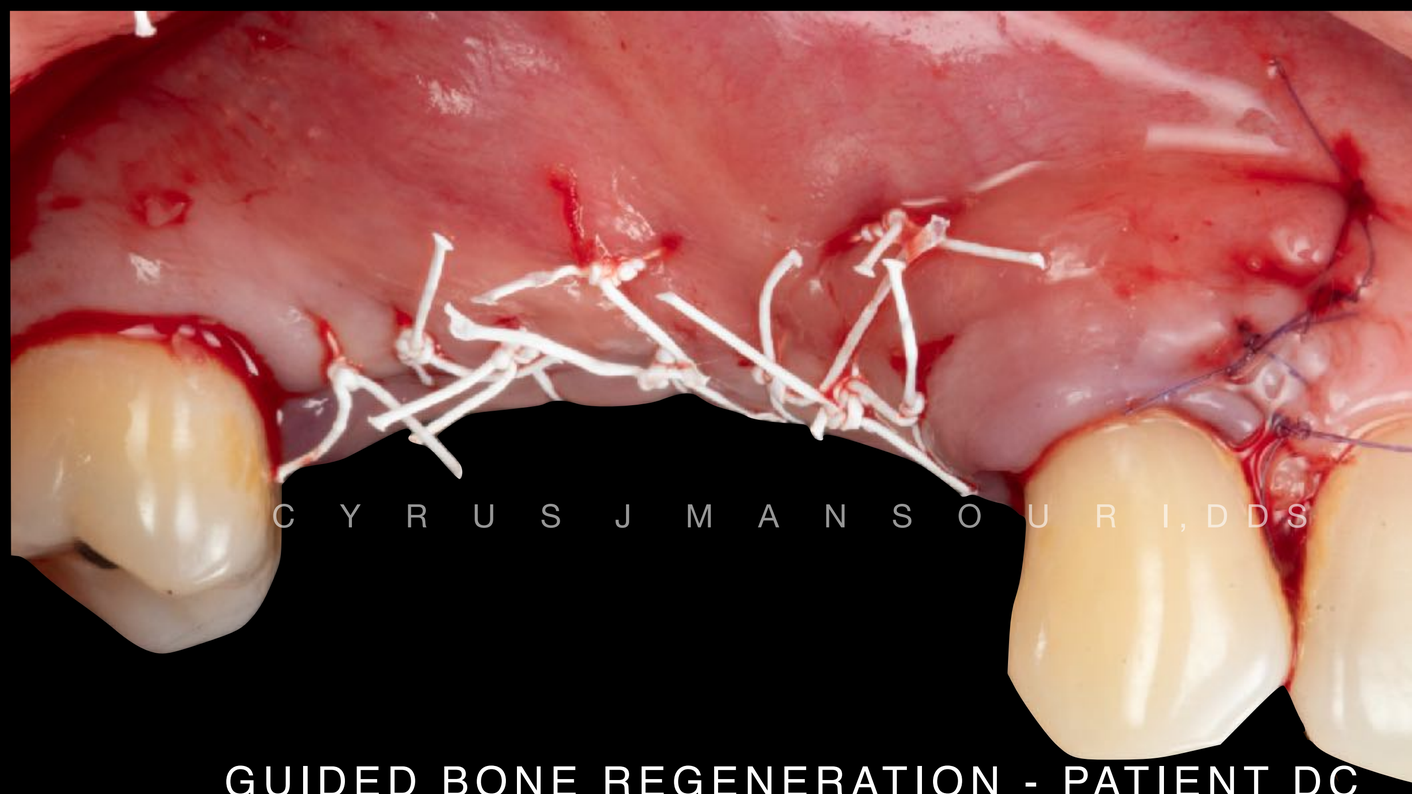
GUIDED BONE REGENERATION - PATIENT DC





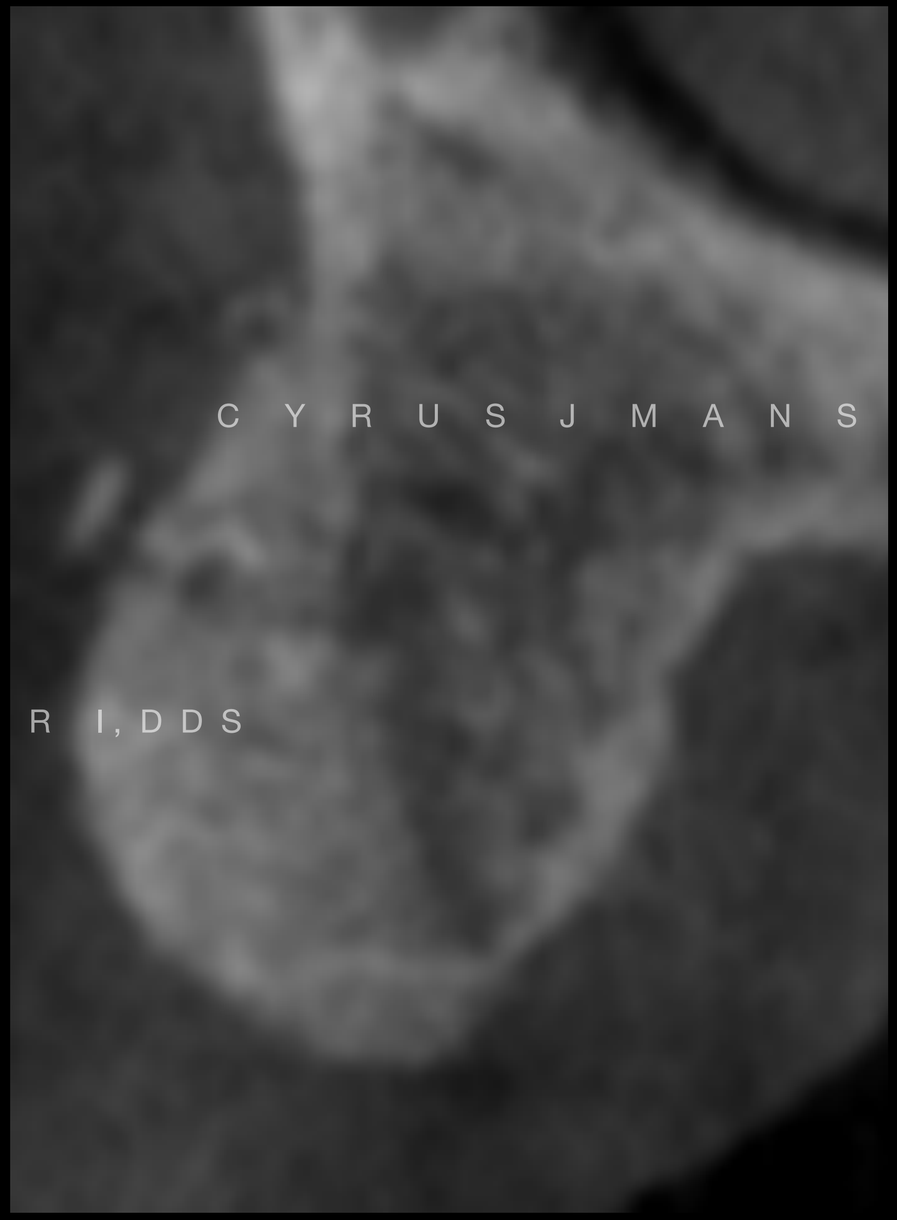






GUIDED BONE REGENERATION - PATIENT DC





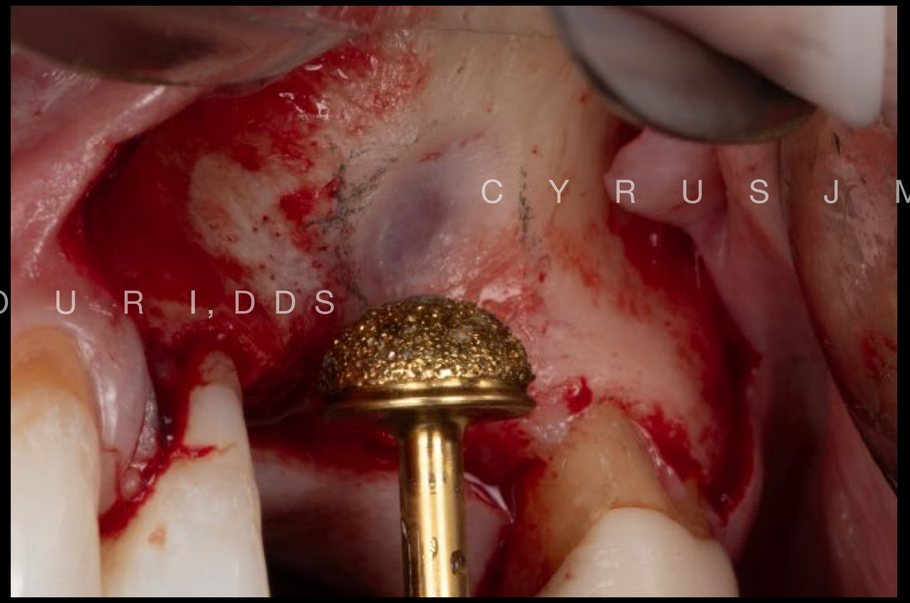
GUIDED BONE REGENERATION - PATIENT DC





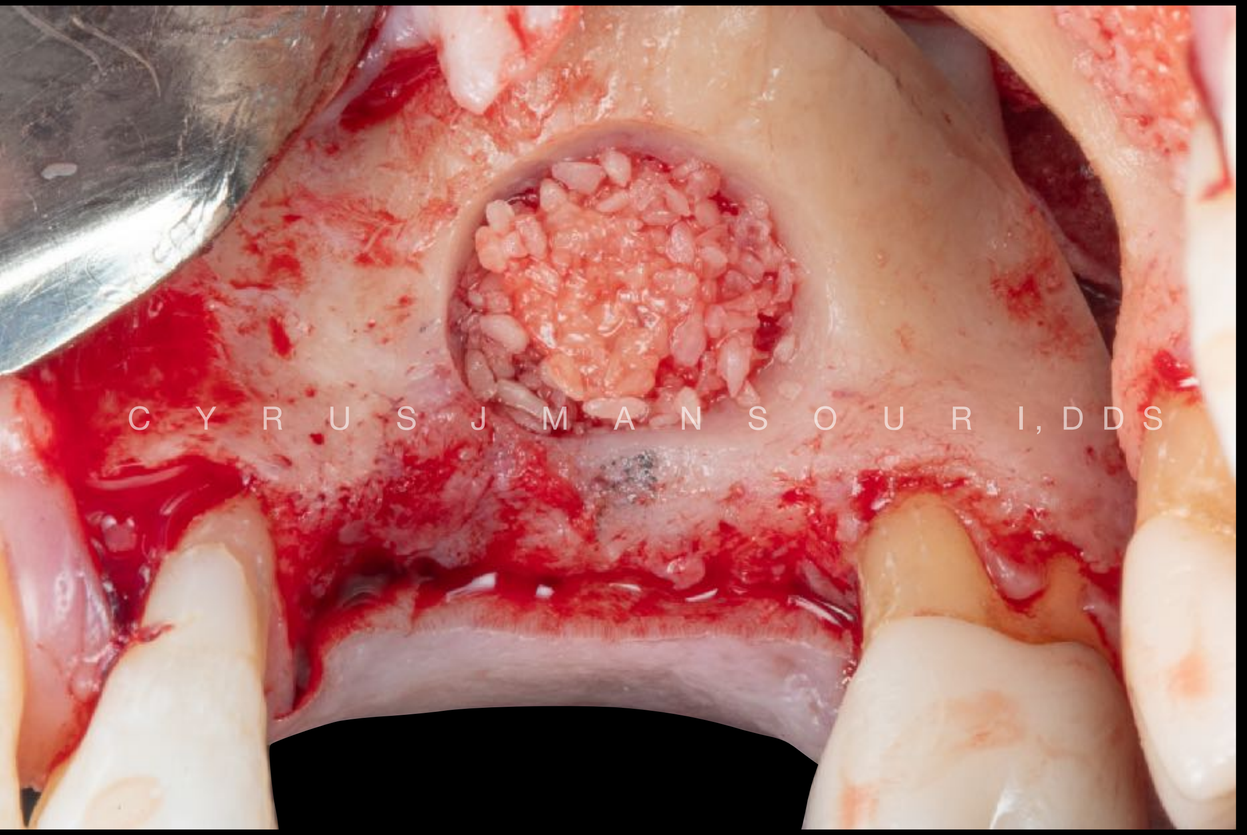
LATERAL SINUS AUGMENTATION

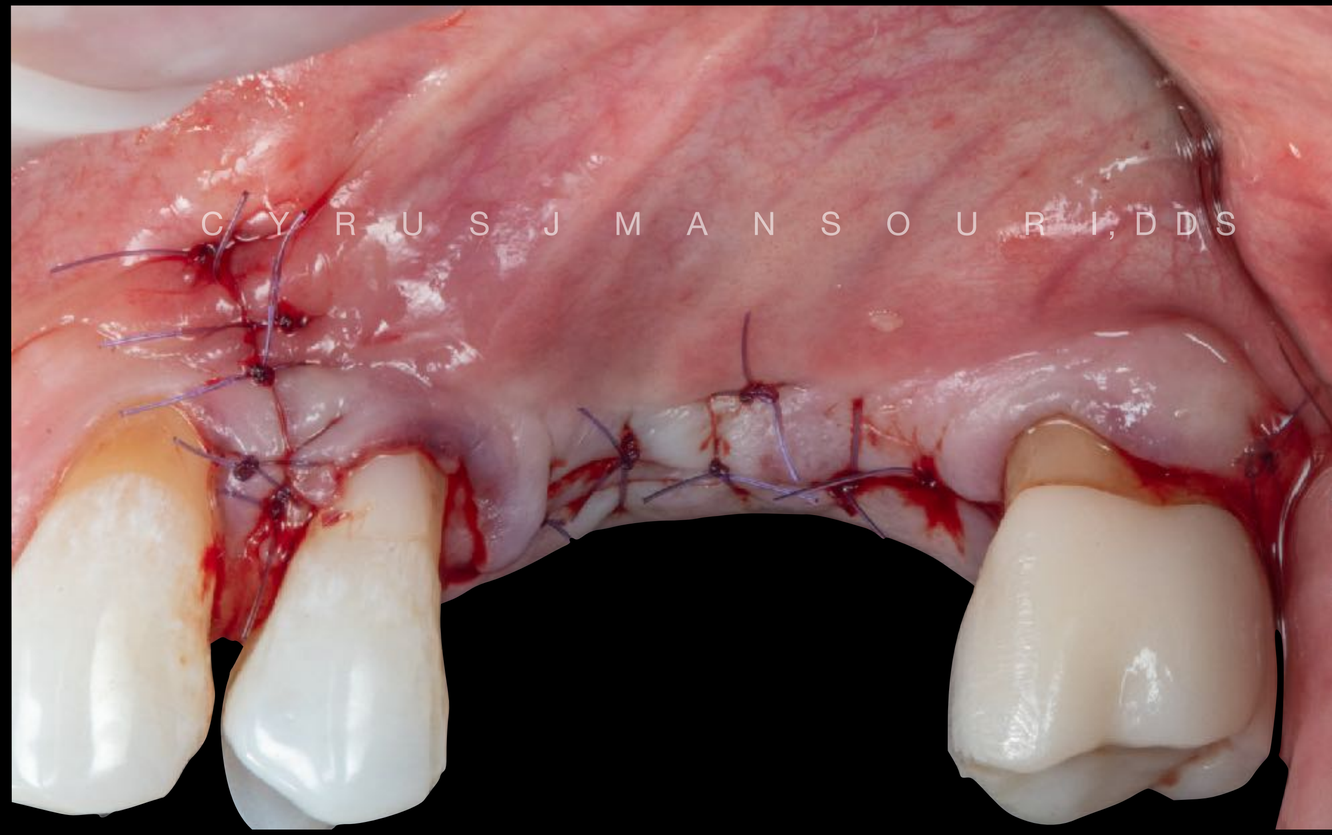




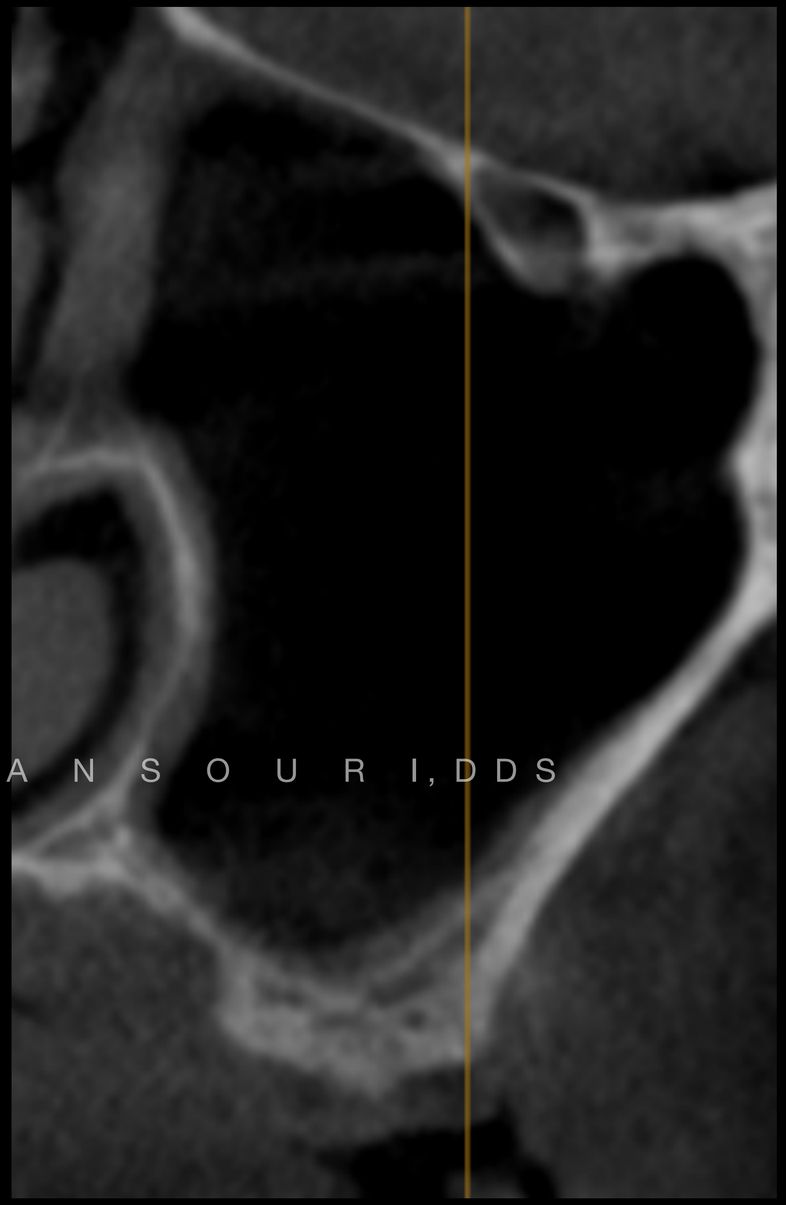


LATERAL SINUS AUGMENTATION

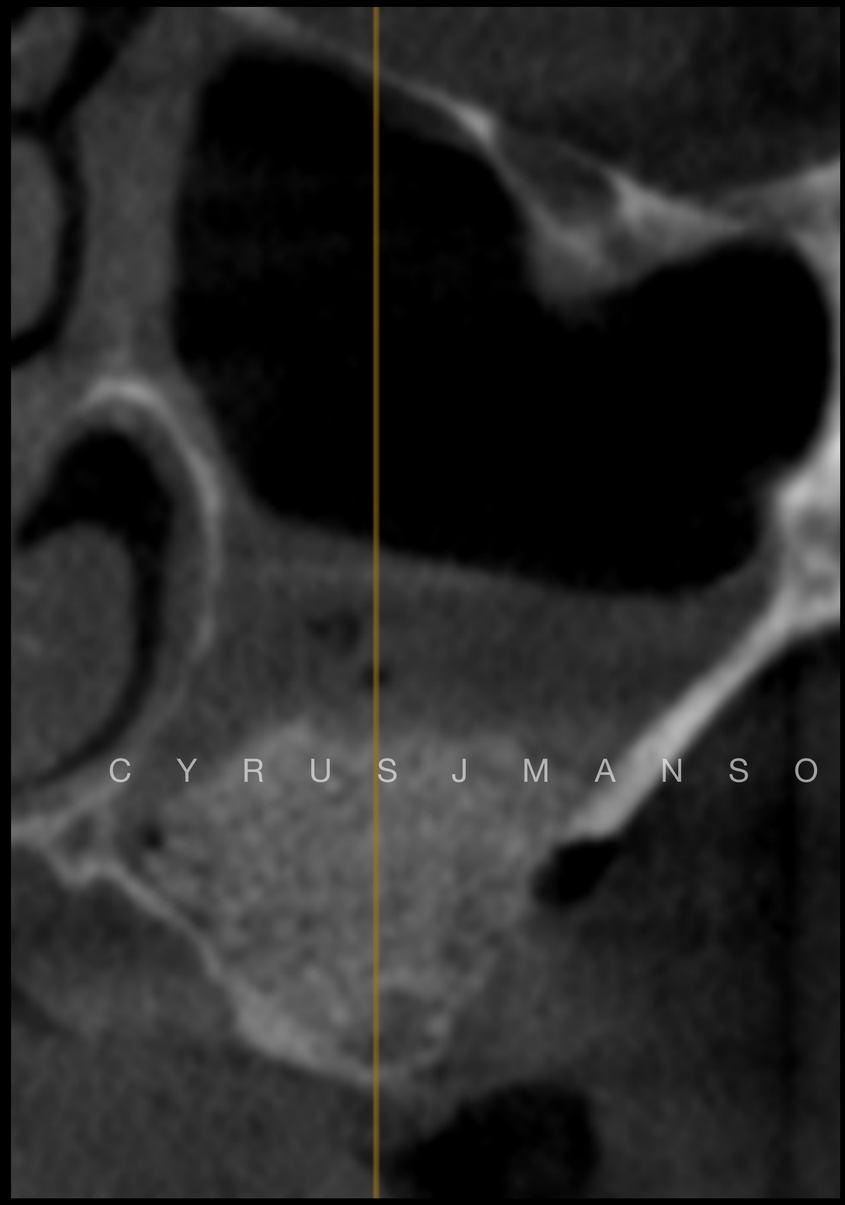




LATERAL SINUS AUGMENTATION



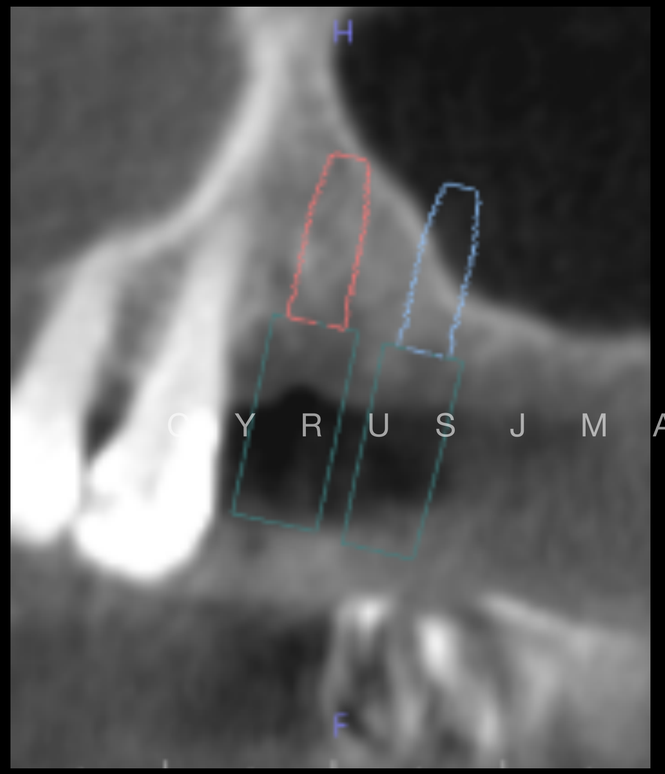
C Y R U S J M A N S O U R I, D D S

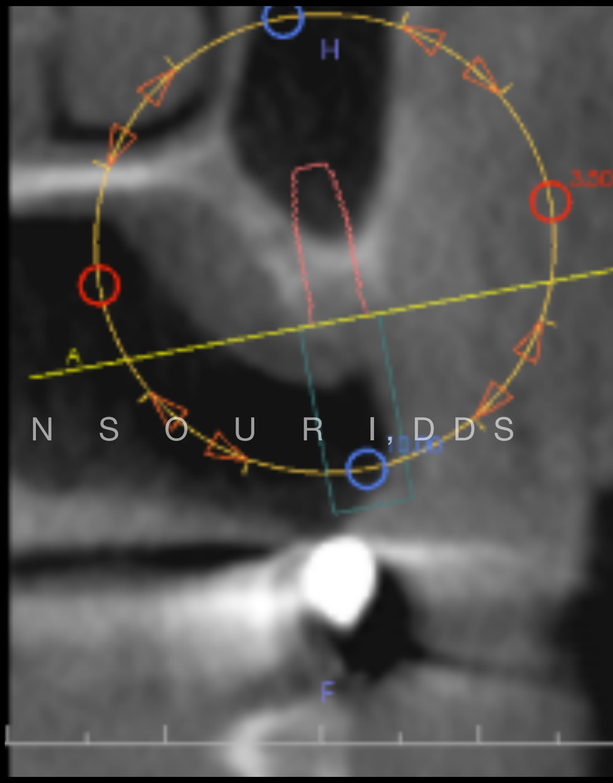


C Y R U S J M A N S O U R I, D D S

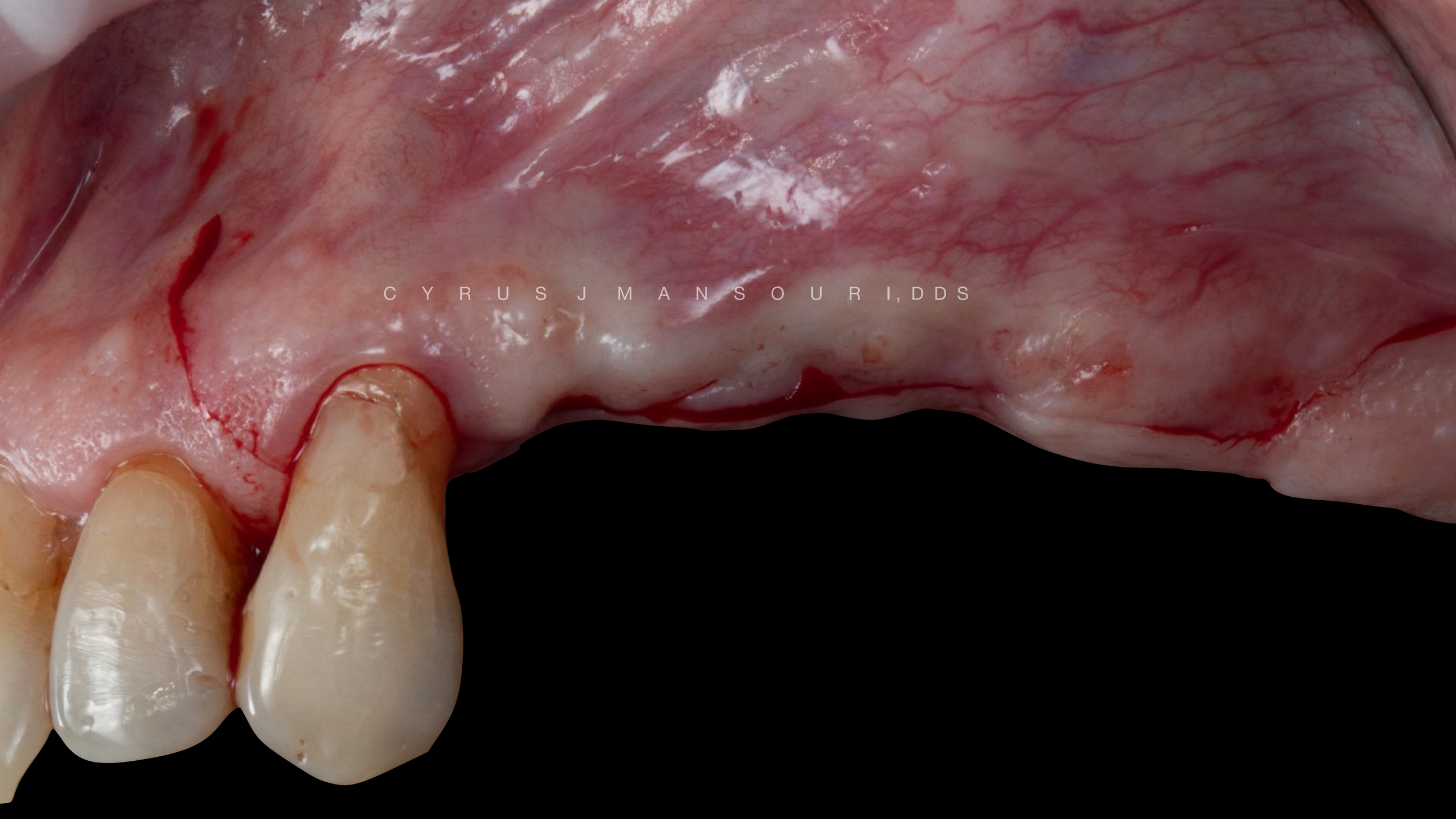
LATERAL SINUS AUGMENTATION

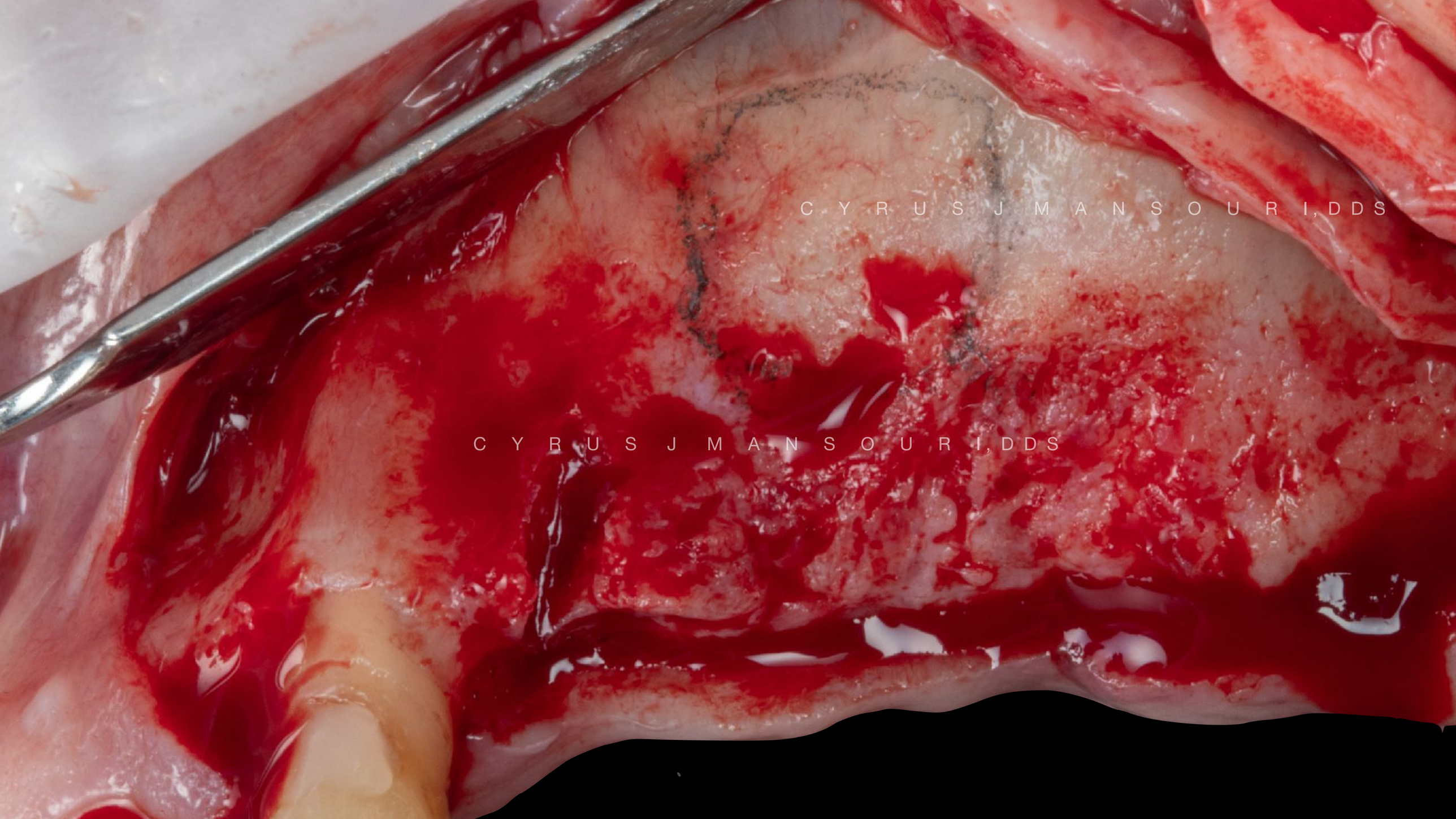


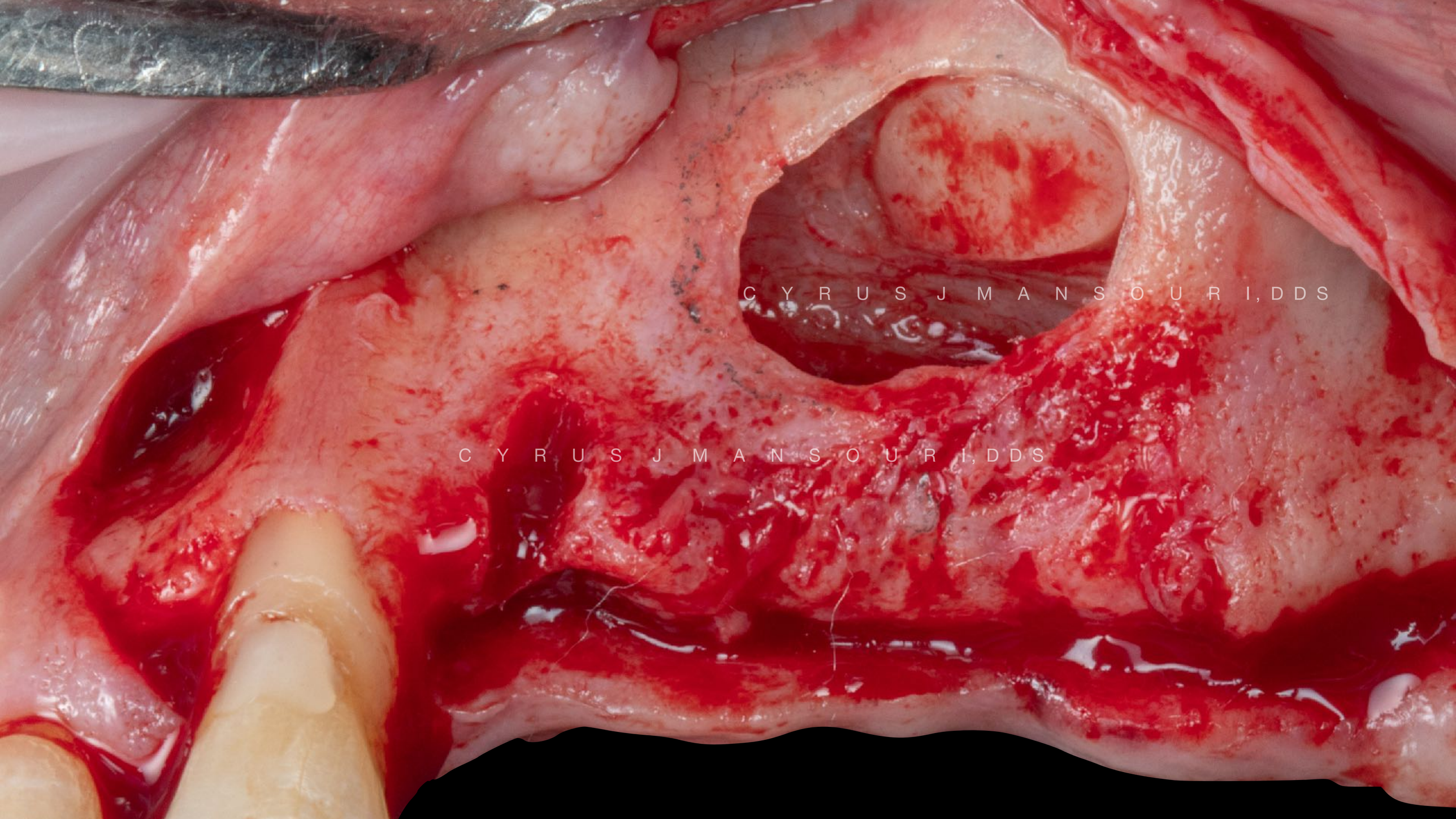




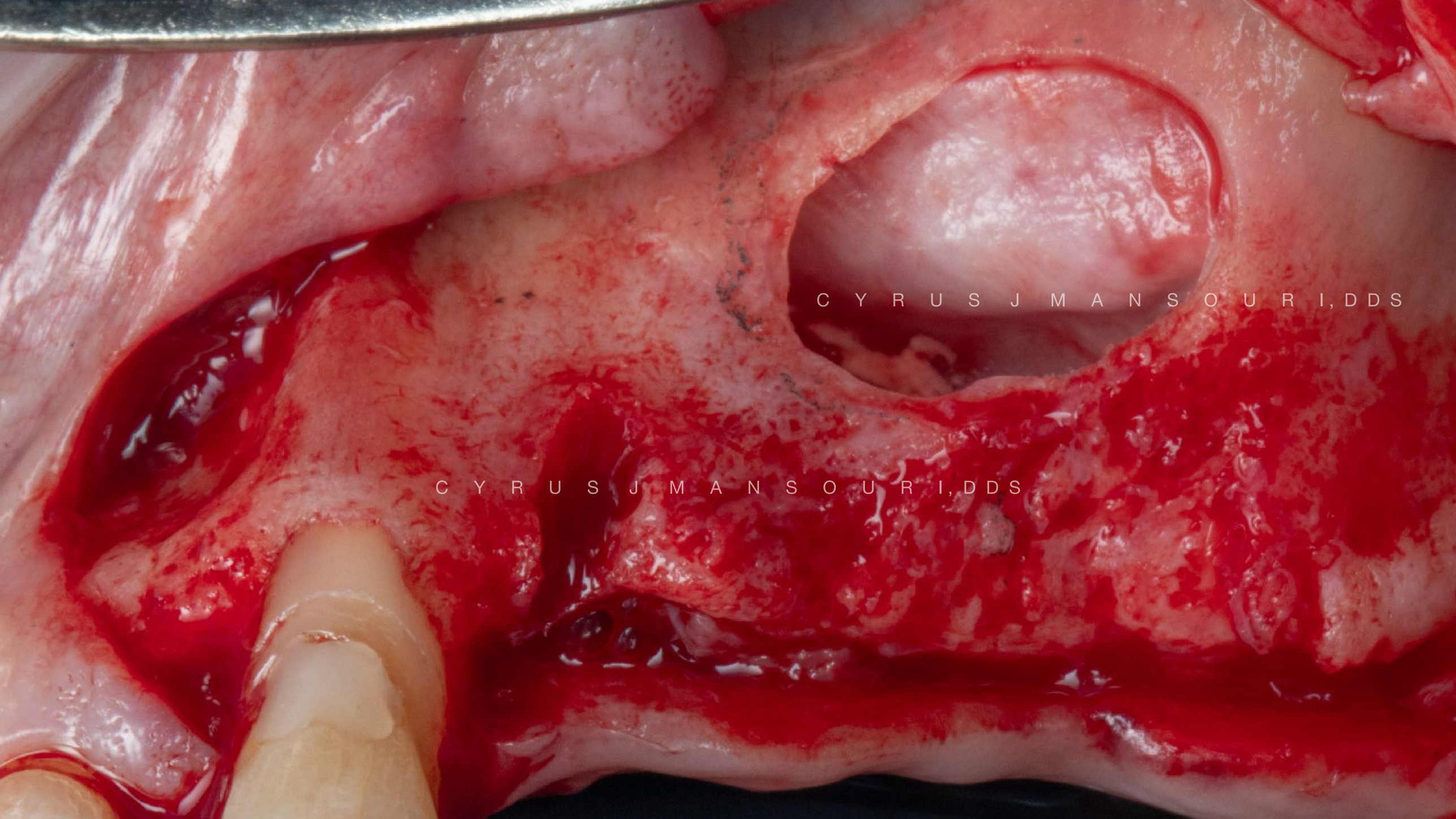
GRAFTLESS LATERAL SINUS AUGMENTATION

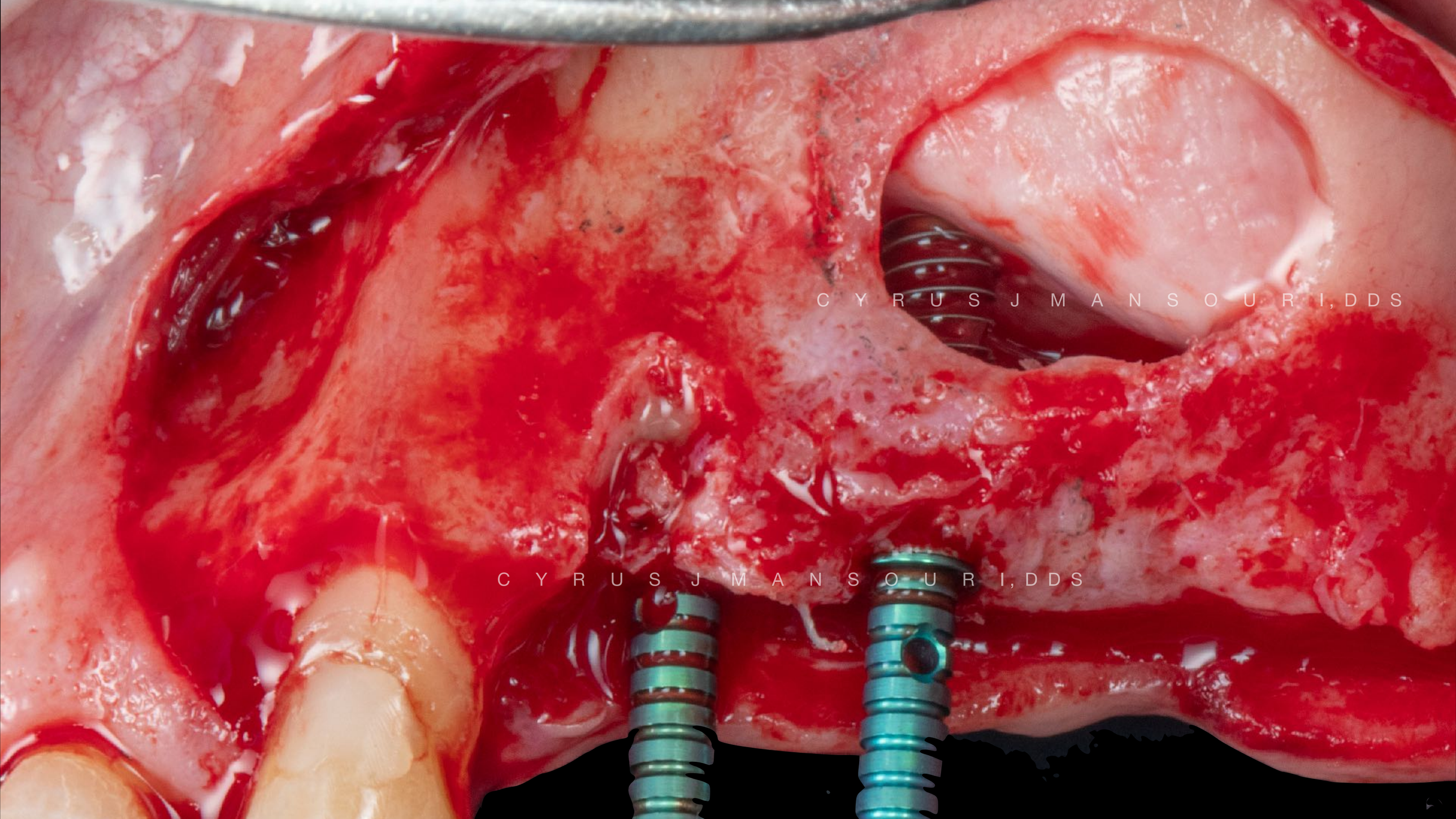

C Y R U S J M A N S O U R I, D D S

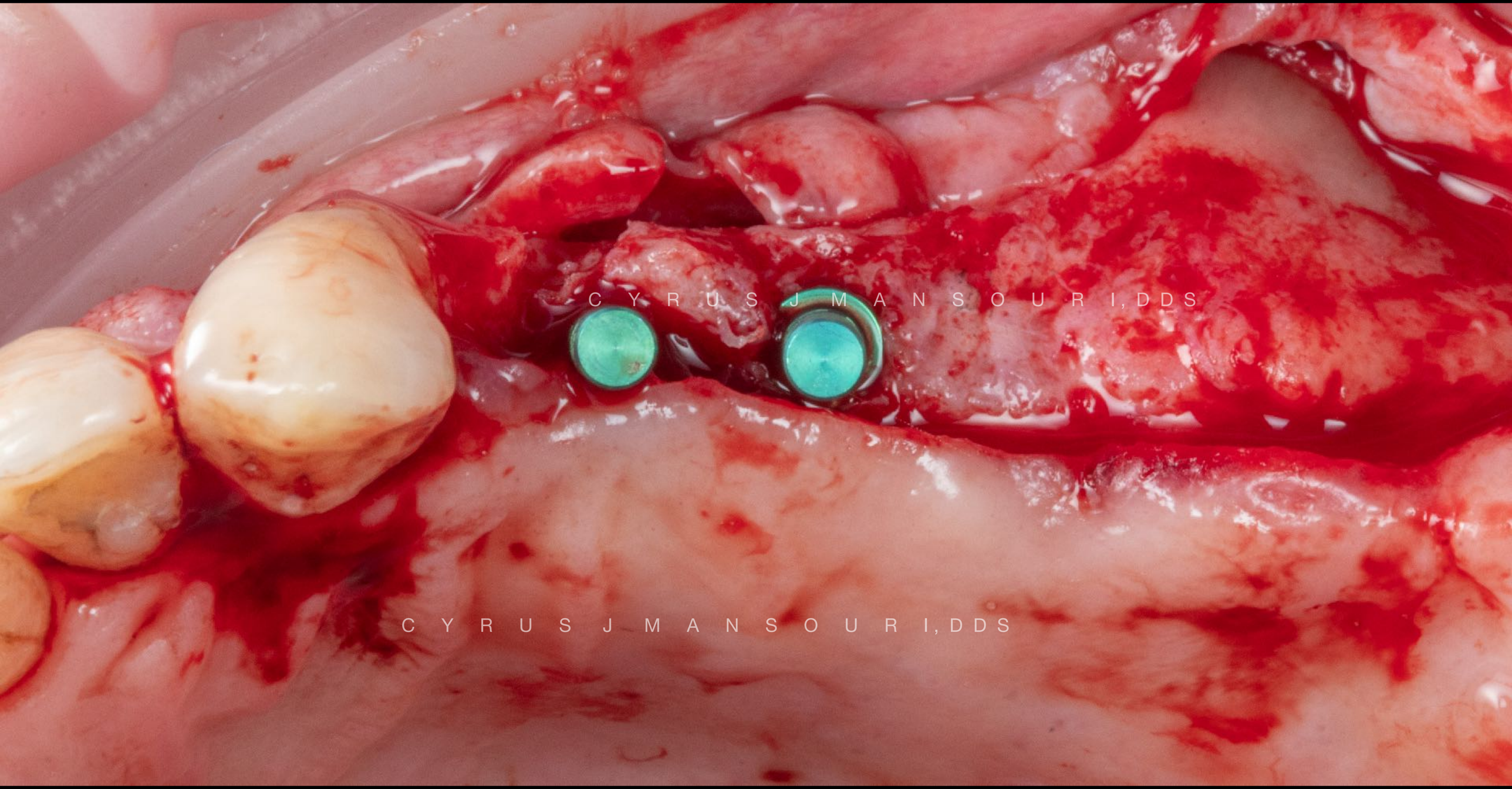

C Y R U S J M A N S O U R I, D D S
C Y R U S J M A N S O U R I, D D S

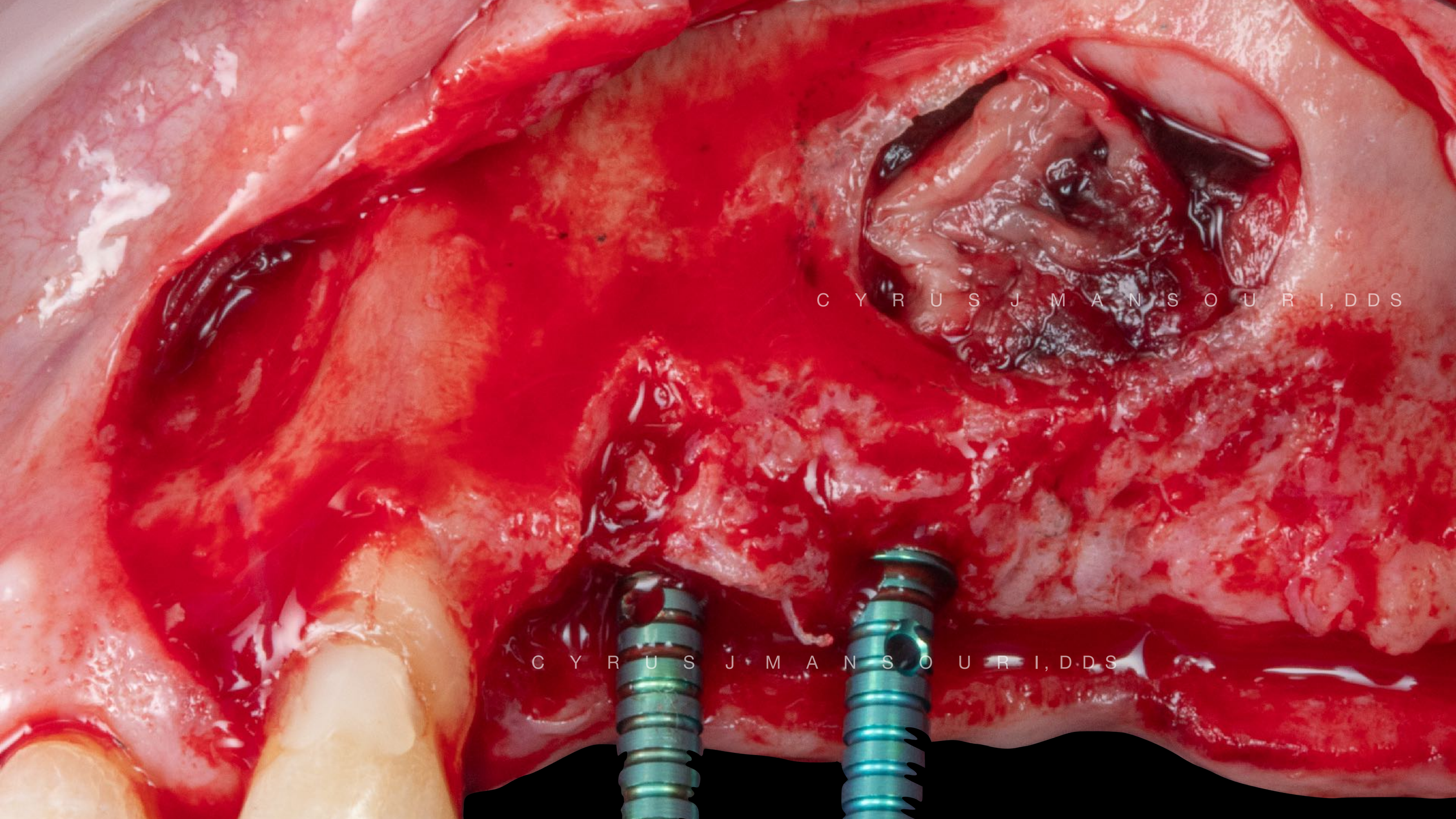


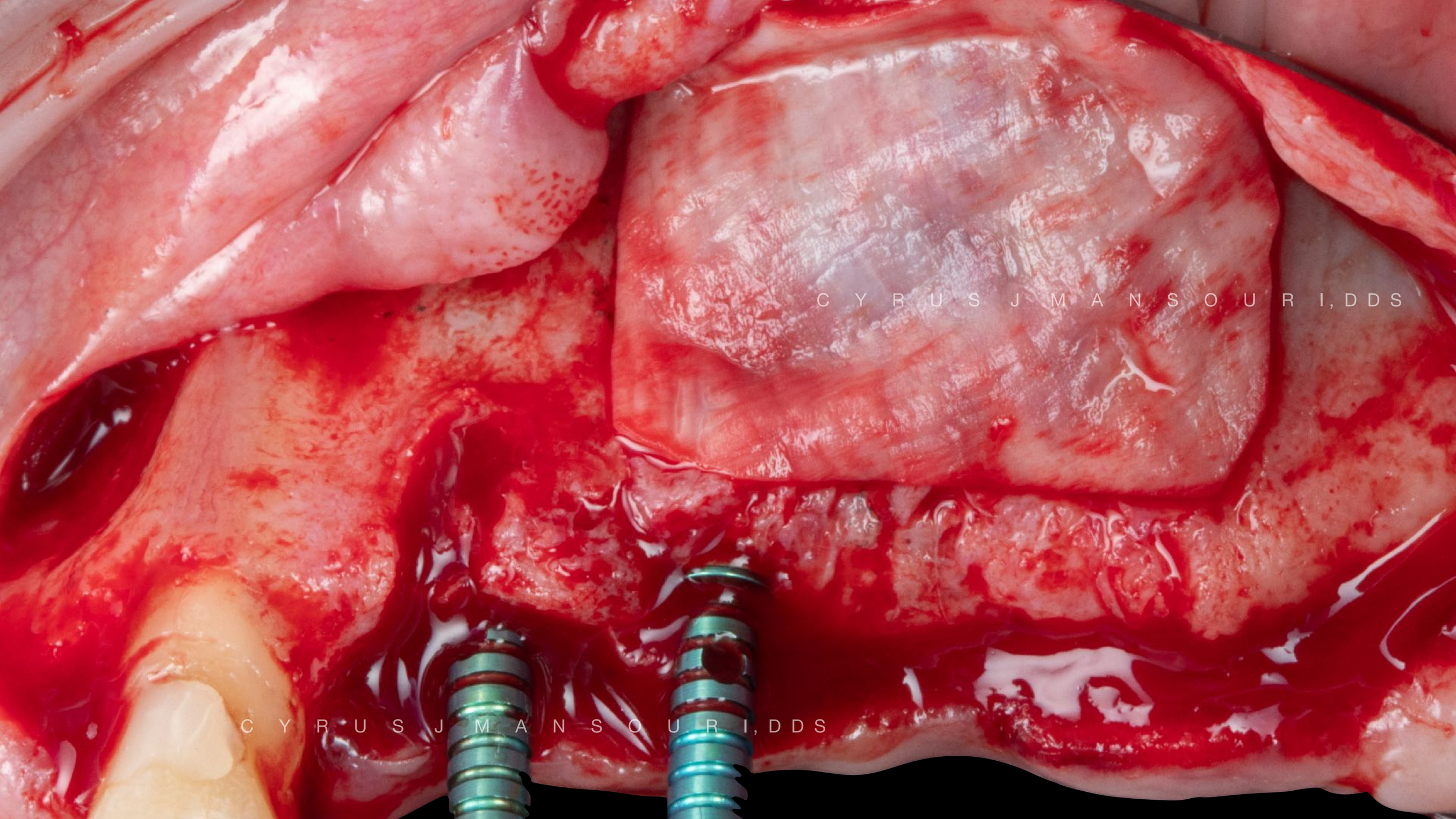
CYRUS J MANSOURI, DDS

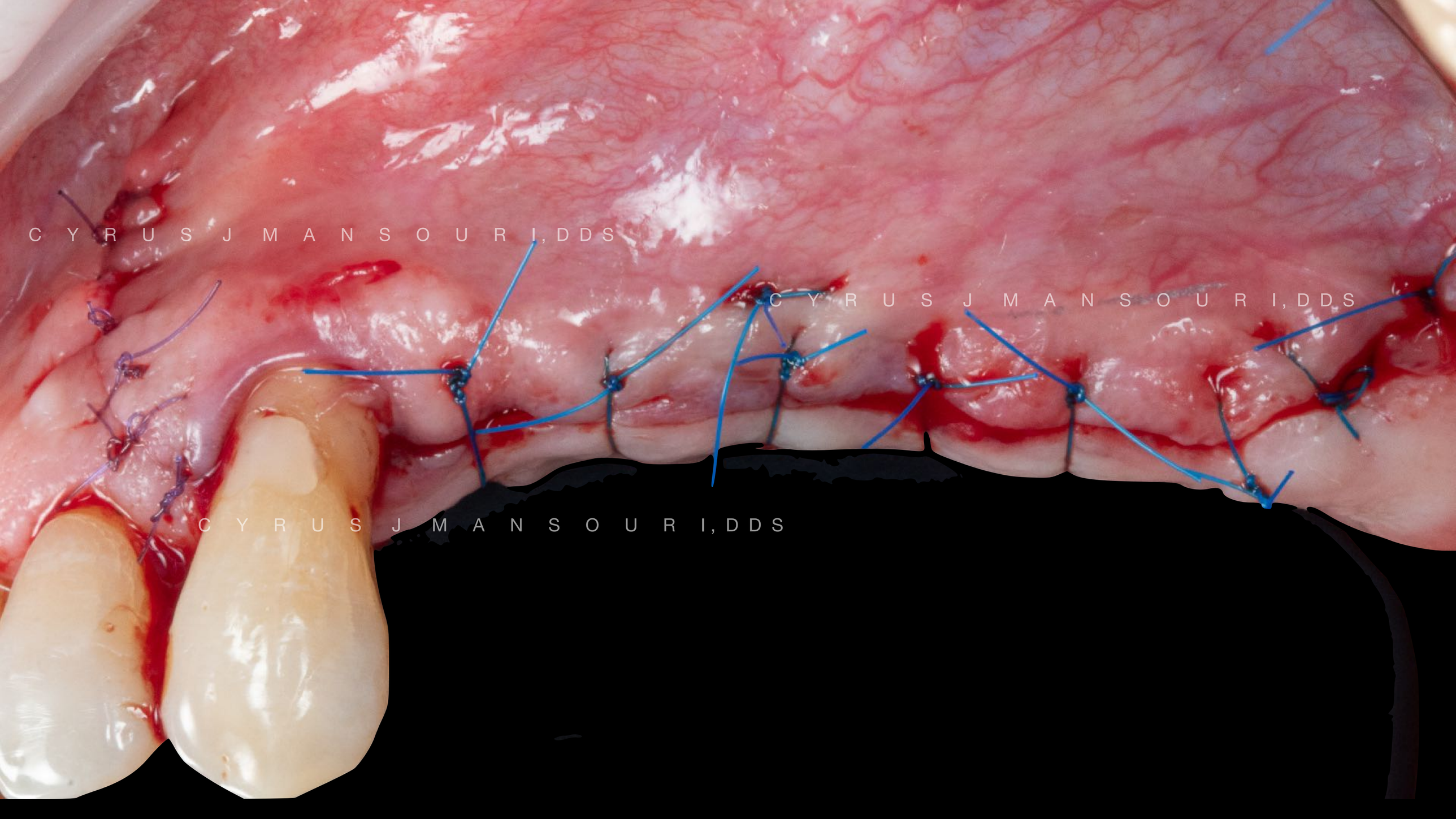

C Y R U S J M A N S O U R I, D D S
C Y R U S J M A N S O U R I, D D S

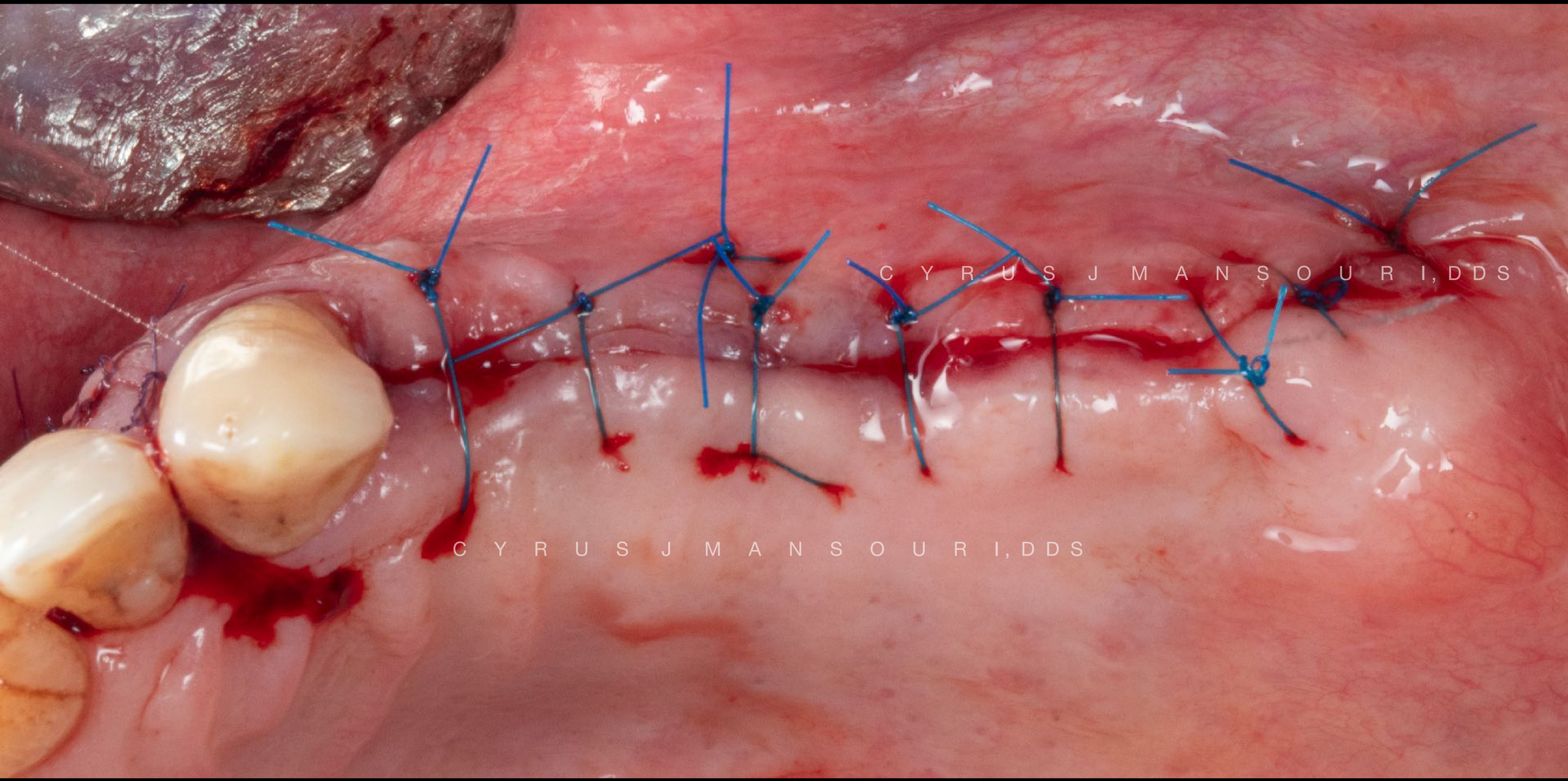

CYRUS J MANSOURI, DDS
CYRUS J MANSOURI, DDS


C Y R U S J M A N S O U R I, D D S
C Y R U S J M A N S O U R I, D D S

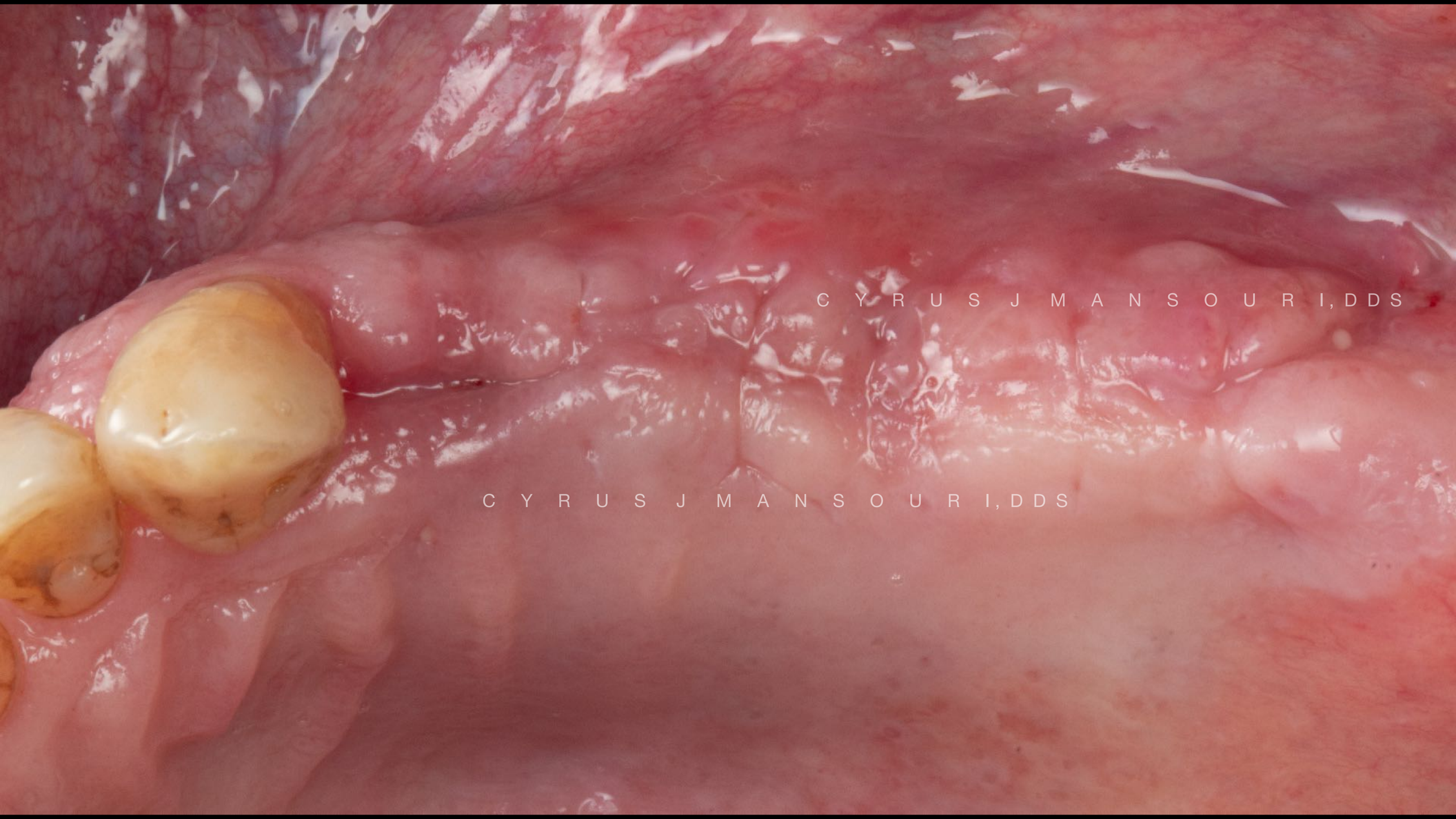

C Y R U S J M A N S O U R I, D D S
C Y R U S J M A N S O U R I, D D S


CYRUS J MANSOURI, DDS
CYRUS J MANSOURI, DDS

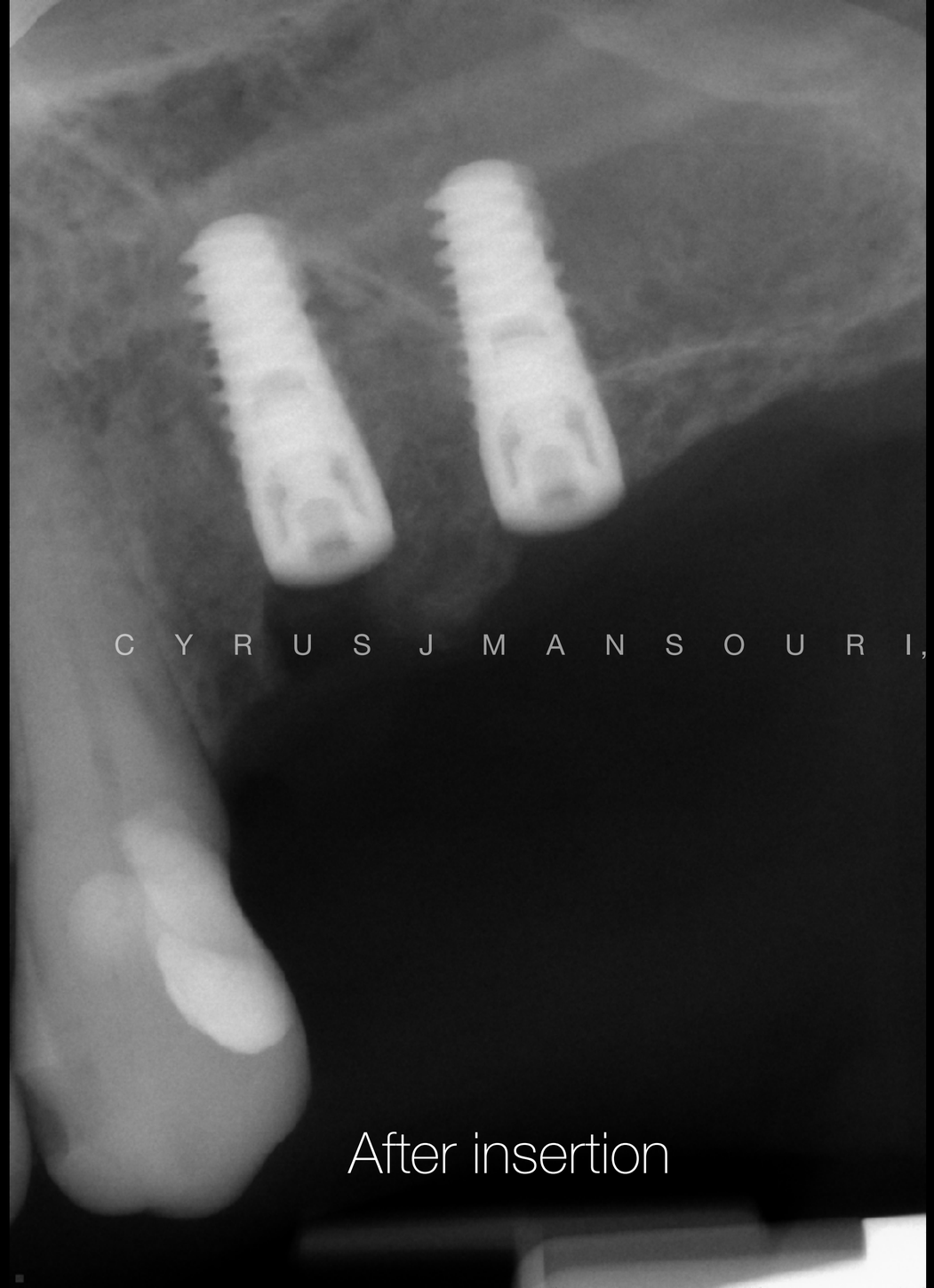

C Y R U S J M A N S O U R I, D D S
C Y R U S J M A N S O U R I, D D S
C Y R U S J M A N S O U R I, D D S


C Y R U S J M A N S O U R I, D D S
C Y R U S J M A N S O U R I, D D S


C Y R U S J M A N S O U R I, D D S
C Y R U S J M A N S O U R I, D D S

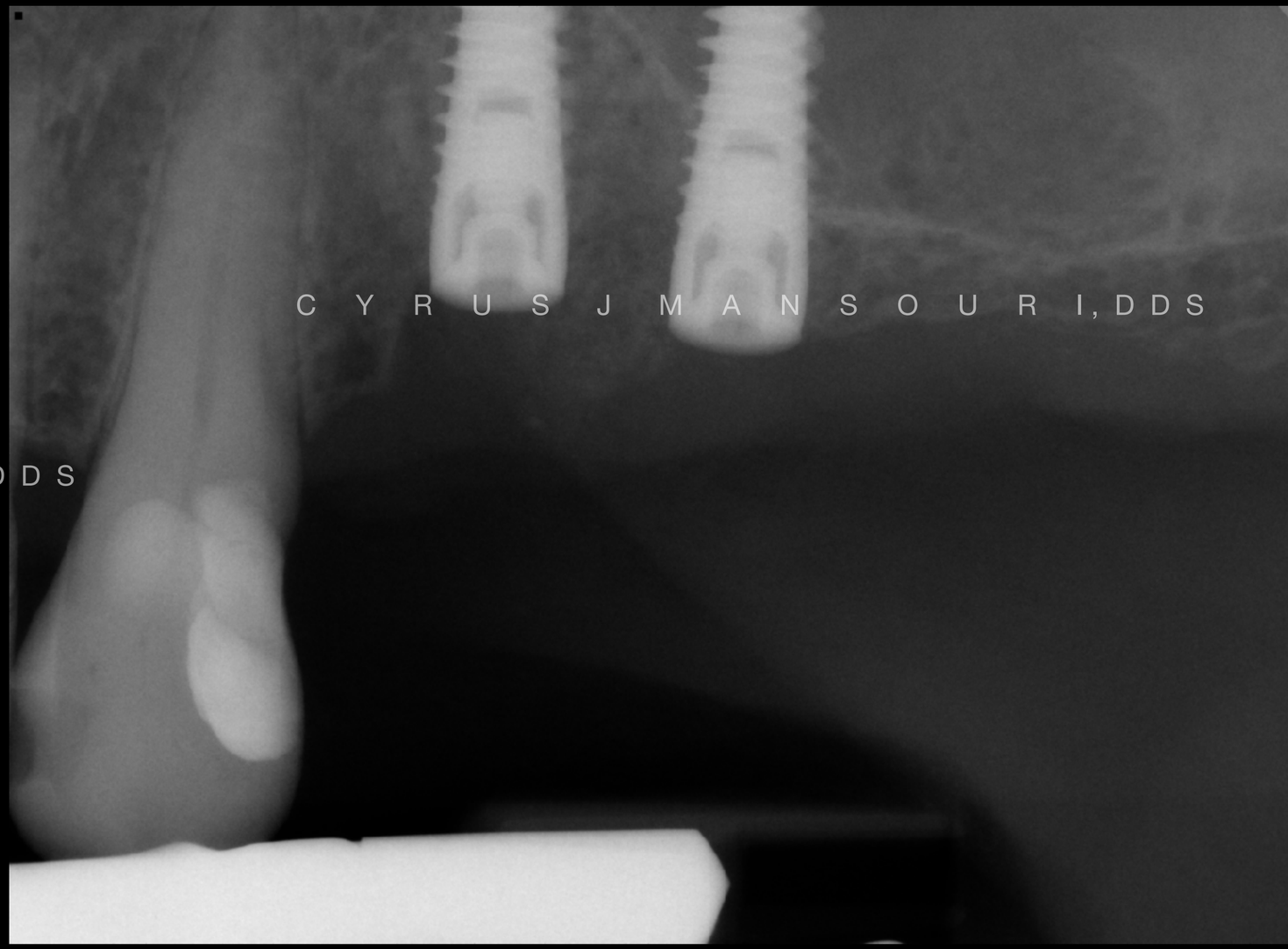


C Y R U S J M A N S O U R I, D D S

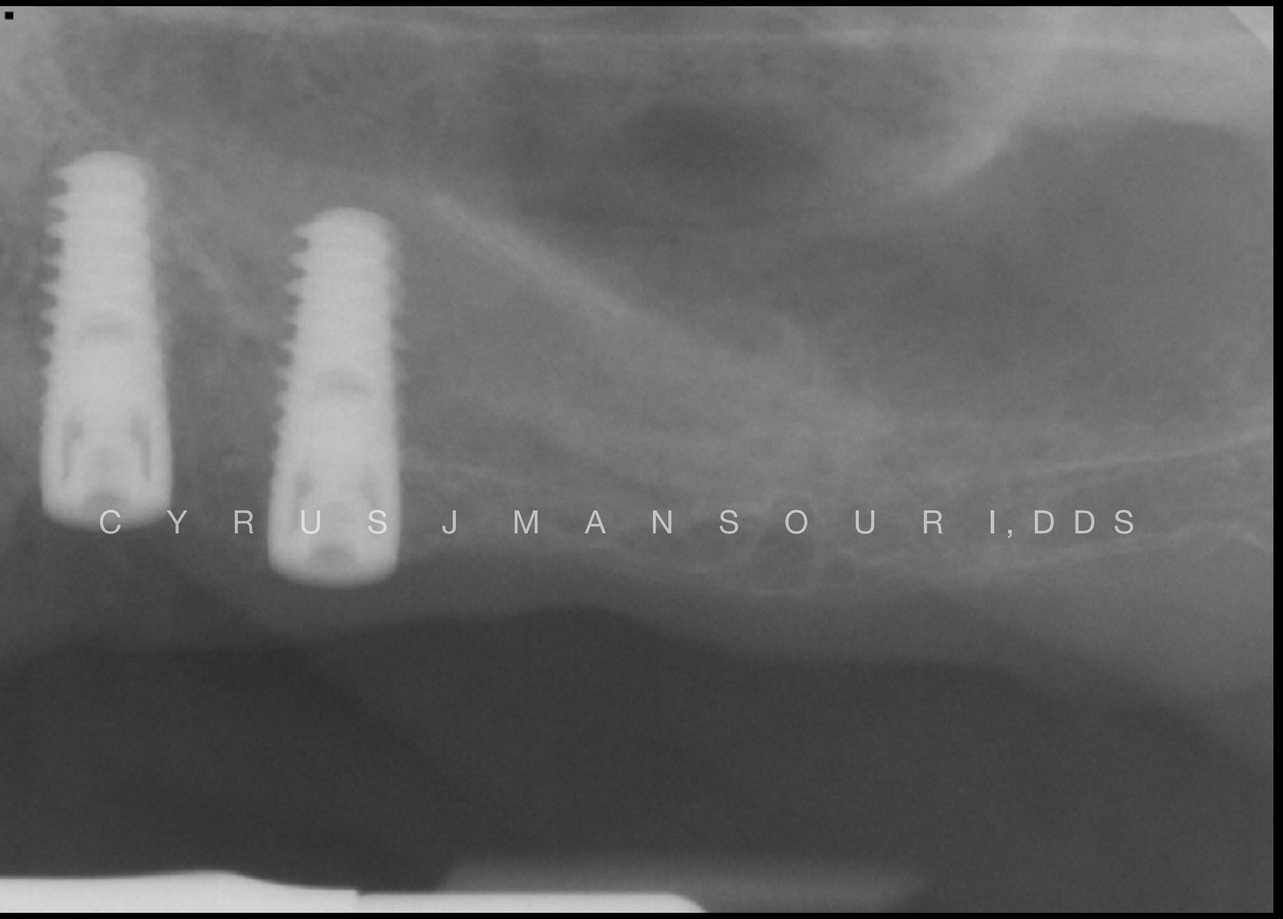


After insertion

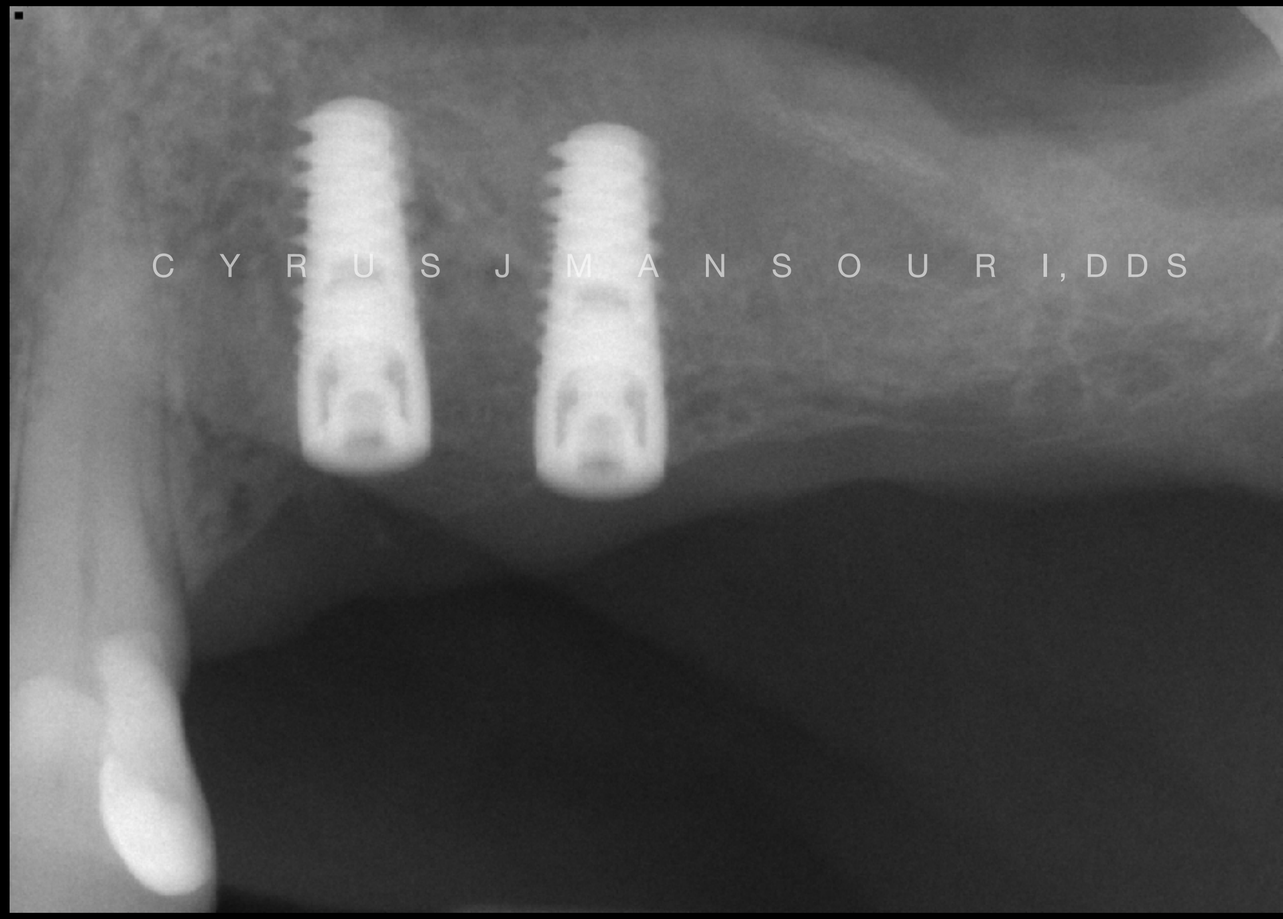
2-weeks

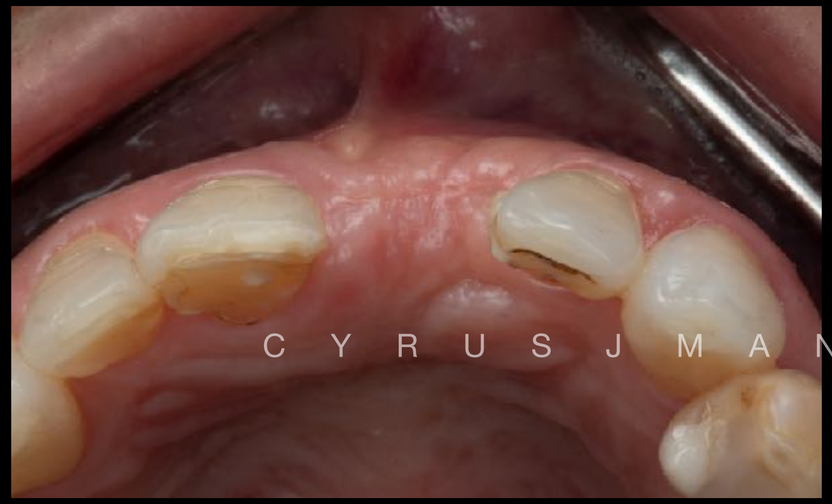


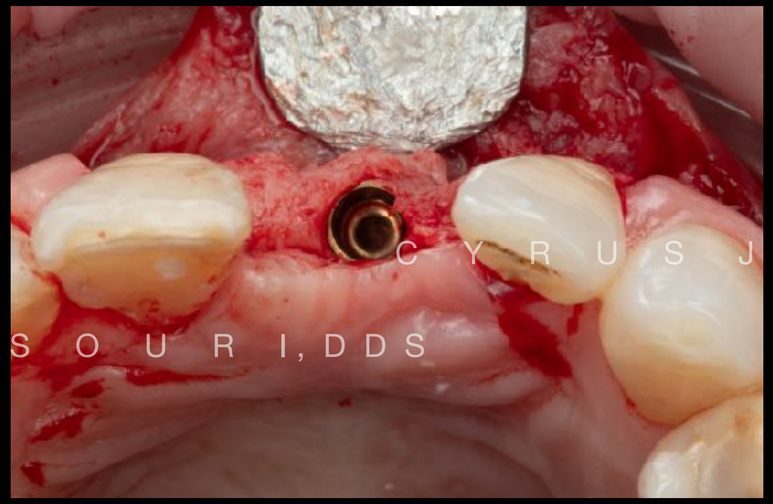
4-months

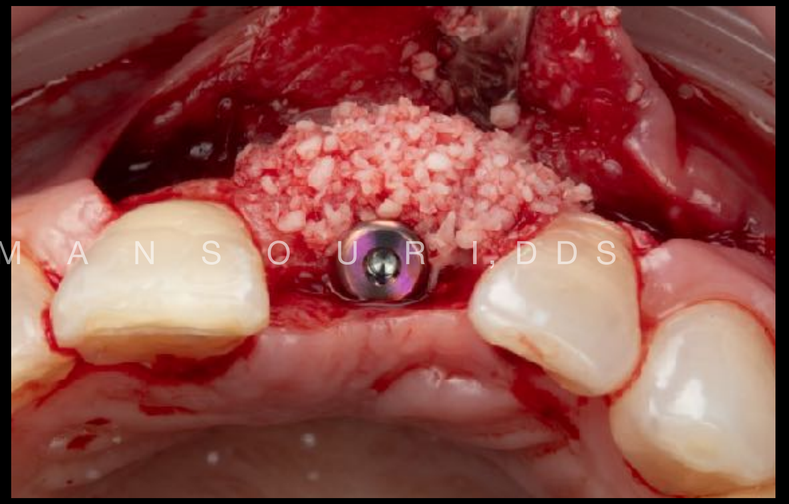


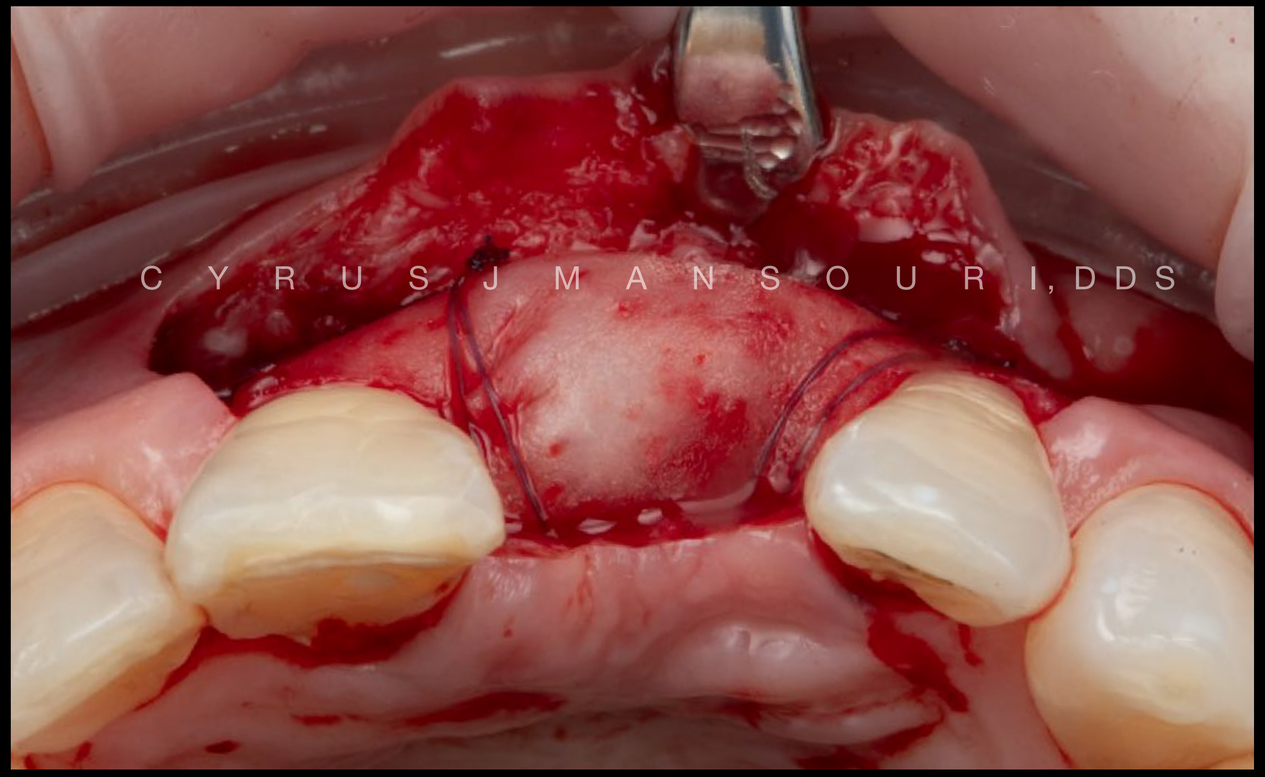
6-months

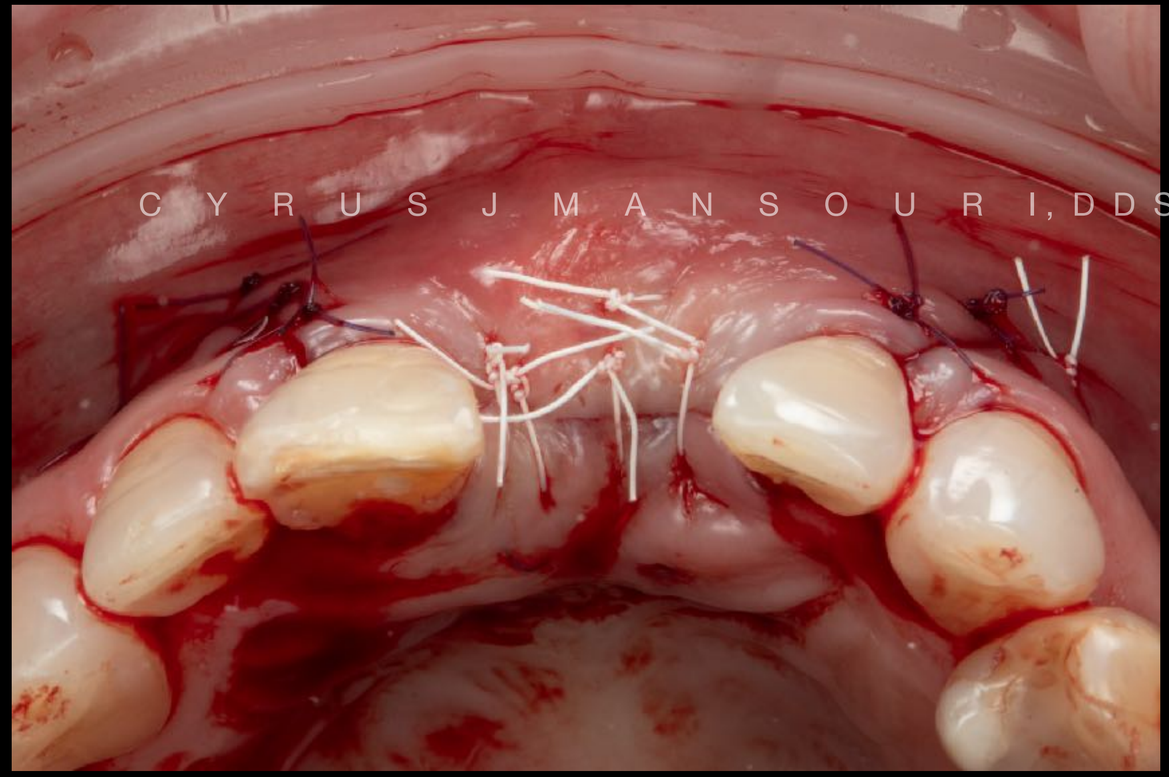












BONE GRAFTING AT TIME OF IMPLANT PLACEMENT

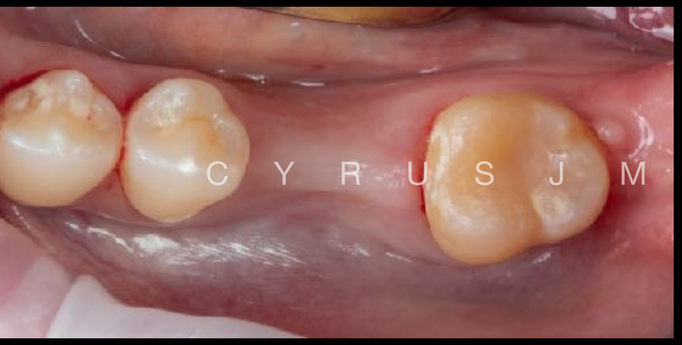
MANAGING TISSUE DEFICIENCY

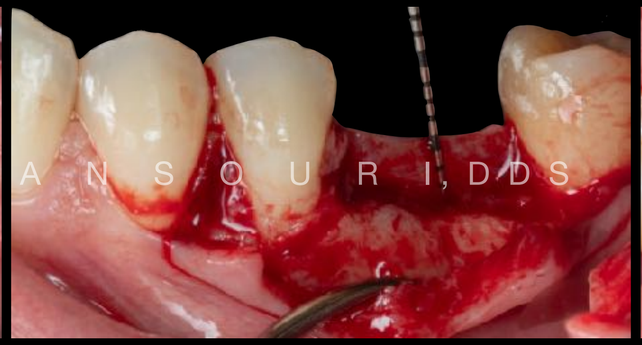


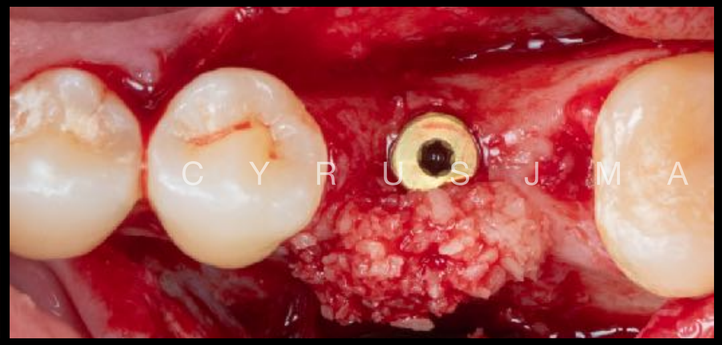


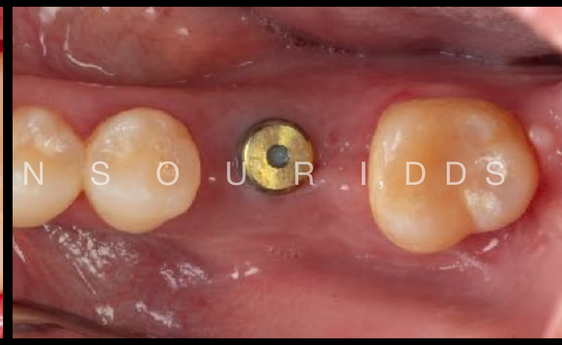






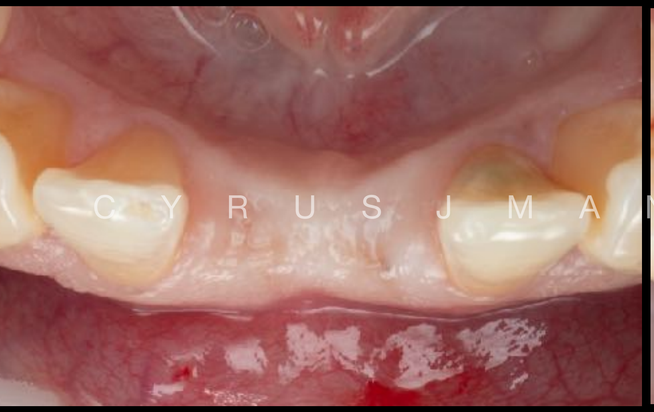




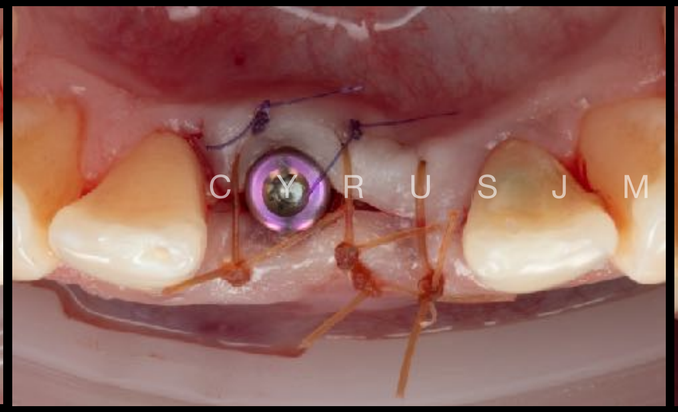


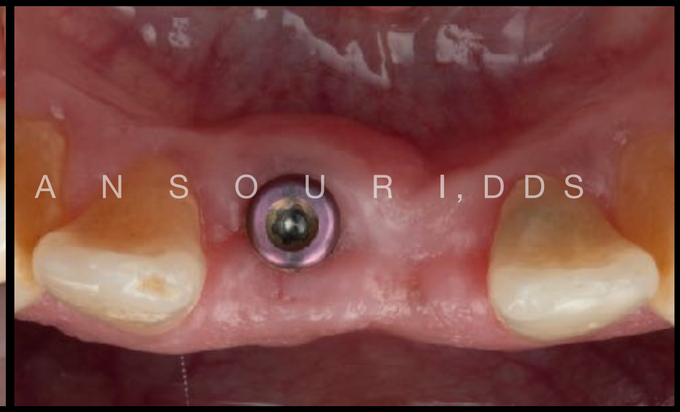
BONE GRAFTING AT TIME OF IMPLANT PLACEMENT

MANAGING TISSUE DEFICIENCY

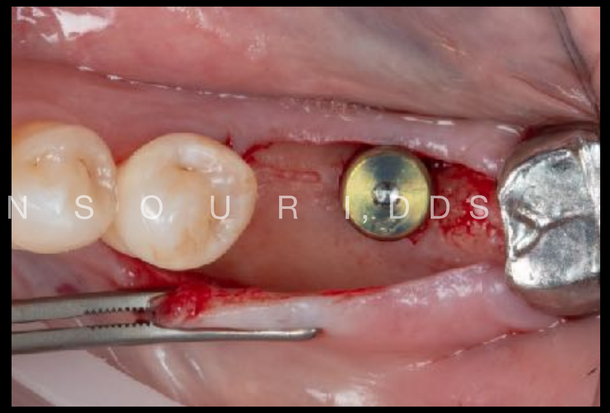








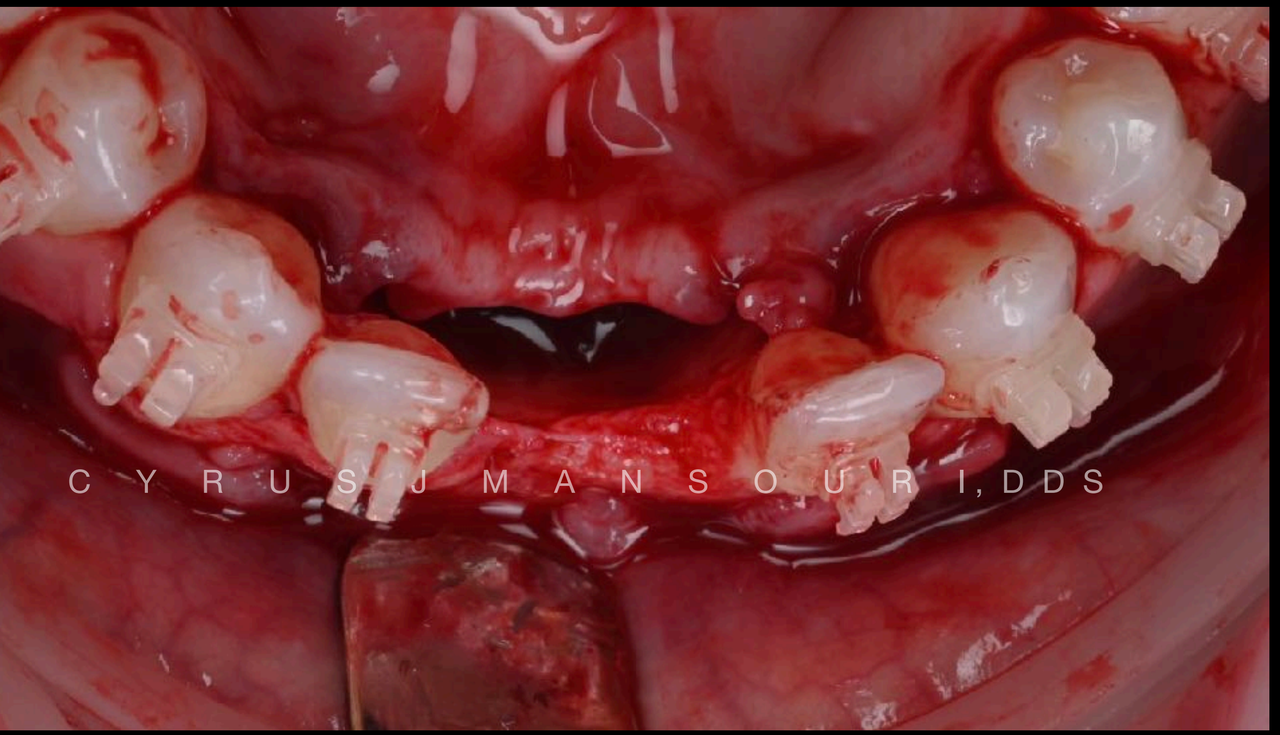


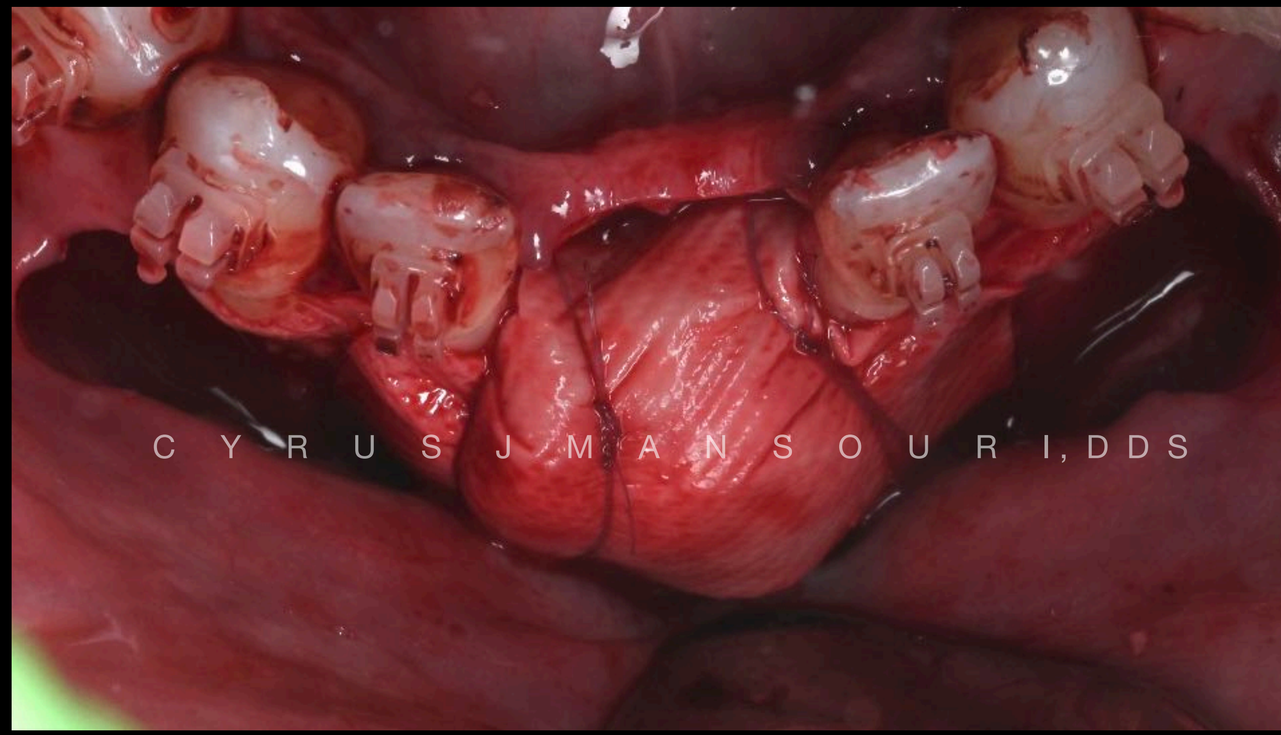






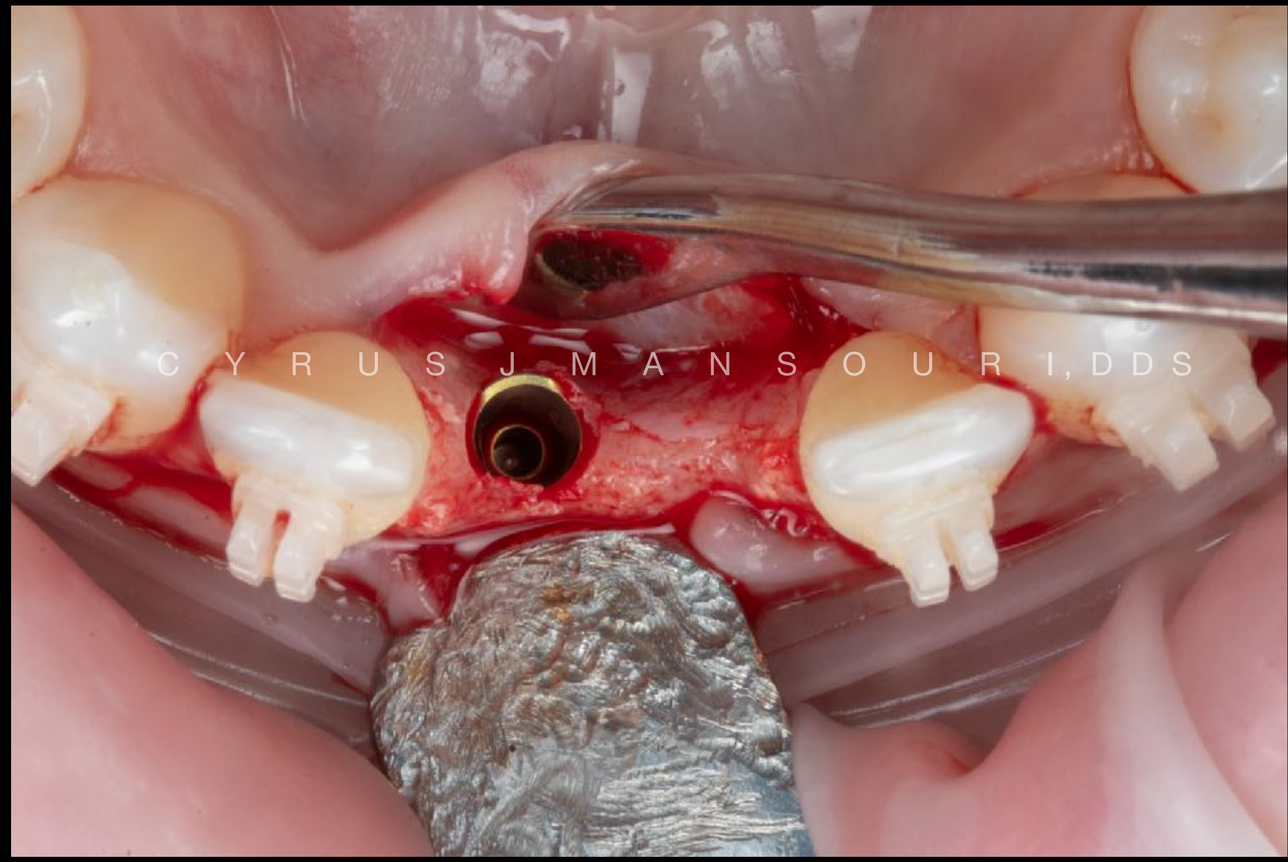
CONNECTIVE TISSUE GRAFT AT TIME OF IMPLANT PLACEMENT



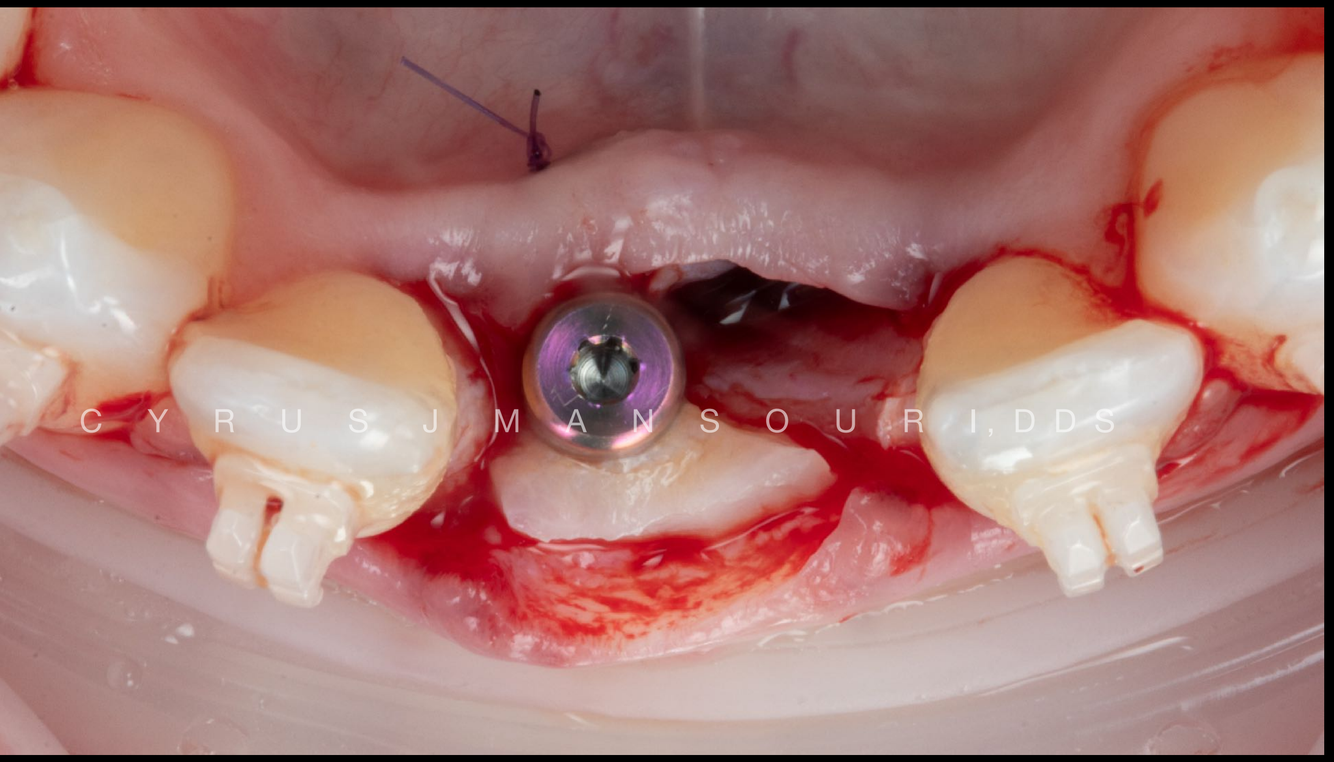


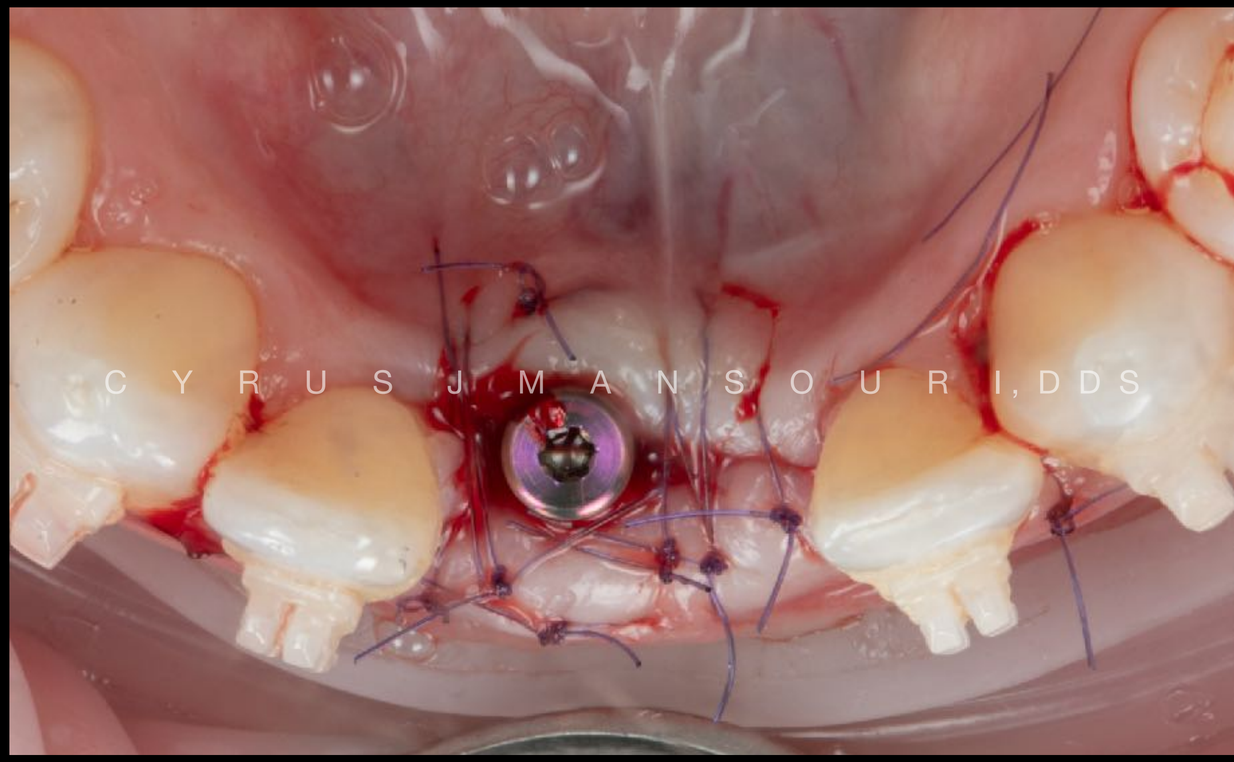
CONNECTIVE TISSUE GRAFT AT TIME OF IMPLANT PLACEMENT



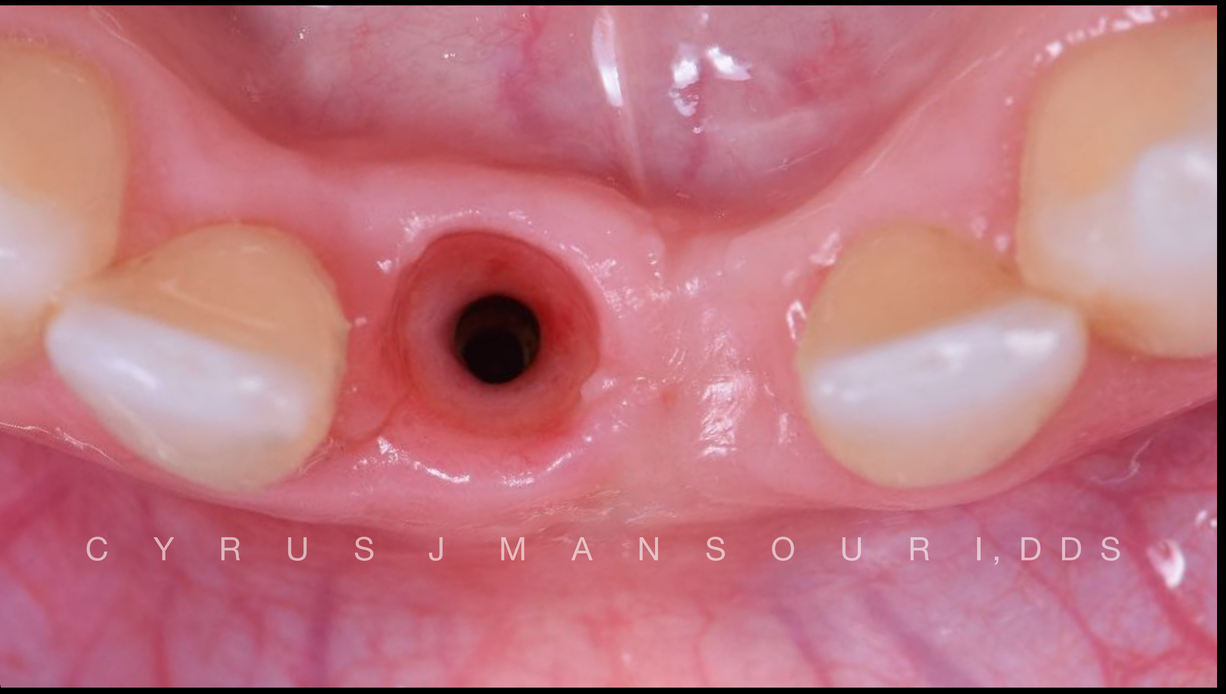


CONNECTIVE TISSUE GRAFT AT TIME OF IMPLANT PLACEMENT





CONNECTIVE TISSUE GRAFT AT TIME OF IMPLANT PLACEMENT

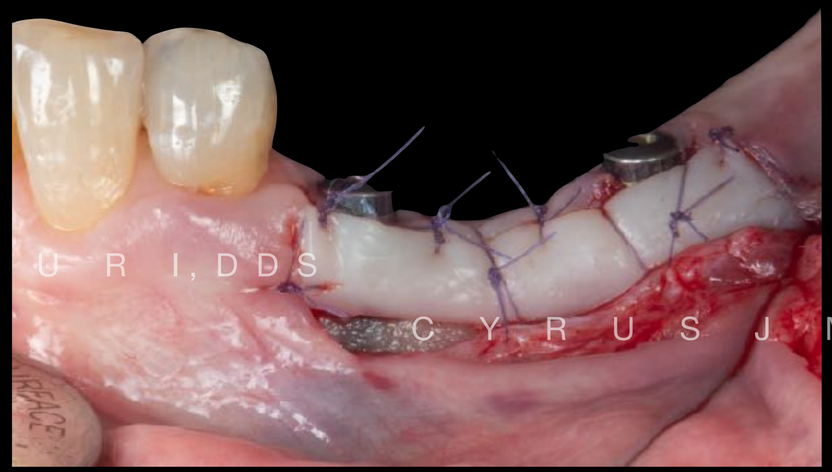




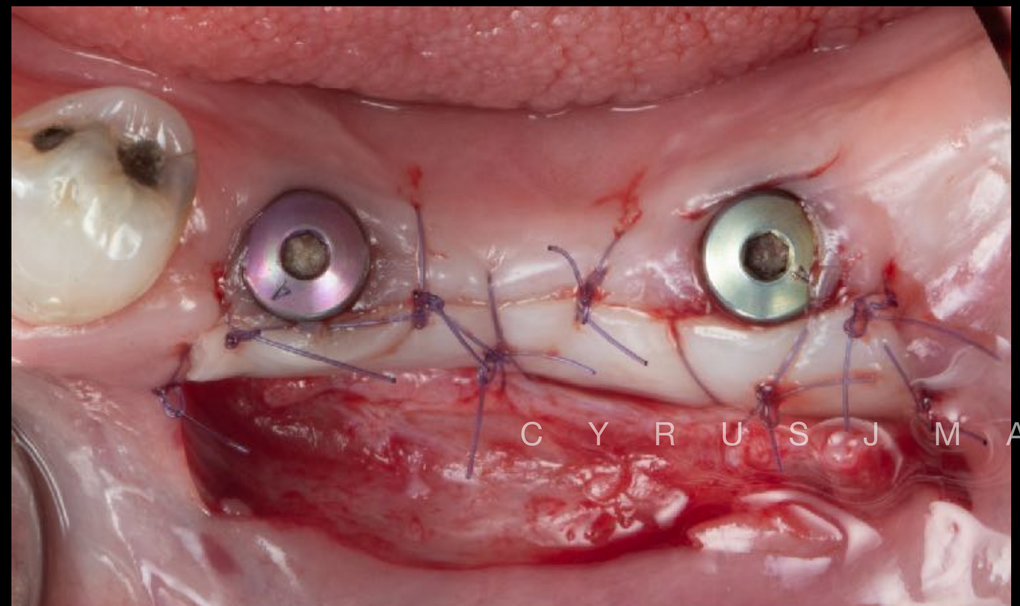
CONNECTIVE TISSUE GRAFT AT TIME OF IMPLANT PLACEMENT

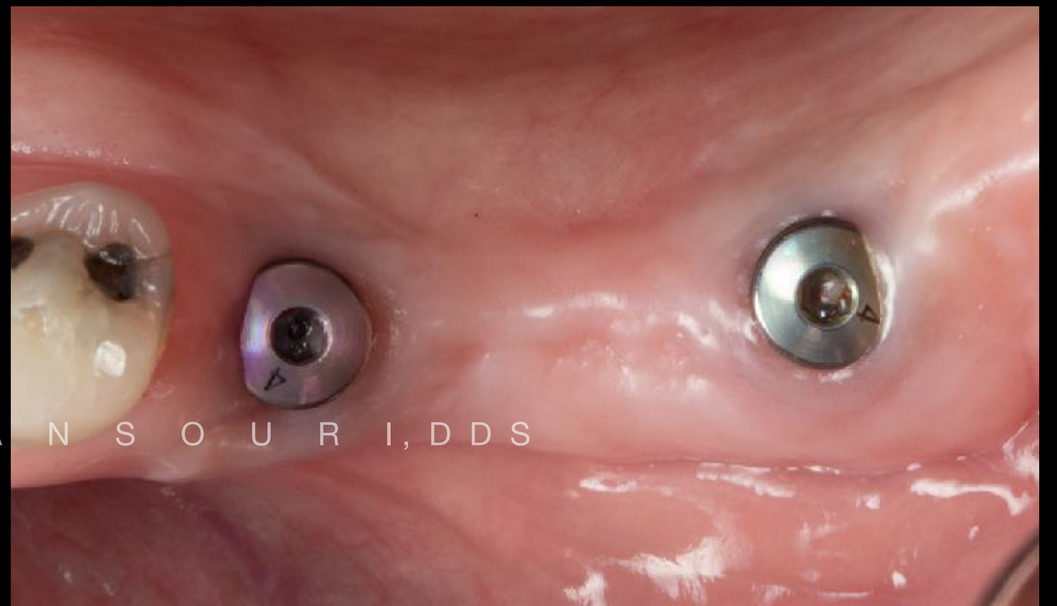
MANAGING KMW AND VESTIBULAR DEPTH





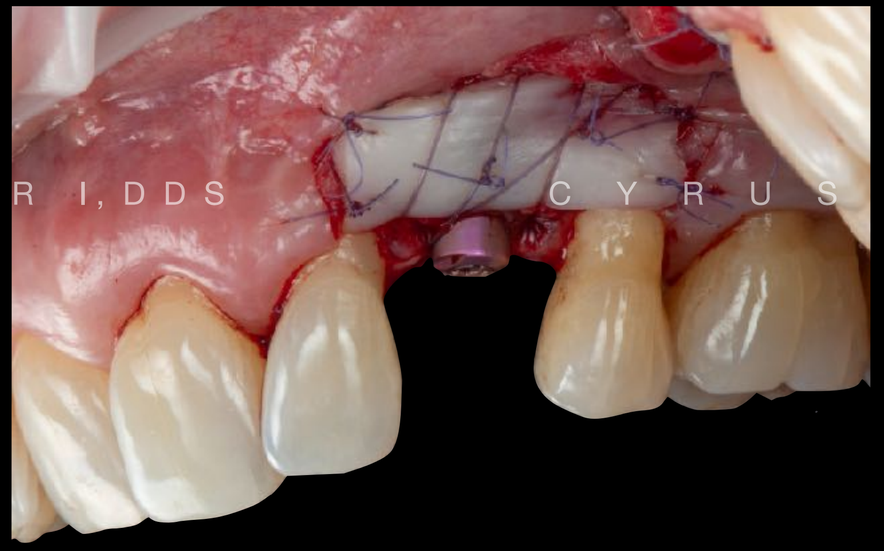






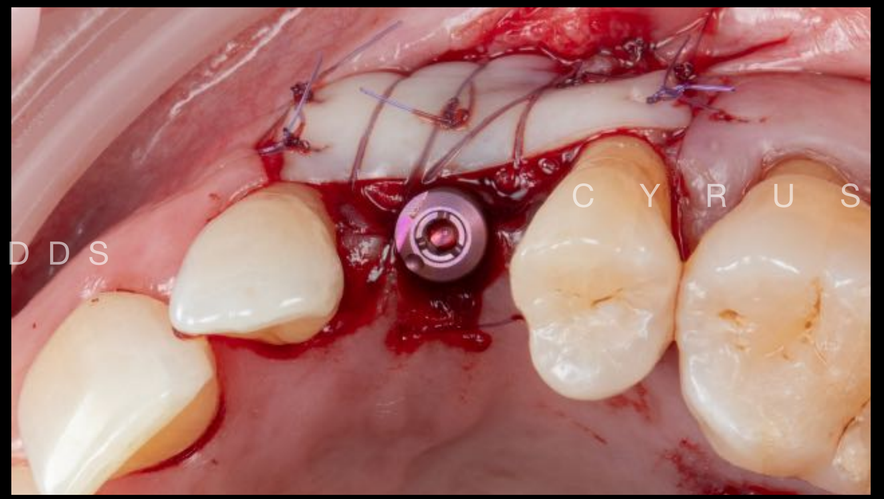
MANAGING KMW AND VESTIBULAR DEPTH

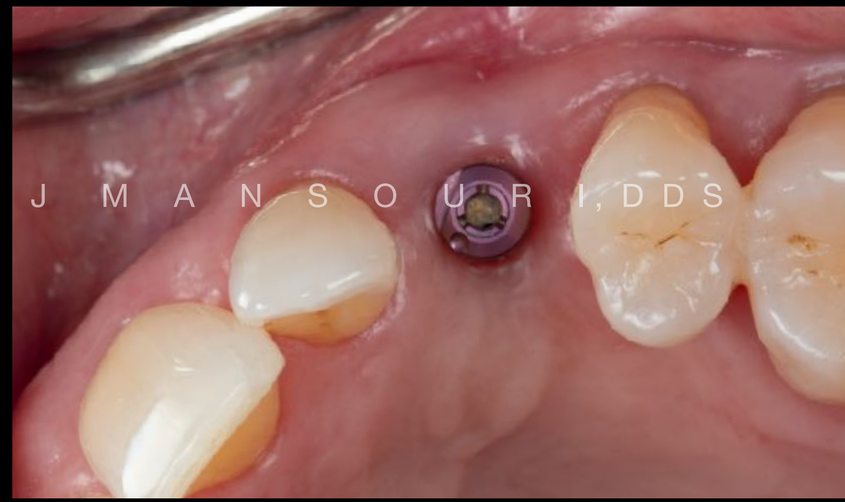






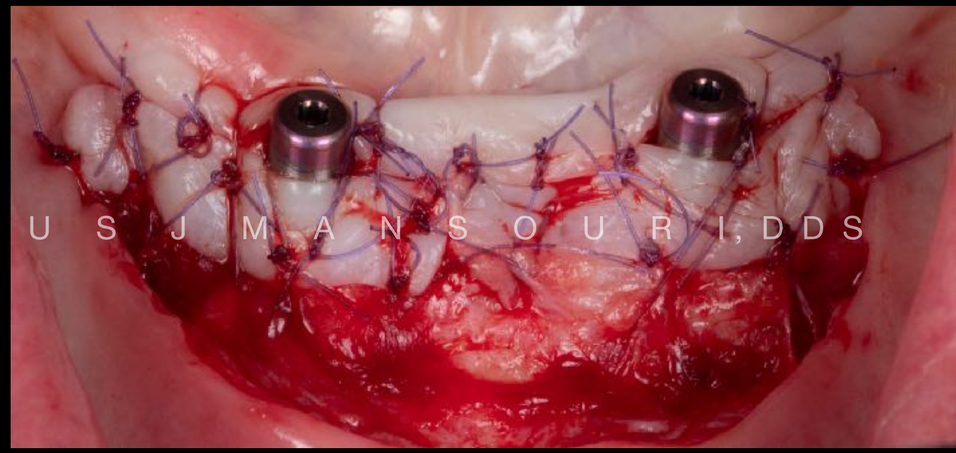






MANY APPROACHES TO MANAGE KMW AND VESTIBULAR DEPTH







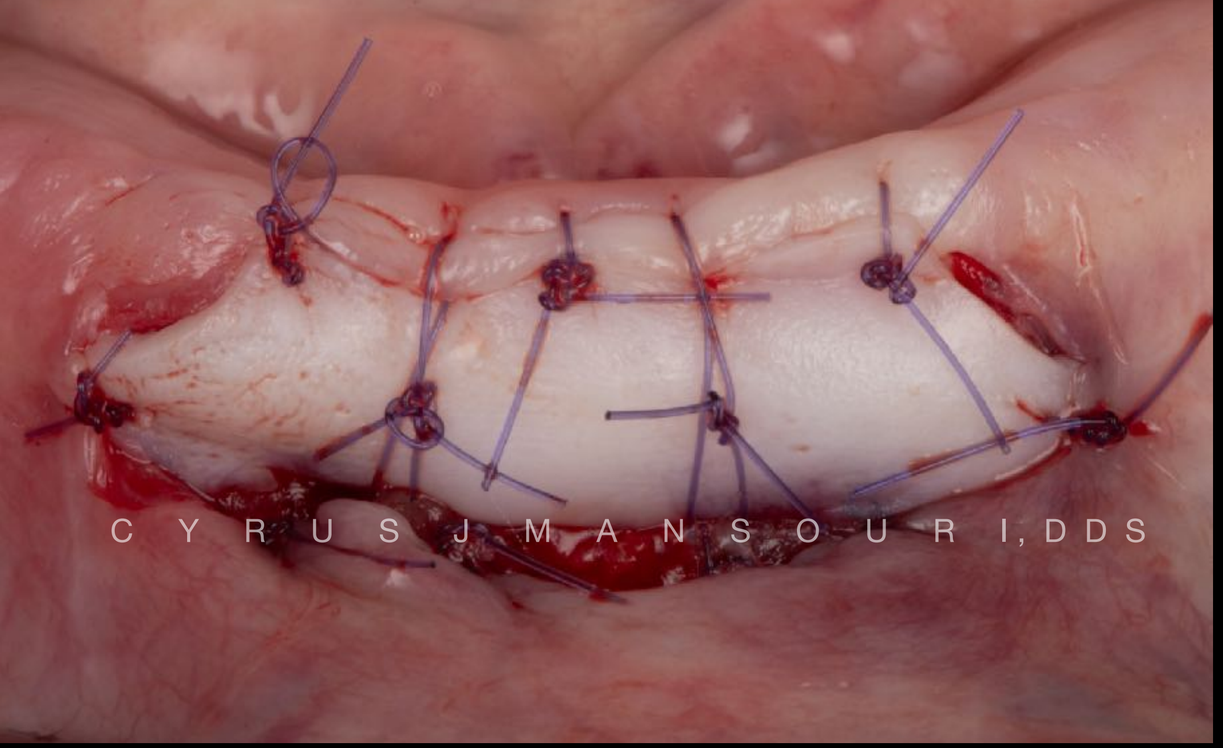
MANAGING VESTIBULAR DEPTH

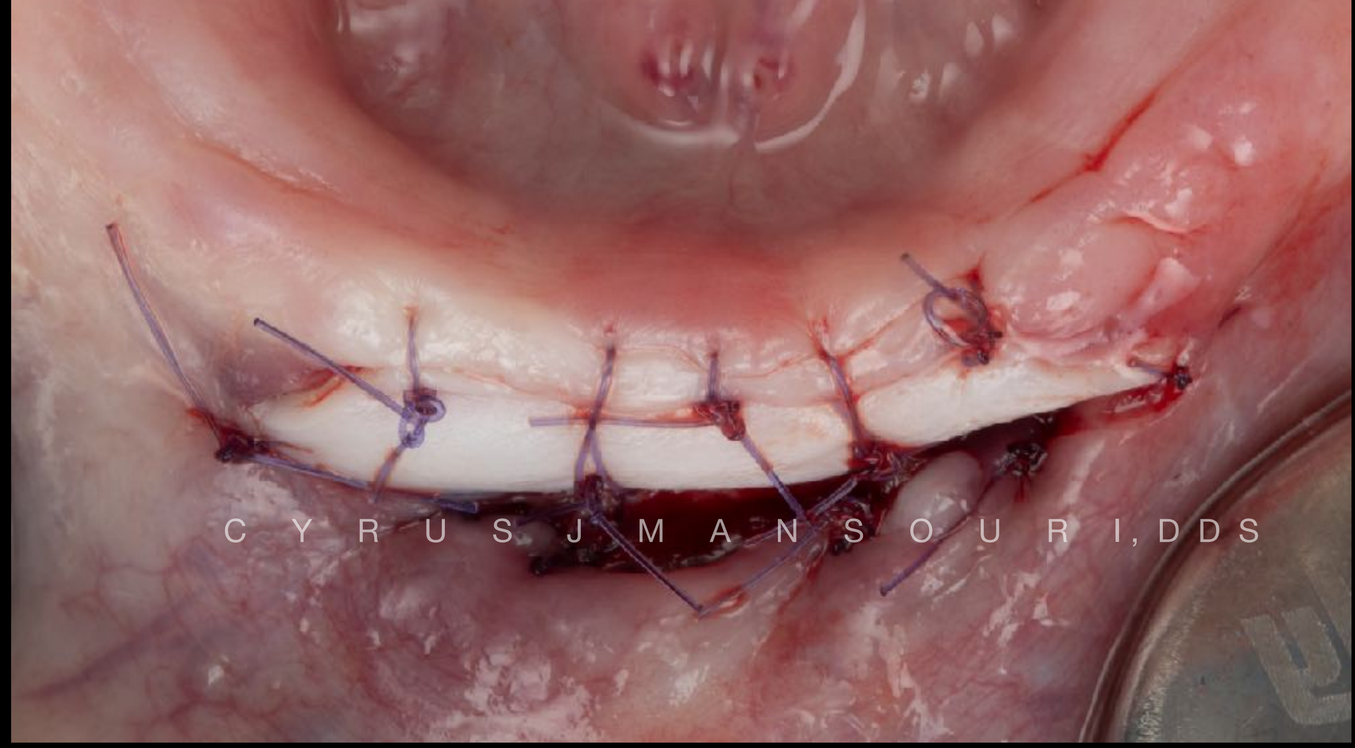




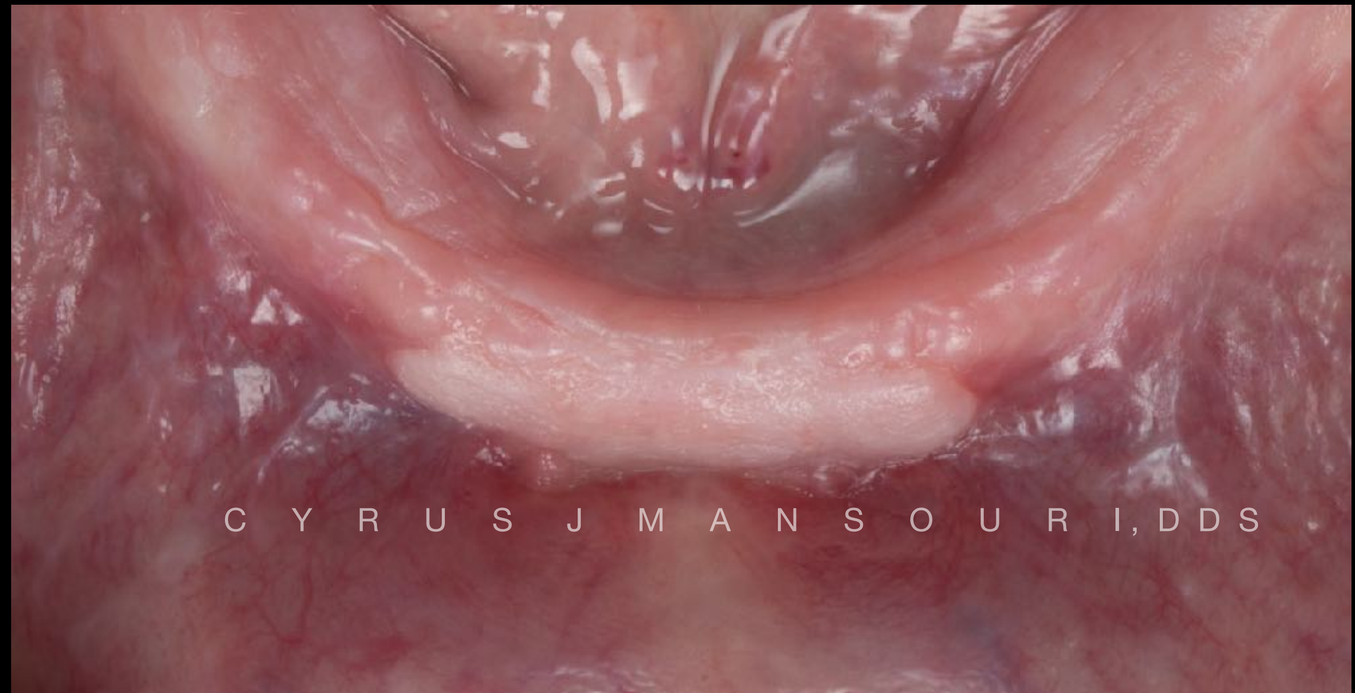





C Y R U S J M A N S O U R I, D D S

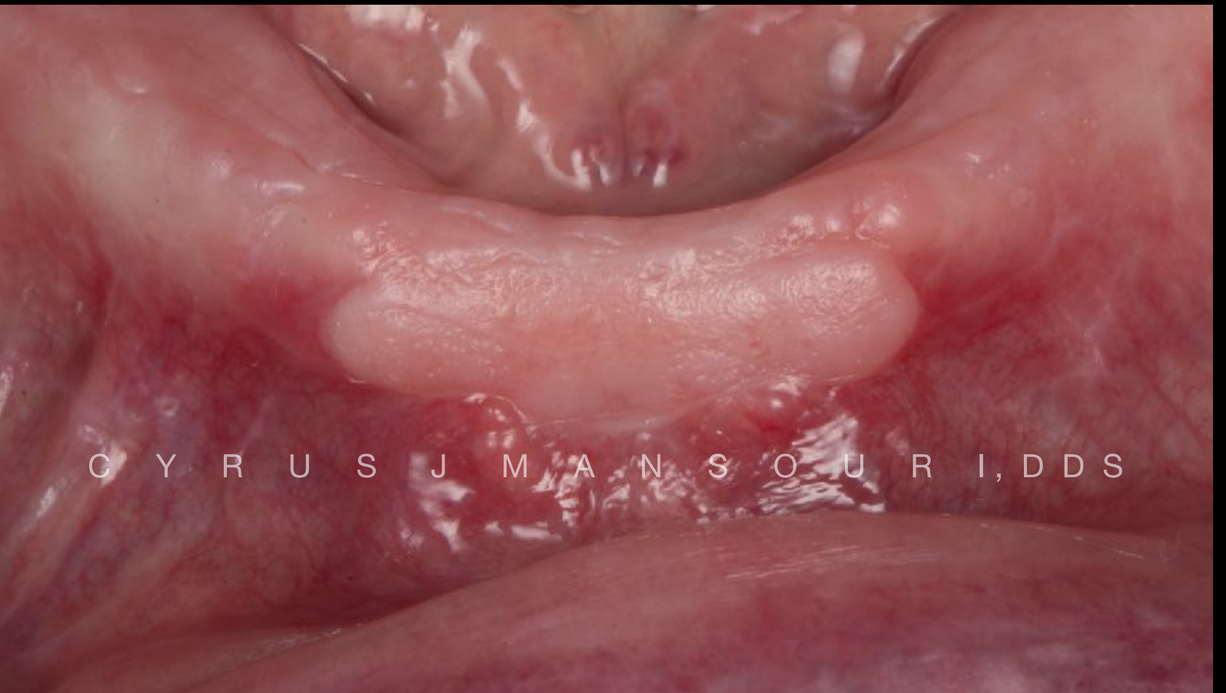

C Y R U S J M A N S O U R I, D D S


C Y R U S J M A N S O U R I, D D S


C Y R U S J M A N S O U R I, D D S


C Y R U S J M A N S O U R I, D D S

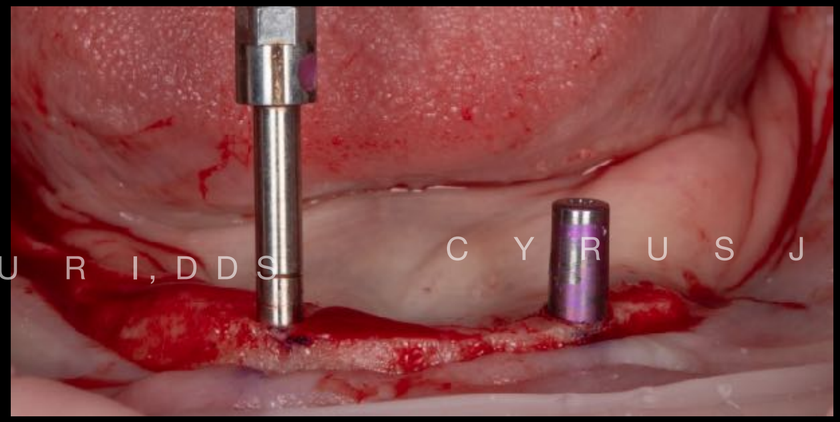

C Y R U S J M A N S O U R I, D D S


C Y R U S J M A N S O U R I, D D S

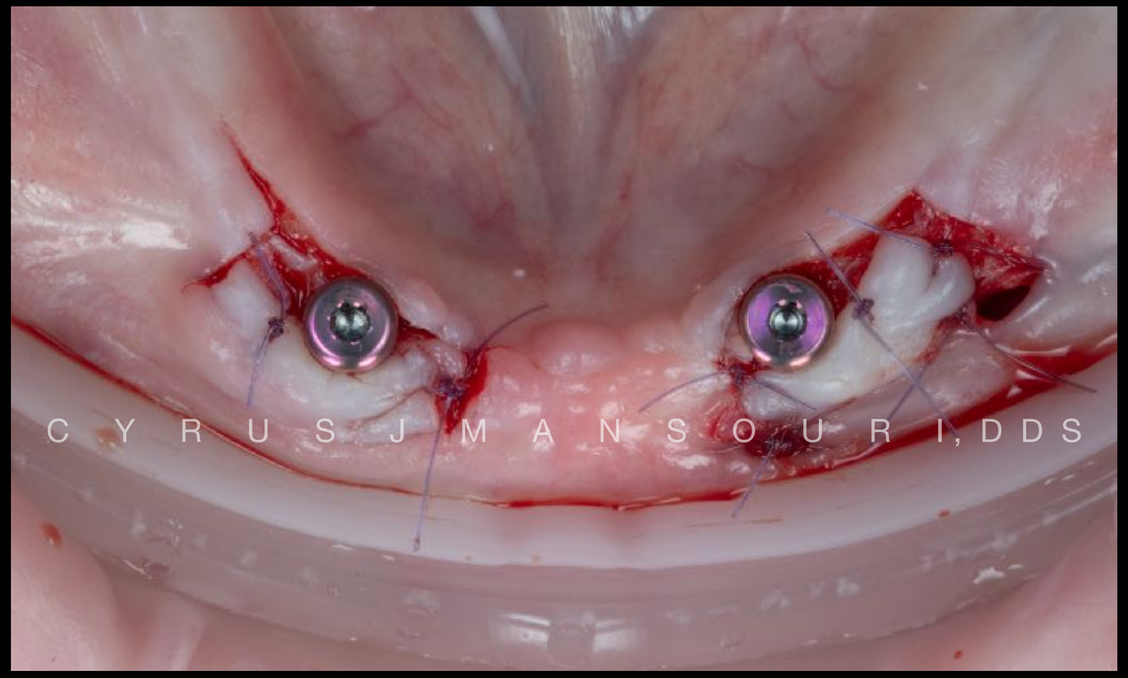

C Y R U S J M A N S O U R I, D D S

APICALLY POSITIONED FLAP



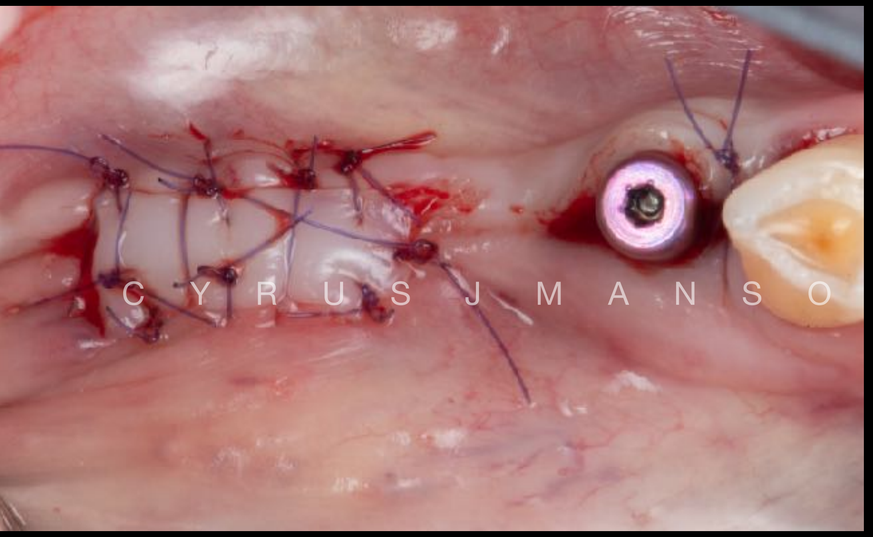


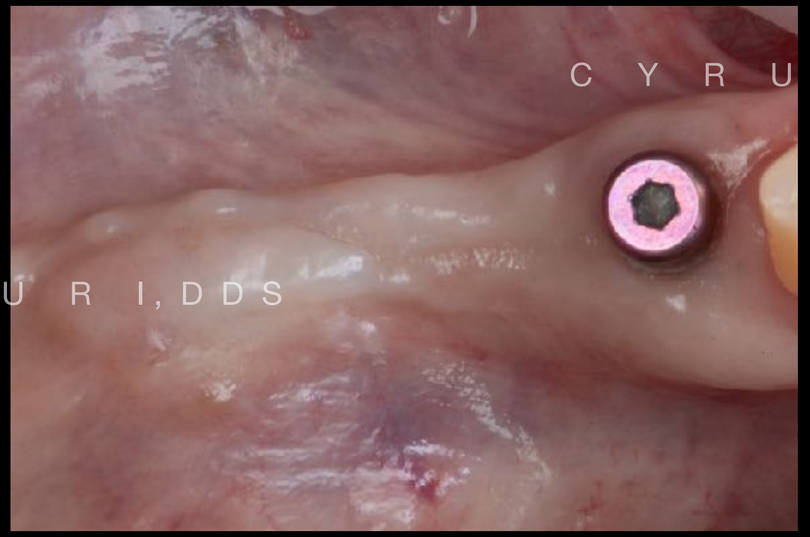


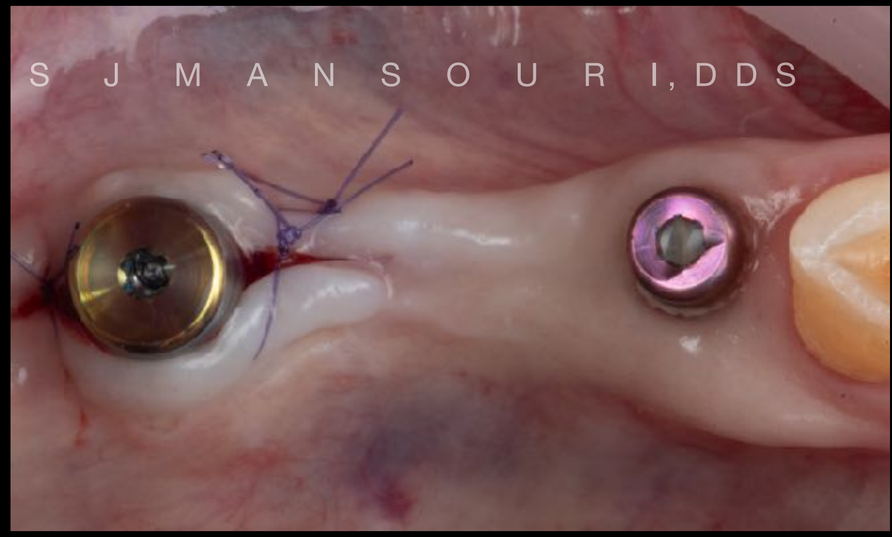




FGG PRIOR TO UNCOVERY







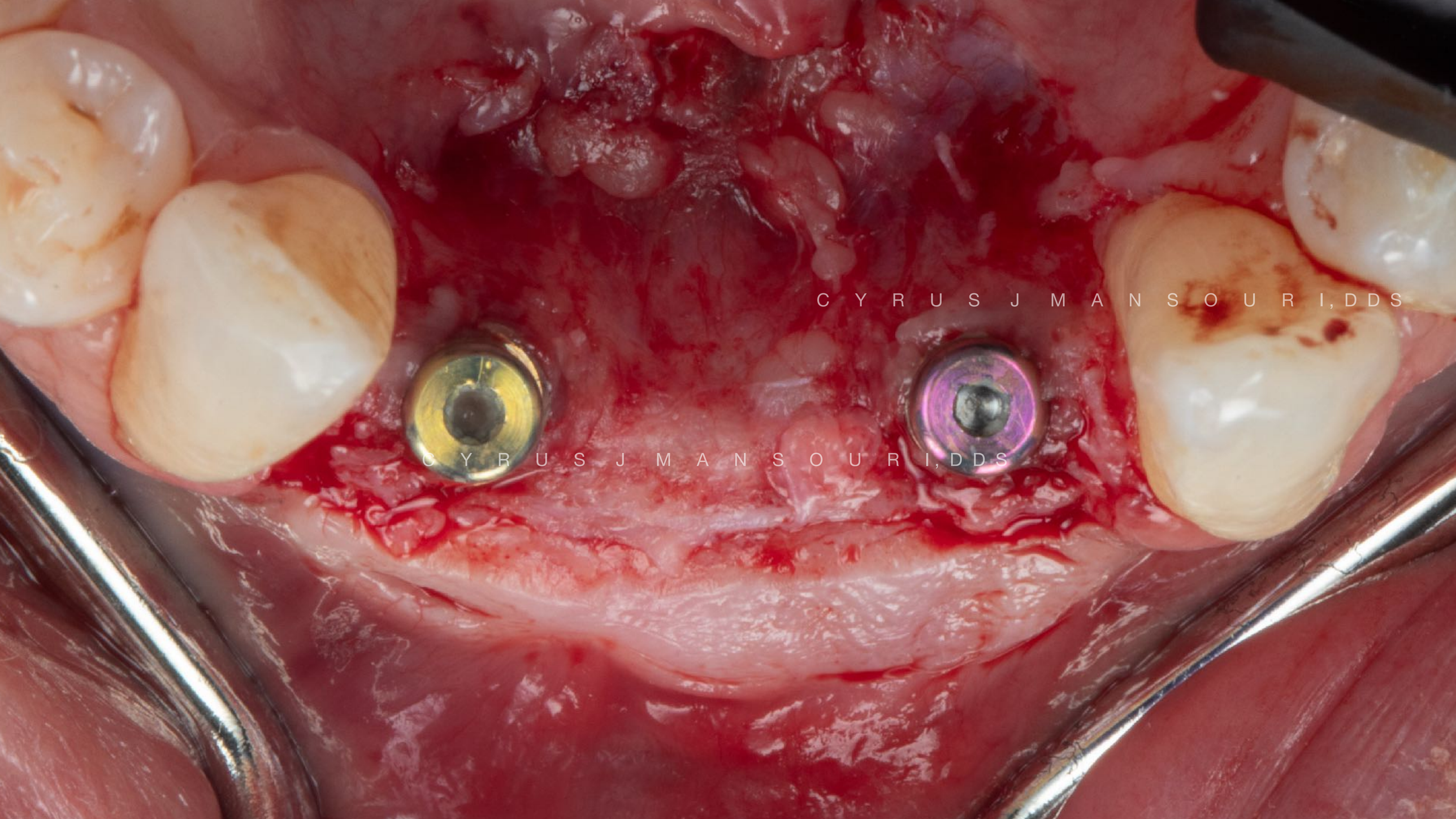

C Y R U S J M A N S O U R I, D D S
C Y R U S J M A N S O U R I, D D S

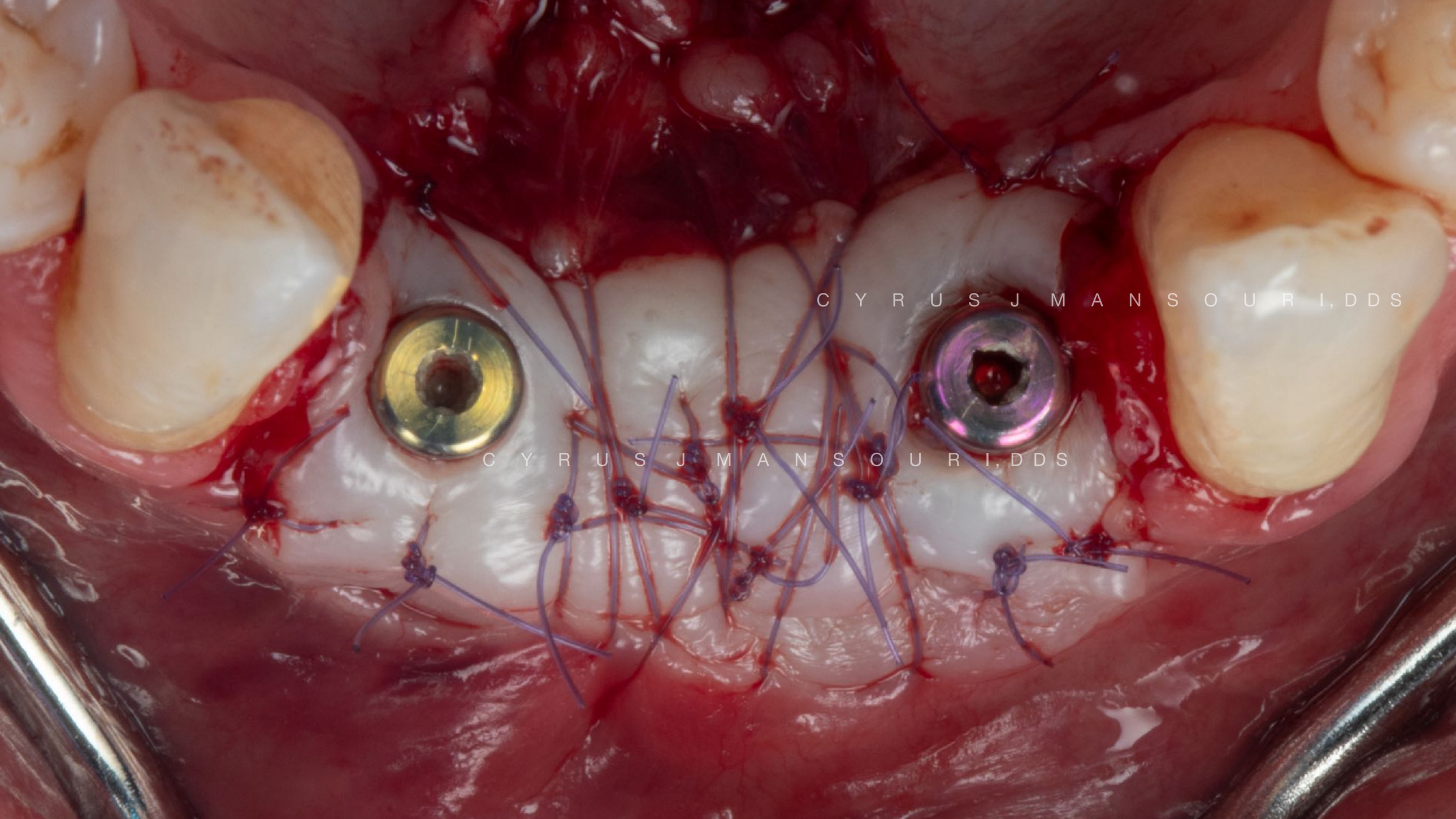
HOW TO AUGMENT?

C Y R U S J M A N S O U R I, D D S

C Y R U S J M A N S O U R I, D D S


CYRUS J MANSOURI, DDS
CYRUS J MANSOURI, DDS

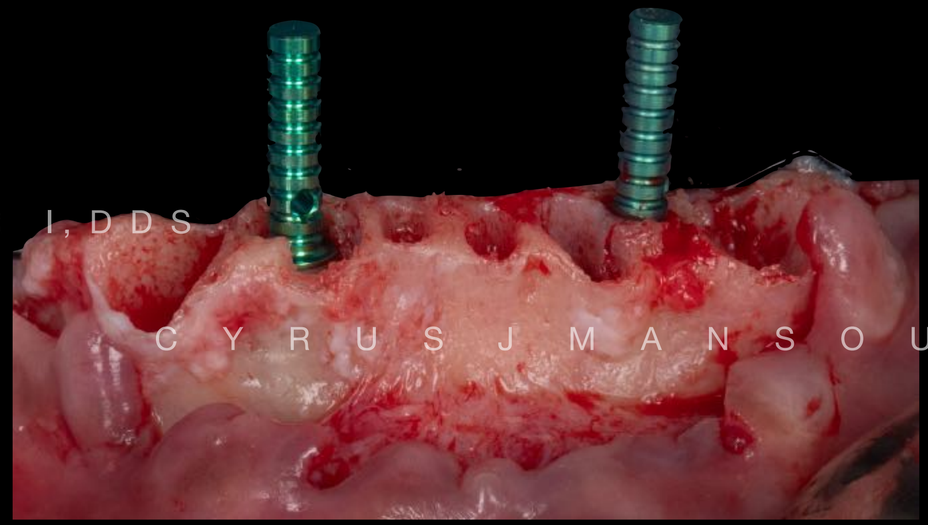

CYRUSJMANSOURI,DDS
CYRUSJMANSOURI,DDS


CYRUS J MANSOURI, DDS
CYRUS J MANSOURI, DDS


ZONE OF
KERATINIZED MUCOSA
CYRUS J MANSOURI, DDS
CYRUS J MANSOURI, DDS

MANAGING KERATINIZED MUCOSA AROUND IMPLANTS



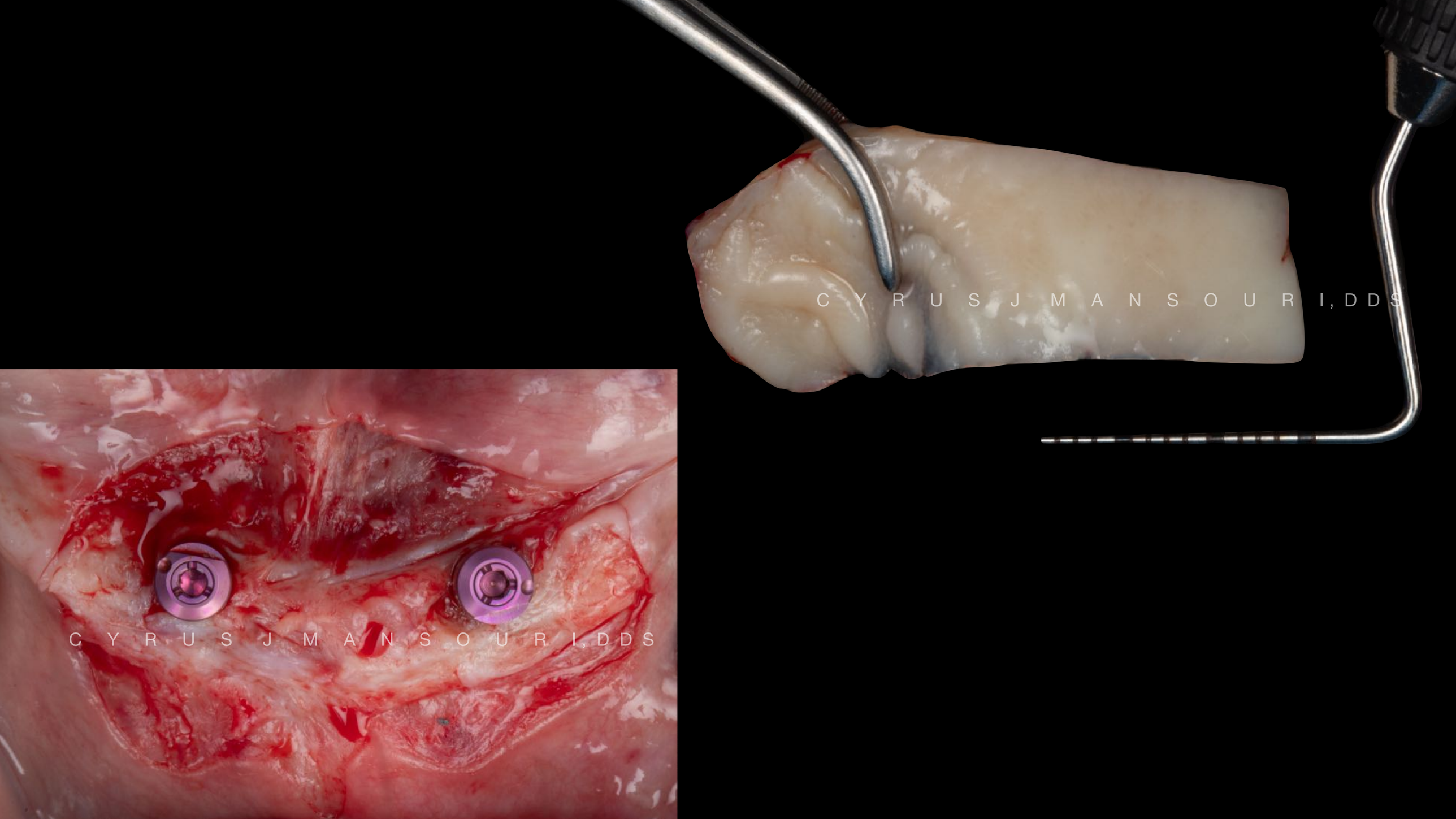


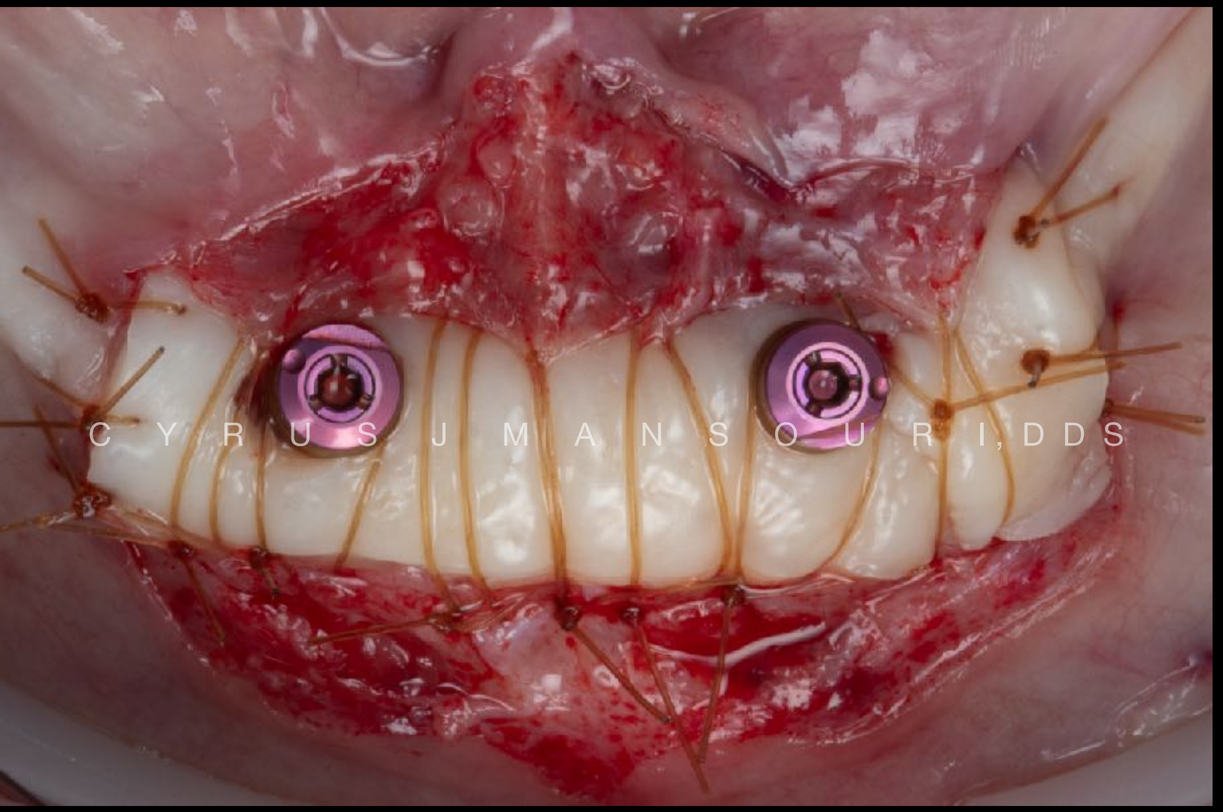


MANAGING KERATINIZED MUCOSA AROUND IMPLANTS

CYRUS J MANSOURI, DDS

CYRUS J MANSOURI, DDS


C Y R U S J M A N S O U R I, D D S
C Y R U S J M A N S O U R I, D D S


C Y R U S J M A N S O U R I, D D S


C Y R U S J M A N S O U R I, D D S



C Y R U S J M A N S O U R I, D D S

PERI-IMPLANTITIS THERAPY

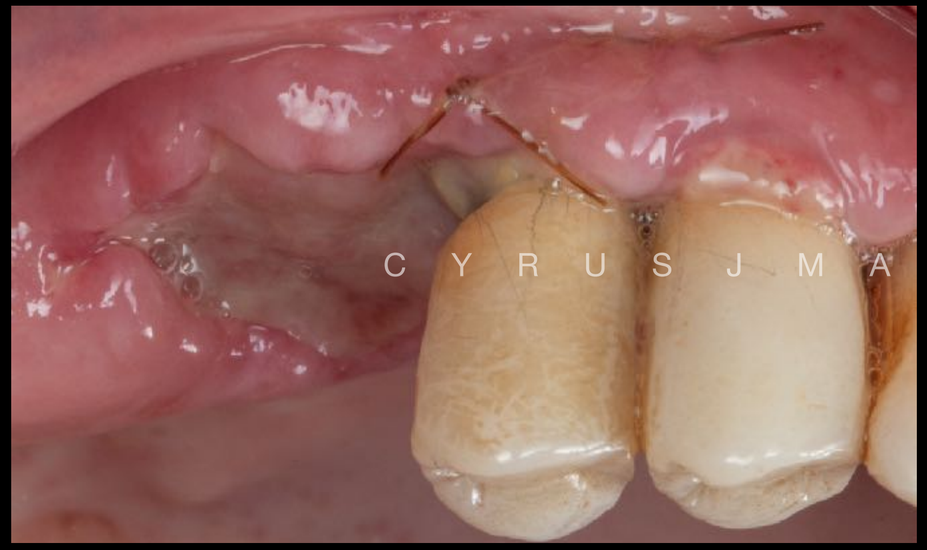
PERI-IMPLANTITIS TREATMENT

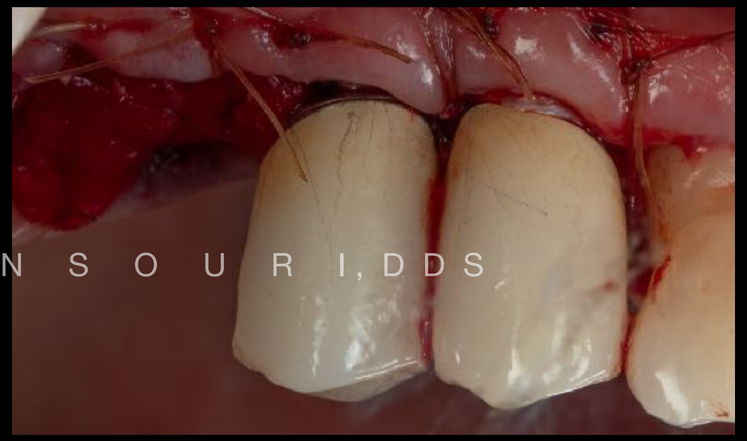












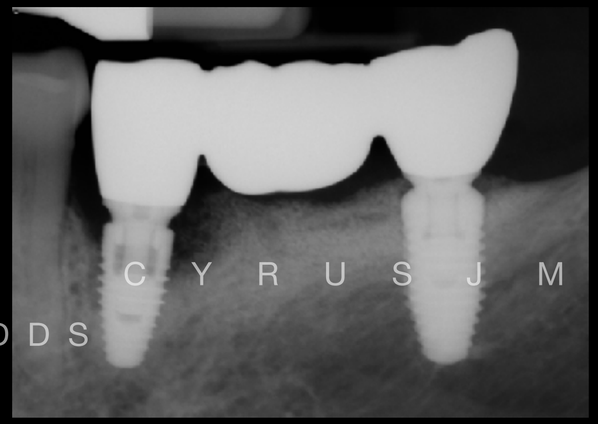


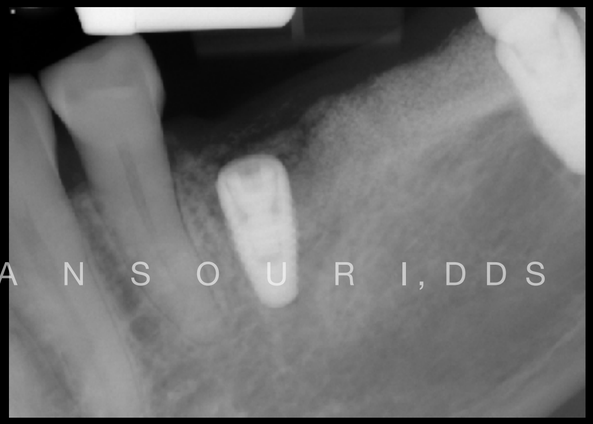
RESECTIVE THERAPY

REGENERATIVE THERAPY

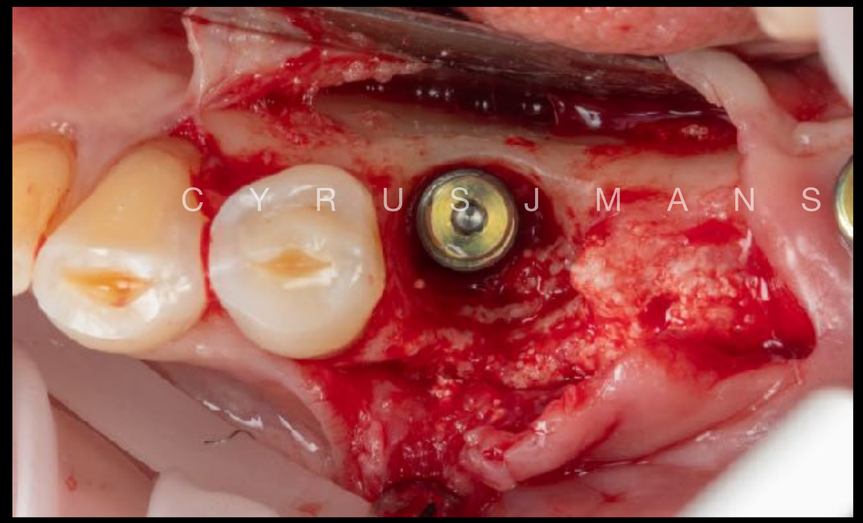


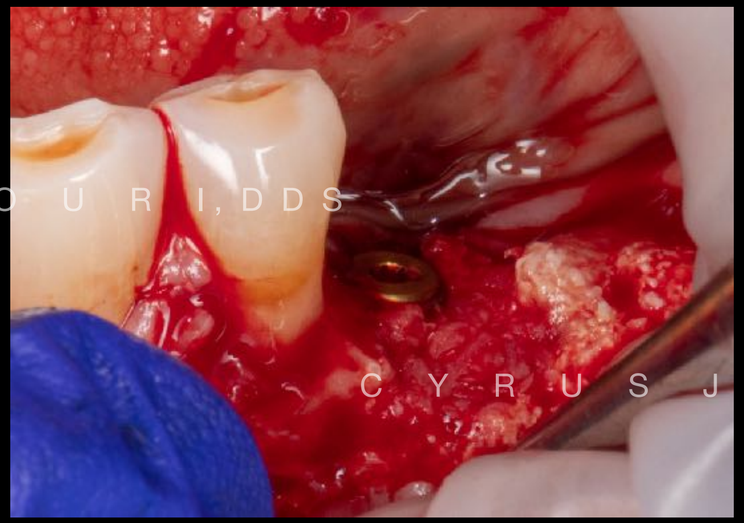
08/14/25

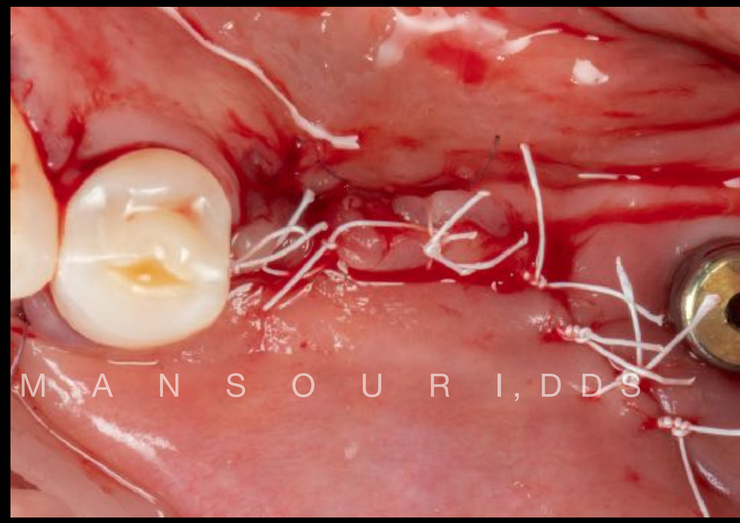


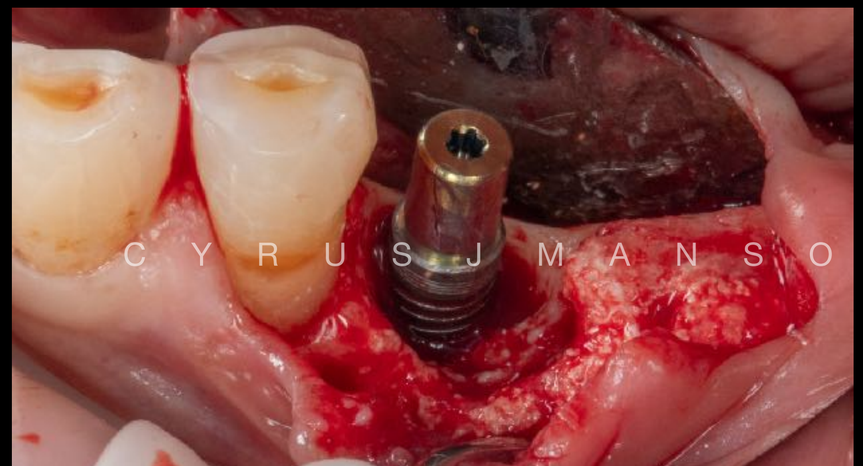


01/21/26

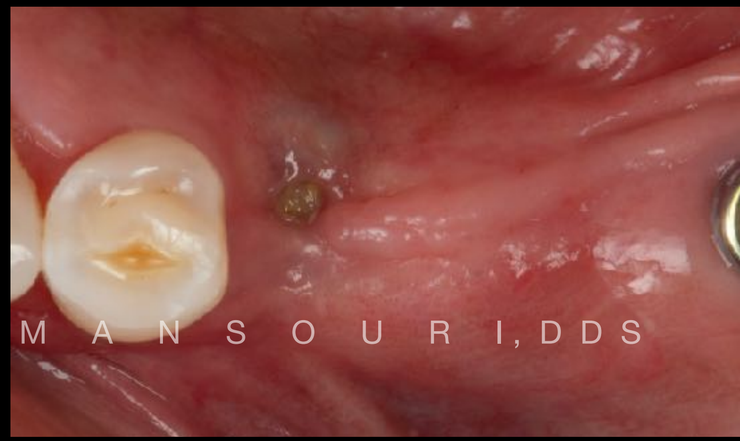




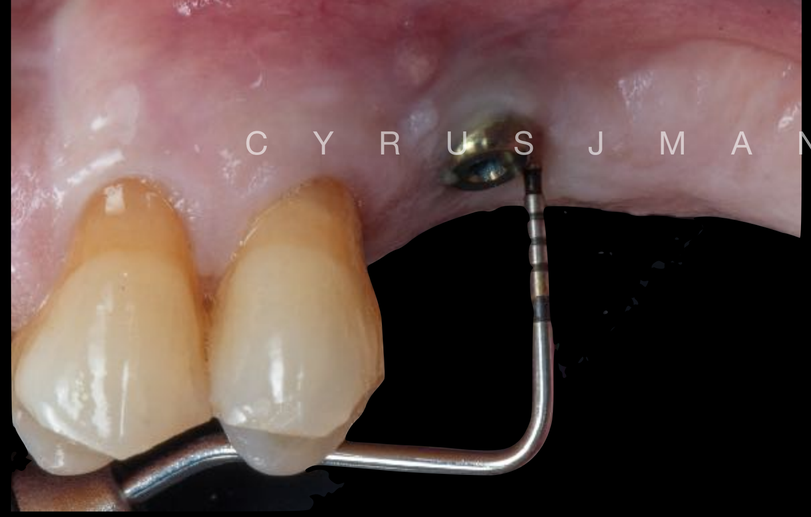


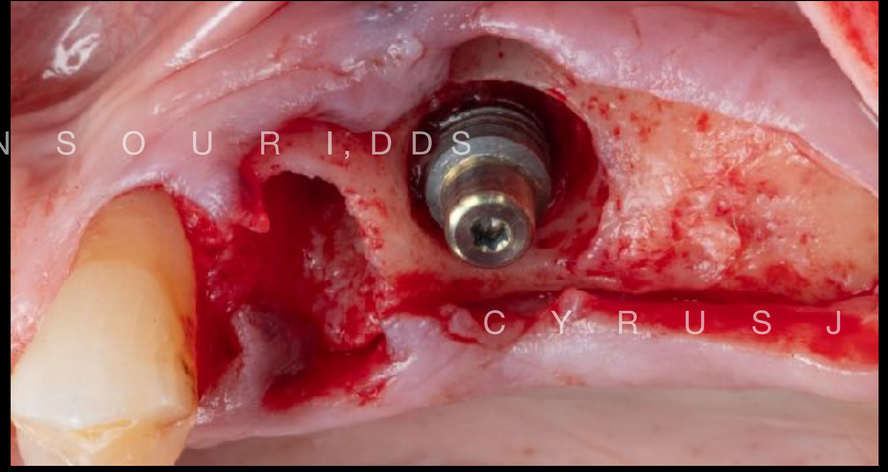


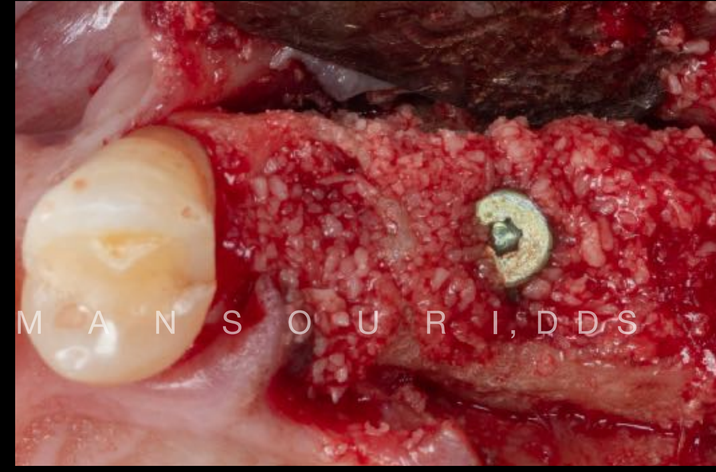


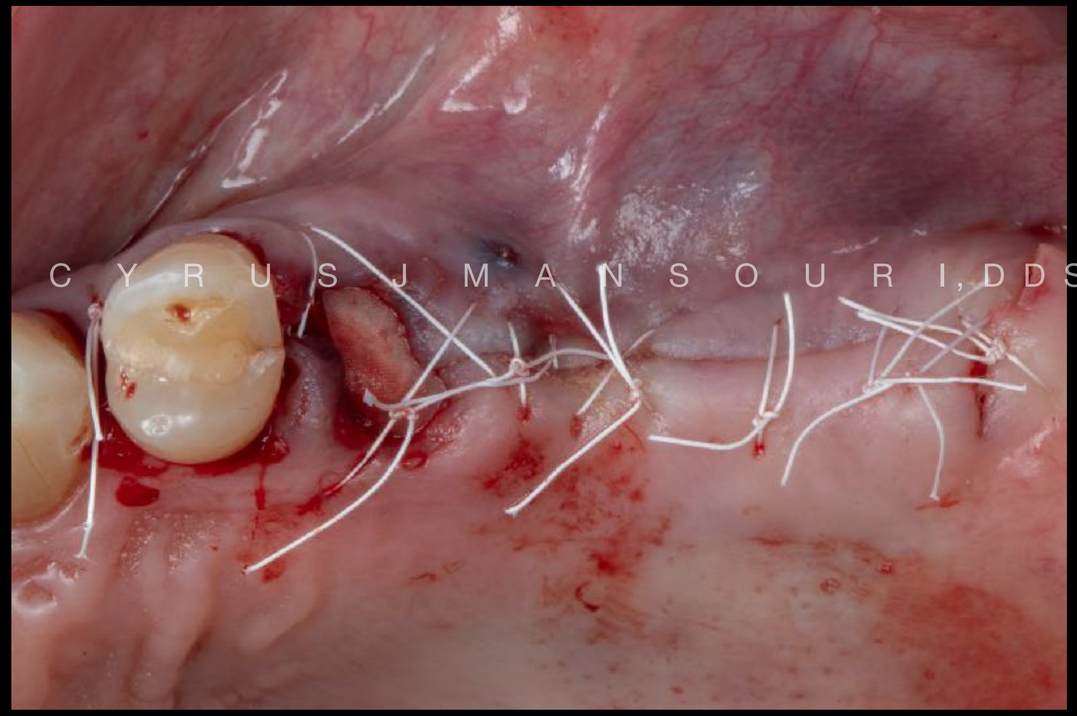


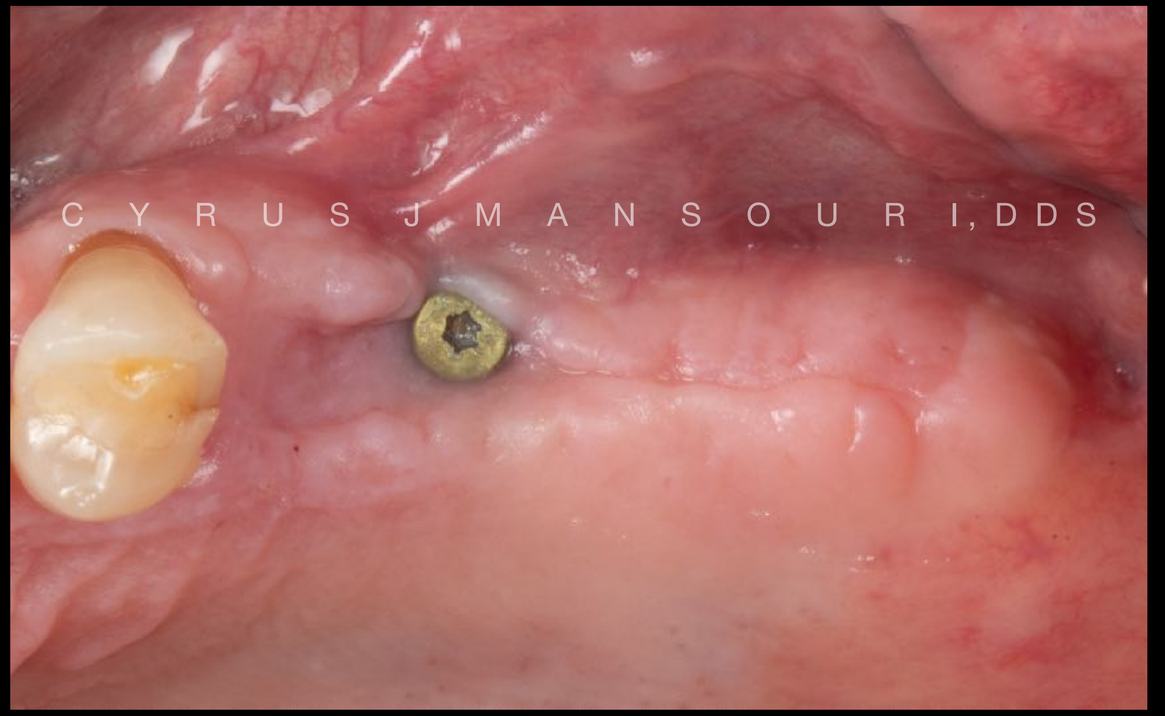
REGENERATIVE THERAPY

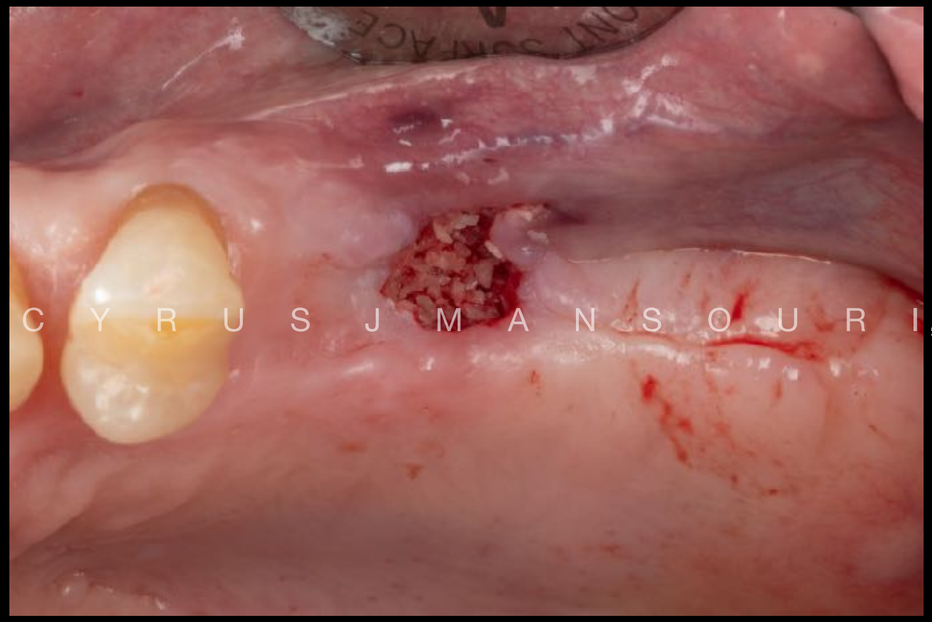


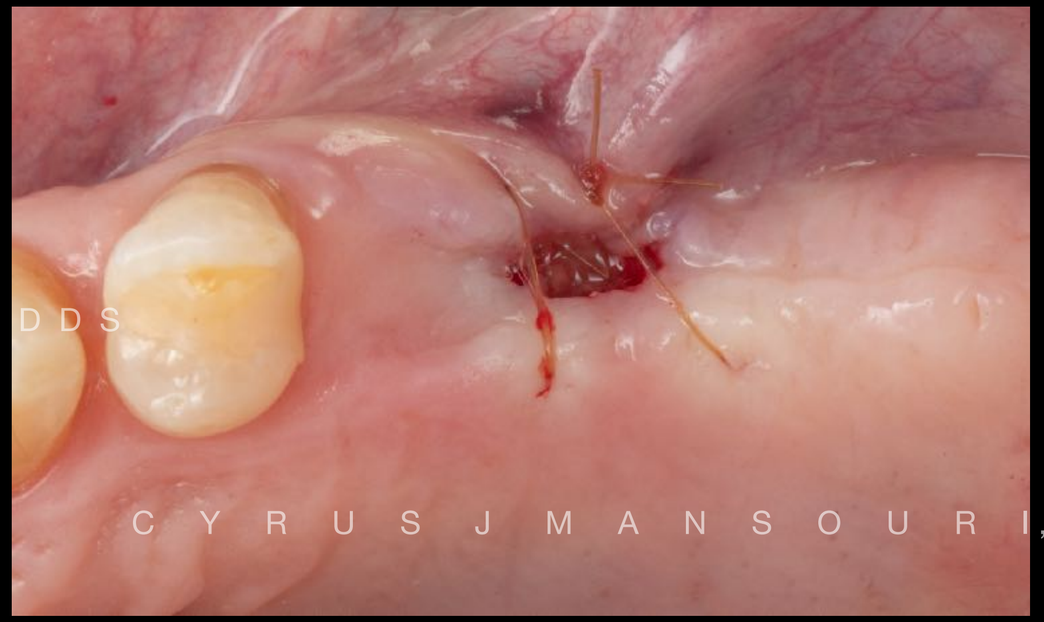


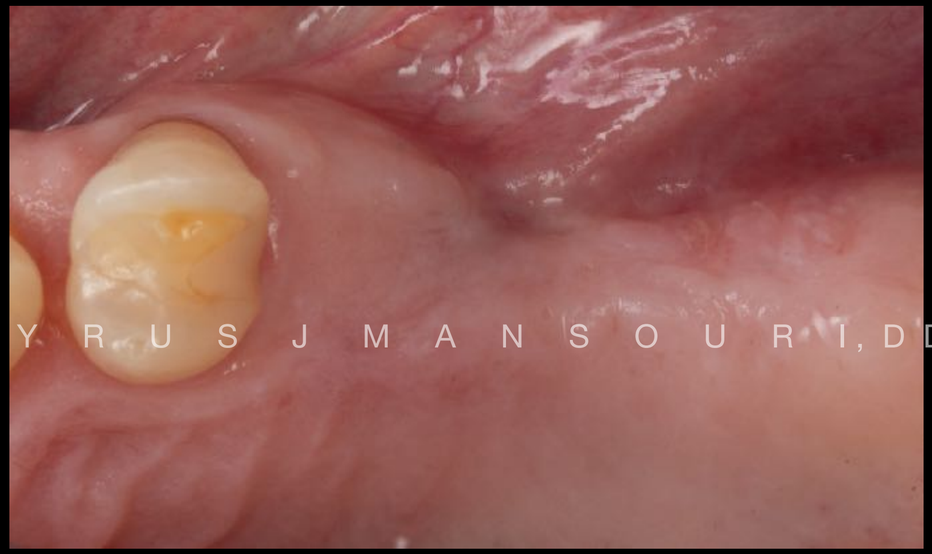


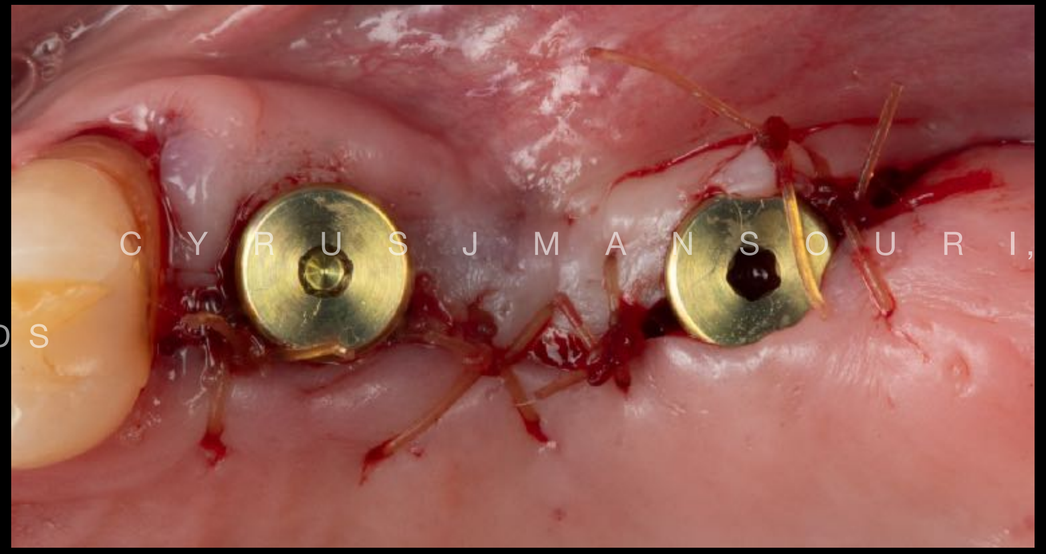








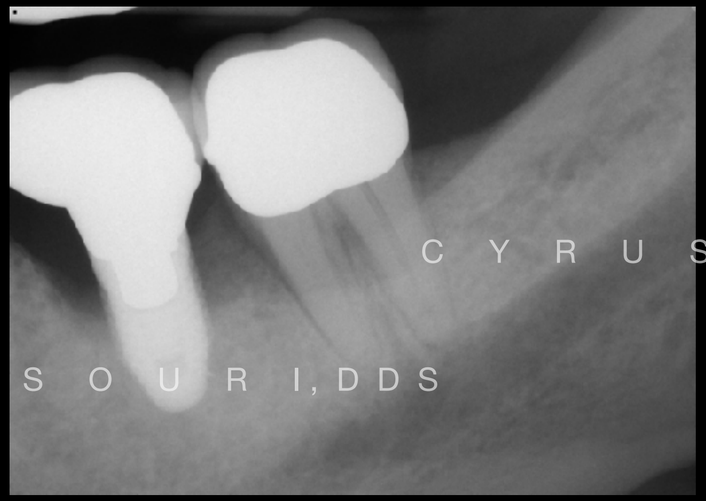


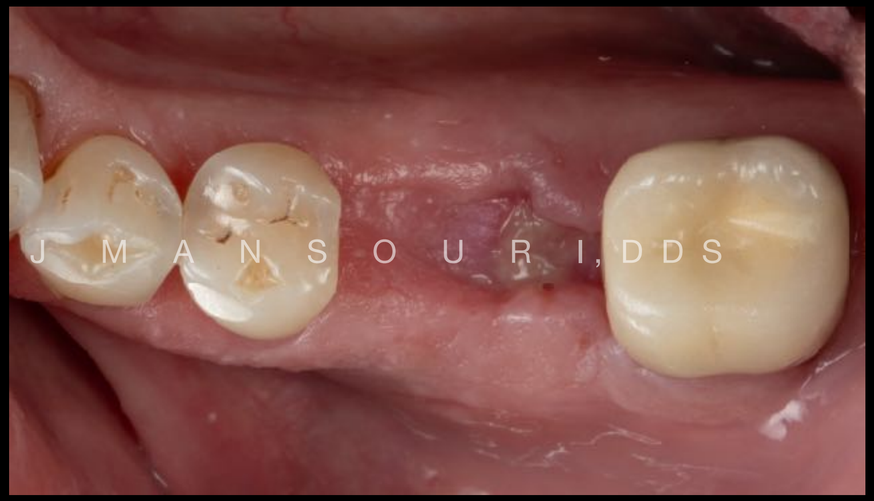


EXPLANTATION

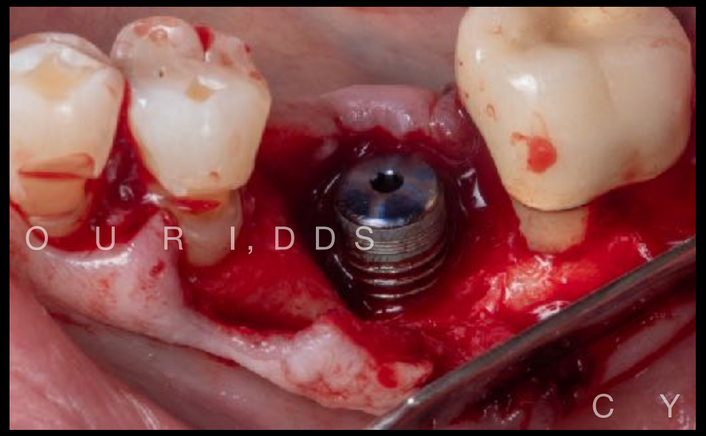
EXPLANTATION



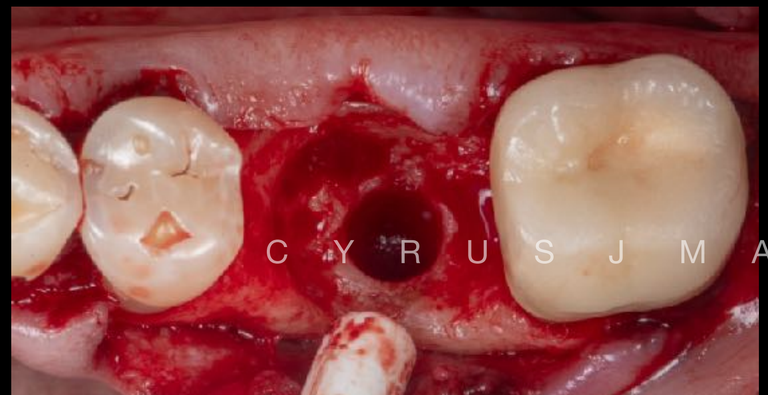


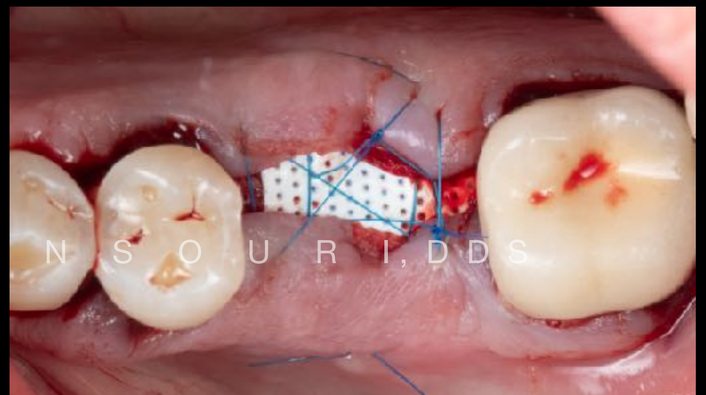










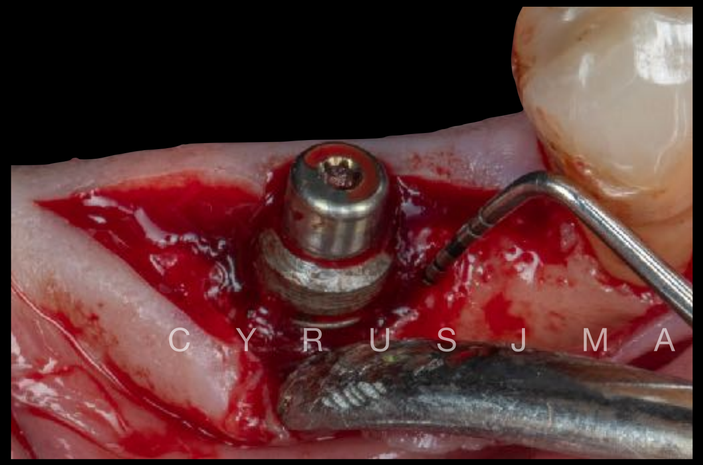


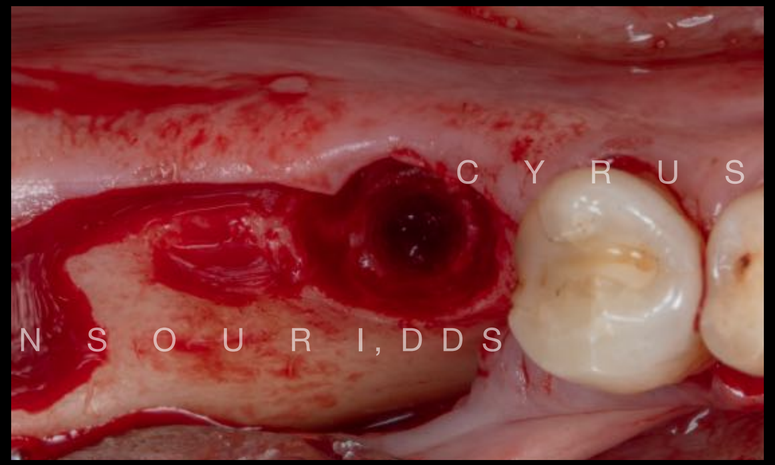
EXPLANTATION

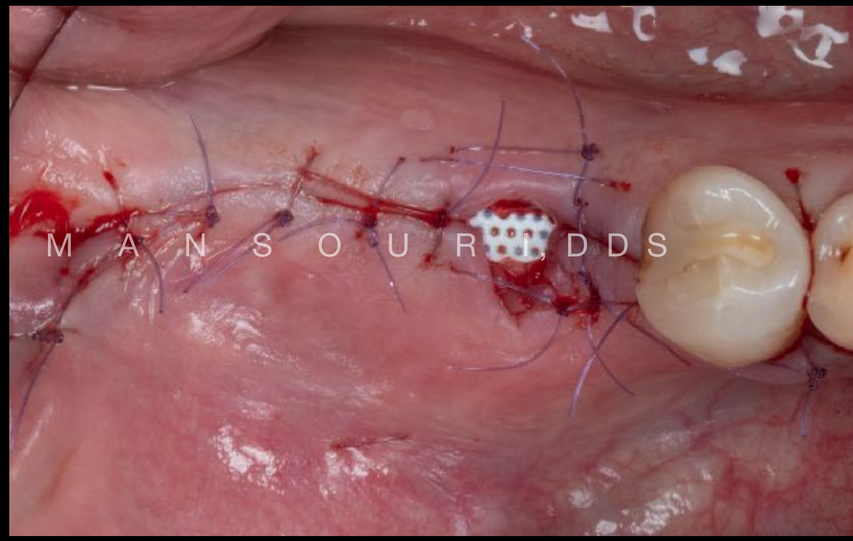


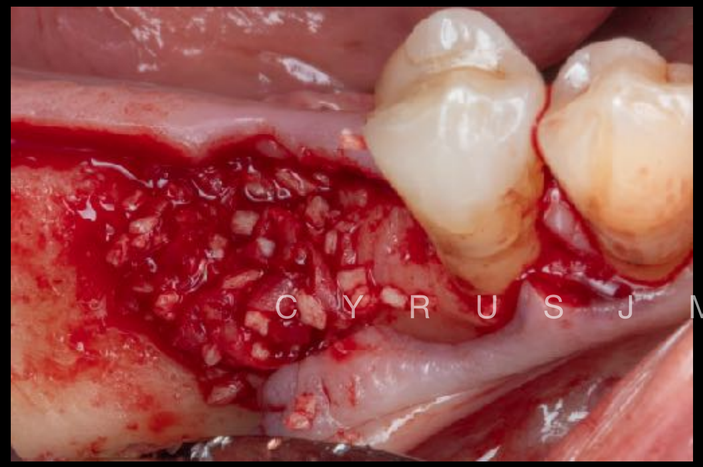


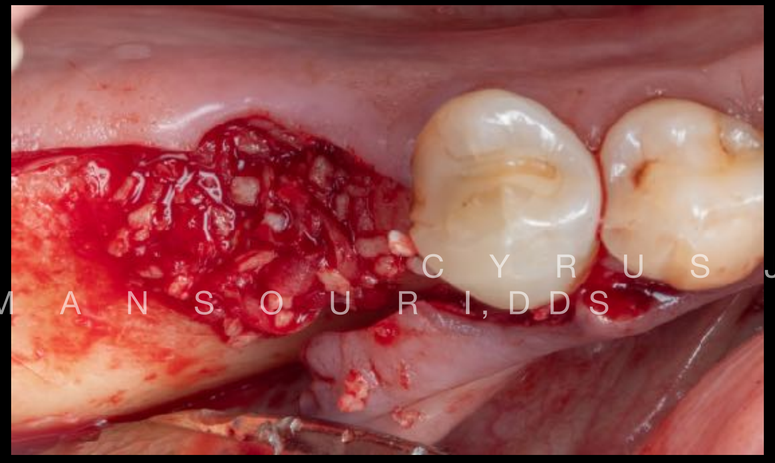


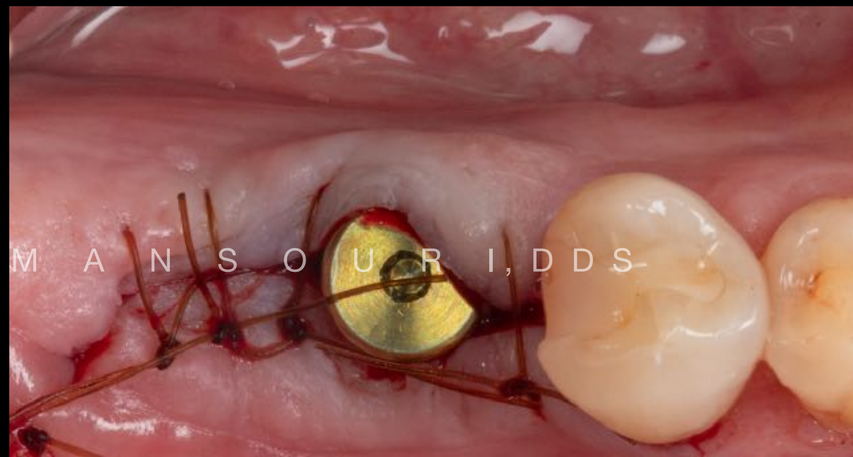








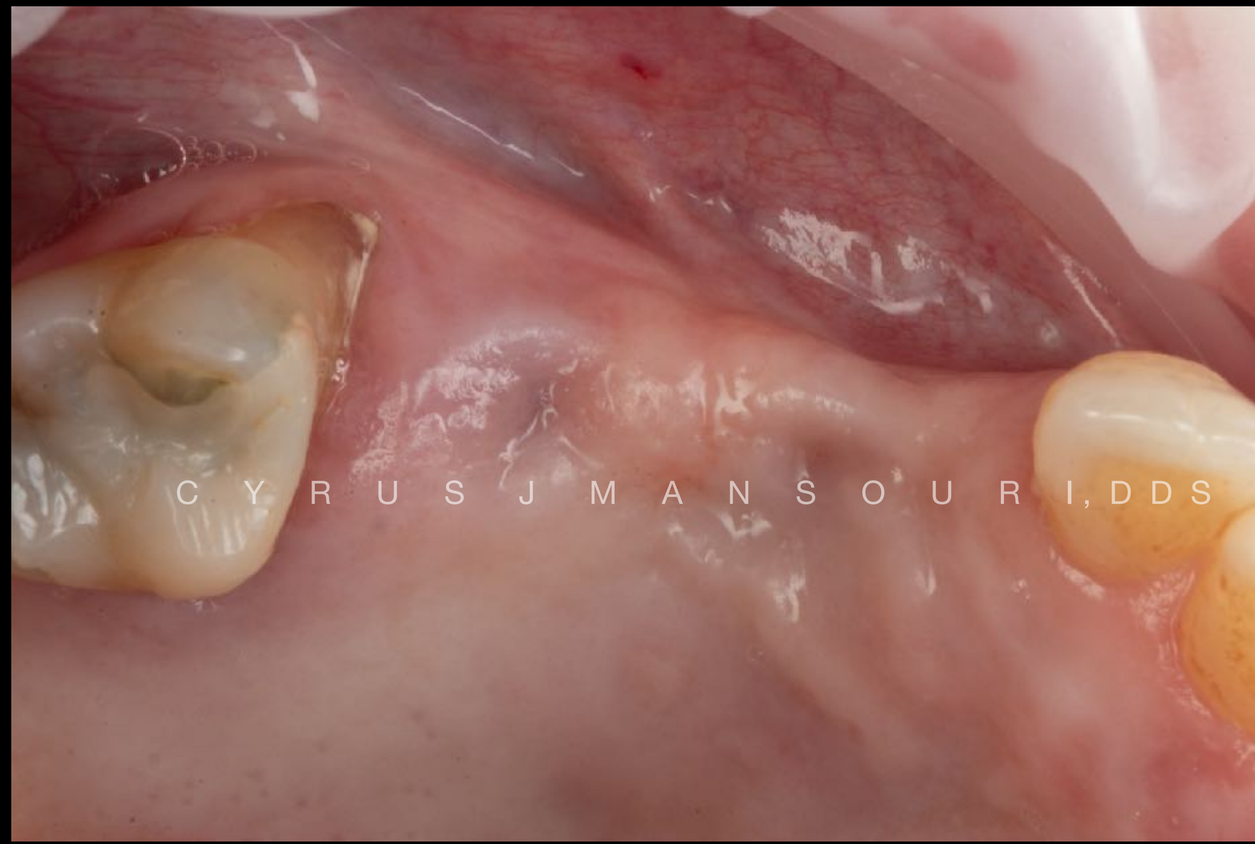


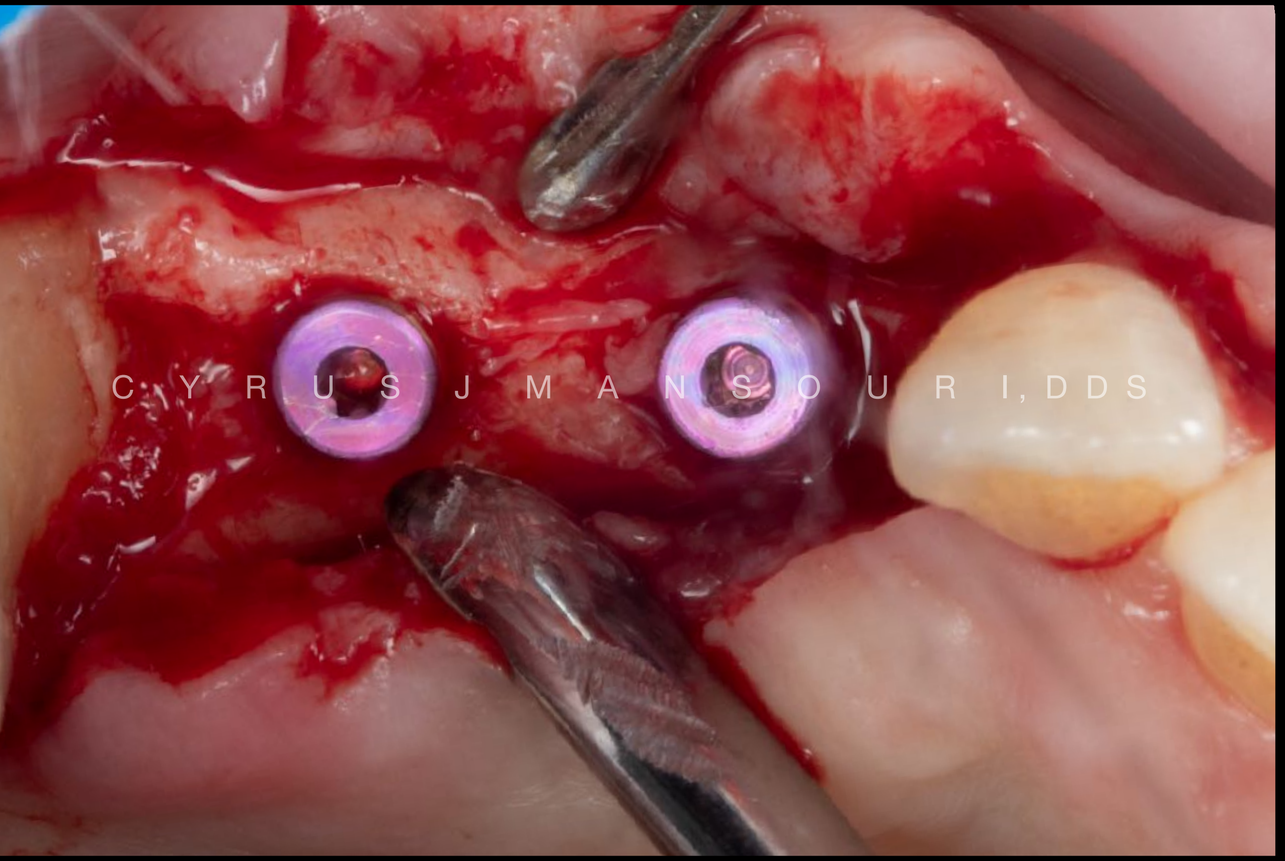


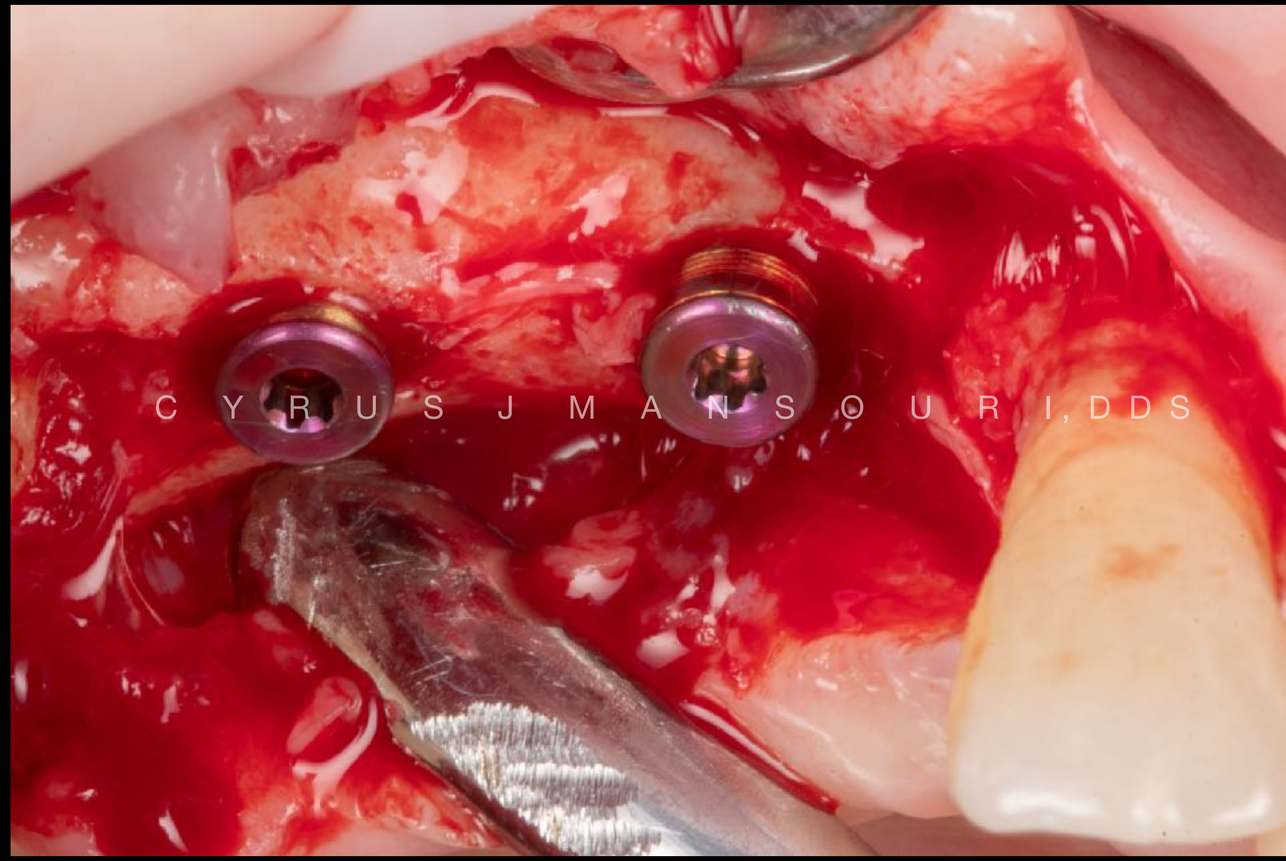
PERI-IMPLANTITIS TREATMENT



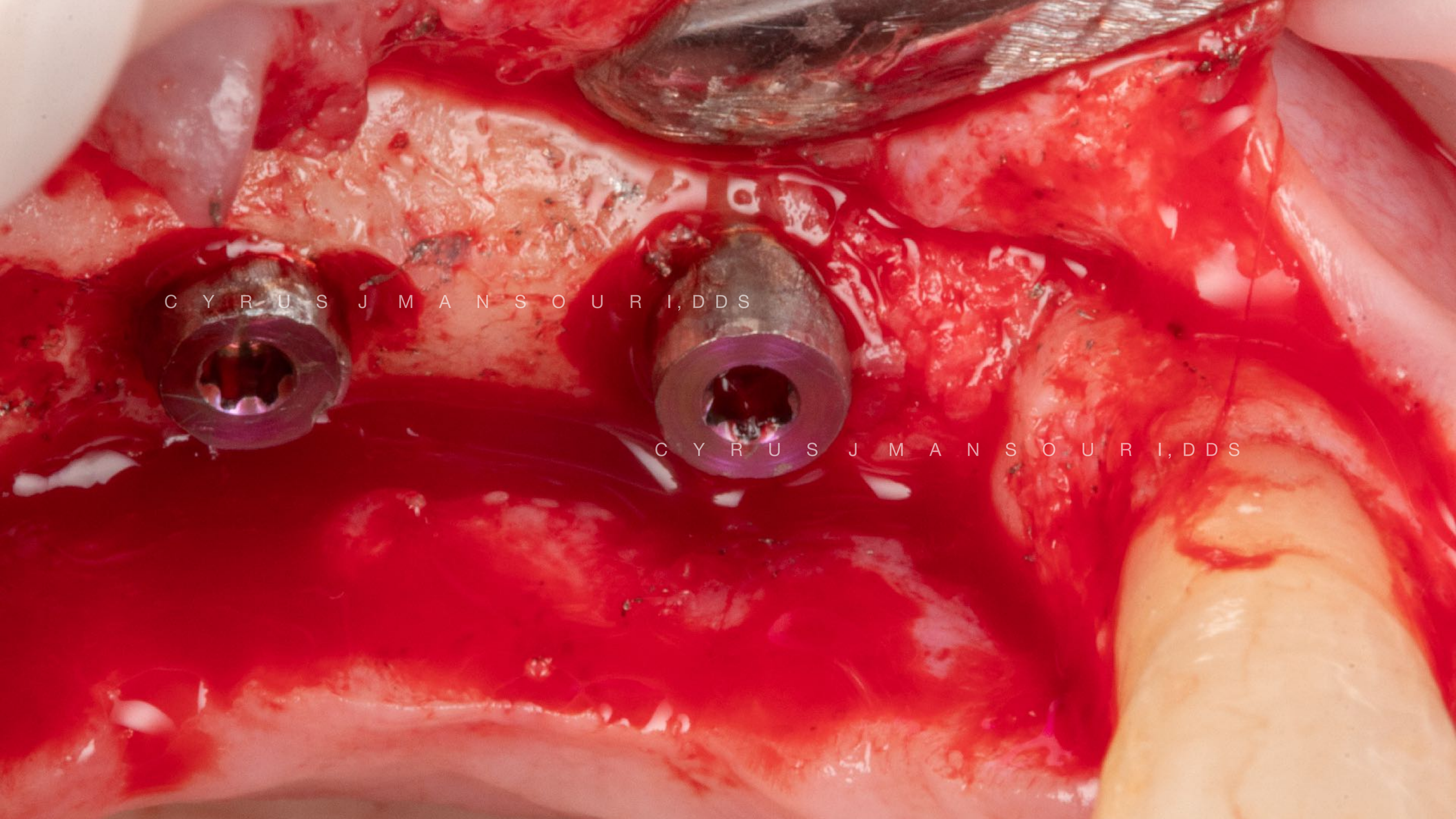


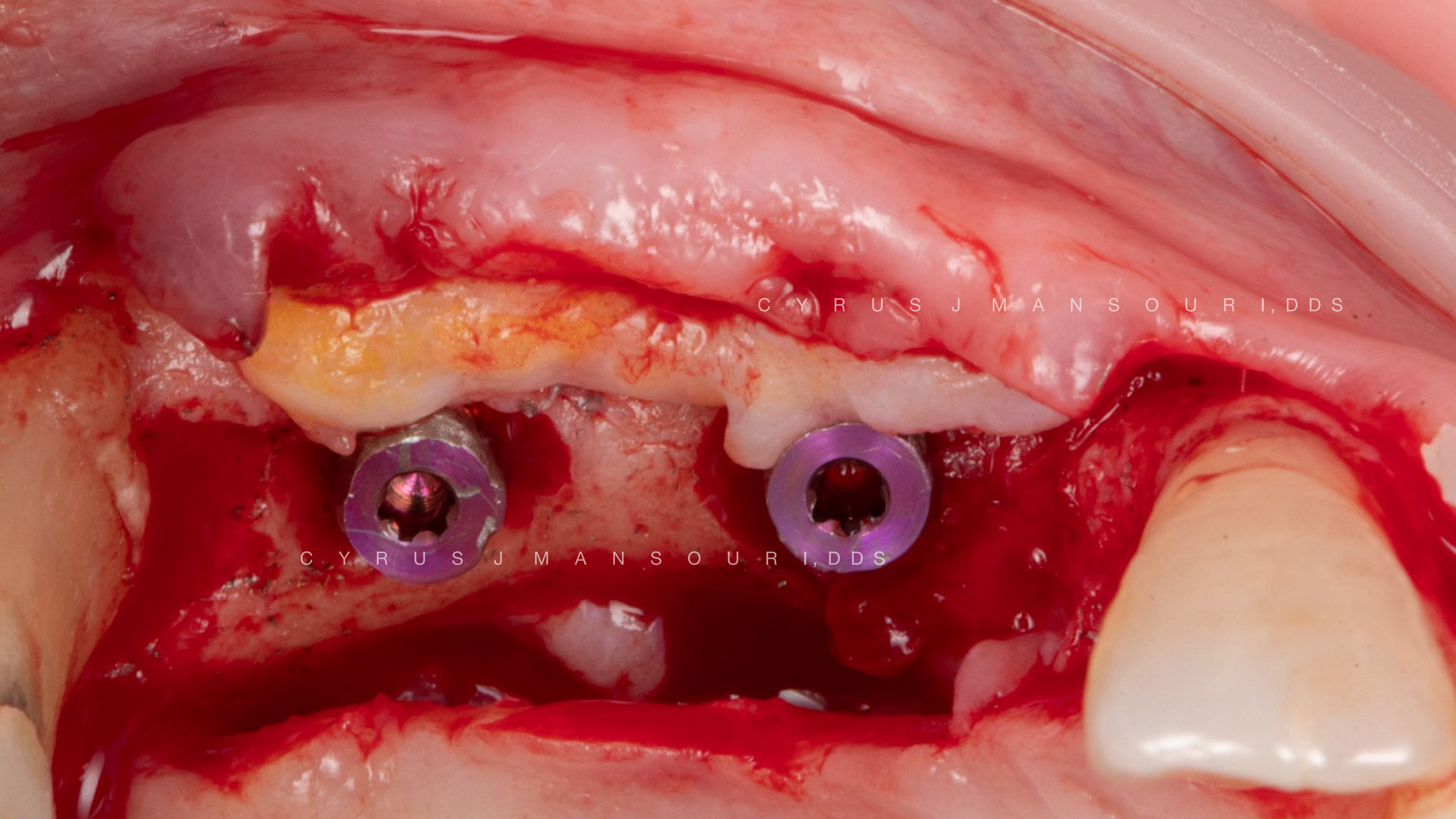


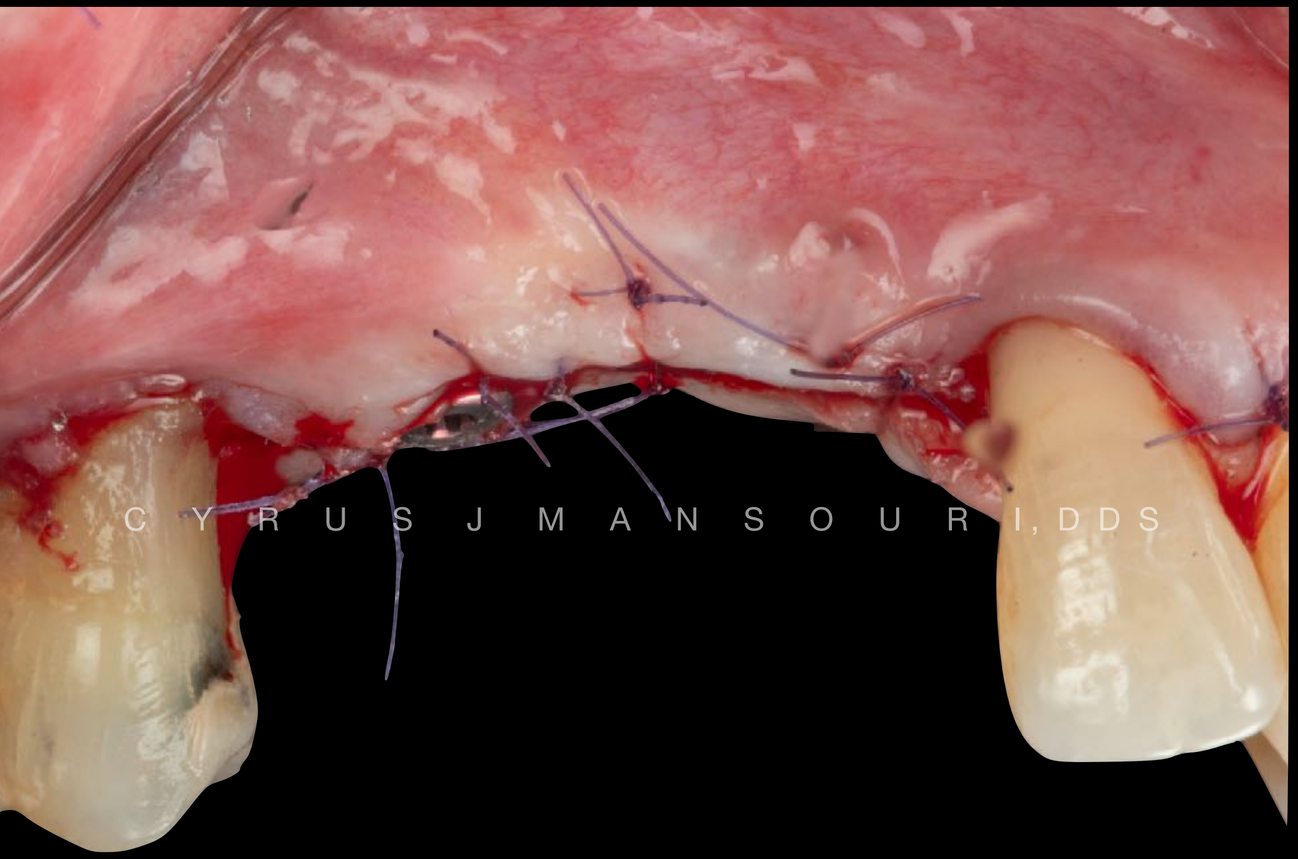

C Y R U S J M A N S O U R I, D D S

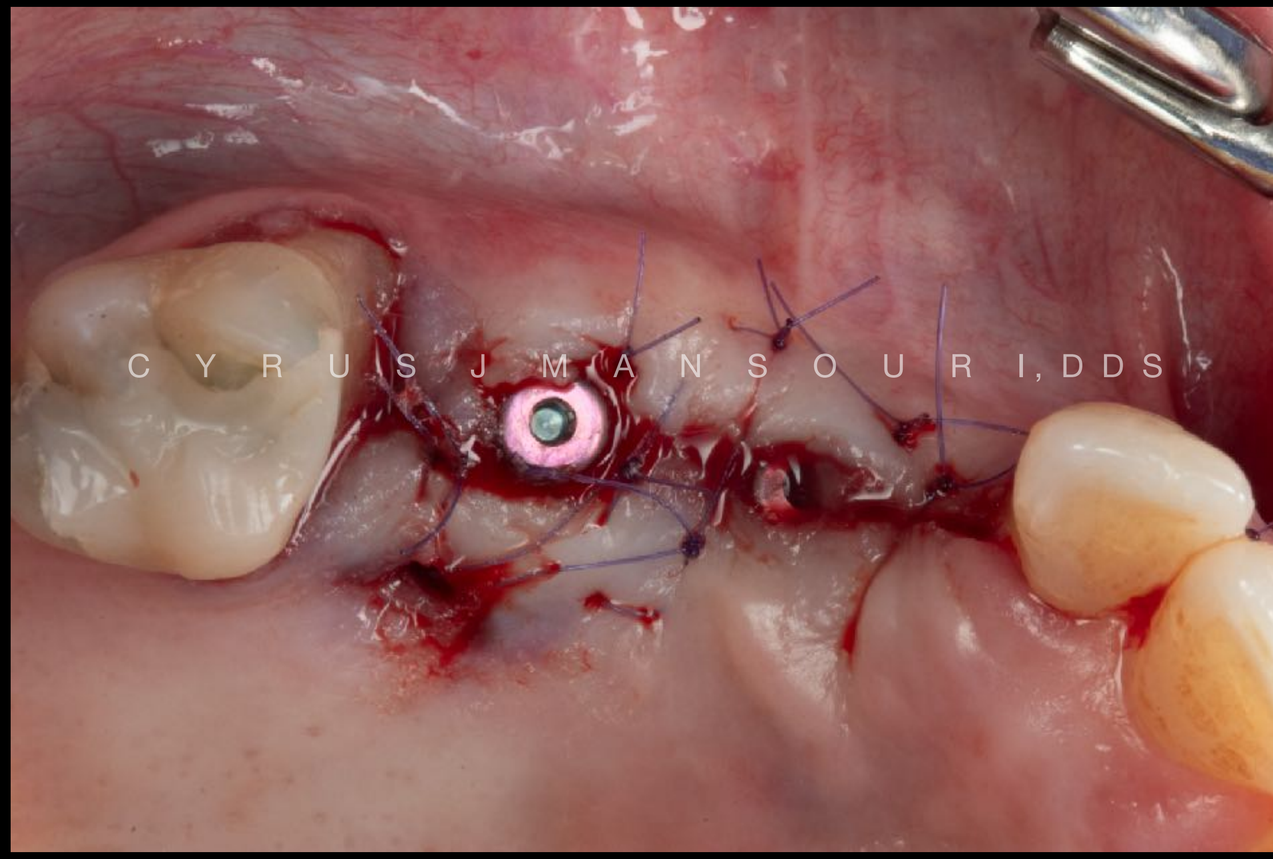

C Y R U S J M A N S O U R I, D D S


C Y R U S J M A N S O U R I, D D S
C Y R U S J M A N S O U R I, D D S


C Y R U S J M A N S O U R I, D D S
C Y R U S J M A N S O U R I, D D S

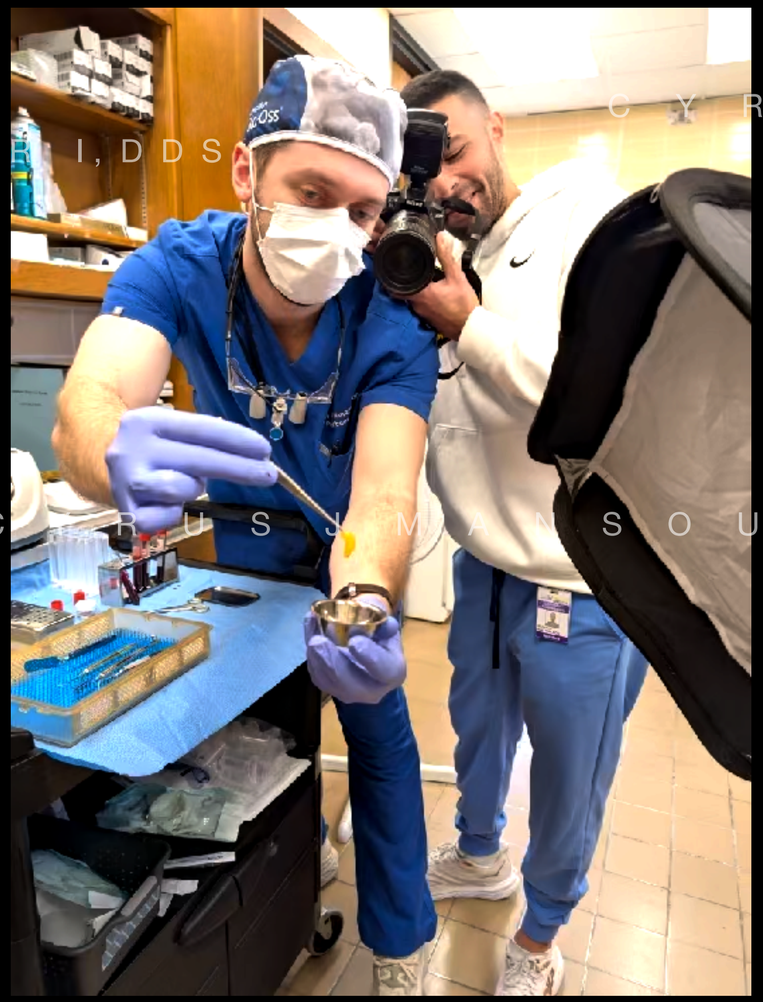

C Y R U S J M A N S O U R I, D D S
C Y R U S J M A N S O U R I, D D S


C Y R U S J M A N S O U R I, D D S


C Y R U S J M A N S O U R I, D D S



CYRUS J MANSOURI, DDS



CYRUS J MANSOURI, DDS



CYRUS J MANSOURI, DDS


CYRUSJMANSOURI,DDS


CYRUSJMANSOURI,DDS


C Y R U S J M A N S O U R I, D


C Y R U S J M A N S O U R I, D D S



C Y R U S J M A N S O U R I, D D S



C Y R U S J M A N S O U


CYRUS SAMANSOURI, DDS

THANK YOU!!!!!!

